JOAN DZIEZYC

NICHOLAS J. MILLICHAMP



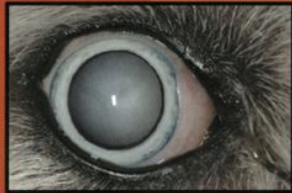

Color Atlas of Canine and Feline Ophthalmology



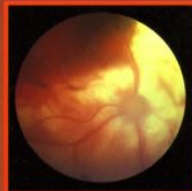

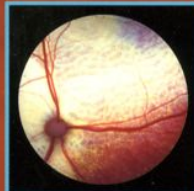

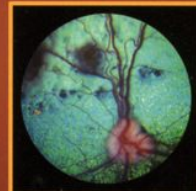

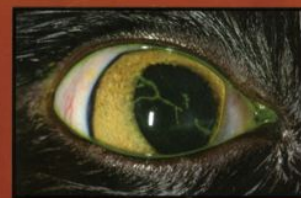

Color Atlas of Canine and Feline Ophthalmology

Color Atlas of Canine and Feline Ophthalmology

iii

1st ed.

JOAN DZIEZYC, DVM, Diplomate ACVO

Texas A&M University, Department of Small Animal Medicine and Surgery, College of Veterinary Medicine,
College Station, Texas

NICHOLAS J. MILLICHAMP, BVetMed, PhD, DVOphthal, DECVO, MRCVS, Diplomate ACVO

Texas A&M University, Department of Small Animal Medicine and Surgery, College of Veterinary Medicine,
College Station, Texas

0-7216-8239-1

iii

ELSEVIER

iv

SAUNDERS

11830 Westline Industrial Drive

St. Louis, Missouri 63146

COLOR ATLAS OF CANINE AND FELINE OPHTHALMOLOGY ISBN 0-7216-8239-1

Copyright © 2004, Elsevier (USA). All rights reserved.

All rights reserved. No part of this publication may be reproduced or transmitted in any form or by any means, electronic or mechanical, including photocopying, recording, or any information storage and retrieval system, without permission in writing from the publisher. Permissions may be sought directly from Elsevier's Health Sciences Rights Department in Philadelphia, PA, USA: phone: (+1) 215 238 7869, fax: (+1) 215 238 2239, e-mail: healthpermissions@elsevier.com. You may also complete your request on-line via the Elsevier Science homepage (<http://www.elsevier.com>), by selecting 'Customer Support' and then 'Obtaining Permissions'.

NOTICE

Veterinary medicine is an ever-changing field. Standard safety precautions must be followed, but as new research and clinical experience broaden our knowledge, changes in treatment and drug therapy may become necessary or appropriate. Readers are advised to check the most current product information provided by the manufacturer of each drug to be administered to verify the recommended dose, the method and duration of administration, and contraindications. It is the responsibility of the treating veterinarian, relying on experience, and knowledge of the patient, to determine dosages and the best treatment for each individual patient. Neither the Publisher nor the editor assumes any liability for any injury and/or damage to animals or property arising from this publication.

The Publisher

Color Atlas of Canine and Feline Ophthalmology

International Standard Book Number 0-7216-8239-1

Publishing Director: Linda Duncan

Acquisitions Editor: Anthony J. Winkel

Developmental Editor: Shelly N. Dixon

Publishing Services Manager: Patricia Tannian

Project Manager: Sarah Wunderly

Design Manager: Gail Morey Hudson

Printed in China

Last digit is the print number: 9 8 7 6 5 4 3 2 1

Color Atlas of Canine and Feline Ophthalmology

	Front Matter	<i>iv</i>
1	Chapter 1 Eyelid	1 1
2	Chapter 2 Conjunctiva	17 17
3	Chapter 3 Third Eyelid	24 24
4	Chapter 4 Lacrimal System	28 28
5	Chapter 5 Cornea	34 34
6	Chapter 6 Sclera	62 62
7	Chapter 7 Uvea	65 65
8	Chapter 8 Lens	96 96
9	Chapter 9 Glaucoma	117 117
10	Chapter 10 Vitreous	126 126
11	Chapter 11 Retina, Choroid, Sclera	129 129
12	Chapter 12 Optic Nerve	214 214
13	Chapter 13 Orbit	220

Color Atlas of Canine and Feline Ophthalmology

¹ Chapter 1 Eyelid

1.1 INTRODUCTION

The eyelids are composed of skin, eyelid muscles, eyelid glands (particularly the meibomian glands), and the palpebral conjunctiva, which lines the inner surface of the eyelids. The eyelids are affected by conditions that affect skin elsewhere on the body and a variety of anatomic abnormalities, as well as conditions that involve the conjunctiva and eyeball. Many eyelid abnormalities seen in dogs are breed related (e.g., distichia, entropion, and ectropion). Inflammatory diseases (e.g., blepharitis) may be associated with more widespread dermatitis. Various tumors may affect the eyelids in older animals and are illustrated in this chapter. Because the integrity of the eye may be affected by eyelid disease, careful observation and accurate diagnosis are important.

Figure 1-1 An Australian shepherd with a dermoid and eyelid agenesis of the lateral lower eyelid and conjunctiva. A dermoid is an occurrence of normal, haired skin in an abnormal location. Dermoids can be found on eyelid margins, conjunctiva, and corneas. Eyelid agenesis is the absence of normal eyelid in part of the palpebral fissure.



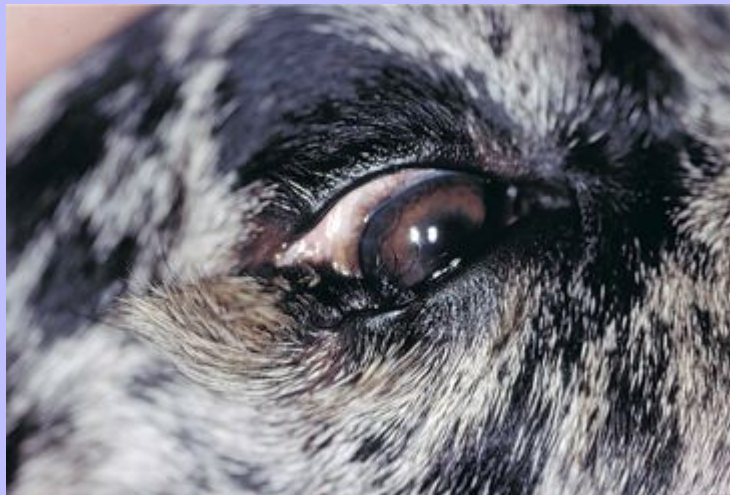

Color Atlas of Canine and Feline Ophthalmology

2

Figure 1-2 Left eye of an older domestic shorthair cat with bilateral eyelid agenesis. The upper eyelid agenesis involves most of the eyelid and lateral canthus. Pigment is present on the cornea (*arrow*) as a result of chronic exposure and hair contact. A mature cataract is present and is an unrelated problem.



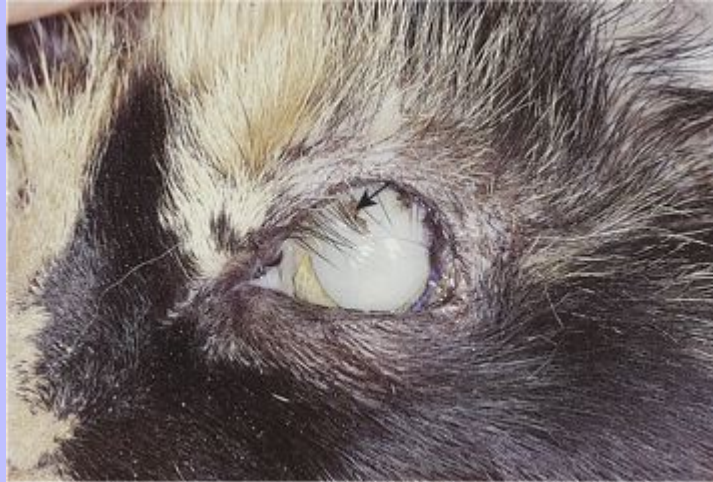

Figure 1-3 Right eye of cat in [Figure 1-2](#). The upper eyelid agenesis involves most of the eyelid and lateral canthus—the most common location for eyelid agenesis in cats. Pigment is present on the cornea as a result of chronic exposure and because hair has come in contact with the cornea. The defect is corrected by the grafting of skin and conjunctiva to fill the defect. A mature cataract is present and is an unrelated problem.



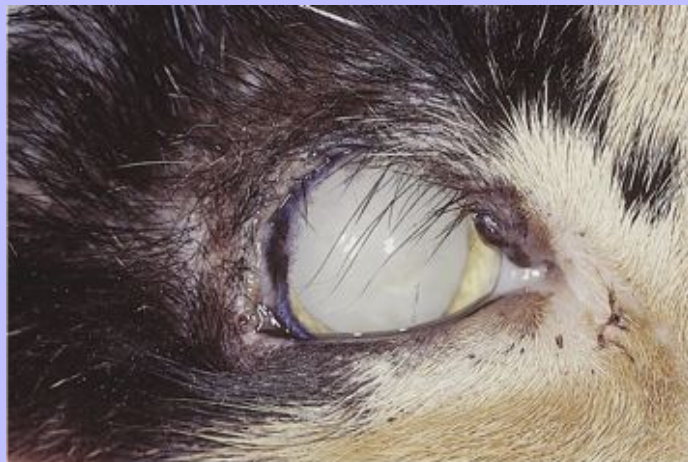

Color Atlas of Canine and Feline Ophthalmology

Figure 1-4 A-B **A**, Right eye of a cat with bilateral upper eyelid agenesis. Most of the upper eyelid is involved. **B**, Postoperative view. Skin from the lower eyelid has been rotated into the defect on the upper eyelid and lined with conjunctiva from the nictitans.



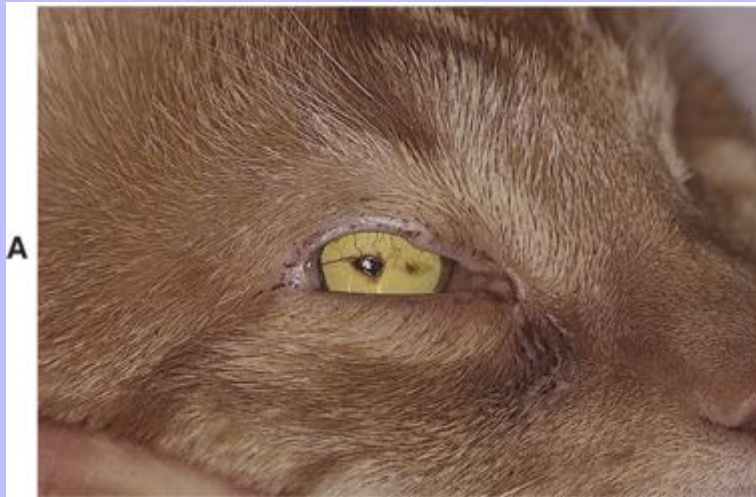

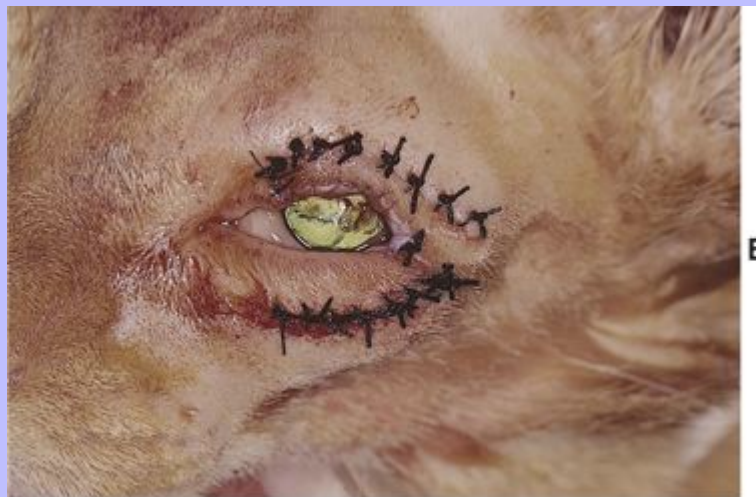

2

Figure 1-5 Distichiasis in a Pekingese. Distichia are cilia that exit from the openings of the meibomian glands at the eyelid margin. This dog has fine, delicate distichia in both the lower and the upper eyelids. Such hairs often cause a dog no problems. Excess tearing occasionally results from distichia. In rare cases distichia causes corneal ulcers. If treatment is necessary, electroepilation or cryosurgery can be used to remove the hairs permanently.



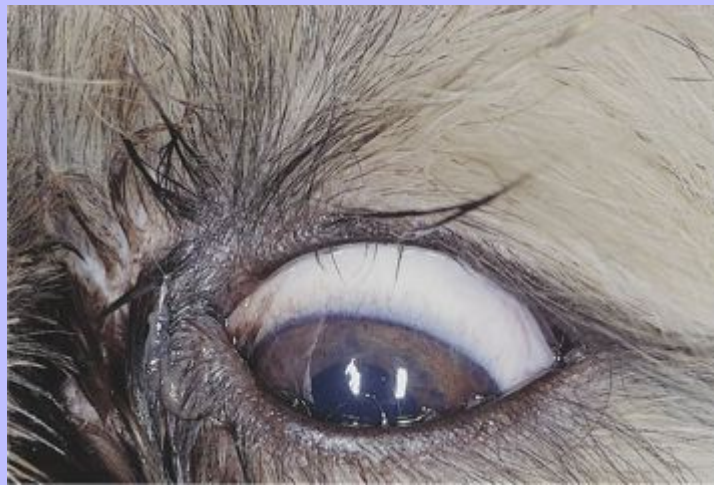

Figure 1-6 Fine distichia arising from the eyelid margins in a dog. No corneal pathologic problems are present because the distichia are fine and tangential to the corneal surface.



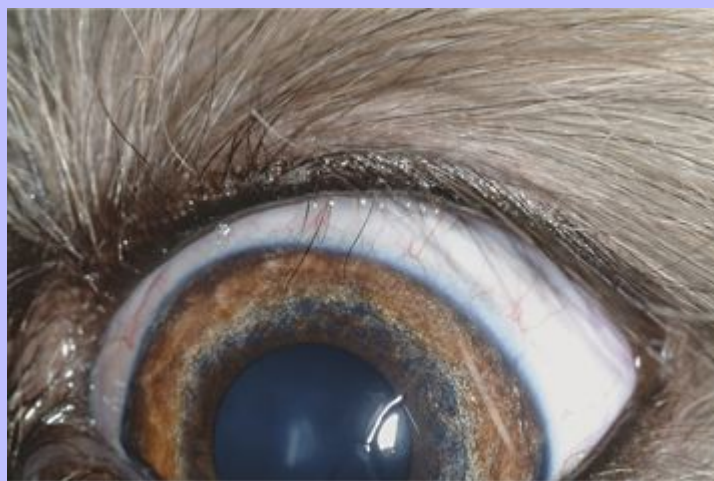

Color Atlas of Canine and Feline Ophthalmology

Figure 1-7 Distichia on the upper eyelid of a dog. A focal lipid deposit unrelated to the distichia (possibly a corneal dystrophy) is present in the ventral corneal stroma.

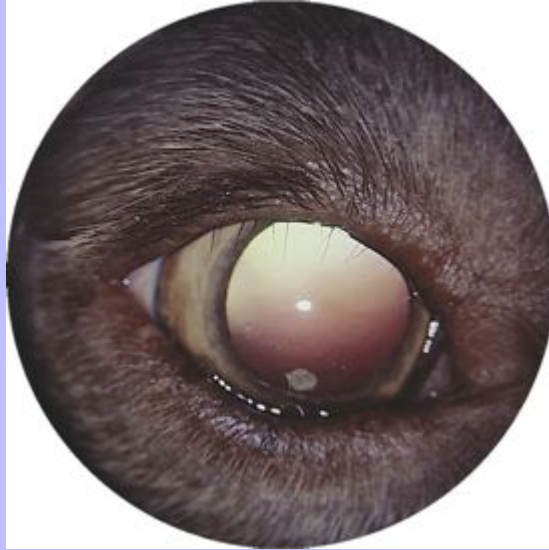

Figure 1-8 Distichia in a dog. The more central cilium is quite stout.



3

Figure 1-9 Fine distichia arising from the upper and lower eyelids and causing serous lacrimation.



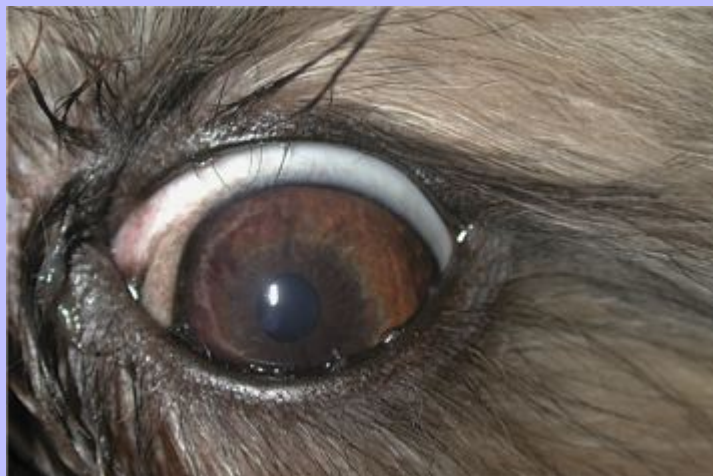

Figure 1-10 Tip of a solitary distichium emerging from the meibomian gland opening in a dog.



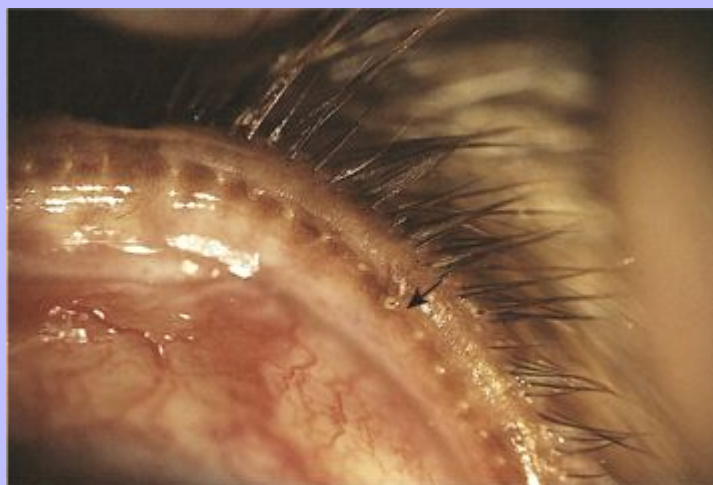

Color Atlas of Canine and Feline Ophthalmology

Figure 1-11 Single, stout upper eyelid distichium in the upper eyelid of a 7-year-old Labrador retriever.

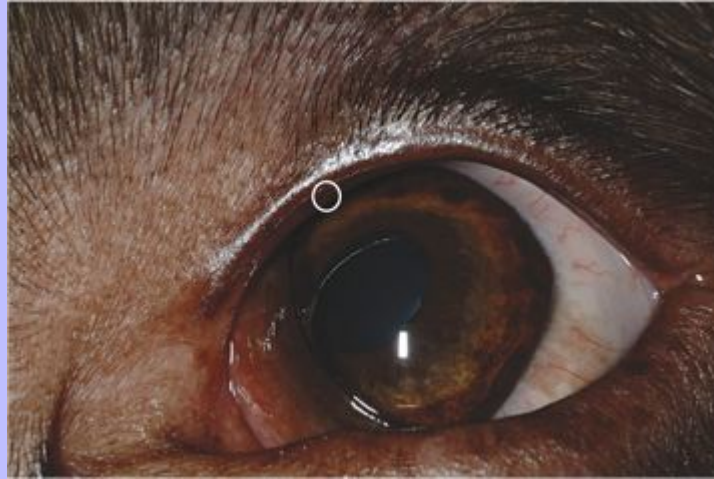

Figure 1-12 Small pigmented papilla on the conjunctival surface of the upper eyelid of a 10-year-old golden retriever. The dog had a history of a very painful eye and a nonhealing ulcer. The tip of an ectopic cilium was present in this papilla and protruded through the conjunctiva at the time of surgical removal. Ectopic cilia are abnormally positioned eyelid hairs that exit the conjunctival surface of the eyelid. They cause great discomfort and corneal ulcers that do not heal. Usually these cilia are found in young dogs but, as this case illustrates, can occur in dogs of all ages.



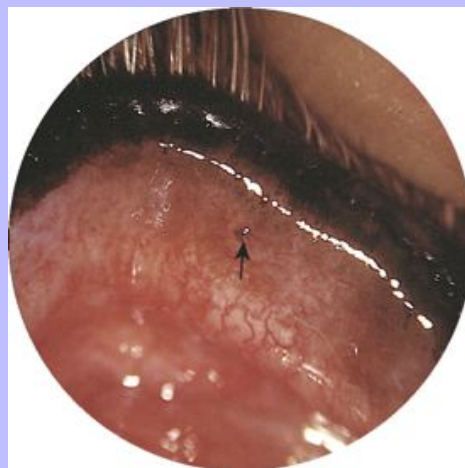

Figure 1-13 Chronic corneal ulcer with neovascularization and granulation caused by to an ectopic cilium, which is not shown in this photo.

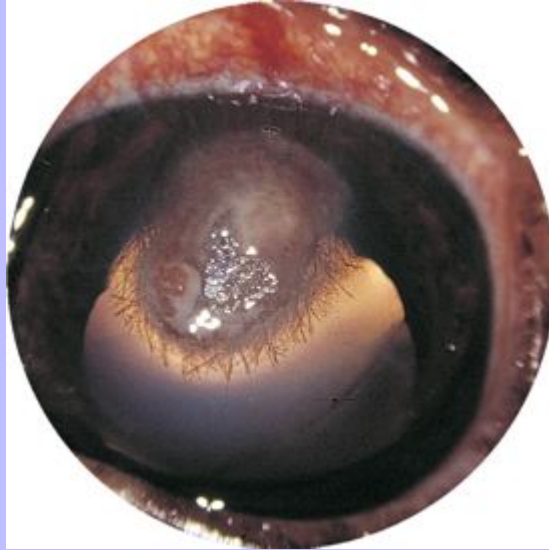

Figure 1-14 Lateral entropion of upper and lower eyelids in a German shorthaired pointer. Entropion is the rolling in of an eyelid. Haired skin then comes in contact with the corneal surface, which leads to chronic corneal ulcers and scarring. In this dog the eyelid disease has caused corneal ulceration, neovascularization, and granulation.



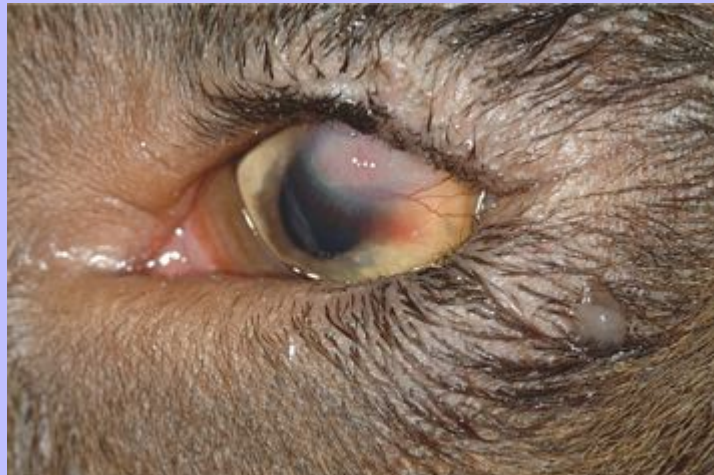

Color Atlas of Canine and Feline Ophthalmology

Figure 1-15 A-B **A**, Left and **B**, right eyes of a dog with entropion of the right eye. The entire length of the eyelid margin is seen in the left eye, but in the right eye the lateral part of the eyelid is not seen. Lateral eyelid hairs contact the cornea, causing ocular irritation, retraction of the globe, and protrusion of the third eyelid.



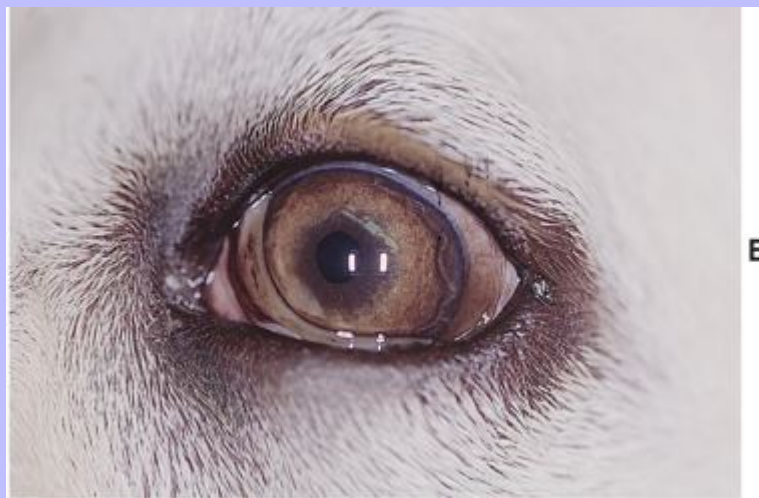

Figure 1-16 Entropion of the lower eyelid. The eyelid margin cannot be seen, and hairs from the lower eyelid are in contact with the cornea.



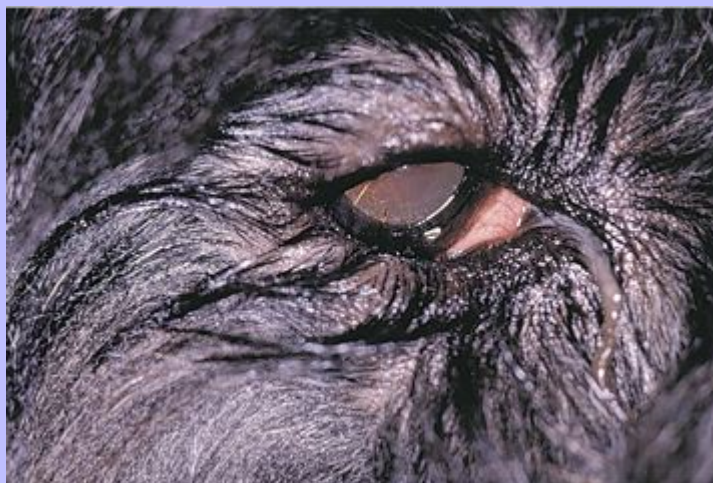

Figure 1-17 Upper and lower eyelid entropion with secondary pigmentary keratitis in a chow chow. (Courtesy Dr. Robert Playter.)



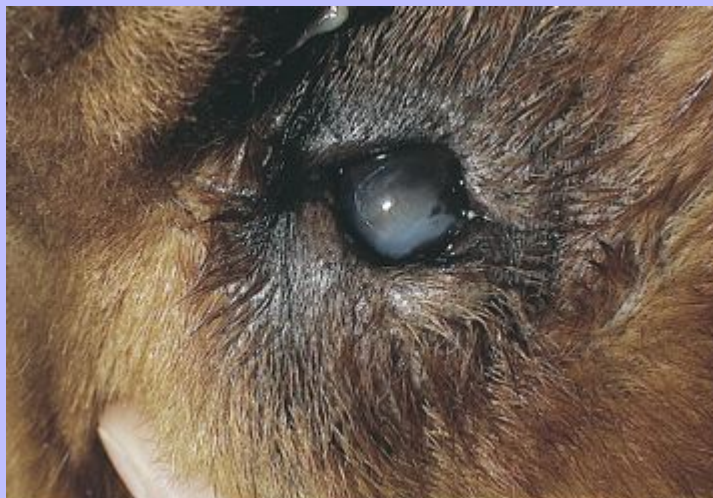

Color Atlas of Canine and Feline Ophthalmology

Figure 1-18 Bilateral severe entropion in a Shar-Pei.



Figure 1-19 Lower eyelid entropion occurring laterally in a dog. The dog also has a V-shaped upper eyelid, indicating poor conformation of the upper lid.



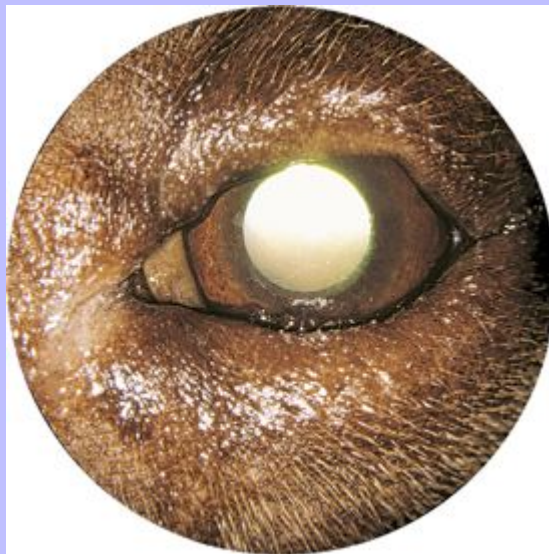

6

Figure 1-20 Upper and lower eyelid entropion in a shar-pei.



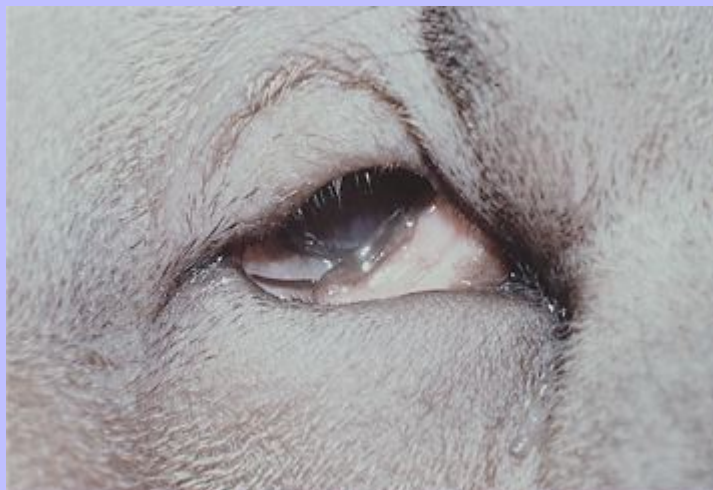

Figure 1-21 Bilateral upper and lower eyelid entropion in a chow chow.



Color Atlas of Canine and Feline Ophthalmology

Figure 1-22 Entropion and trichiasis of the lower eyelid in a cat, which have caused chronic keratitis.



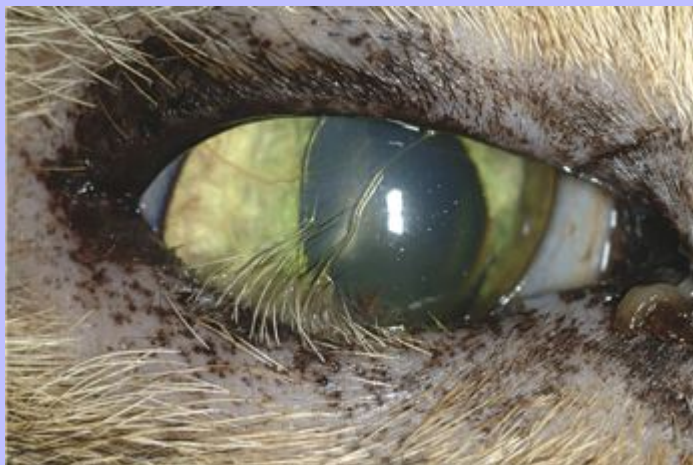

Figure 1-23 Lower eyelid entropion in a dog.



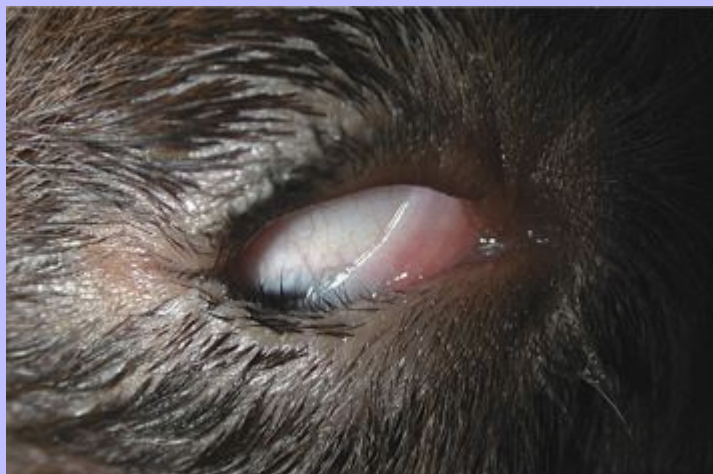

7

Figure 1-24 Bilateral lower eyelid ectropion occurring centrally, and entropion laterally, in a Dogue de Bordeaux. Ectropion is the outward rolling of an eyelid (usually the lower eyelid).



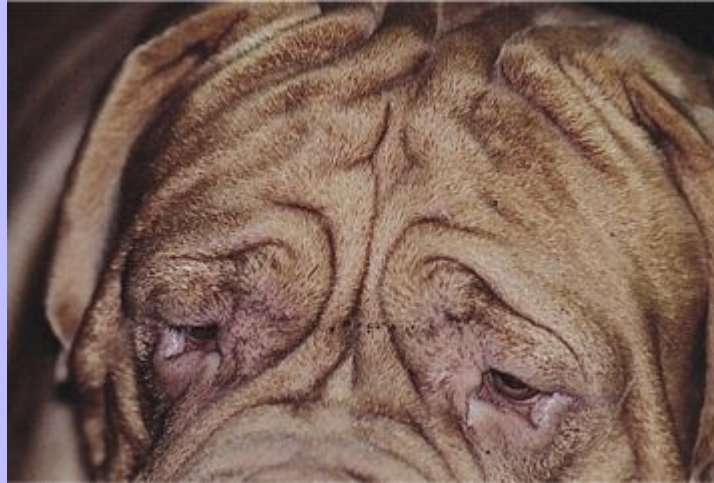

Figure 1-25 Close-up of the dog in [Figure 1-24](#). Bilateral lower eyelid ectropion is occurring centrally and entropion laterally. Corneal neovascularization is present secondary to the eyelid malformations.



Color Atlas of Canine and Feline Ophthalmology

Figure 1-26 Medial entropion and trichiasis in a pug, with resulting nasal keratitis and pigmentation.



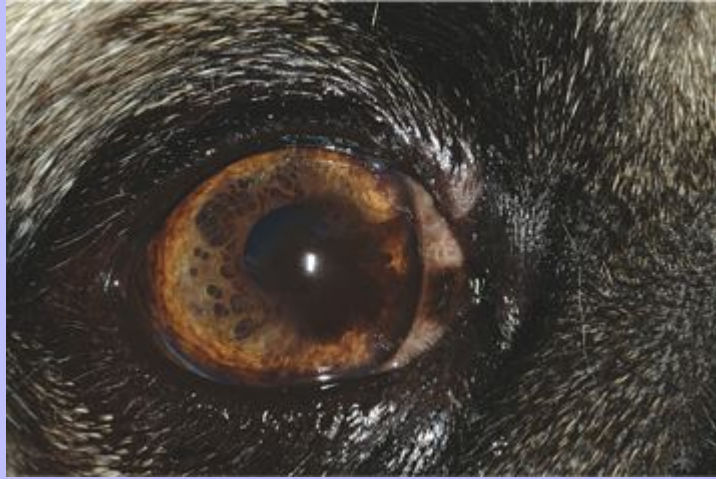

Figure 1-27 Cat with bilateral combined eyelid agenesis, entropion, and trichiasis, which have caused keratitis. Trichiasis is a condition in which normal eyelid hair is in contact with the cornea despite the absence of entropion on that eyelid.



8

Figure 1-28 V-shaped upper eyelid, indicating conformational abnormality, and distichia of the lower eyelid in a Great Dane.



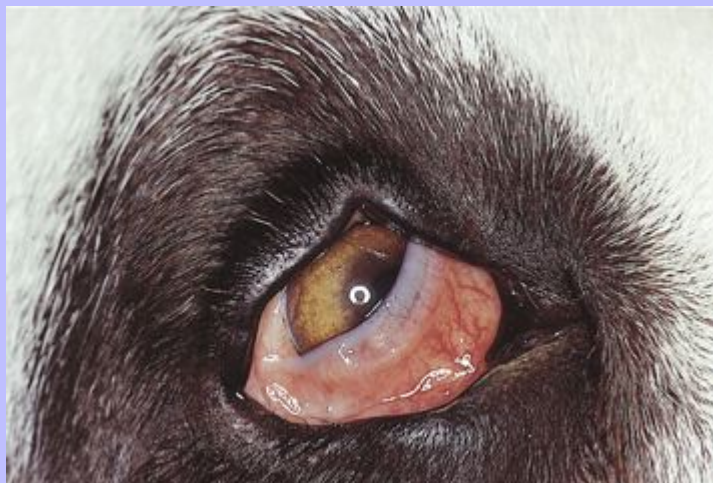

Figure 1-29 Ectropion of the lower eyelid (and unrelated immature cataract) in an 8-year-old Saint Bernard.



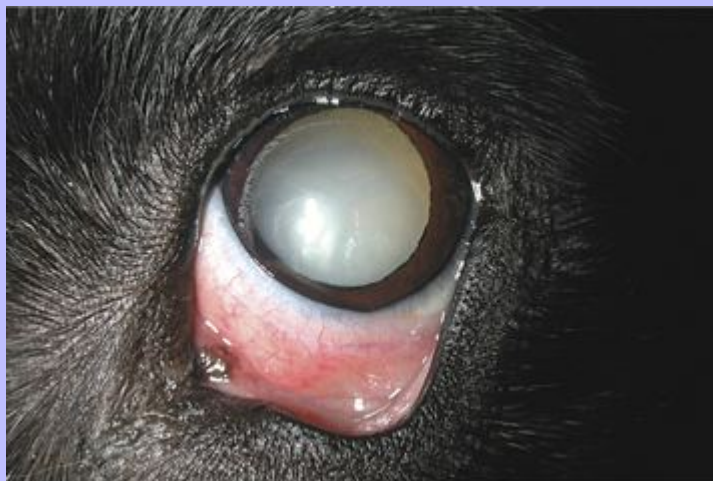

Color Atlas of Canine and Feline Ophthalmology

Figure 1-30 Bilateral macropalpebral fissure and a shallow orbit in a pug. Exposure and poor blinking have resulted in keratitis and pigmentation.



Figure 1-31 Facial folds are rubbing the cornea in this Pekingese. Upper eyelid trichiasis is present. Pigmentary keratitis has resulted from the rubbing of these hairs. Facial folds are found in most brachycephalic breeds; if the hairs touch the cornea and cause pathologic problems, the facial folds can be removed surgically. (Courtesy Dr. Robert Playter.)



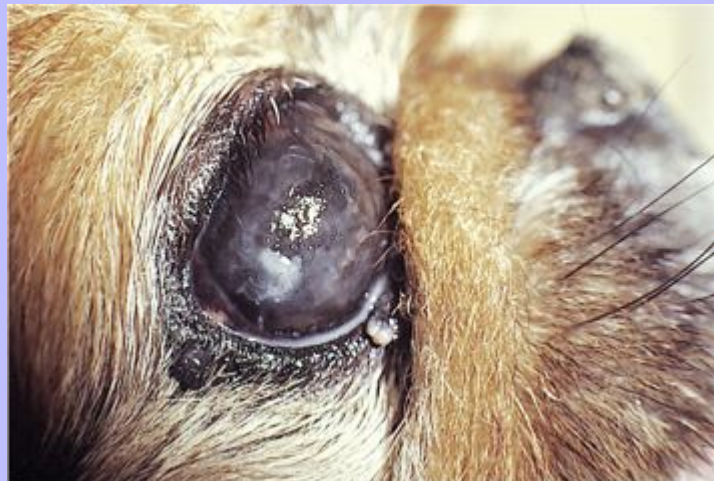

9

Figure 1-32 Trichiasis of the upper eyelid in an 11-year-old golden retriever. Trichiasis is often seen in older dogs when eyelid muscles have become lax with age.



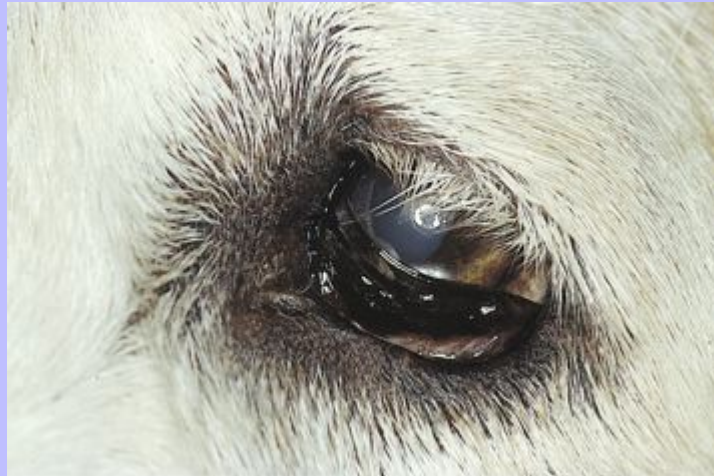

Figure 1-33 Ankyloblepharon (the physiologic fusion of eyelids in newborn pups and kittens). The upper and lower eyelids of this 10-day-old puppy are still partially fused together laterally. The eyelids open in dogs and cats at approximately 14 days of age.



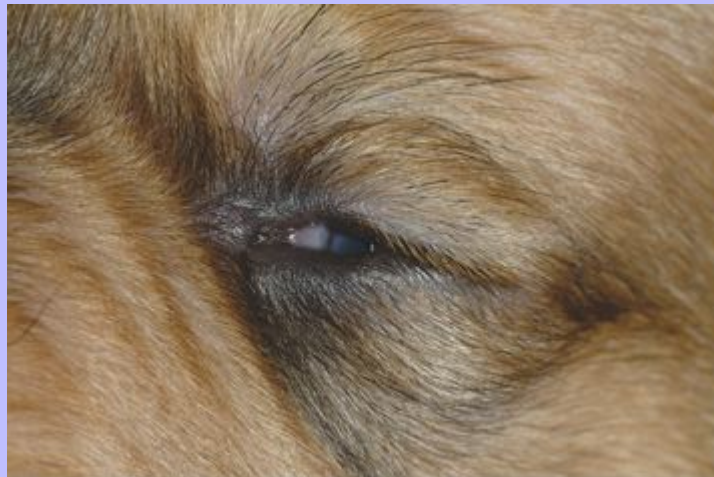

Color Atlas of Canine and Feline Ophthalmology

Figure 1-34 Ankyloblepharon with bacterial infection beneath the closed eyelids of a week-old puppy. This condition is also known as *ophthalmia neonatorum*.



Figure 1-35 Same puppy as shown in [Figure 1-34](#). Purulent material is expressed during gentle separation of the upper and lower eyelids, allowing drainage of pus and application of antibiotic to the eye.



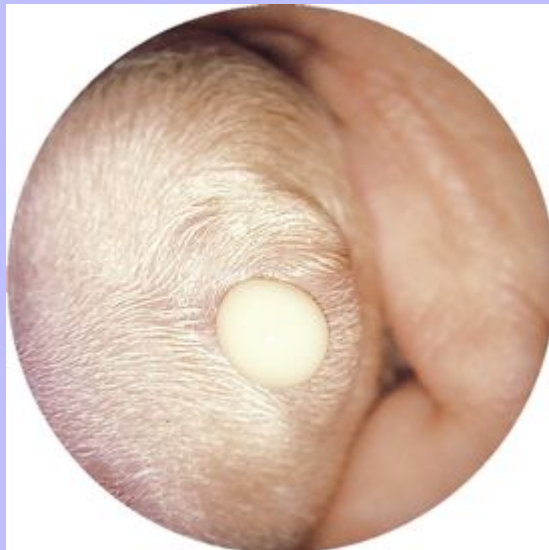

10

Color Atlas of Canine and Feline Ophthalmology

11

Figure 1-36 Same puppy as shown in [Figures 1-34 and 1-35](#) after the eyelids have been opened.

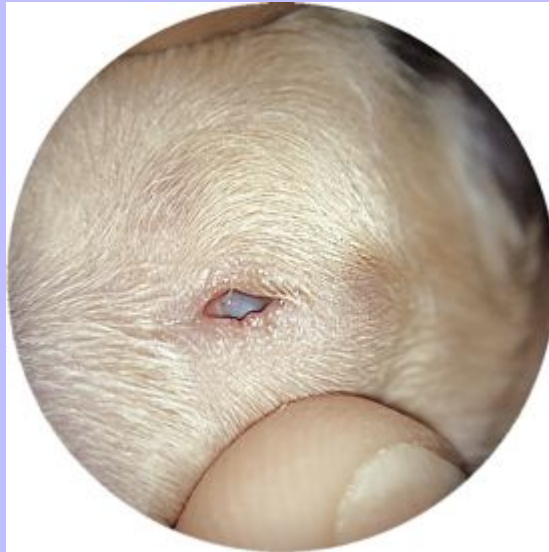

Figure 1-37 Bacterial blepharitis in a dog. Mucoid discharge, thickening, erythema, and erosion of the mucocutaneous junction of the eyelids are present. Bacteria cultured from eyelids in dogs with blepharitis are often common commensals. These dogs possibly have impaired immunity, which allows the commensals to become pathogenic. Systemic antibacterial drugs are needed to treat affected dogs.



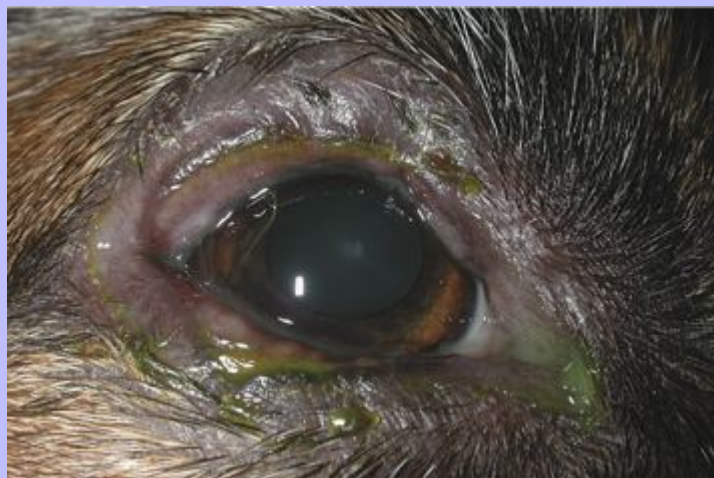

Color Atlas of Canine and Feline Ophthalmology

Figure 1-38 Focal area of blepharitis on the upper eyelid of a puppy. Such blepharitis represents a small abscess in the eyelid margin. Redness, swelling, and some discomfort are present. (Courtesy Dr. Robert Playter.)



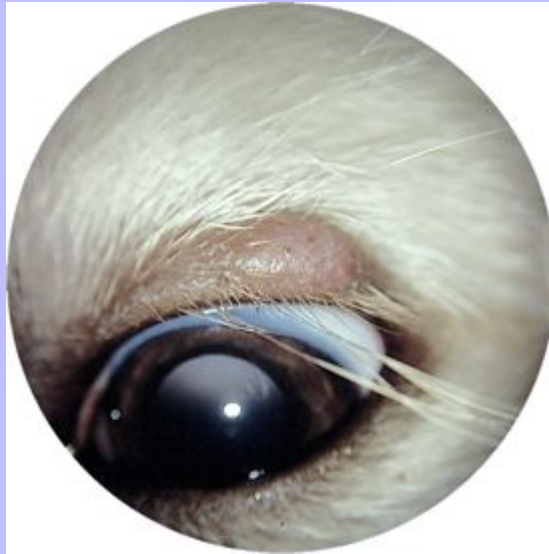

Figure 1-39 Bilateral blepharitis in a golden retriever puppy. Thickening and swelling of eyelids and increased lacrimation are present.



11

Figure 1-40 Meibomianitis (view from conjunctival surface)—blepharitis in which the meibomian glands are affected.

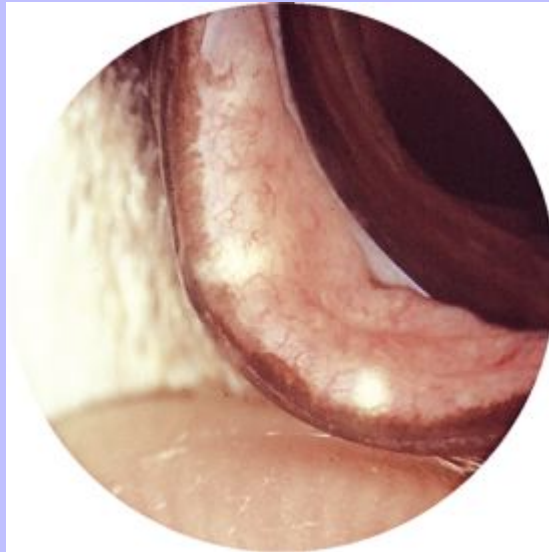

Figure 1-41 Meibomianitis. (Courtesy Dr. Robert Playter.)



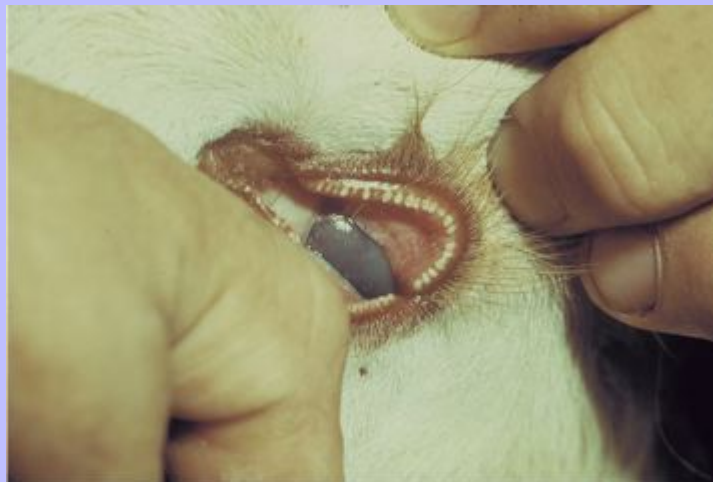

Color Atlas of Canine and Feline Ophthalmology

Figure 1-42 Abscessed meibomian gland. (Courtesy Dr. Robert Playter.)



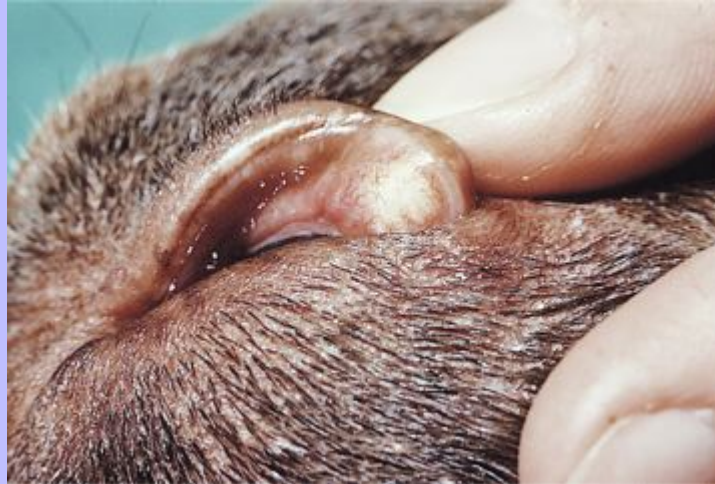

Figure 1-43 Bilateral blepharitis with redness, swelling, and excoriation in a 3-month-old puppy. Treatment consisted of oral cephalalexin and prednisone.



Color Atlas of Canine and Feline Ophthalmology

Figure 1-44 Close-up of the dog in [Figure 1-43](#) showing redness, swelling, and excoriation from the blepharitis.



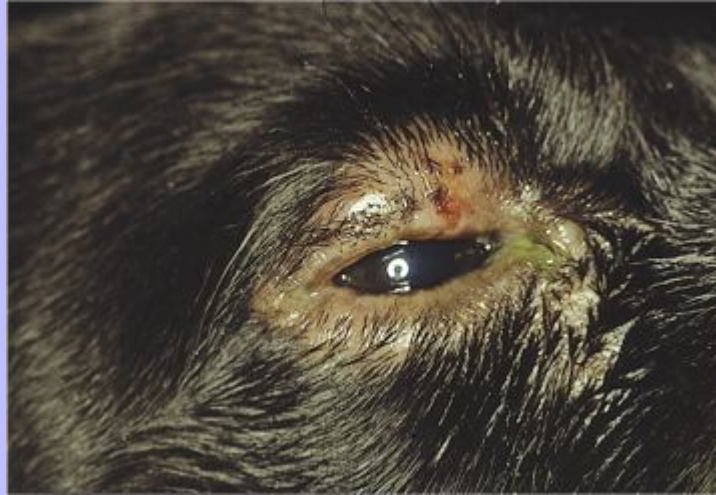

12

Figure 1-45 Blepharitis in a dog, with redness, swelling, and hair loss.



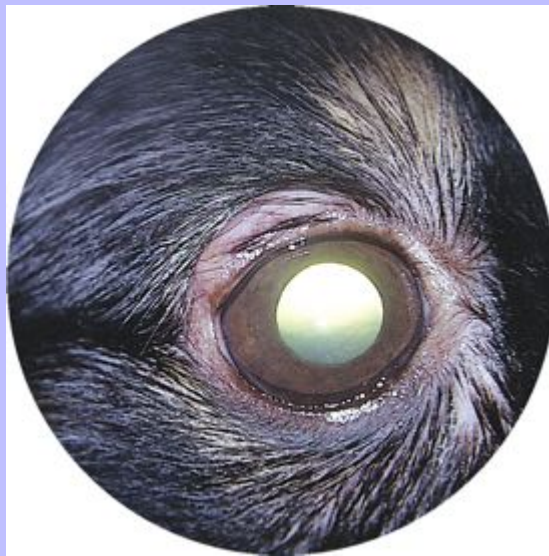

13

Color Atlas of Canine and Feline Ophthalmology

Figure 1-46 German shepherd crossbreed with staphylococcal blepharitis and dermatitis around the muzzle.



Figure 1-47 Bilateral blepharitis in a dog. The disorder was suspected to have an autoimmune cause.





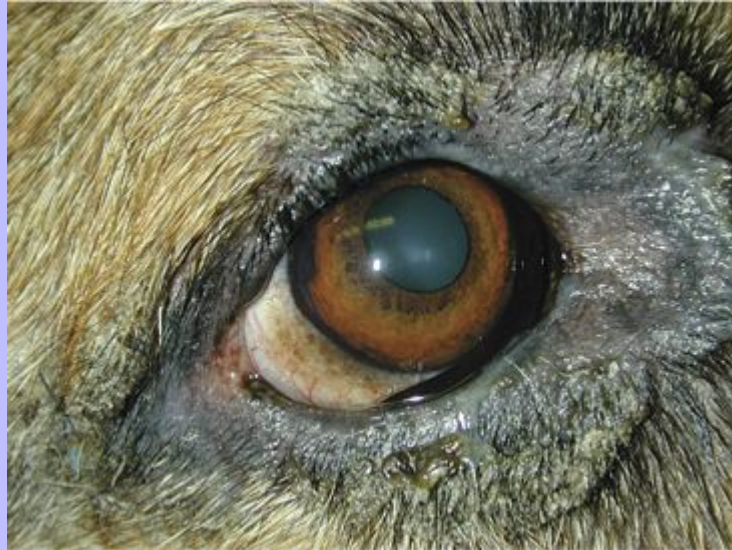

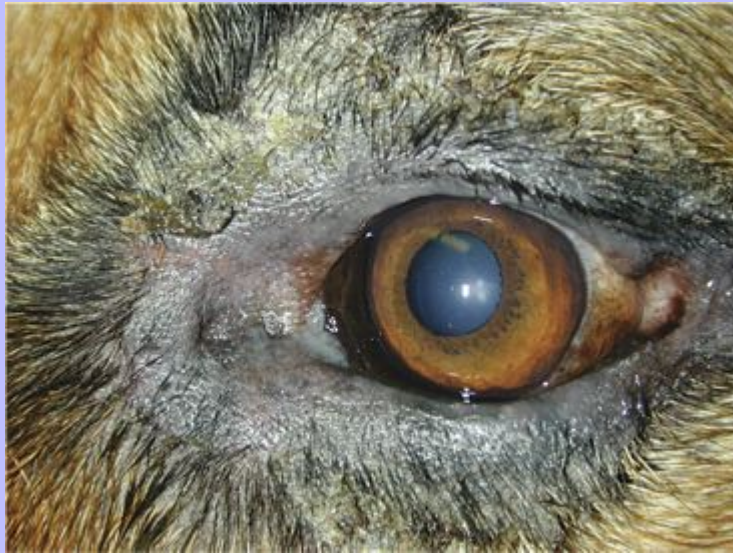

13

Figure 1-48 Staphylococcal blepharitis in a 5-year-old mixed-breed dog, which responded to treatment with cephalexin and low-dose prednisone.

14



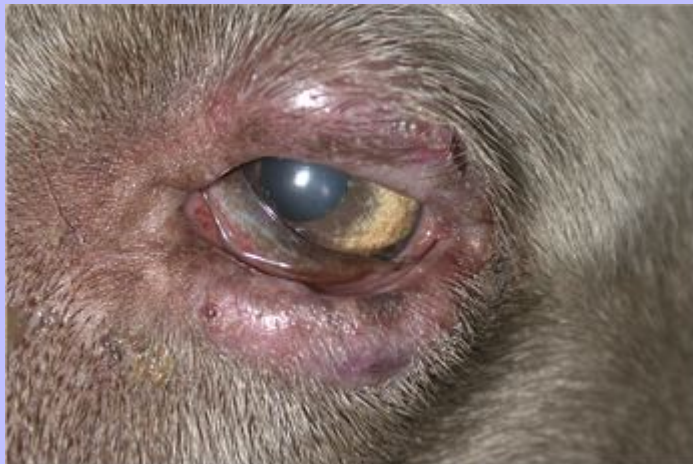

Color Atlas of Canine and Feline Ophthalmology

Figure 1-49 Sebaceous adenoma on the upper eyelid; blepharitis on the lower eyelid. A mass is present on the skin of the medial canthus. Eyelid sebaceous adenomas are the most common eyelid tumors seen in dogs.



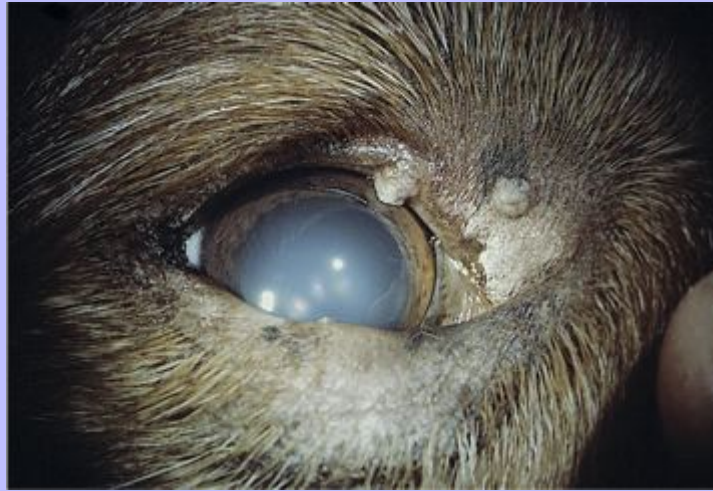

Figure 1-50 Sebaceous adenoma on the upper eyelid of a Lhasa apso.



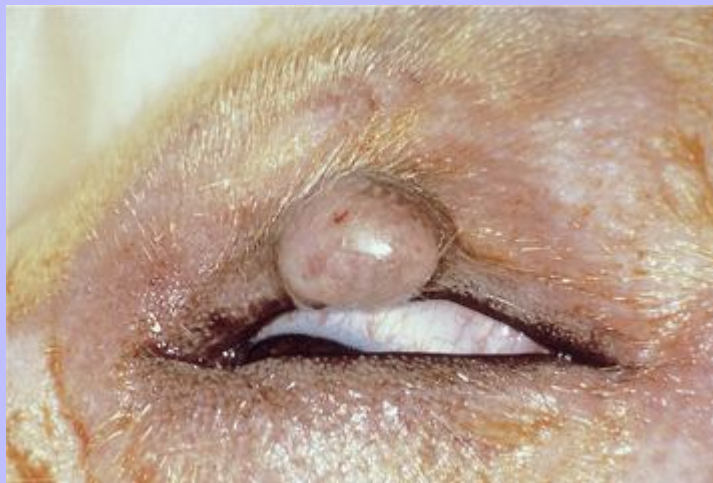

Color Atlas of Canine and Feline Ophthalmology

Figure 1-51 Erosive squamous cell carcinoma in the medial canthus of a 10-year-old Boston terrier.



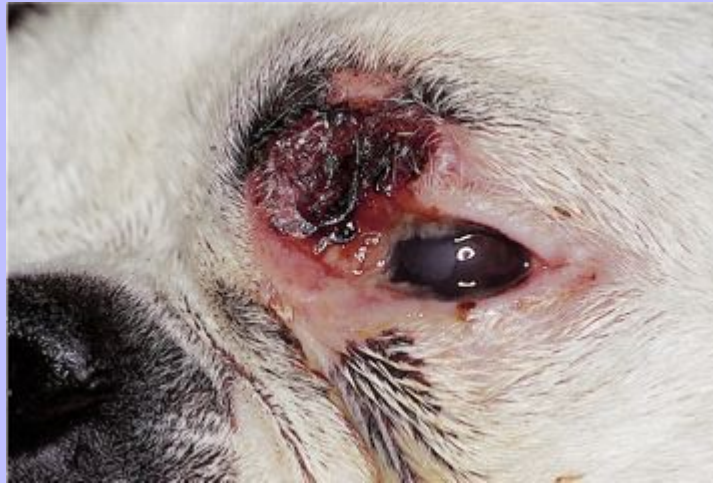

14

Figure 1-52 Malignant melanoma involving the medial canthus of a dog. (Courtesy Dr. Dennis Brooks.)



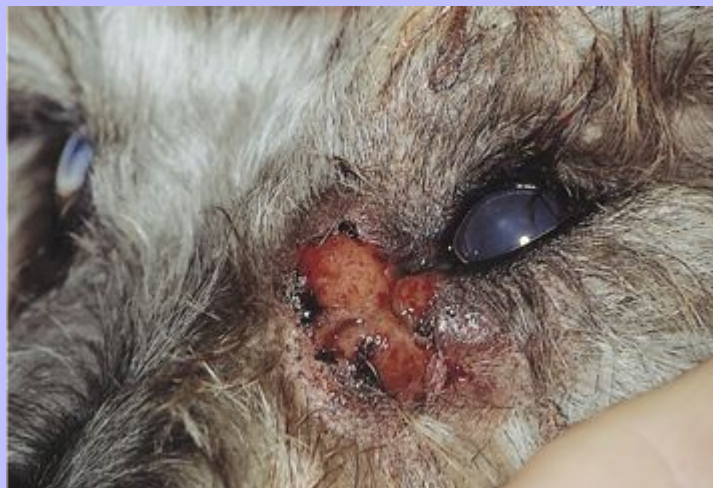

15

Color Atlas of Canine and Feline Ophthalmology

Figure 1-53 Meibomian gland adenoma of the upper eyelid of a dog.



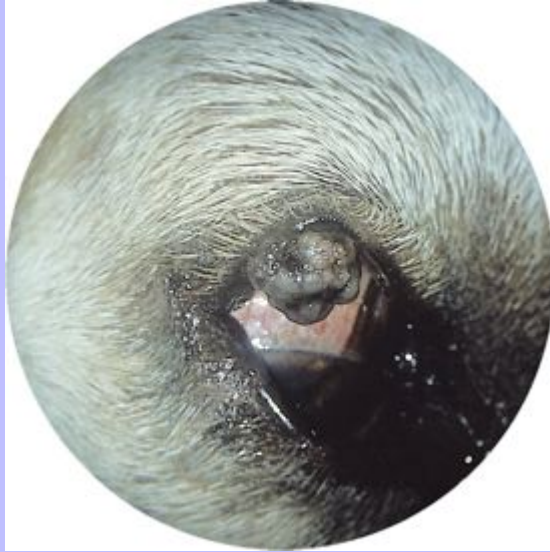

Figure 1-54 Papilloma of a dog's eyelid.



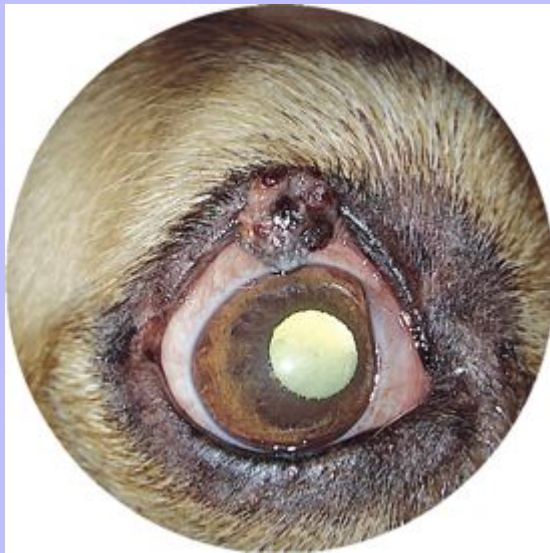

Color Atlas of Canine and Feline Ophthalmology

Figure 1-55 Adenocarcinoma of the upper lid of a dog.



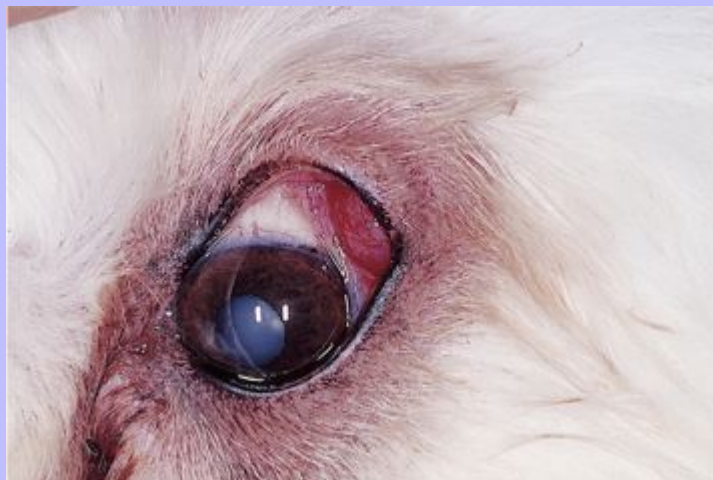

15

Figure 1-56 Eyelid melanoma.



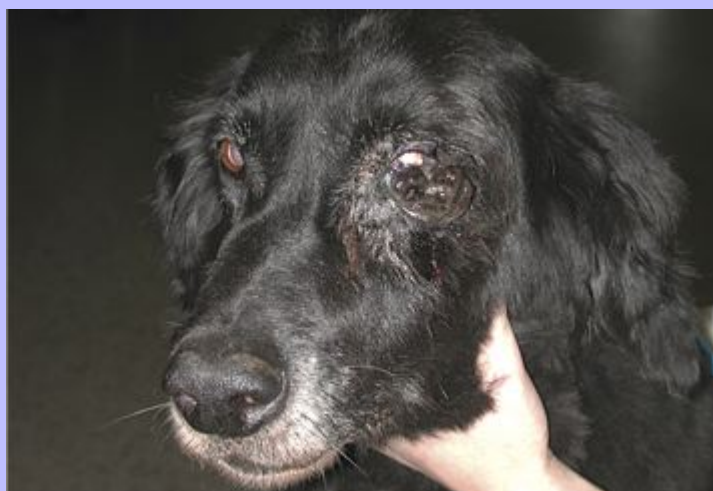

16

Color Atlas of Canine and Feline Ophthalmology

Figure 1-57 Squamous cell carcinoma eroding the lower eyelid of a white cat.



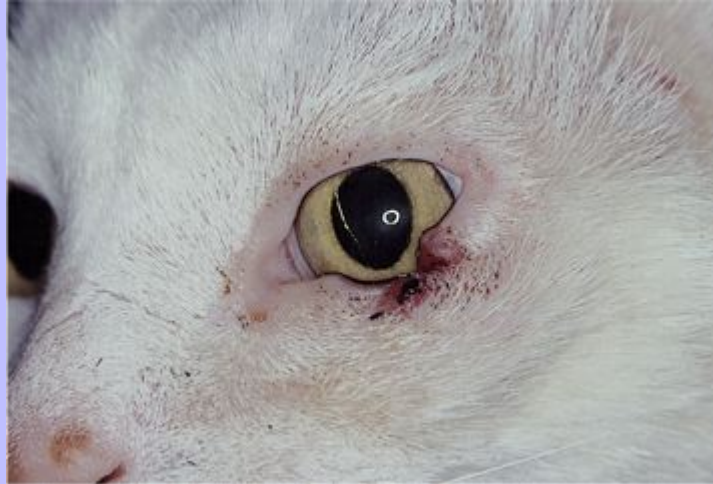

Figure 1-58 Mast cell tumor of the medial canthus of a cat.

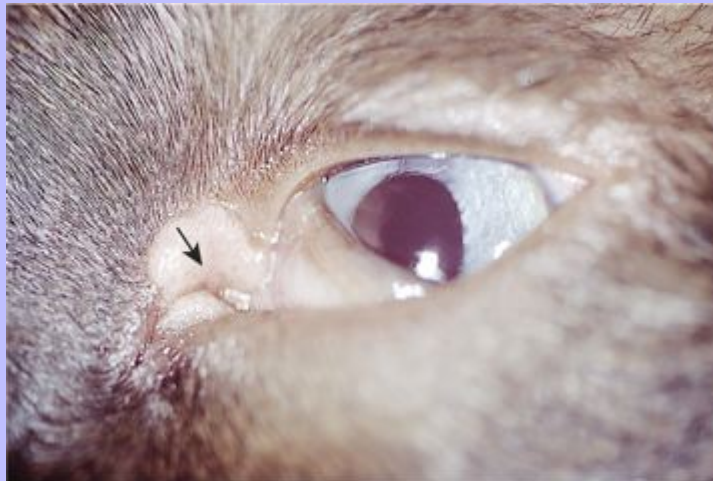

Figure 1-59 Mast cell tumor involving the medial canthus of a cat.



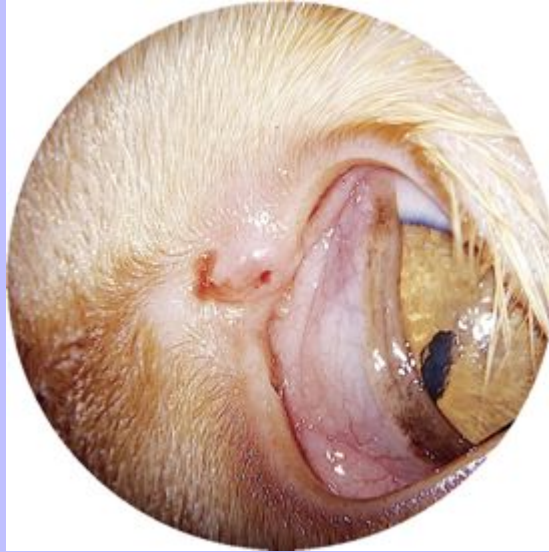

Color Atlas of Canine and Feline Ophthalmology

2 Chapter 2 Conjunctiva

17

2.1 INTRODUCTION

The conjunctiva is a highly vascular layer on the surface of the eye and eyelids. It functions in some respects as a lymph node does, reacting to antigens to which the ocular surface is exposed. The most frequently diagnosed condition is conjunctivitis, which may have various causes (e.g., infectious, allergic). Infectious conjunctivitis and its sequelae are seen commonly in cats. Conjunctival lesions in dogs and cats, including neoplasia, are illustrated in this chapter.

Figure 2-1 Dermoid arising from the dorsal conjunctiva in a 5-month-old Siamese cat. A dermoid is an occurrence of normal, haired skin in an abnormal location. Dermoids are found on eyelid margins, conjunctiva, and corneas.



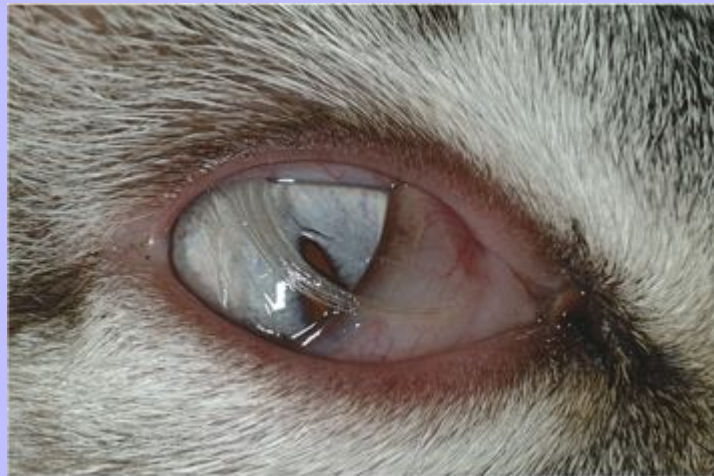

Figure 2-2 Large conjunctival dermoid in a young dog. Most of the dermoid is not haired.



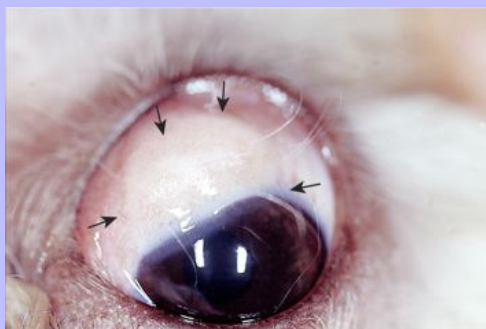

17

Figure 2-3 Severe herpesvirus conjunctivitis in a cat. Note the marked conjunctival swelling (chemosis) and pseudodiphtheritic membrane formation.



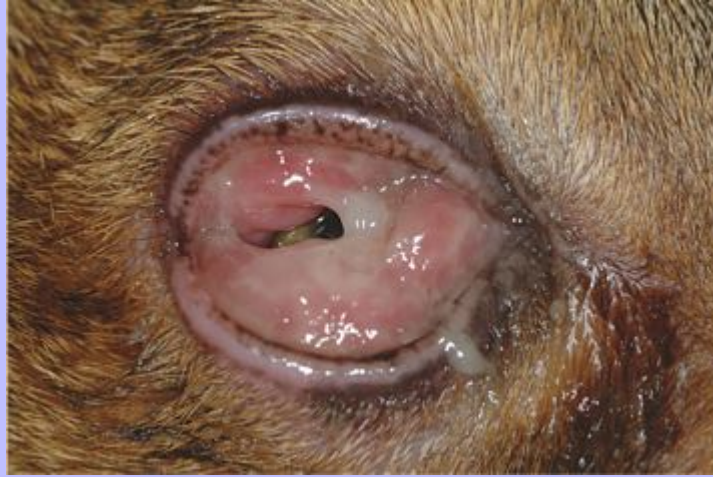

Figure 2-4 Conjunctivitis with chemosis and petechia in a cat with herpesvirus infection.



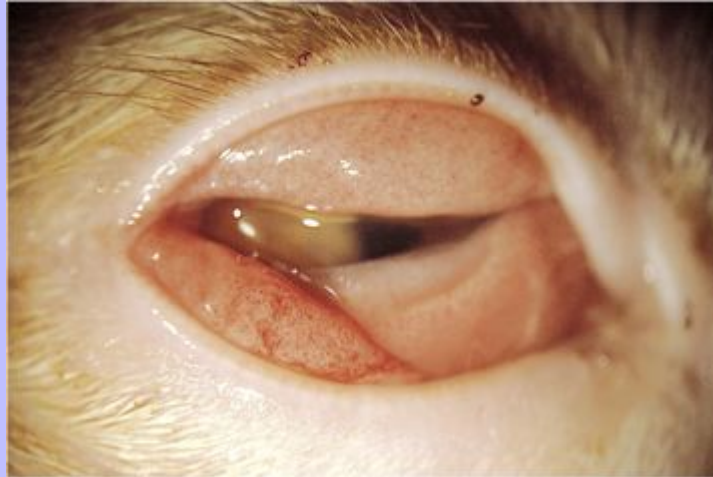

Color Atlas of Canine and Feline Ophthalmology

Figure 2-5 Conjunctivitis associated with feline herpesvirus infection in an adult cat. Chemosis, conjunctival injection, and mild mucopurulent ocular discharge are present.



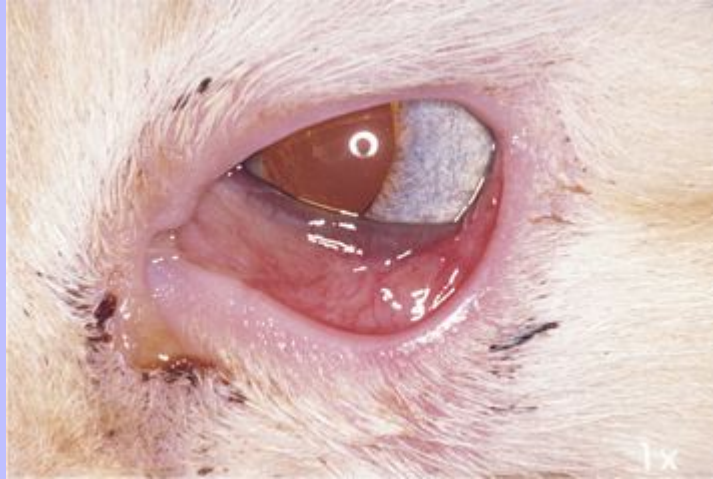

Figure 2-6 Conjunctivitis associated with feline herpesvirus infection in a cat. Upper respiratory tract infection, chemosis, conjunctival injection, and mucopurulent ocular discharge are present.



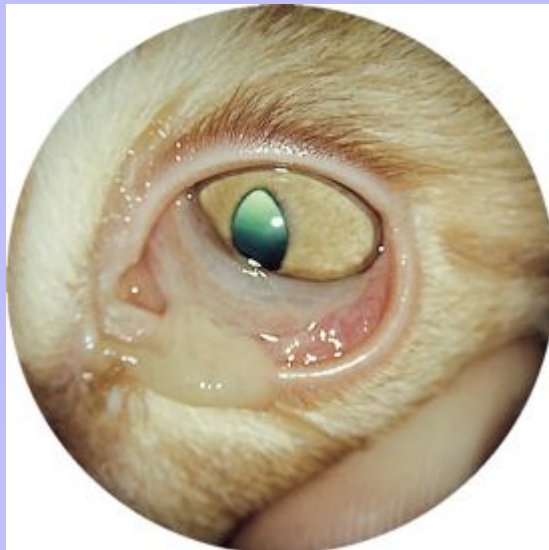

18

Figure 2-7 Symblepharon caused by a resolved herpesvirus infection in a cat. A symblepharon is an adhesion between structures of the eye; in this case an adhesion exists between the bulbar surface of the nictitans and the cornea.

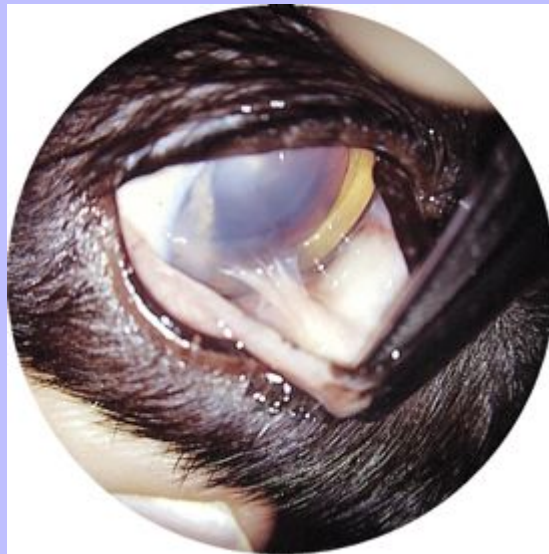

Figure 2-8 Epiphora resulting from a symblepharon and scarring of the nasolacrimal duct as a consequence of feline herpesvirus infection in a young cat. Note the tear staining on the right side of the face.

Color Atlas of Canine and Feline Ophthalmology

Figure 2-9 Cat with acute experimental chlamydiosis. Mucoïd discharge and injected and edematous conjunctiva are present. (Courtesy Dr. Ralph Woodland.)



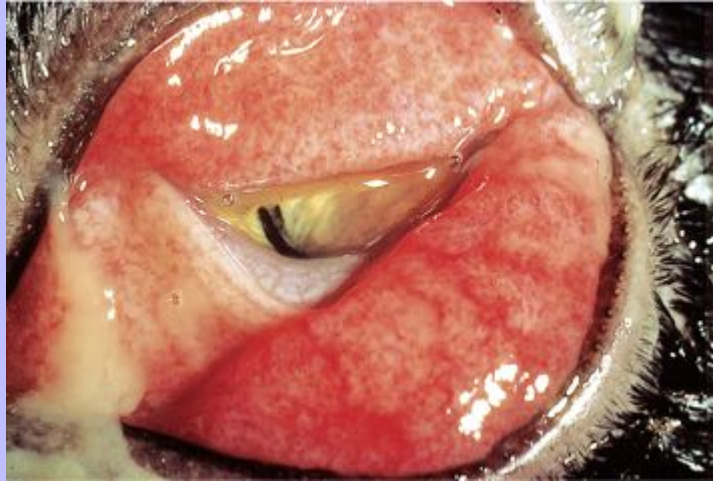

Figure 2-10 Cat with acute experimental chlamydiosis. Injected conjunctiva is present, with lymphoid follicles on bulbar surface of nictitans. (Courtesy Dr. Ralph Woodland.)



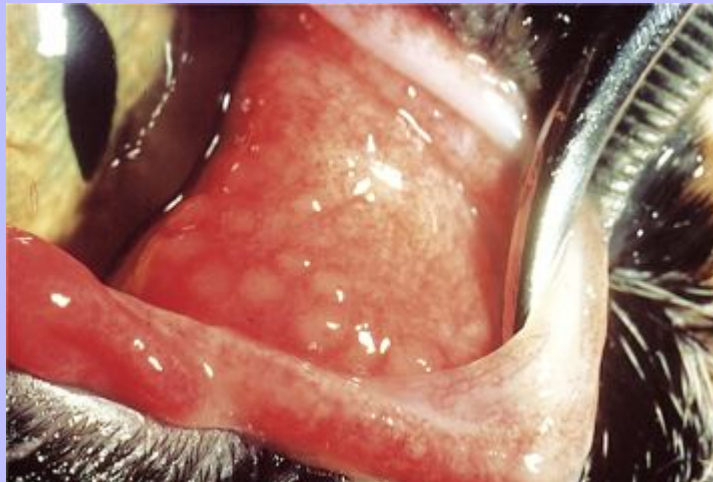

19

Figure 2-11 Conjunctivitis (chemosis and conjunctival injection with periocular erythema and tear staining) resulting from chlamydial infection. (Courtesy Dr. Robert Playter.)

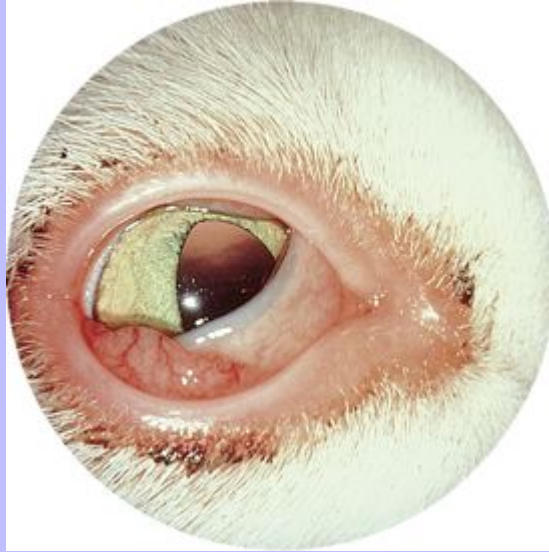

Figure 2-12 Eosinophilic conjunctivitis in a cat.



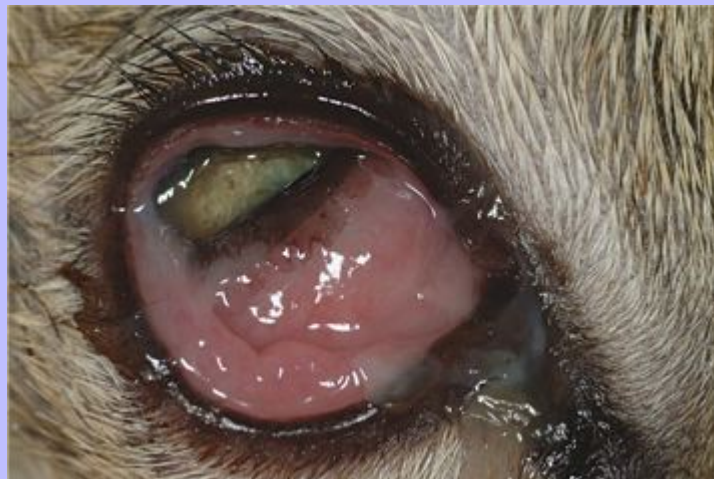

Color Atlas of Canine and Feline Ophthalmology

Figure 2-13 Dog that was bitten in the conjunctiva by a pygmy rattlesnake.



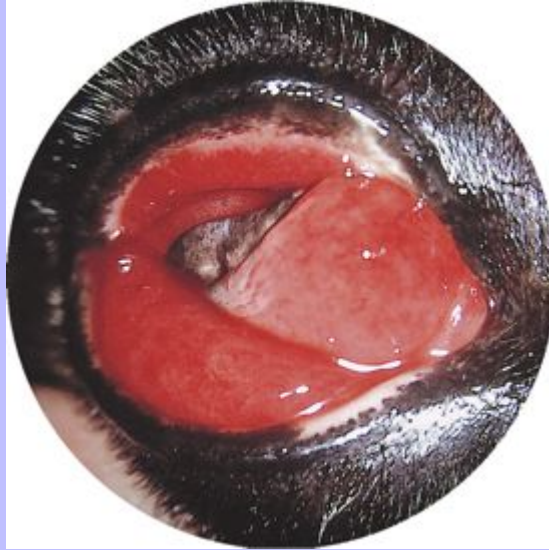

Figure 2-14 Follicular conjunctivitis of the anterior surface of the nictitans. Lymphoid follicles are seen on both sides of the nictitans and occasionally on the bulbar and eyelid conjunctiva. A mucoid conjunctivitis accompanies this disease. Allergic reactions are postulated to be the cause. (Courtesy Dr. Robert Playter.)



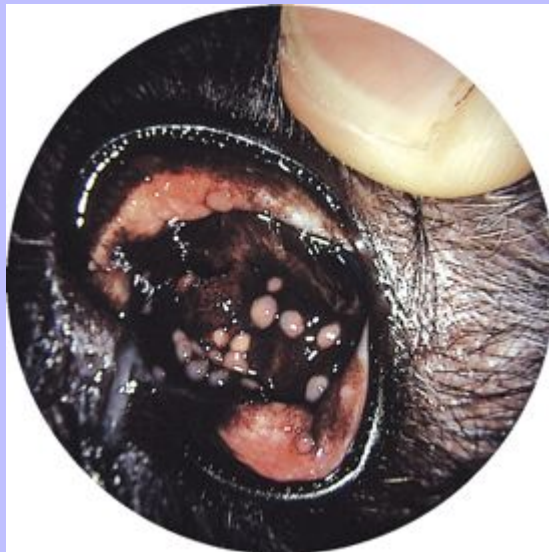

20

Figure 2-15 Subconjunctival plaque caused by subconjunctival injection of a long-acting corticosteroid preparation.

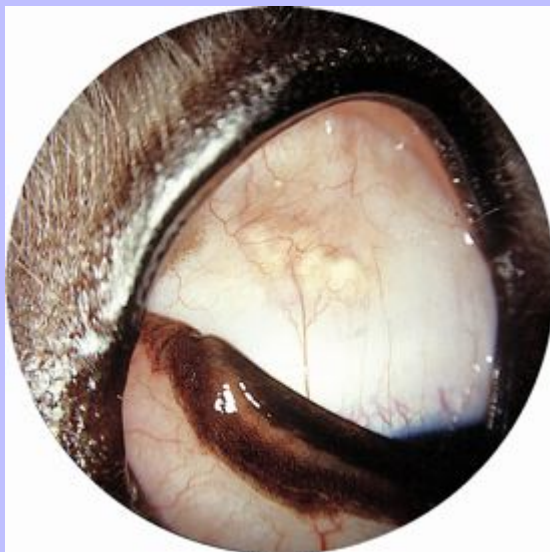

Figure 2-16 Multifocal conjunctival petechiae caused by immune-mediated thrombocytopenia.



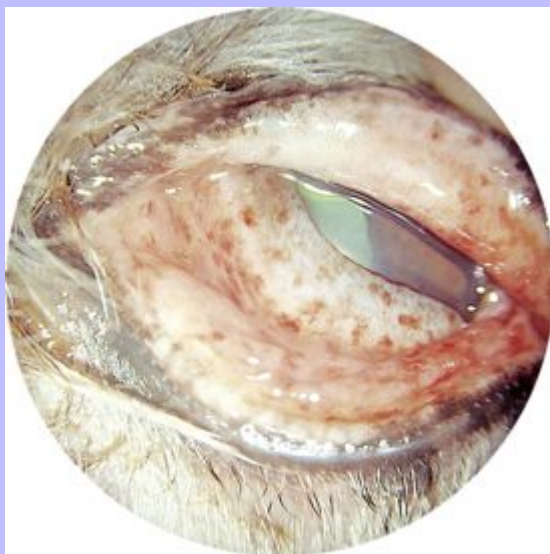

Color Atlas of Canine and Feline Ophthalmology

Figure 2-17 Thelazia in a dog's conjunctival sac. (Courtesy Dr. Dennis Brooks.)

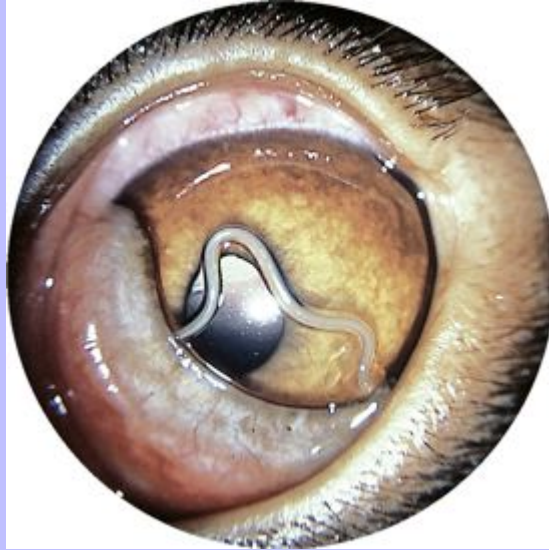

Figure 2-18 Traumatic subconjunctival hemorrhage.



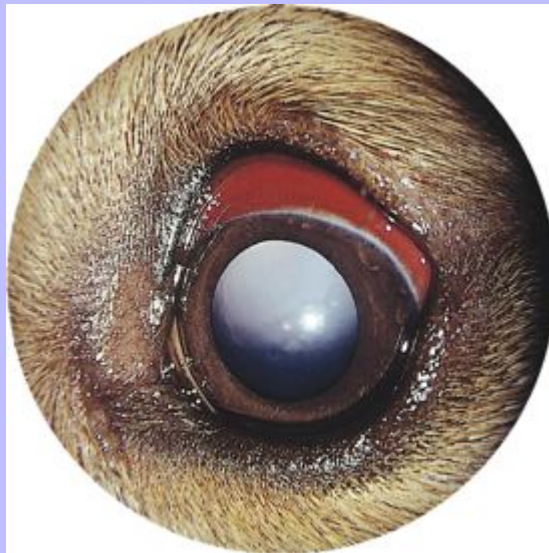

21

Figure 2-19 Icterus resulting from immune-mediated hemolytic anemia in an English cocker spaniel.

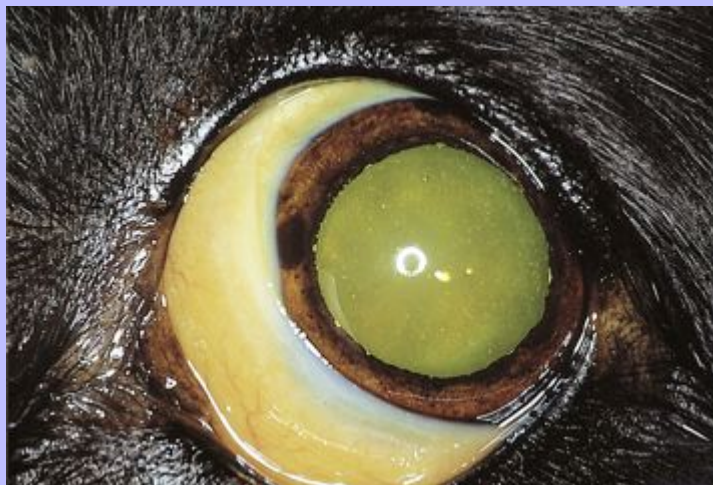

Figure 2-20 Conjunctival cyst in a dog.

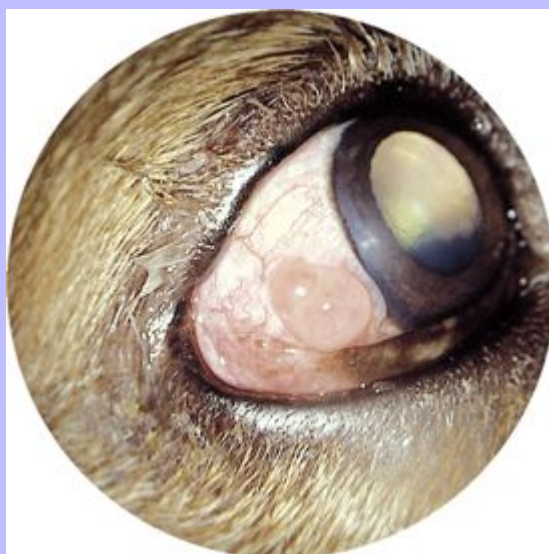

Color Atlas of Canine and Feline Ophthalmology

Figure 2-21 Conjunctival hemangioma in a dog.



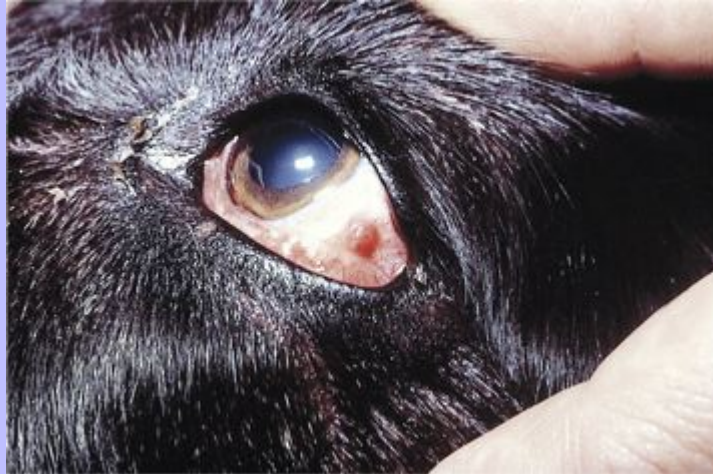

Figure 2-22 Conjunctival papilloma in a Lhasa apso.



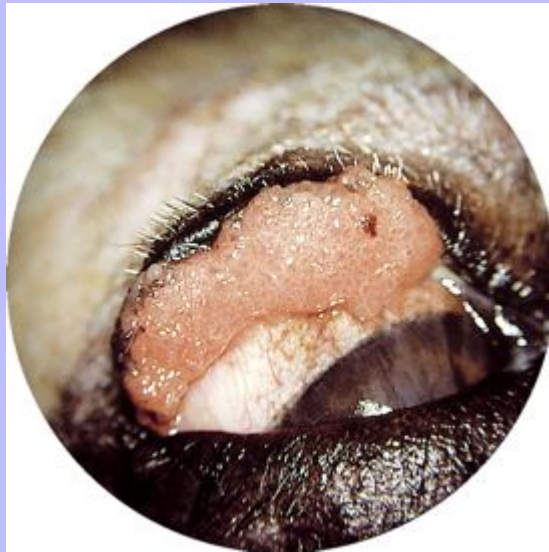

22

Figure 2-23 Conjunctival melanocytoma in a Labrador retriever involving the palpebral, bulbar, and third eyelid conjunctiva.



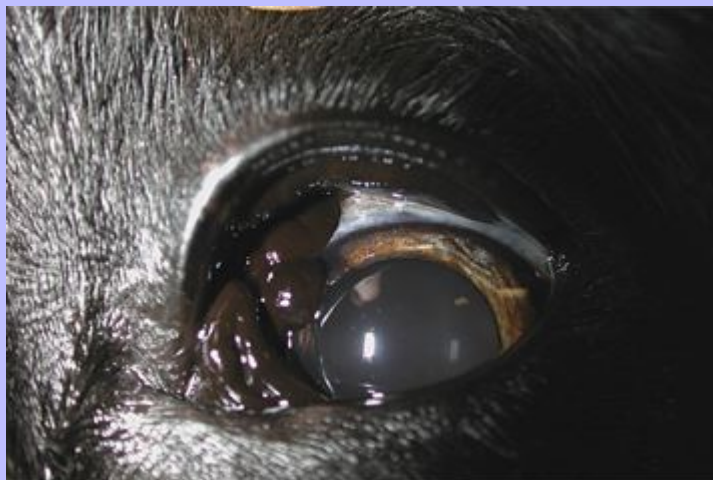

Figure 2-24 Conjunctival lymphosarcoma in the left eye of a cat. (Courtesy Dr. Nancy Bromberg.)



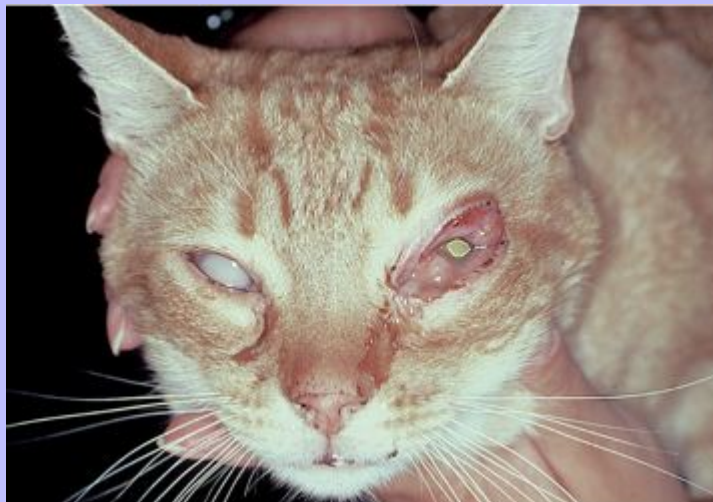

3 Chapter 3 Third Eyelid

3.1 INTRODUCTION

The third eyelid (membrana nictitans) is composed of a T-shaped cartilage with the third eyelid lacrimal gland at its base, entirely covered with conjunctiva. The third eyelid is often affected when conjunctivitis is present. Hereditary nictitans diseases in dogs, including scrolled cartilage and prolapsed gland of the third eyelid (cherry eye), are illustrated in this chapter. Other miscellaneous conditions affecting the nictitans also are shown.

Figure 3-1 Scrolled nictitans. Abnormalities of cartilage growth cause the nictitans to scroll outward rather than lying flat on the globe. Correction involves removal of the abnormal cartilage while preserving the conjunctiva of the nictitans. A breed predisposition to this condition exists. (Courtesy Dr. Robert Playter.)



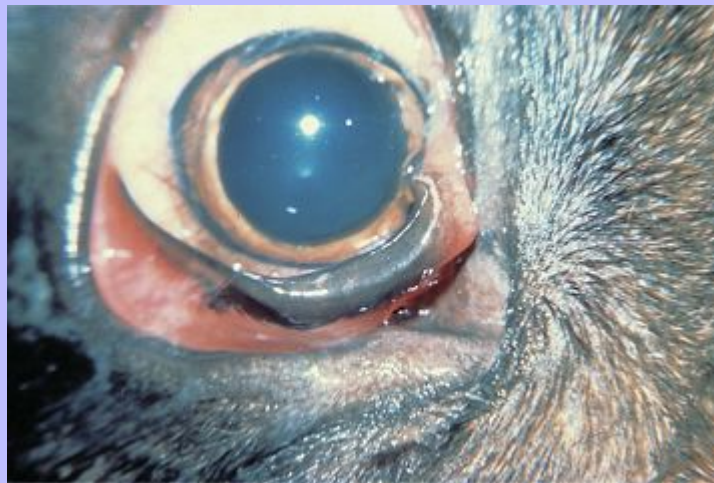

Color Atlas of Canine and Feline Ophthalmology

Figure 3-2 Scrolled nictitans. The middle of the T-piece of this cartilage is bent and can be seen in the medial canthus. The leading edge of the nictitans is hidden by the lower eyelid.



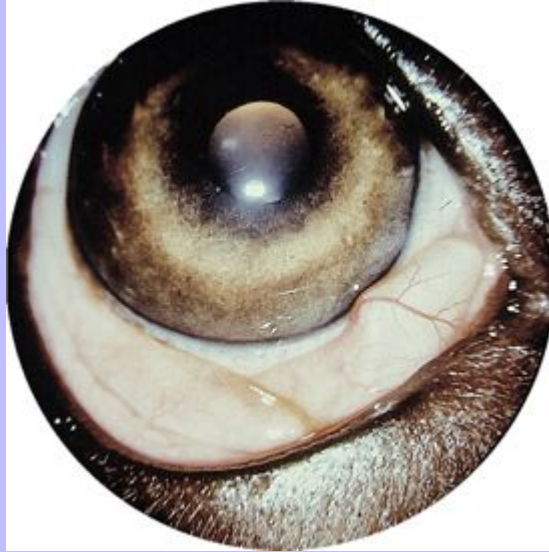

24

Figure 3-3 Scrolled nictitans. In dogs with a scrolled nictitans the third eyelid cannot be repositioned manually, in contrast to those with a cherry eye (prolapsed gland of the third eyelid; see [Figure 3-4](#)), which can be repositioned, at least temporarily.

25



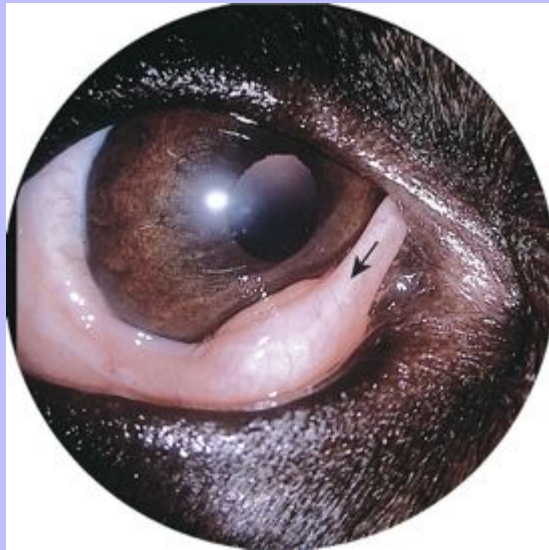

Color Atlas of Canine and Feline Ophthalmology

Figure 3-4 English bulldog puppy with bilateral cherry eye. A breed predisposition to this condition exists in bulldogs and other breeds. Treatment involves repositioning the gland and suturing it in place. Removal of the gland can lead to keratoconjunctivitis sicca (KCS), as can no repair.



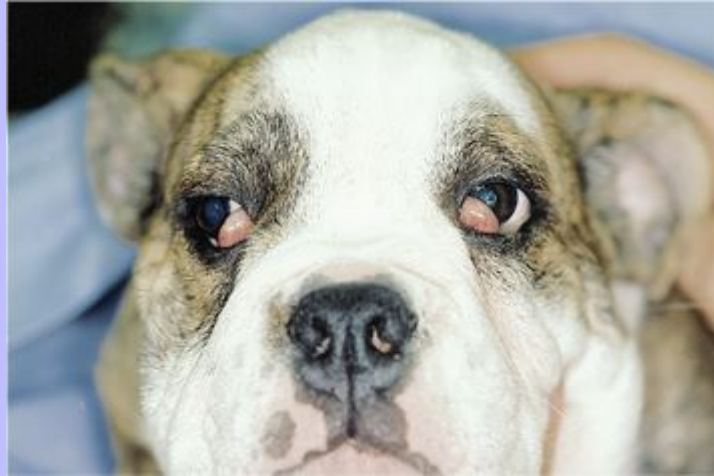

Figure 3-5 Cherry eye in an adult English bulldog.



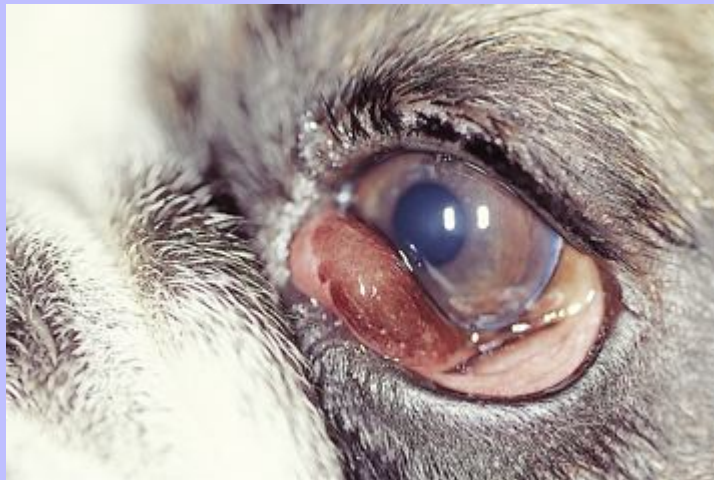

Color Atlas of Canine and Feline Ophthalmology

Figure 3-6 Cherry eye in a 2-year-old American cocker spaniel. Note the intumescent, hyperemic appearance of the gland, which can be seen through the bulbar surface of the third eyelid conjunctiva.



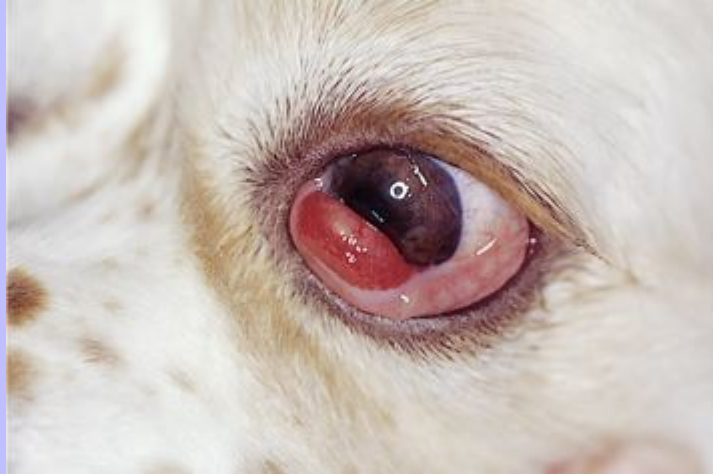

25

Figure 3-7 Cherry eye and facial fold or medial entropion in an English bulldog. The gland is enlarged, and lymphoid follicular enlargement is seen on the conjunctival surface.



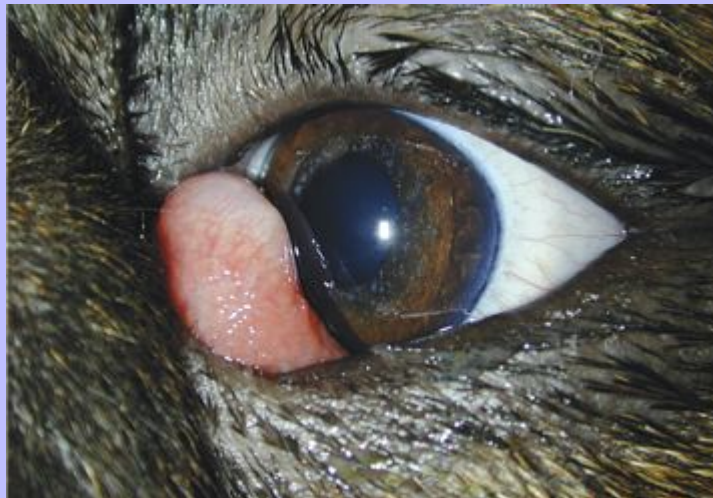

26

Color Atlas of Canine and Feline Ophthalmology

Figure 3-8 Cherry eye and follicular conjunctivitis in a dog.

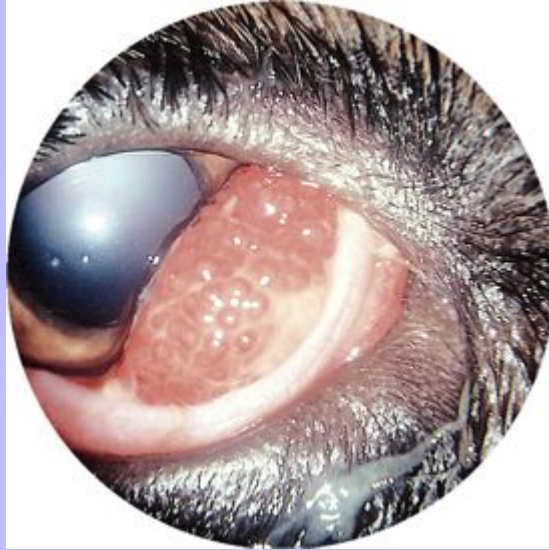

Figure 3-9 Eosinophilic and lymphocytic infiltrate of the nictitans in a 3-year-old cat. Thickened plaque on the anterior surface of the nictitans and depigmentation of the leading edge are present.



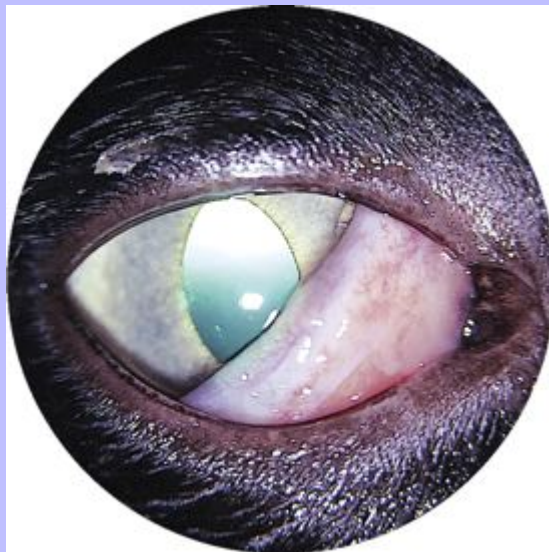

Color Atlas of Canine and Feline Ophthalmology

Figure 3-10 Atypical pannus in a German shepherd dog. Pannus is typically a lymphocytic or plasmacytic corneal infiltrate seen mostly in German shepherd dogs. Occasionally the cellular infiltrate is seen in the nictitans, as shown here, rather than in the cornea.



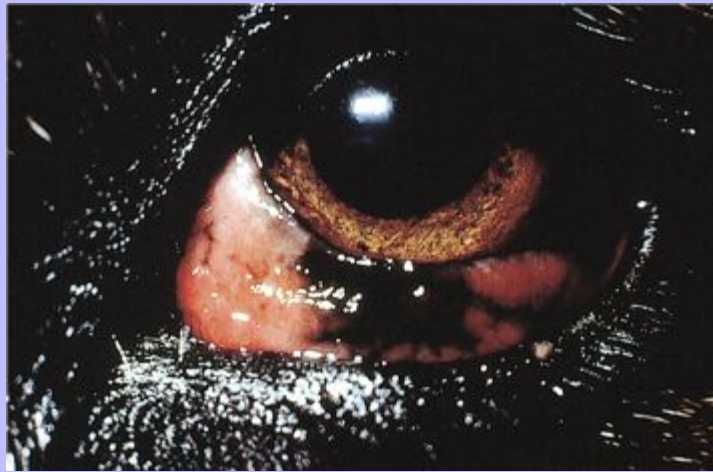

26

Figure 3-11 Atypical pannus involving the third eyelid of a German shepherd dog.



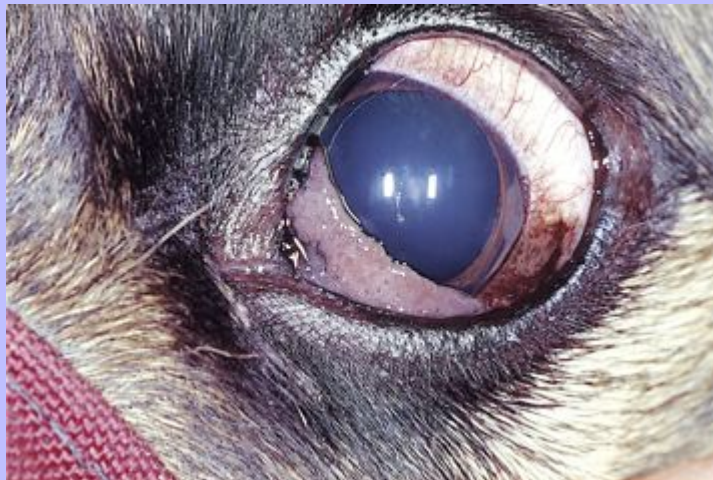

27

Color Atlas of Canine and Feline Ophthalmology

Figure 3-12 Plant seed foreign body on the palpebral surface of the nictitans. The nictitans is elevated with forceps after application of topical anesthesia.



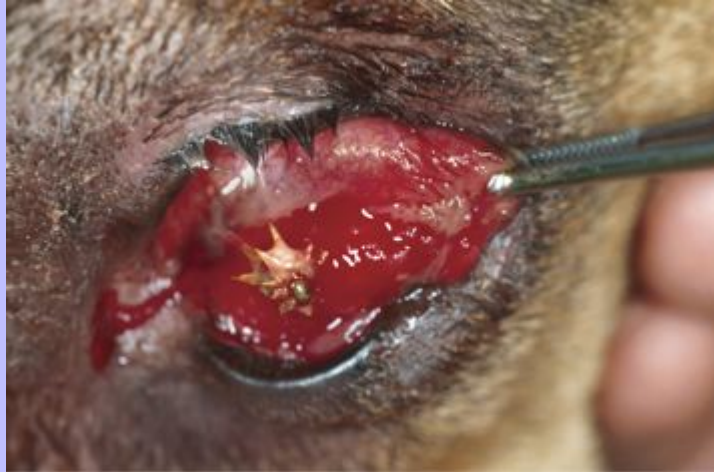

Figure 3-13 Cyst of the nictitans gland.



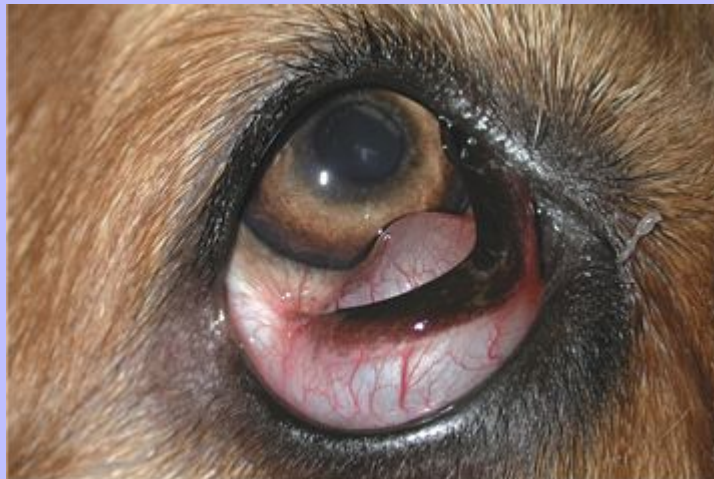

Figure 3-14 Melanoma on the anterior surface of the nictitans.



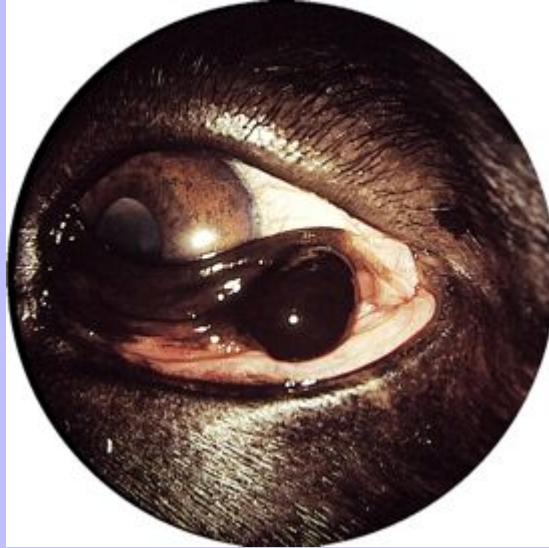

4 Chapter 4 Lacrimal System

4.1 INTRODUCTION

Conditions of the nasolacrimal system affect the lacrimal secretions, particularly the aqueous phase of the tear film secreted by the lacrimal and third eyelid glands and the lipid secretions of the meibomian gland.

Keratoconjunctivitis sicca (KCS) is undoubtedly the most important disease of lacrimal secretion that occurs commonly in dogs of numerous breeds; the incidence in cats is much lower. For a variety of reasons, the majority of problems involving nasolacrimal drainage manifest as limited tear drainage, often resulting in epiphora.

Figure 4-1 A-B **A**, Chronic KCS has caused corneal scarring, neovascularization, and increased mucous discharge. Note the mucopurulent discharge adhering to the eyelids and cornea. **B**, the eye after it was cleaned of discharge.



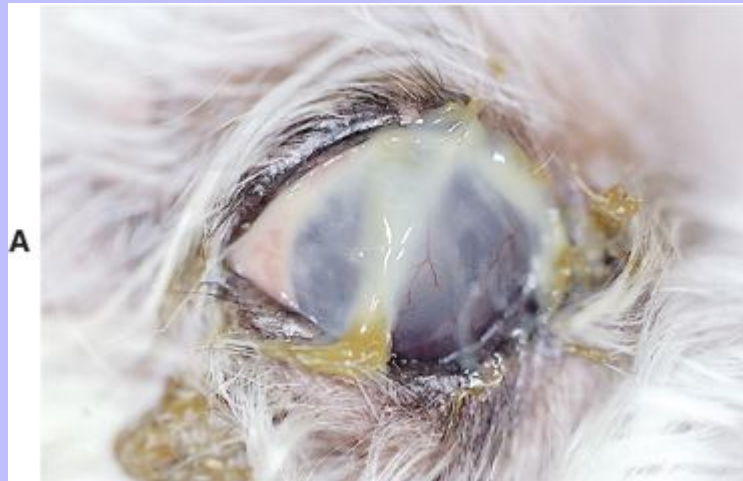

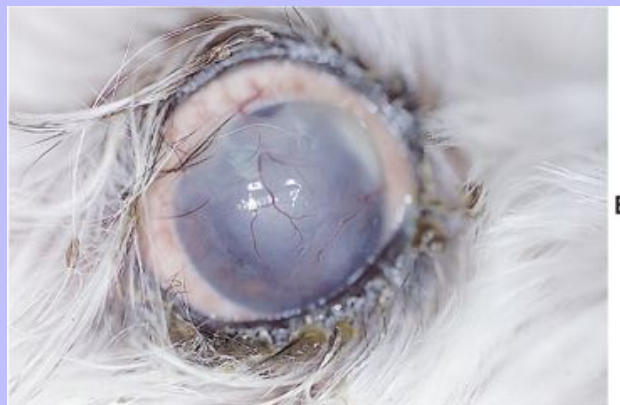

Figure 4-2 Mucopurulent discharge adherent to the eyelids and cornea and corneal neovascularization as a result of KCS.

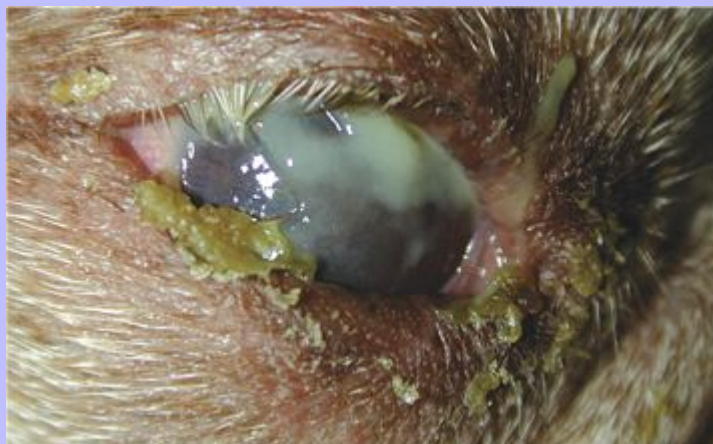

Figure 4-3 KCS in an Australian heeler. Mucopurulent discharge and corneal neovascularization are marked.



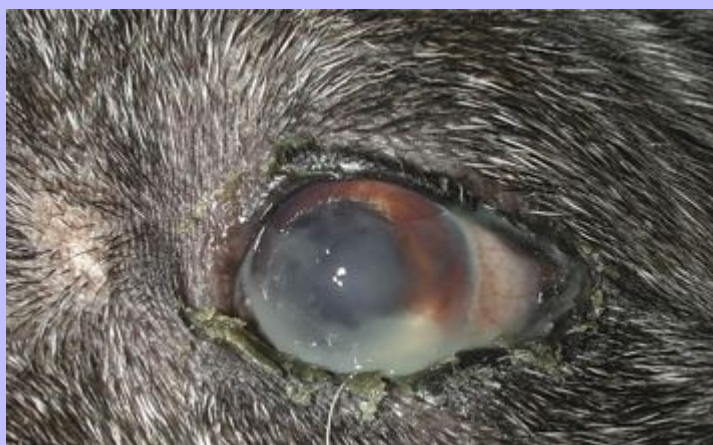

Color Atlas of Canine and Feline Ophthalmology

Figure 4-4 KCS in a shih tzu. Mucopurulent discharge and corneal edema and vascularization are present.



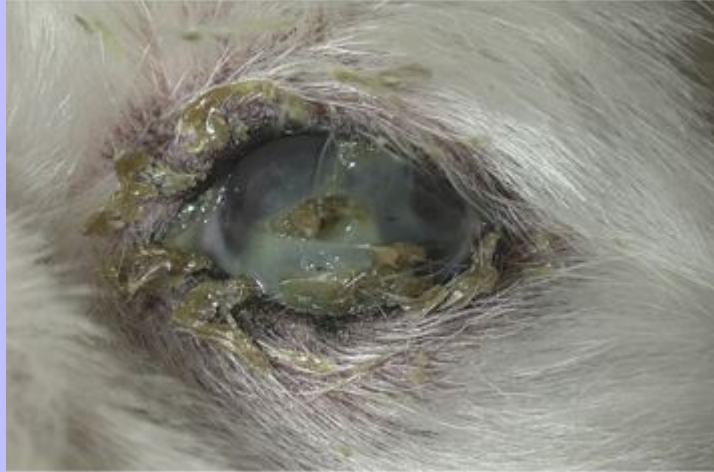

Figure 4-5 Chronic KCS in a Lhasa apso. Periocular dermatitis is present, and crusted discharge is attached to the eyelid cilia. Mucopurulent discharge adheres to the corneal surface.



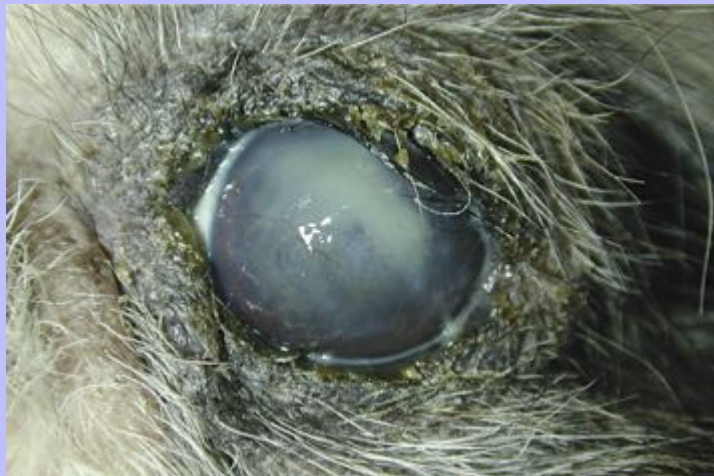

29

Figure 4-6 KCS in a springer spaniel. Mucopurulent discharge, conjunctival injection, corneal edema, and superficial neovascularization are present.



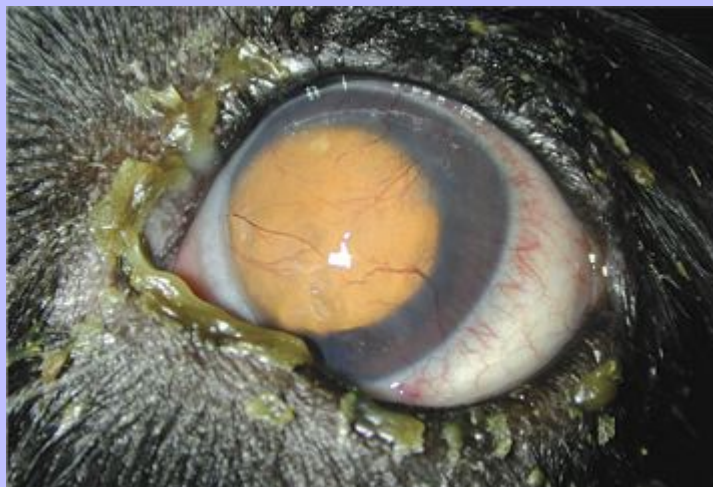

Figure 4-7 KCS in an American cocker spaniel. Note marked conjunctivitis, corneal edema and neovascularization, and mucopurulent discharge.



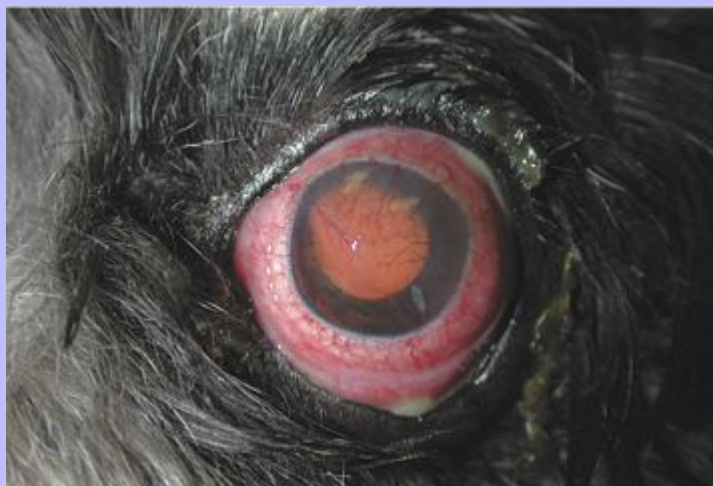

Color Atlas of Canine and Feline Ophthalmology

Figure 4-8 KCS in a Siberian husky. Mucoïd discharge adheres to the cornea and eyelids, and corneal vascularization is present.

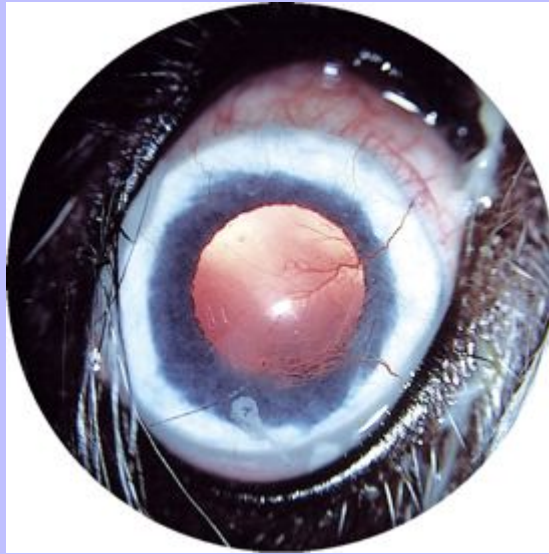

Figure 4-9 Close-up of chronic KCS that is causing corneal pigmentation and scarring in a pug.



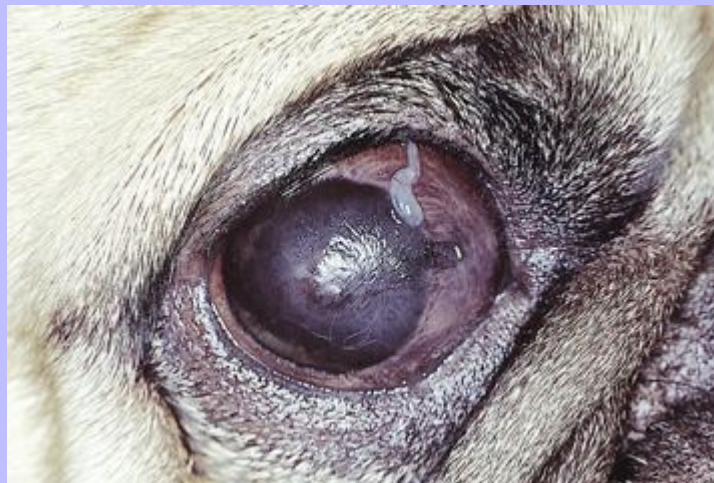

30

Figure 4-10 Epiphora in a golden retriever with an imperforate lower nasolacrimal punctum. Fluorescein dye that has been placed into the eye is spilling onto the eyelids and medial canthus. No dye is seen at the external nares.



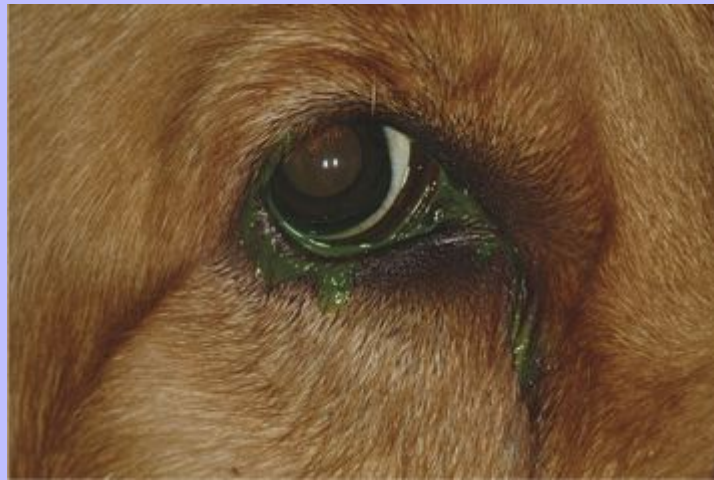

Figure 4-11 Imperforate punctum in the lower eyelid of a dog. Opening of punctum is covered by conjunctiva.



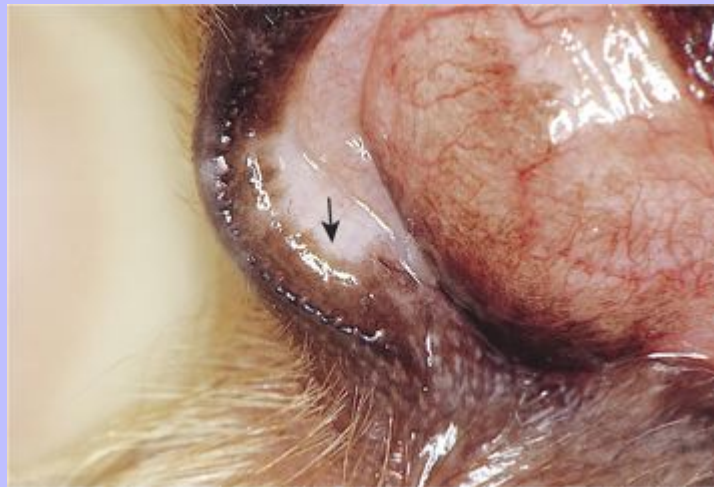

Color Atlas of Canine and Feline Ophthalmology

Figure 4-12 Congenitally imperforate lower nasolacrimal punctum in a 2-year-old American cocker spaniel with a history of chronic epiphora. Purulent material (seen through the conjunctiva) was released when the conjunctiva covering the punctum was incised to correct the problem.



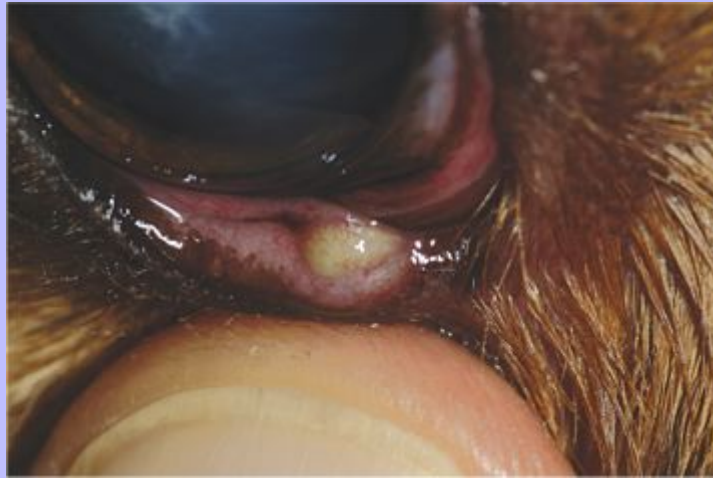

Figure 4-13 Cat with epiphora from the left eye. Fluorescein dye was placed in both eyes. Fluorescein dye stains the left side of the face but not the right and is seen at the right external nares but not the left. This indicates that the left nasolacrimal duct is not draining tears.

31

Figure 4-14 Nasolacrimal duct cyst in a 1-year-old German shorthaired pointer. This cyst communicated with the nasolacrimal duct and fluctuated in size. Careful dissection and removal of the cyst was curative.



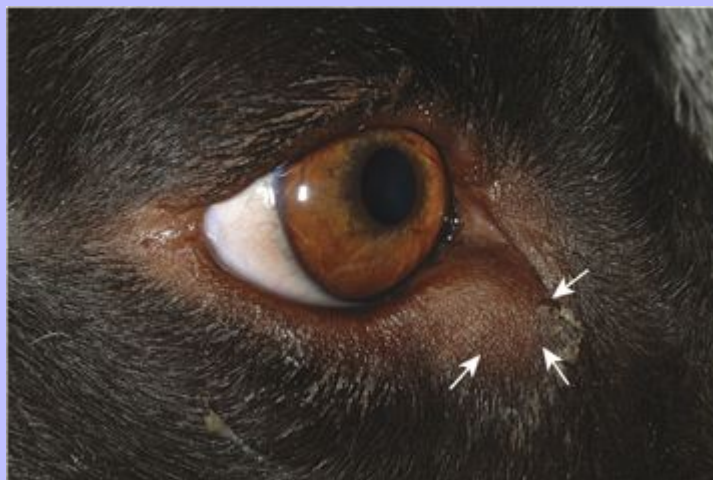

Figure 4-15 Nasolacrimal duct cyst at the right medial canthus in a terrier. The mass was firm and did not fluctuate in size or communicate with the nasolacrimal duct.



Color Atlas of Canine and Feline Ophthalmology

Figure 4-16 Postenucleation lacrimal cyst resulting from failure to remove lacrimal tissue at surgery. The cyst was easily dissected from the orbit.



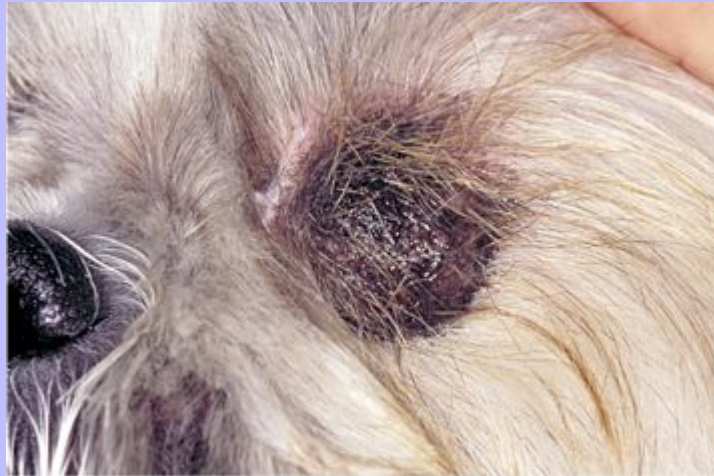

Figure 4-17 Severe dacryocystitis in a weimaraner with multifocal cutaneous draining tracts.



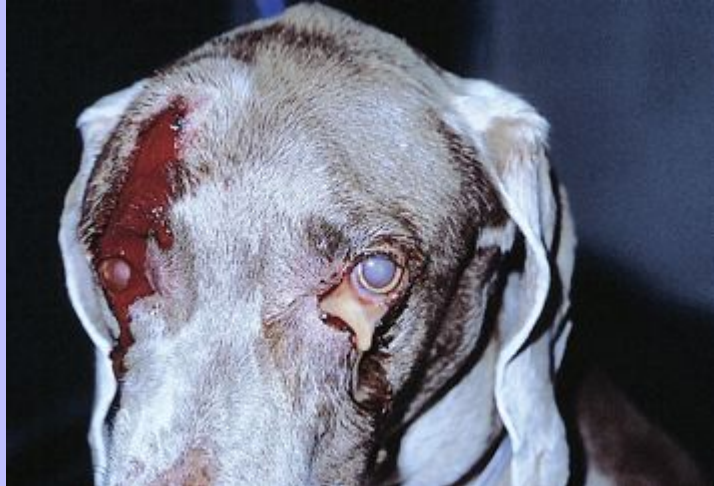

32

Figure 4-18 Close-up of weimaraner shown in [Figure 4-17](#). Pus drains from the lacrimal puncta.



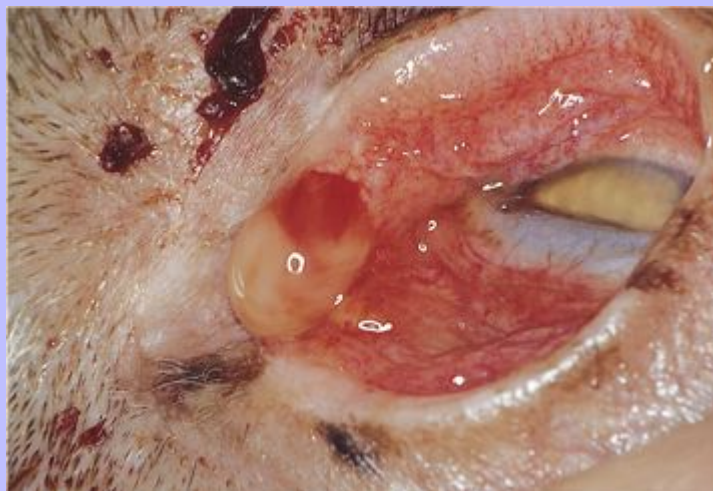

Figure 4-19 Nictitans gland adenocarcinoma in a geriatric golden retriever.



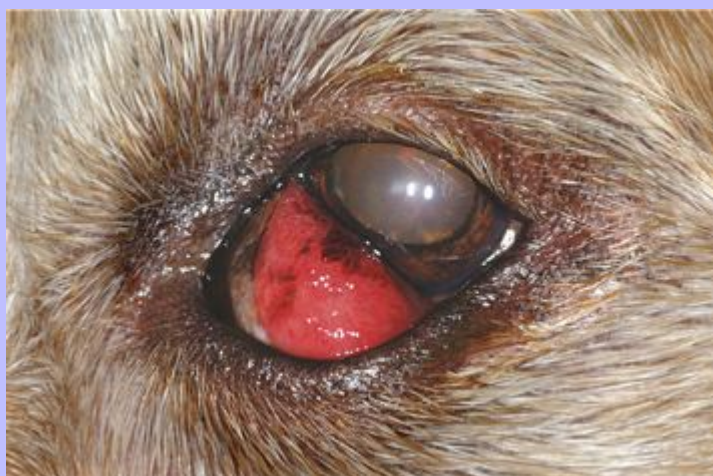

Color Atlas of Canine and Feline Ophthalmology

34

5 Chapter 5 Cornea

5.1 INTRODUCTION

The cornea is a vital part of the eye. Lesions of the cornea are often readily obvious to pet owners, because these lesions may be easily observed and frequently manifest as painful conditions for the animal. The transmission and refraction of light in the eye require that the cornea be transparent; any pathologic problem that affects corneal transparency can significantly reduce vision. Some corneal lesions (notably ulceration) can affect the integrity of the entire eye. For these reasons corneal diseases are a very important part of veterinary ophthalmology. Corneal ulcers, from superficial to deep, are illustrated in this chapter. Other conditions that affect the cornea, such as eosinophilic keratitis and sequestra in cats, pannus and corneal dystrophies in dogs, and mass lesions in the cornea, are also illustrated here.

Figure 5-1 Superficial corneal opacification in the interpalpebral fissure region in a puppy. This finding is normal in young puppies after the eyelids have opened. The cornea becomes normal as the dog ages.



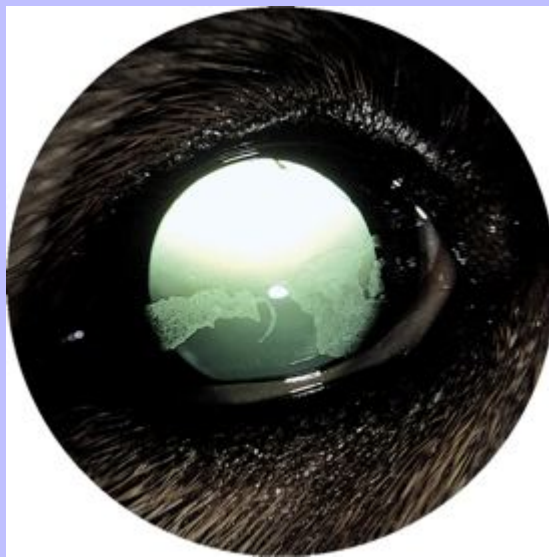

Color Atlas of Canine and Feline Ophthalmology

Figure 5-2 Normal superficial corneal opacification in the interpalpebral fissure region in a 5-week-old golden retriever. The opacity clears as a dog ages.



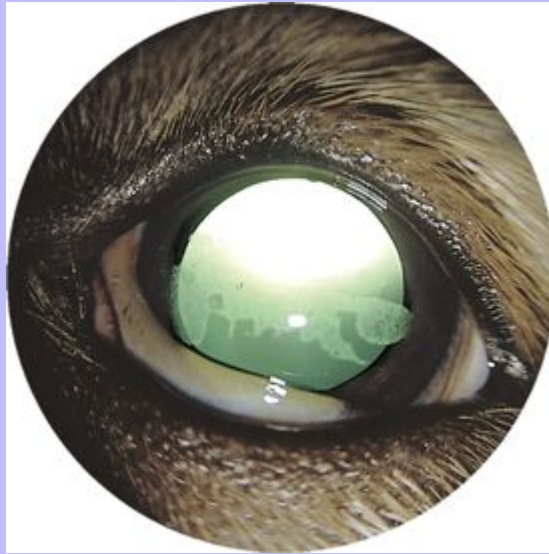

34

Figure 5-3 Corneal dermoid with hairs.



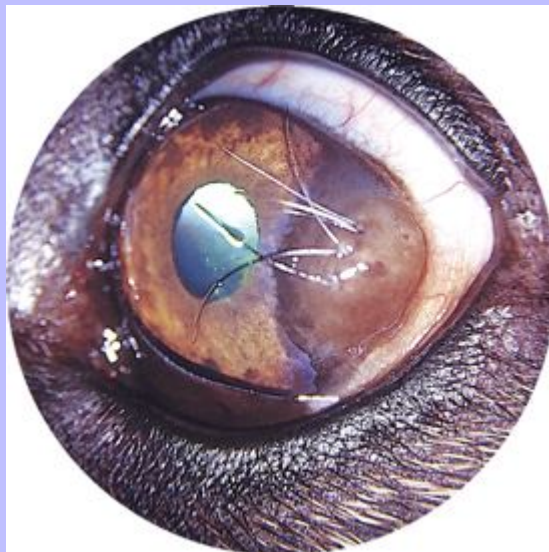

35

Color Atlas of Canine and Feline Ophthalmology

Figure 5-4 Corneal dermoid in a dachshund puppy.

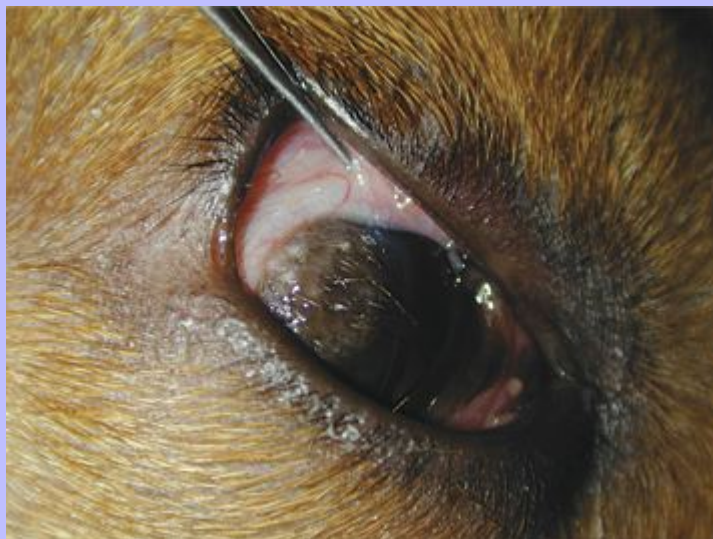

Figure 5-5 Yorkshire terrier with bilateral superficial ulcers stained with fluorescein dye 24 hours after cataract surgery. The eyes dried after surgery, which resulted in the ulceration.



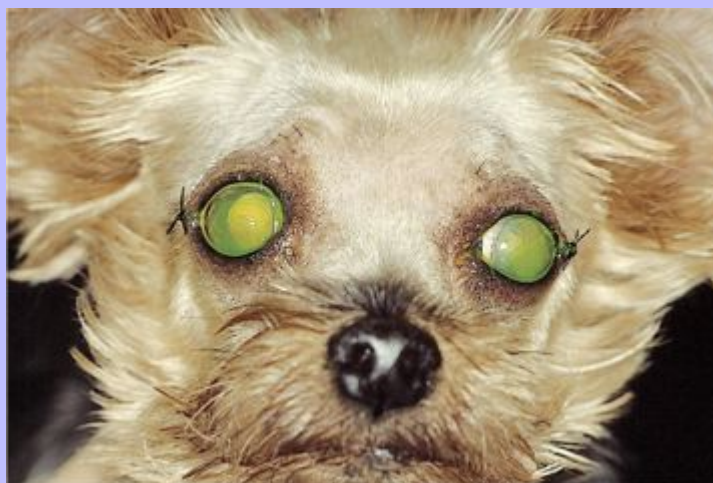

Color Atlas of Canine and Feline Ophthalmology

Figure 5-6 Superficial corneal ulcer in a cat. The ulcer resulted from corneal drying while the cat was under general anesthesia without corneal lubrication or moistening.



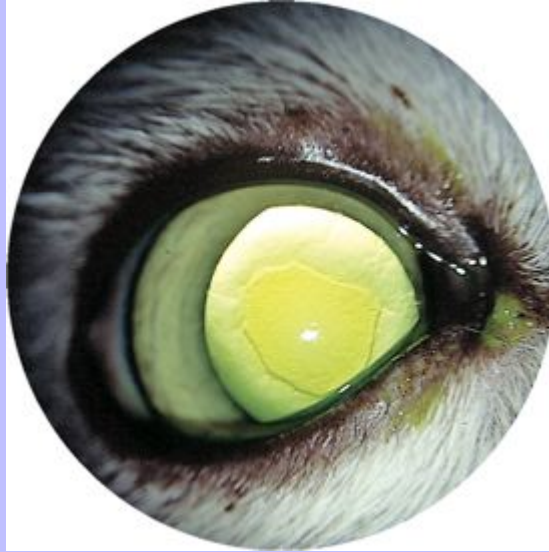

35

Figure 5-7 Lower eyelid entropion in a domestic shorthair cat, which resulted in a chronic corneal ulcer and neovascularization.

36

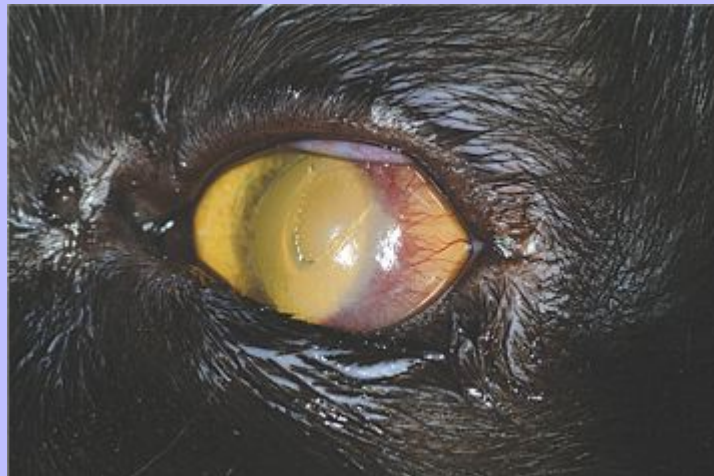

Color Atlas of Canine and Feline Ophthalmology

Figure 5-8 Same cat as in [Figure 5-7](#). Corneal ulcer stained with fluorescein dye.



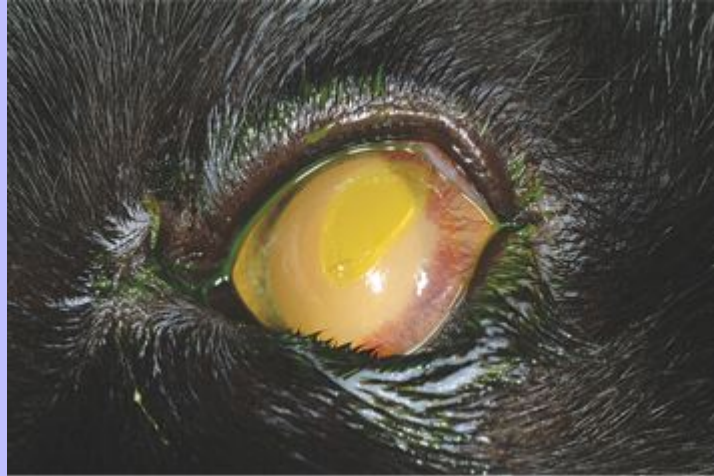

Figure 5-9 Nonhealing (refractory, indolent) corneal ulcer with neovascularization. Note tag of epithelium in ulcerated area. Nonhealing corneal ulcers are seen in eyes with basement membrane defects. Superficial corneal ulcers do not heal because migrating epithelium does not adhere to the basement membrane. (Courtesy Dr. Robert Playter.)



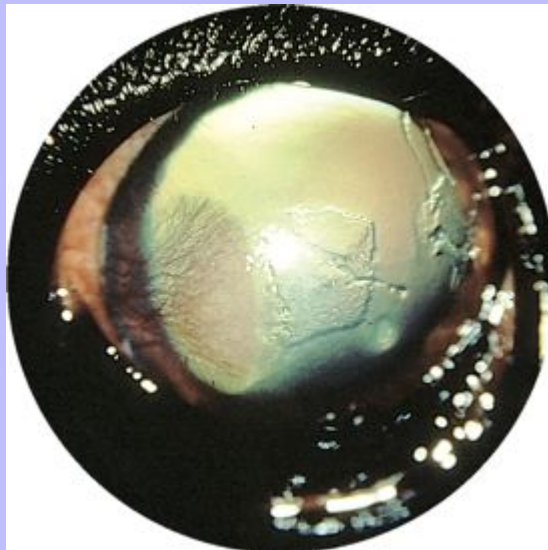

Color Atlas of Canine and Feline Ophthalmology

Figure 5-10 Superficial nonhealing corneal ulcer in a cat. Note the loose edges of epithelium (*arrows*).



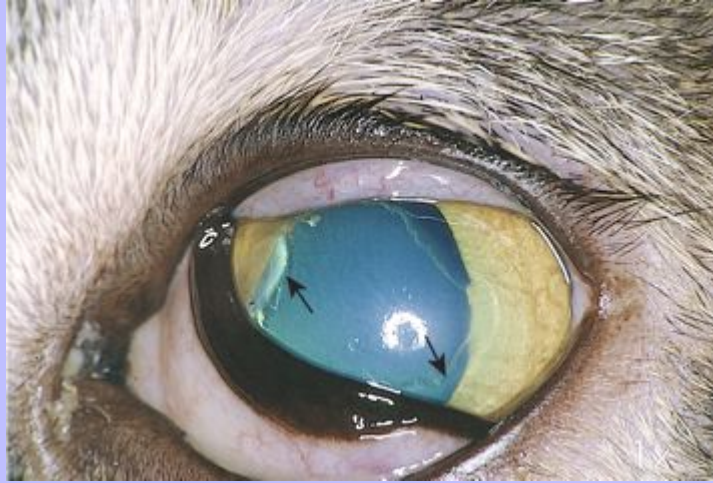

36

Figure 5-11 Nonhealing superficial ulcer stained with fluorescein dye. Note the tags of epithelium across the ulcer and the stain beyond the edges of the ulcer. (Courtesy Dr. Robert Playter.)



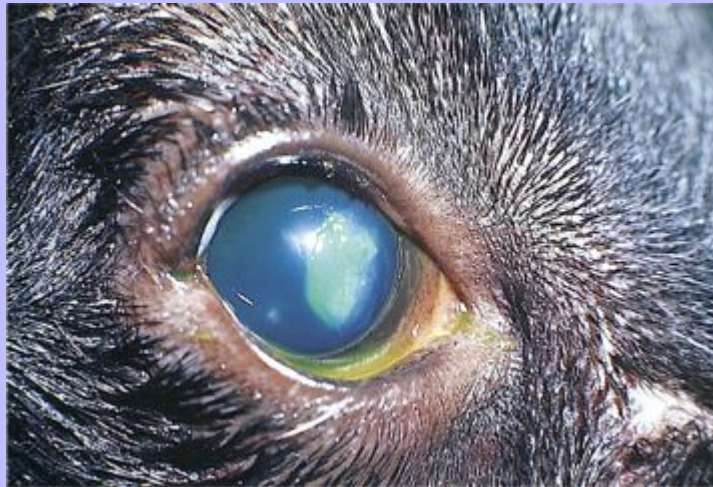

37

Color Atlas of Canine and Feline Ophthalmology

Figure 5-12 Nonhealing superficial corneal ulcer that had been present for several weeks in this boxer. The ulcer is stained with fluorescein dye. Note the lack of corneal vascularization and the lip of epithelium at the edge of the ulcer, which is underrun by fluorescein.



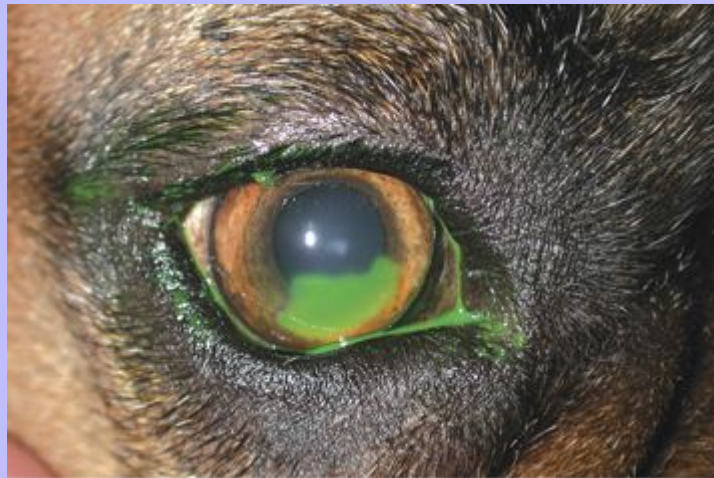

Figure 5-13 Nonhealing corneal ulcer stained with fluorescein and photographed under a blue light. Note the stain that is migrating beyond the edges of the ulcer.



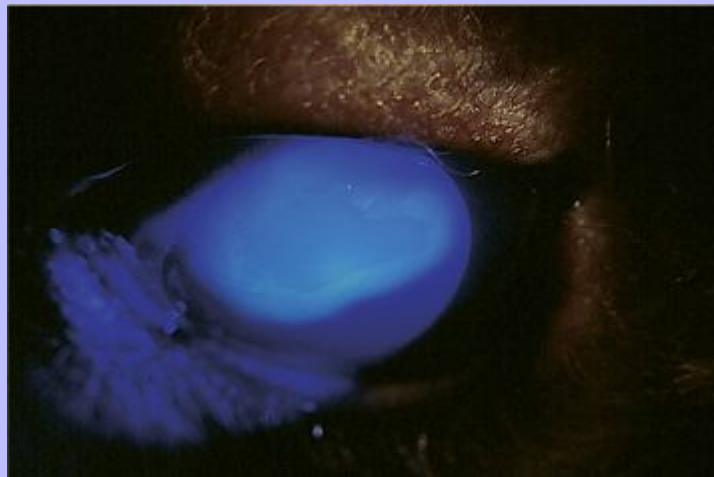

Color Atlas of Canine and Feline Ophthalmology

Figure 5-14 Nonhealing superficial ulcer. Note the loose tags of epithelium at the edge of the ulcer.



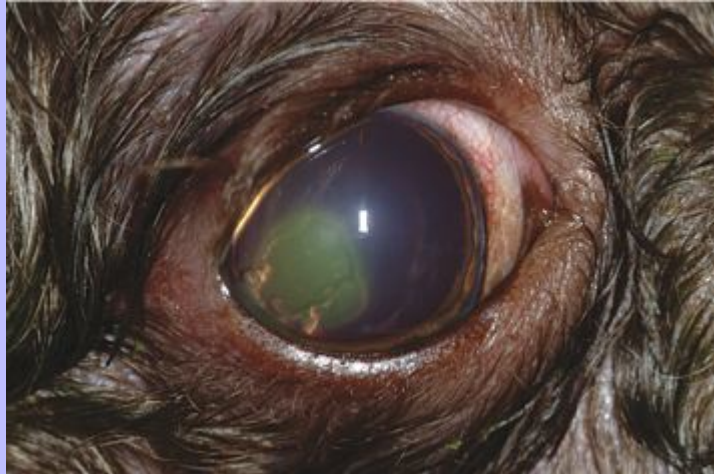

37

Figure 5-15 Nonhealing ulcer. Note the loose tags of epithelium.



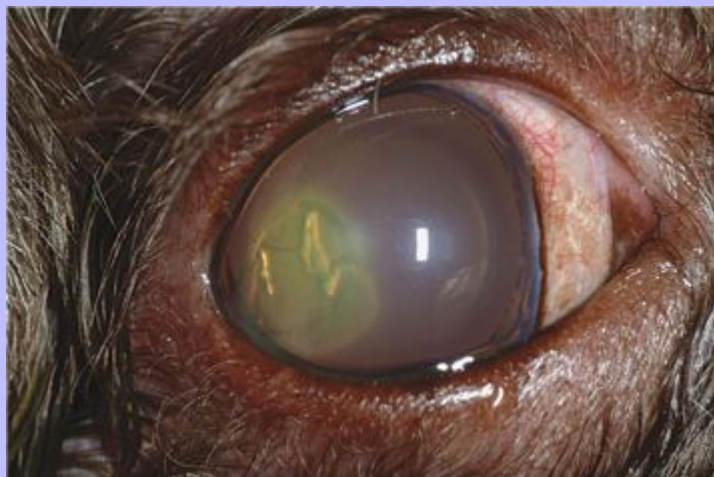

38

Color Atlas of Canine and Feline Ophthalmology

Figure 5-16 Indolent ulcer with loose lip of epithelium in a cat.

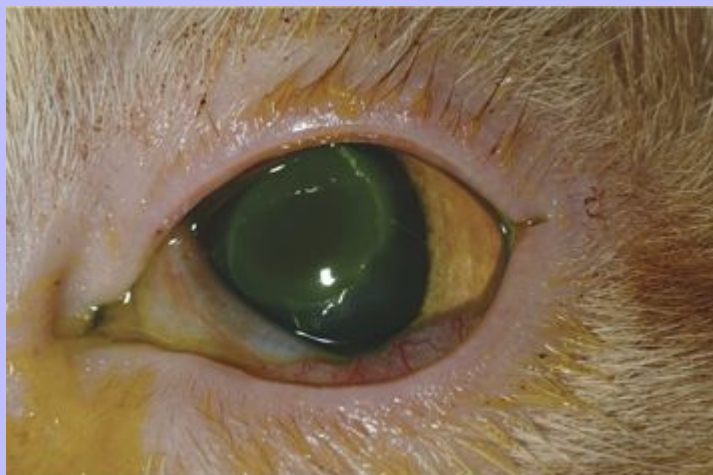

Figure 5-17 Dendritic ulcer (a thin, meandering, often arborizing epithelial defect) in the cornea of a cat with herpesvirus infection.



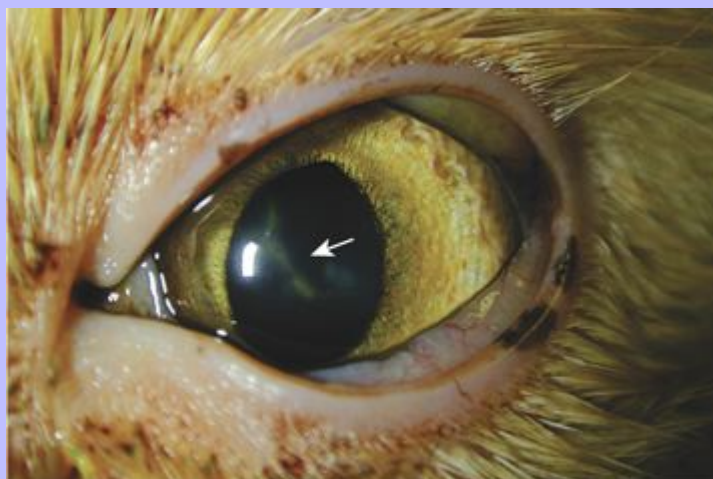

Color Atlas of Canine and Feline Ophthalmology

Figure 5-18 Dendritic ulcer caused by herpes in a cat. The ulcer is stained with fluorescein.



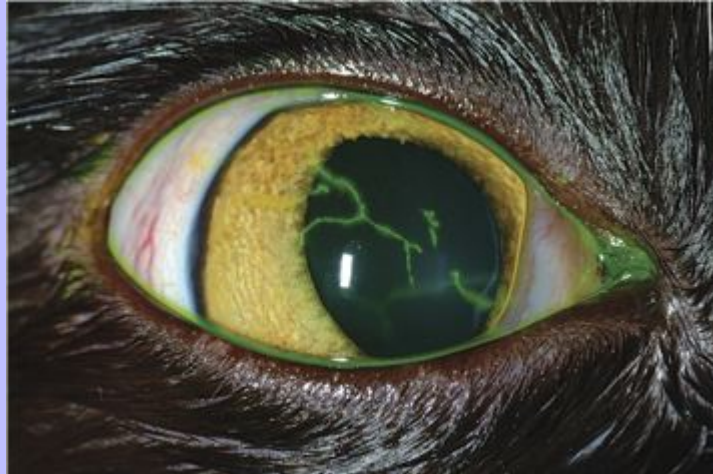

38

Figure 5-19 Herpesvirus keratitis (unstained) in a cat.



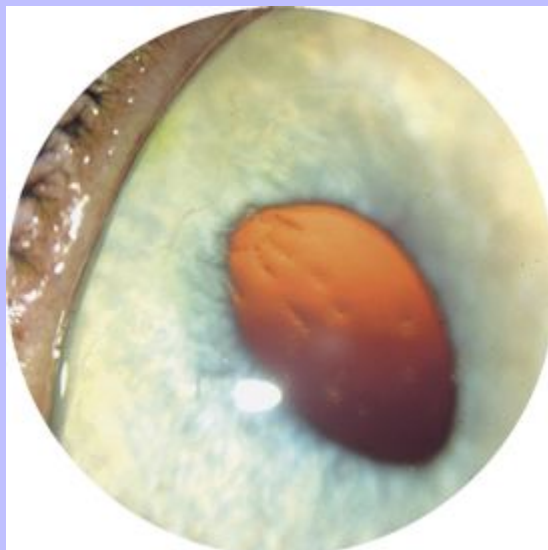

39

Color Atlas of Canine and Feline Ophthalmology

Figure 5-20 Feline herpesvirus keratitis. Corneal ulceration, edema, and vascularization are present.

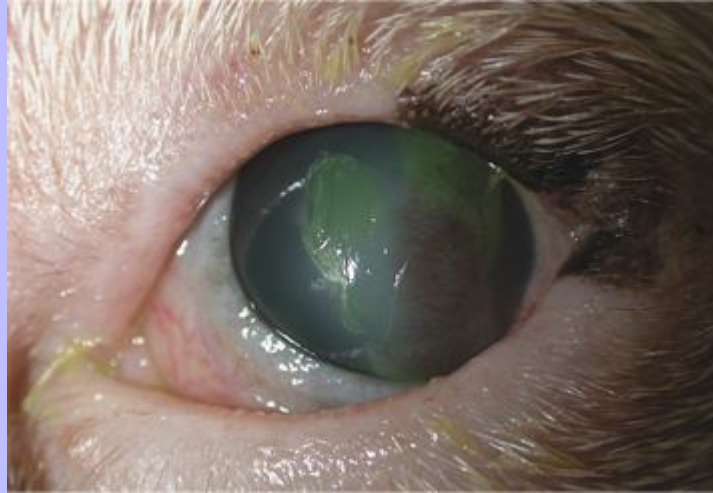

Figure 5-21 Nonhealing corneal ulcer in a cat that tested positive for herpesvirus. Iris atrophy and increased pigmentation are present.



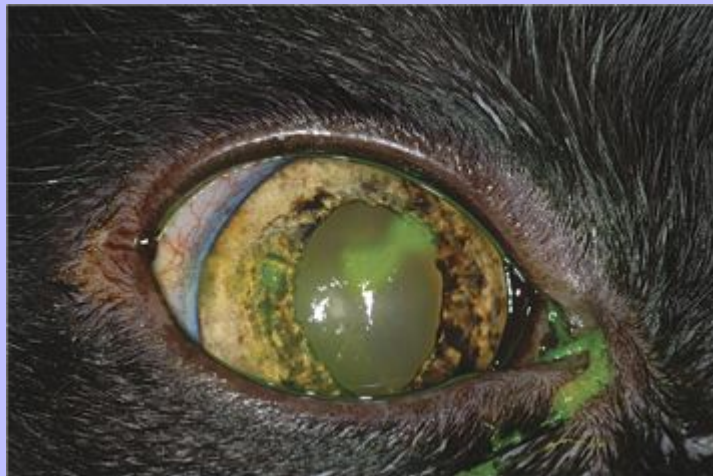

Color Atlas of Canine and Feline Ophthalmology

Figure 5-22 Herpesvirus keratitis stained with rose bengal in a cat. Faint, linear, red-stained lesions can be seen.



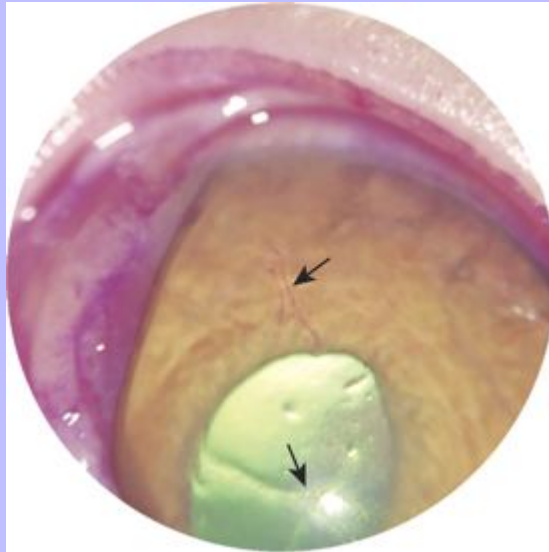

39

Figure 5-23 Multifocal areas of keratitis associated with herpesvirus infection in a cat.



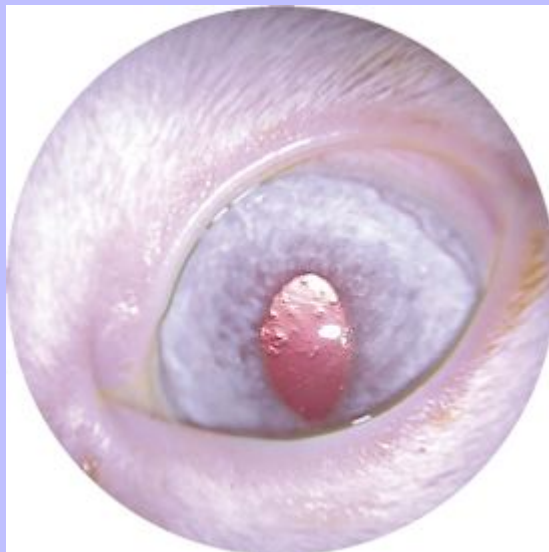

40

Color Atlas of Canine and Feline Ophthalmology

Figure 5-24 Corneal scarring in a cat undergoing treatment with trifluridine and oral lysine for herpesvirus infection.



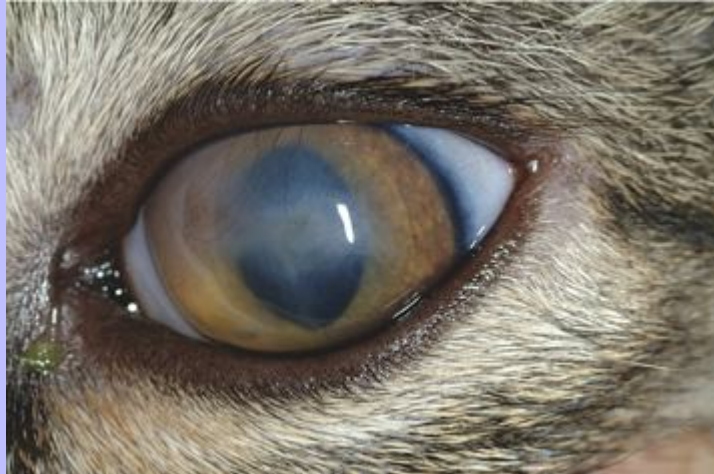

Figure 5-25 Bilateral eosinophilic and herpesvirus keratoconjunctivitis in a cat. Cellular infiltration is present in the cornea with mixed inflammatory cell populations with high eosinophil numbers.

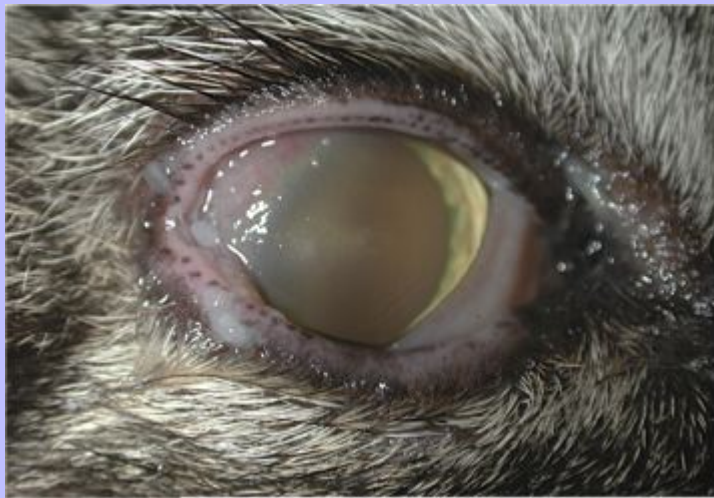

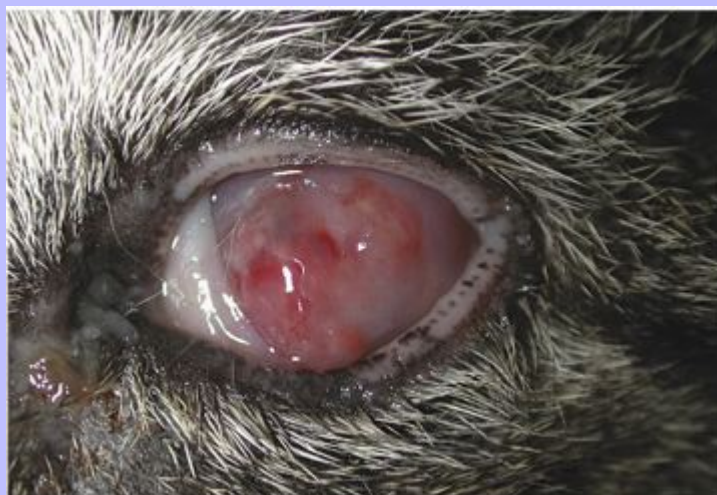

40

Figure 5-26 Neovascularization and cellular infiltrate in the cornea and nictitans of a cat with eosinophilic keratitis.

41



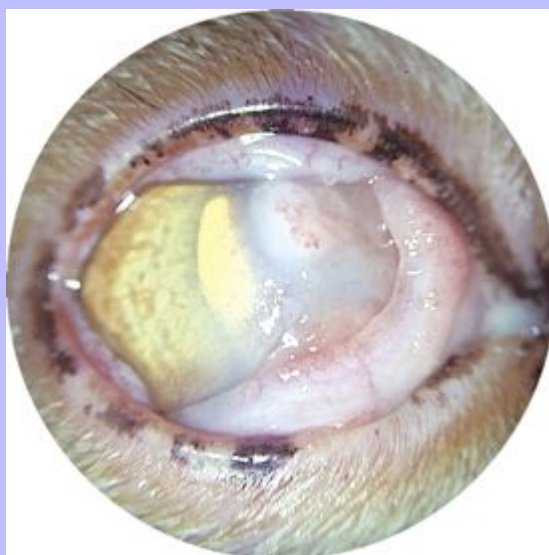

Color Atlas of Canine and Feline Ophthalmology

Figure 5-27 Eosinophilic keratitis in a cat.

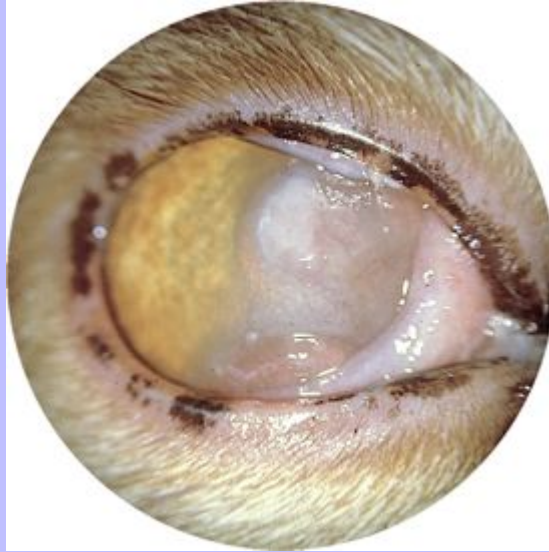

Figure 5-28 Herpesvirus keratitis and eosinophilic keratitis. This cat was being treated with topical trifluridine and corticosteroids.



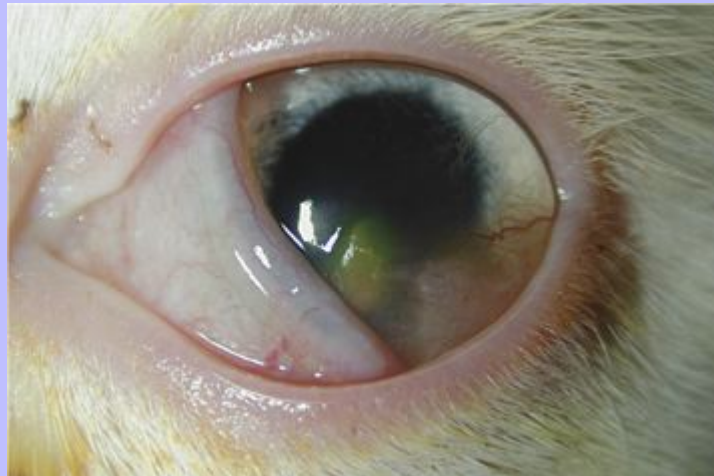

Color Atlas of Canine and Feline Ophthalmology

Figure 5-29 Eosinophilic keratitis and blepharitis in a cat with a positive result on polymerase chain reaction testing for herpesvirus infection. Lesions responded to topical trifluridine and dexamethasone.



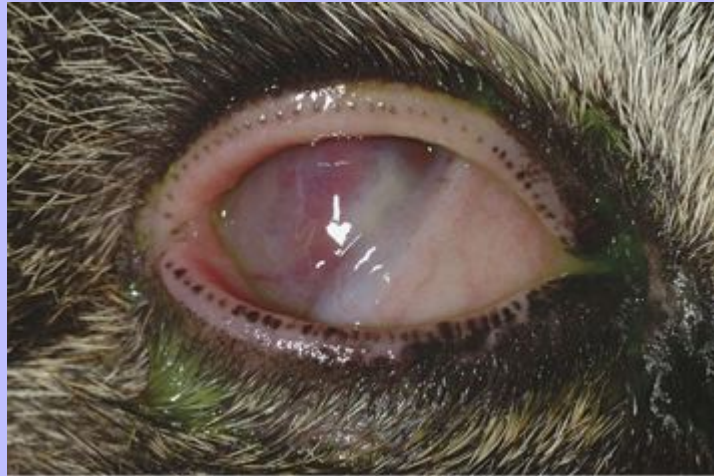

41

Figure 5-30 Deep corneal ulcer resulting from *Candida* species infection. “Red eye,” corneal edema, hypopyon, and anterior synechiae at the 6- to 8-o'clock position are present.



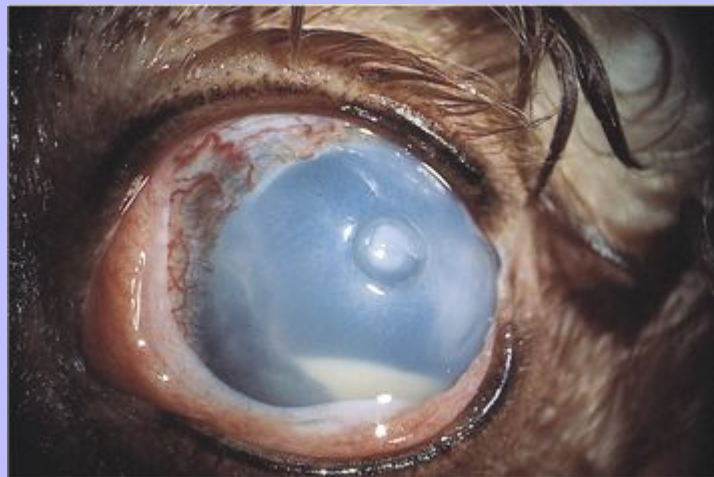

42

Color Atlas of Canine and Feline Ophthalmology

Figure 5-31 Melting corneal ulcer secondary to a bite from a copperhead snake to the upper eyelid, which penetrated, but did not perforate, the cornea.

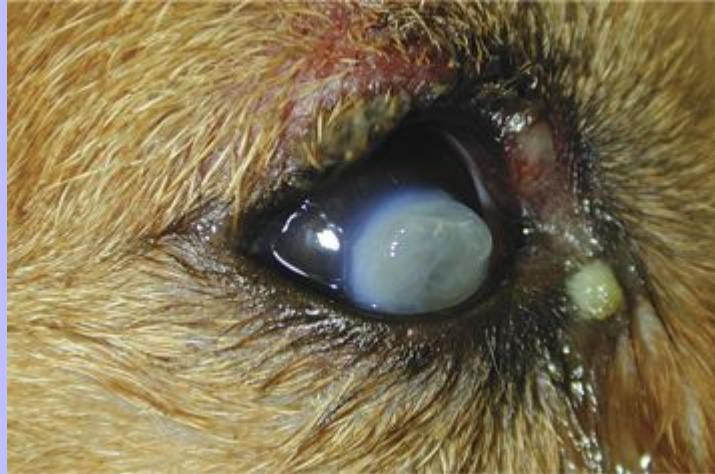

Figure 5-32 Descemetocoele in a dog. The base of the ulcer looks black because the image appears against the dark iris. If the photograph had been taken against the tapetal reflex, the image would have resembled [Figure 5-33](#). Corneal neovascularization is present.



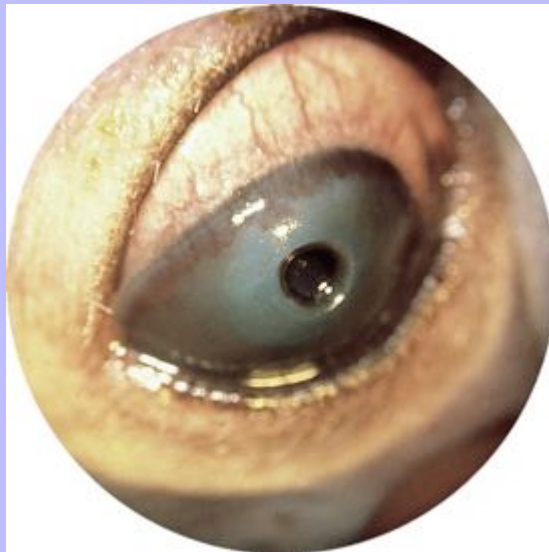

Color Atlas of Canine and Feline Ophthalmology

Figure 5-33 Descemetocoele stained with fluorescein. Edges of the ulcer stain positively, because exposed stroma is present. The base of the ulcer does not stain, because Descemet's membrane is lypophilic. Because this photograph was taken against the tapetal reflex, the base of the ulcer looks clear (compare with [Figure 5-32](#)).



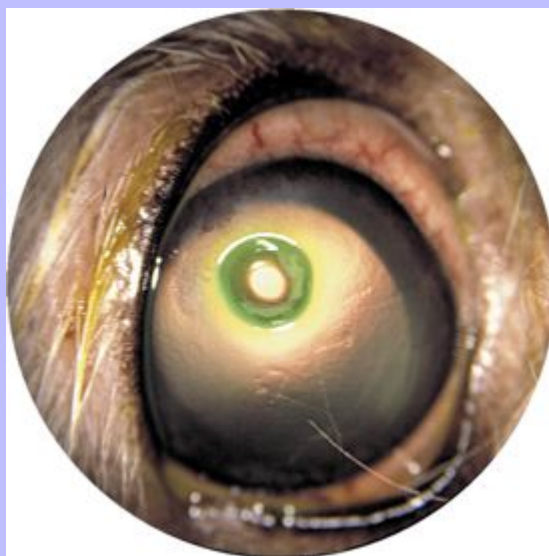

42

Figure 5-34 Same dog as in [Figure 5-33](#). The descemetocoele is stained with fluorescein and photographed with blue light. The edges of the ulcer stain positively, because exposed stroma is present. The base of the ulcer does not stain, because Descemet's membrane is lypophilic.

43



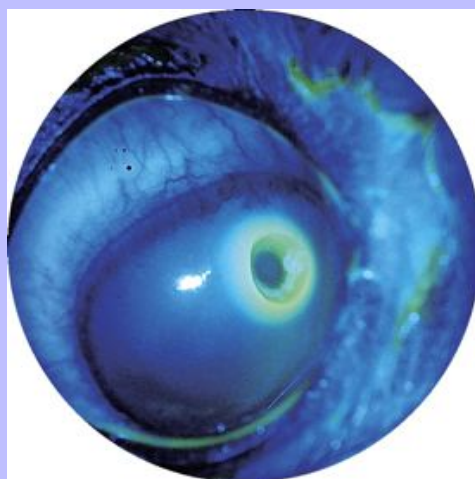

Color Atlas of Canine and Feline Ophthalmology

Figure 5-35 A-C Pointer with corneal descemetocoele. **A**, Unstained. **B**, Fluorescein stained. **C**, Fluorescein stained under cobalt blue light to highlight the stain. The fluorescein is taken up by the corneal stroma encircling the descemetocoele. Descemet's membrane itself does not take up the fluorescein dye.

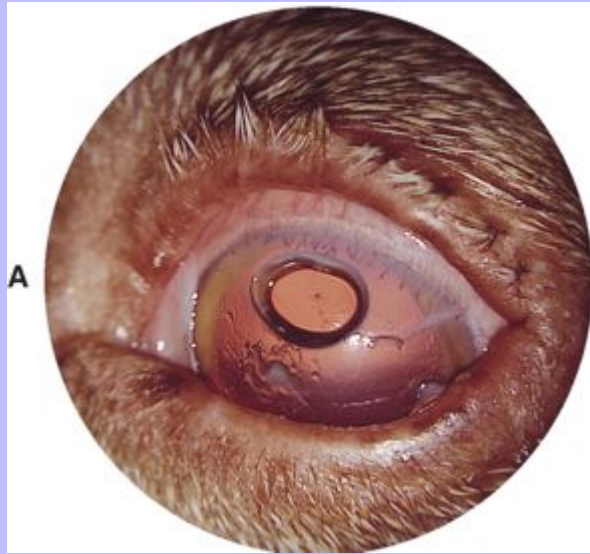

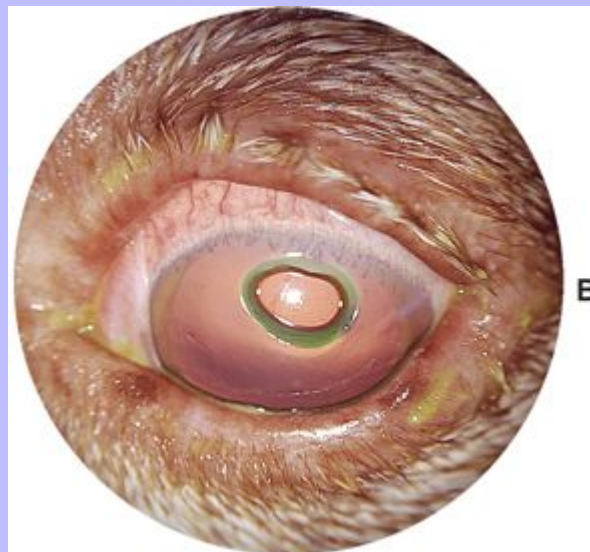

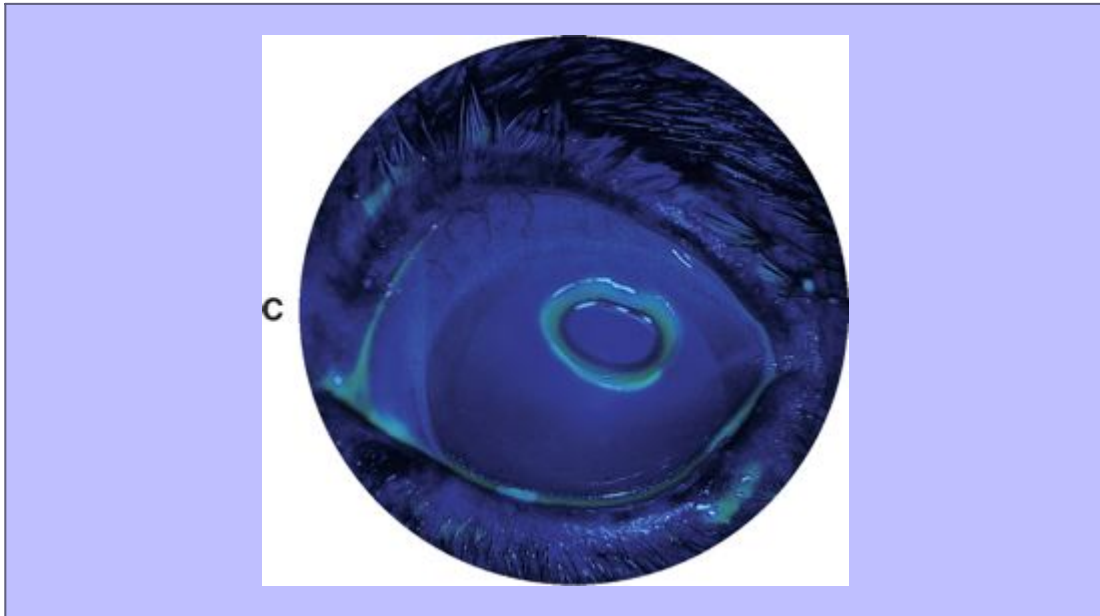

43

Figure 5-36 Corneal descemetocoele in an Australian heeler. Corneal edema is present, along with vascularization peripherally with a deep central corneal defect.

44



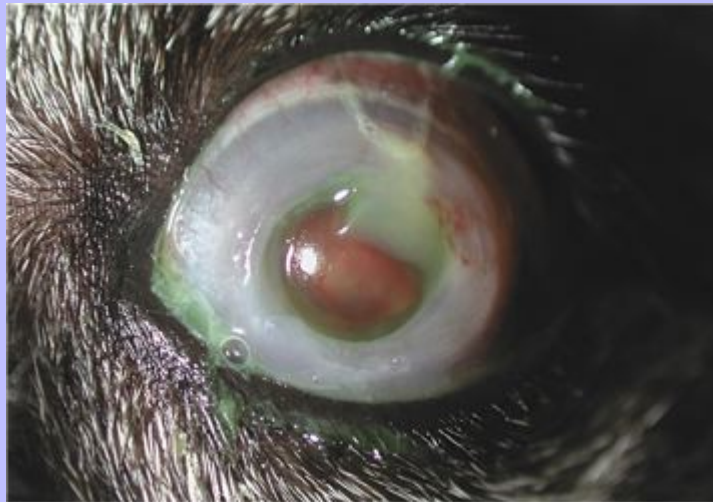

Color Atlas of Canine and Feline Ophthalmology

Figure 5-37 Chronic keratoconjunctivitis sicca (KCS) with healing deep corneal ulcer (see staining pattern in [Figure 5-38](#)).

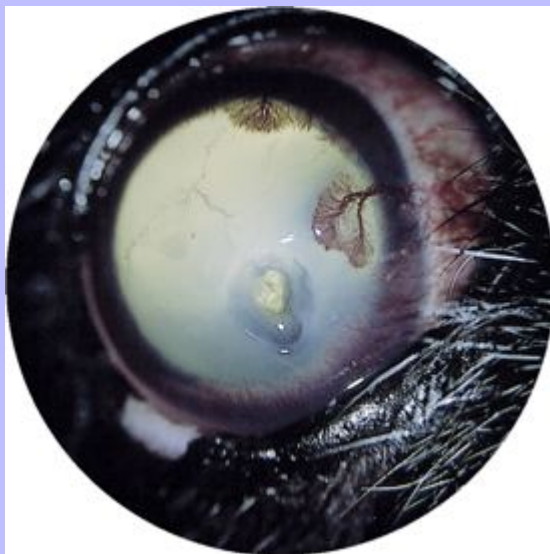

Figure 5-38 Same dog as in [Figure 5-37](#). Eye is stained with fluorescein.



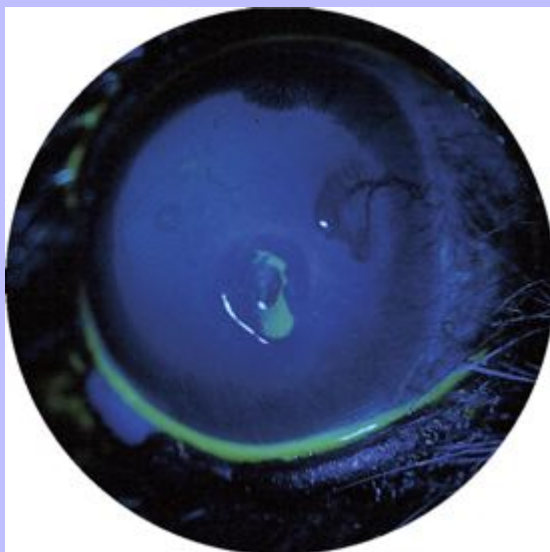

Color Atlas of Canine and Feline Ophthalmology

Figure 5-39 Perforated corneal ulcer with large area of protruding uvea (*arrow*). The cornea is edematous and neovascularized, and the conjunctiva is red and swollen.



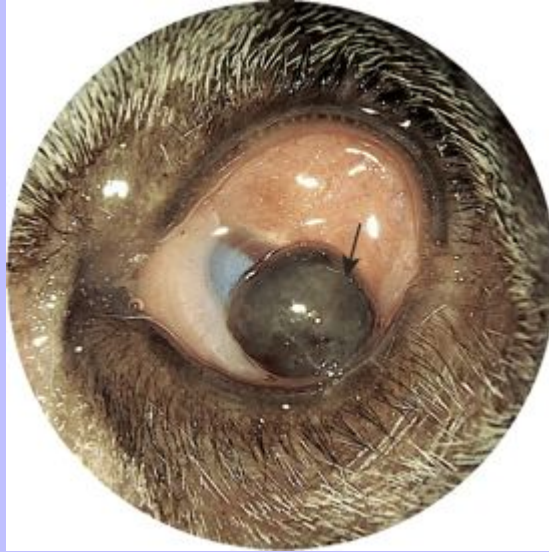

44

Figure 5-40 Perforated cornea in a cat. A large fibrin clot protrudes from the wound. The cornea is edematous and neovascularized.

45



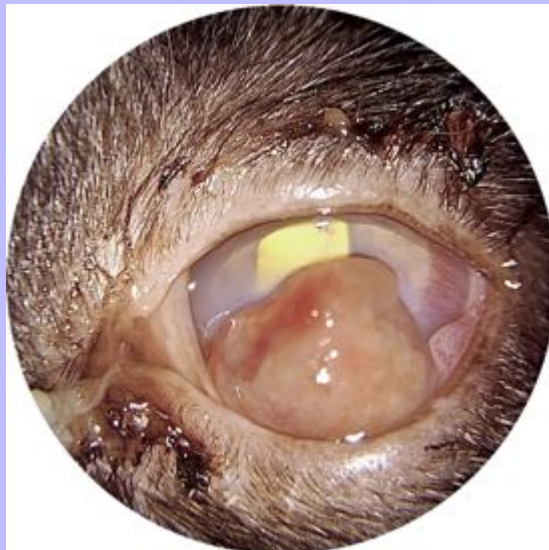

Color Atlas of Canine and Feline Ophthalmology

Figure 5-41 Perforated corneal ulcer stained with fluorescein in a Boston terrier. A fibrin plug is visible in the ulcer, and diffuse corneal edema and 360-degree neovascularization are present.

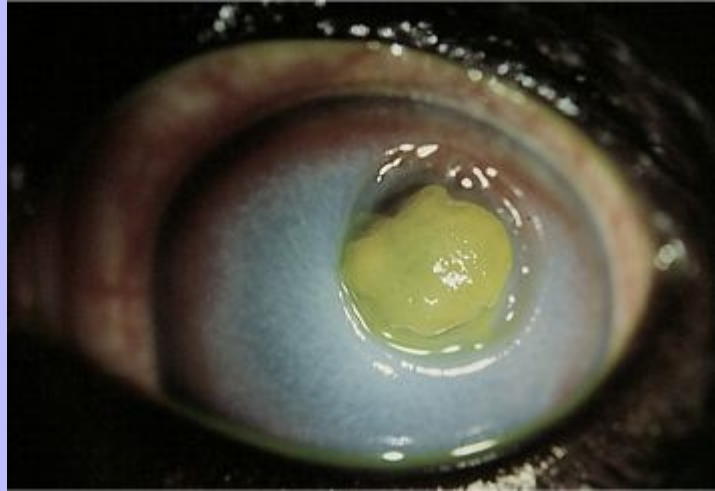

Figure 5-42 Same dog as in [Figure 5-41](#). Perforated corneal ulcer stained with fluorescein in a Boston terrier. The ulcer was photographed under blue light. The fibrin clot has picked up the stain, but parts of the edge of the ulcer have not, indicating epithelialization of the edges.



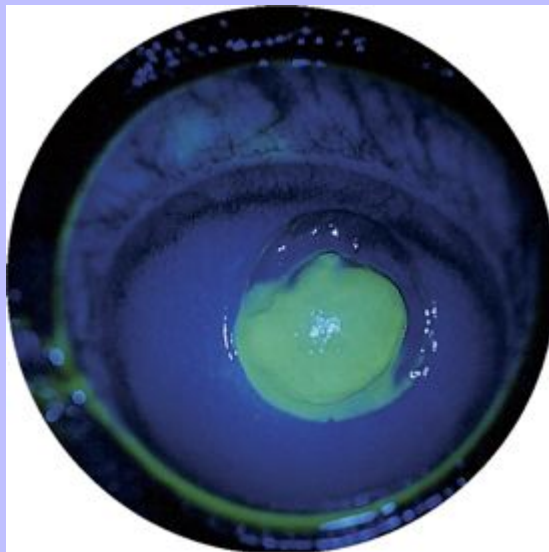

Color Atlas of Canine and Feline Ophthalmology

Figure 5-43 Corneal perforation in the right eye of a dog, causing posterior synechiae nasally and anterior synechiae temporally.



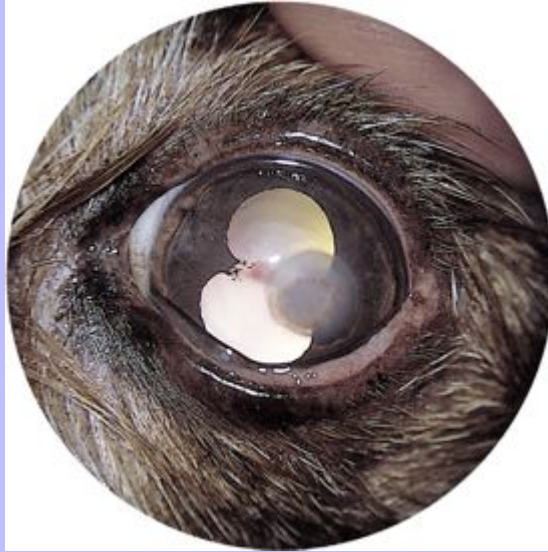

45

Figure 5-44 Chronic perforated descemetocoele in a cat. The descemetocoele is still leaking (based on a Seidel test, which is not shown). Corneal neovascularization surrounds the center of the ulcer, and anterior synechiae are present laterally.

46



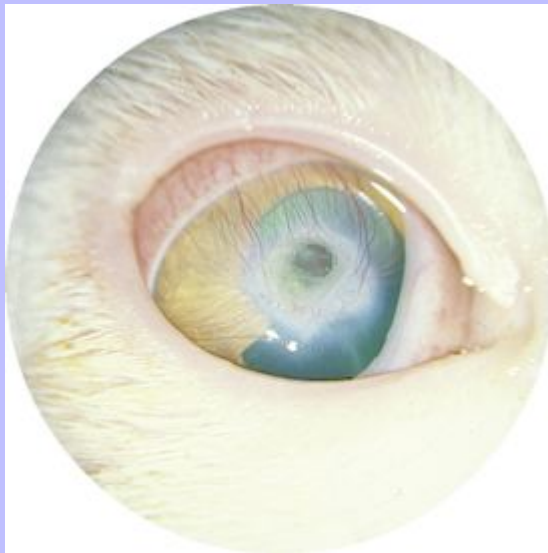

Color Atlas of Canine and Feline Ophthalmology

Figure 5-45 Cat with corneal perforation resulting from herpesvirus keratitis and corneal ulceration. Iris prolapse seals the cornea and maintains the anterior chamber.

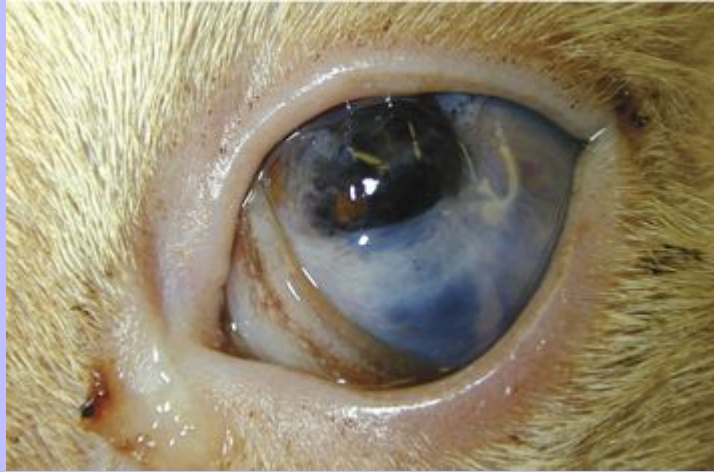

Figure 5-46 A healing perforated corneal ulcer. Approaching the center of the ulcer, 360-degree neovascularization is present.



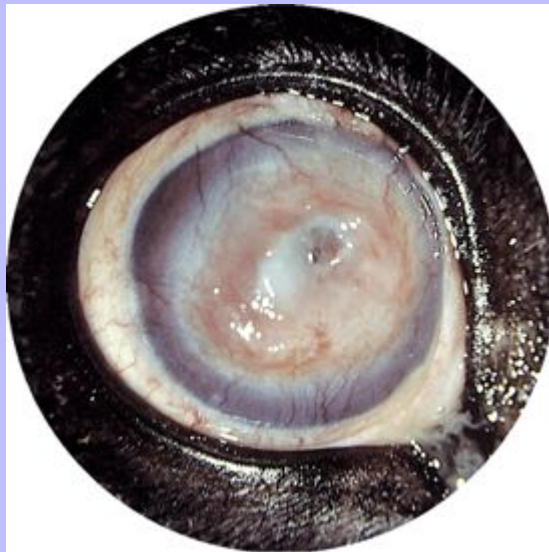

Color Atlas of Canine and Feline Ophthalmology

Figure 5-47 Plant material foreign body on the surface of the cornea of a Siberian husky. The foreign body had been present for 7 days.



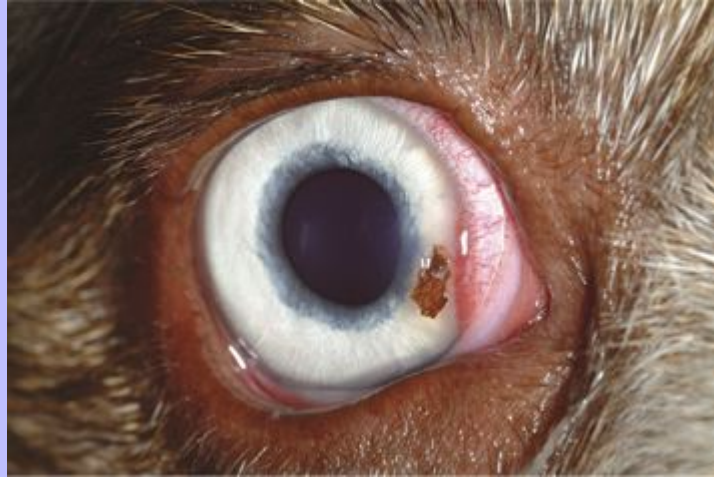

46

Figure 5-48 Superficial foreign body on the cornea. The foreign body had been present long enough to have caused corneal neovascularization.



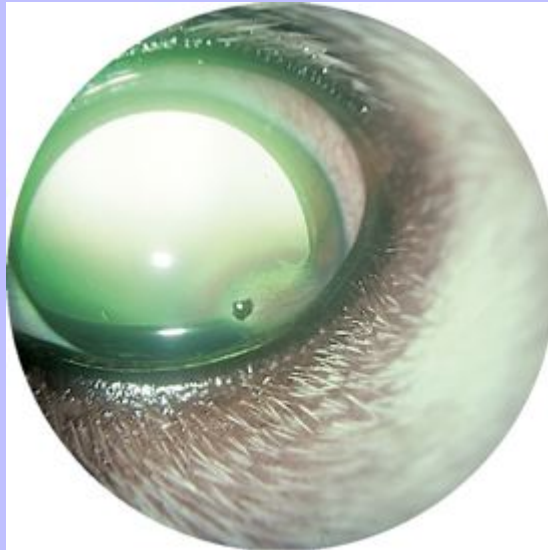

47

Color Atlas of Canine and Feline Ophthalmology

Figure 5-49 Superficial corneal foreign body that has elicited neovascularization.



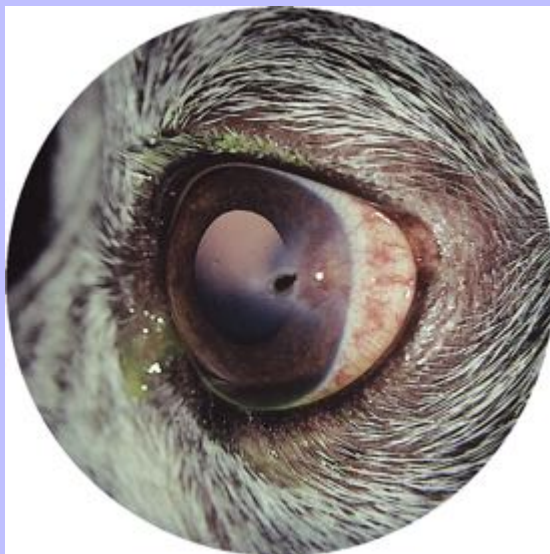

Figure 5-50 Corneal foreign body in a cat. A mesquite thorn perforated the cornea and impaled the temporal iris but not the lens. The thorn was removed and the cornea sutured. Excellent healing and minimal uveitis ensued.



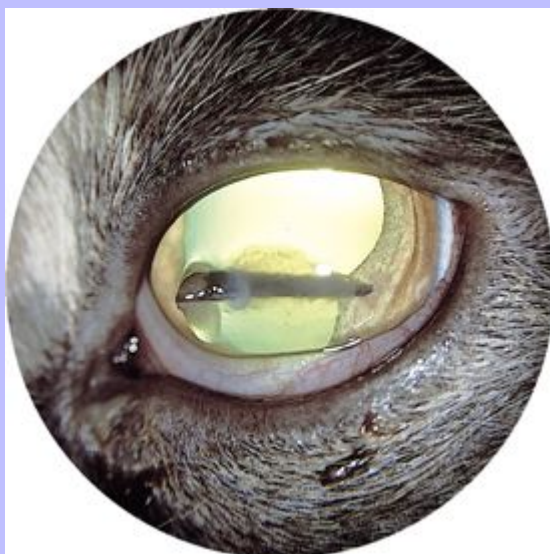

Color Atlas of Canine and Feline Ophthalmology

Figure 5-51 Same eye as in [Figure 5-50](#). Close-up of a perforating foreign body in a cat cornea.



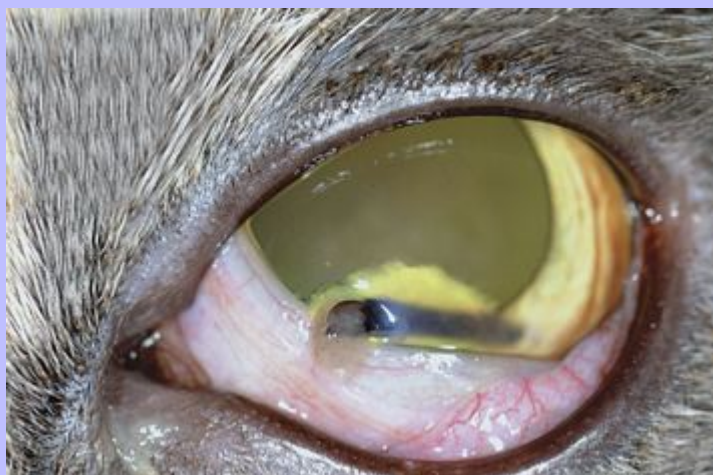

47

Figure 5-52 Penetrating deep laceration of the cornea.



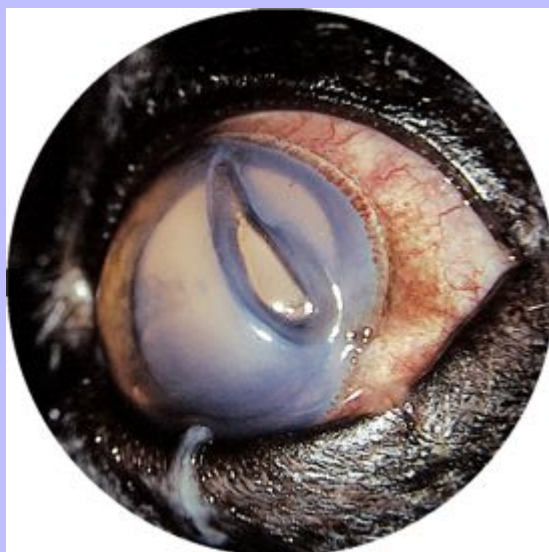

48

Color Atlas of Canine and Feline Ophthalmology

Figure 5-53 Corneal scar with anterior synechiae and cataract, presumably resulting from healed corneal perforation.

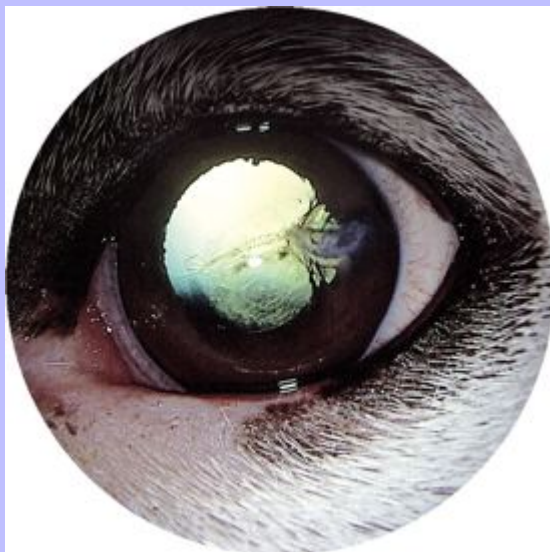

Figure 5-54 Slit lamp photograph of a perforating corneal laceration caused by a cat scratch. Hyphema is present in the pupil.



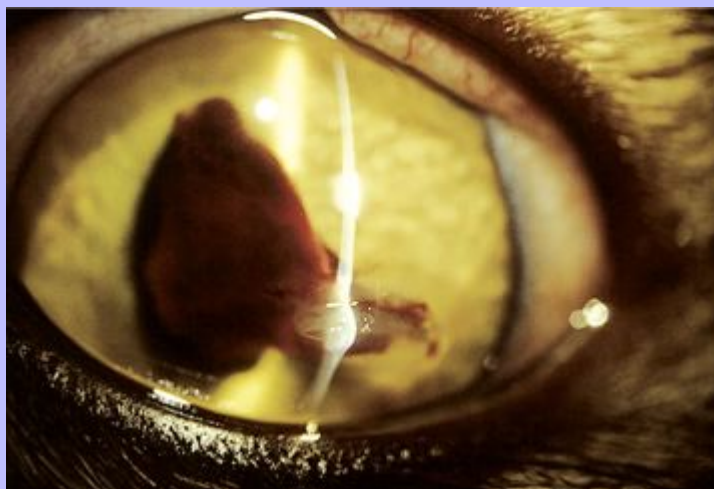

Color Atlas of Canine and Feline Ophthalmology

Figure 5-55 Healing corneoconjunctival transposition. Corneoconjunctival transpositions are half-thickness sliding corneoconjunctival grafts that work very well for the treatment of deep or perforated ulcers.



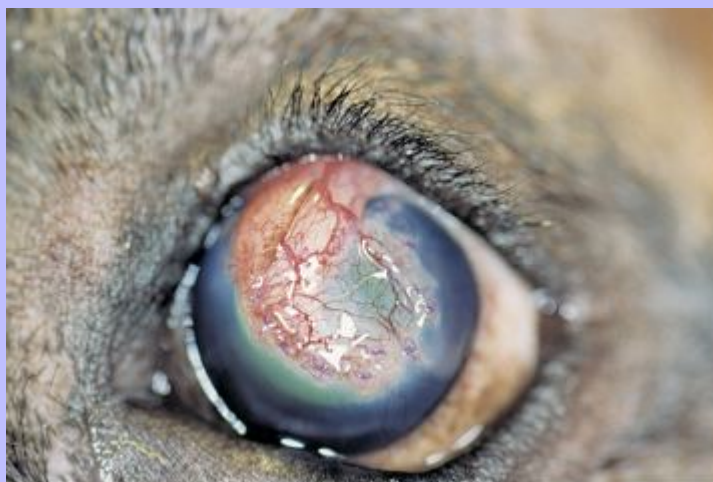

48

Figure 5-56 Healed corneoconjunctival transposition.



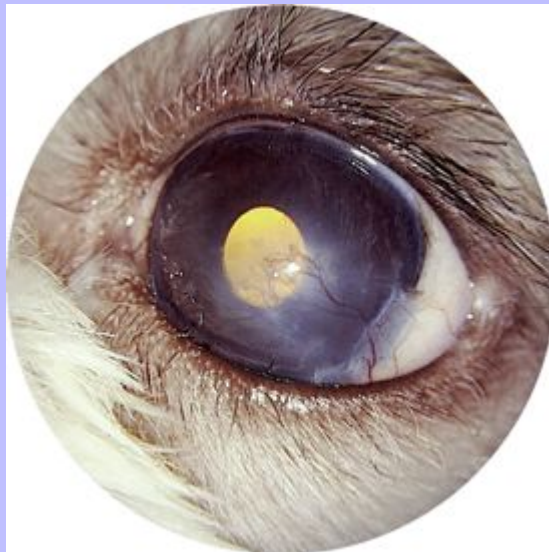

49

Color Atlas of Canine and Feline Ophthalmology

Figure 5-57 Pannus (chronic superficial keratitis) in a German shepherd dog. Corneal granulation tissue and neovascularization are seen in the temporal and central quadrants of this eye. Pannus is a lymphocytic-plasmacytic corneal infiltrate seen mostly in German shepherd dogs, usually arising from the temporal quadrant of the cornea. Pannus is a bilateral disease that is assumed to be immune mediated. Left untreated, it can lead to blindness, especially in geographic areas in which the ultraviolet index is high.

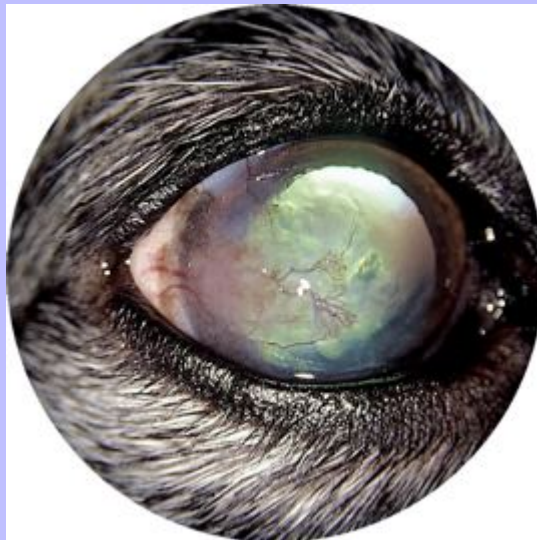

Figure 5-58 Pannus in a German shepherd dog. Neovascularization and granulation tissue are present.



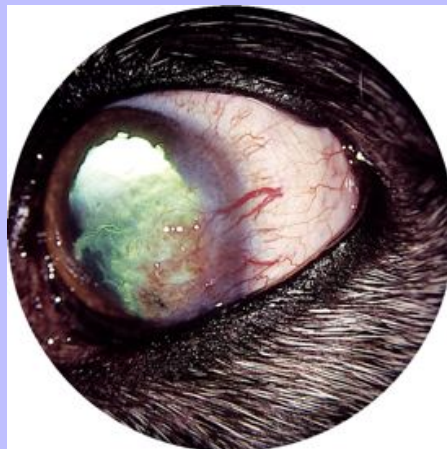

Color Atlas of Canine and Feline Ophthalmology

Figure 5-59 Pannus in a German shepherd dog, with corneal infiltrates and pigmentation.



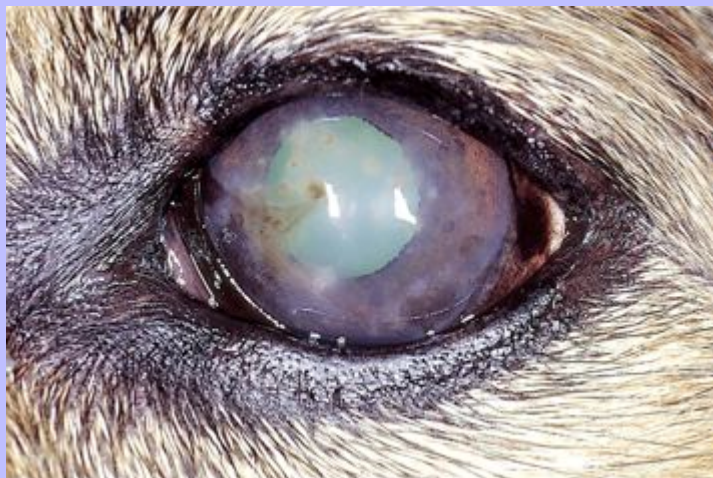

49

Figure 5-60 Pannus with pigmentation and inflammatory cell infiltrate in the cornea of a German shepherd dog.



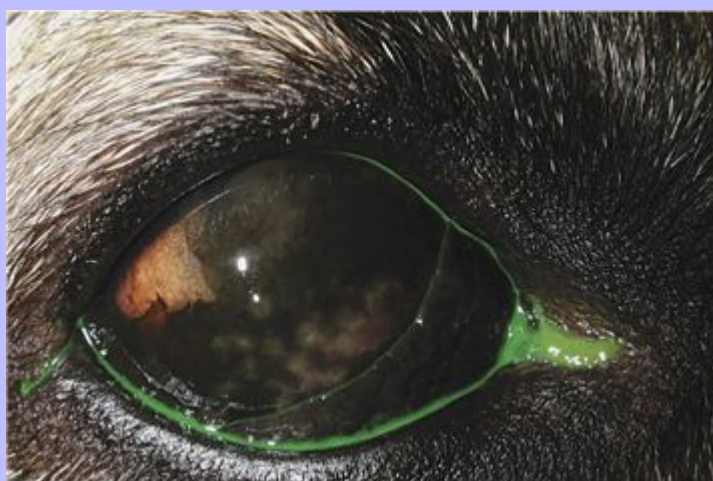

50

Color Atlas of Canine and Feline Ophthalmology

Figure 5-61 Pannus with a dense central band of corneal pigmentation in a German shepherd dog.



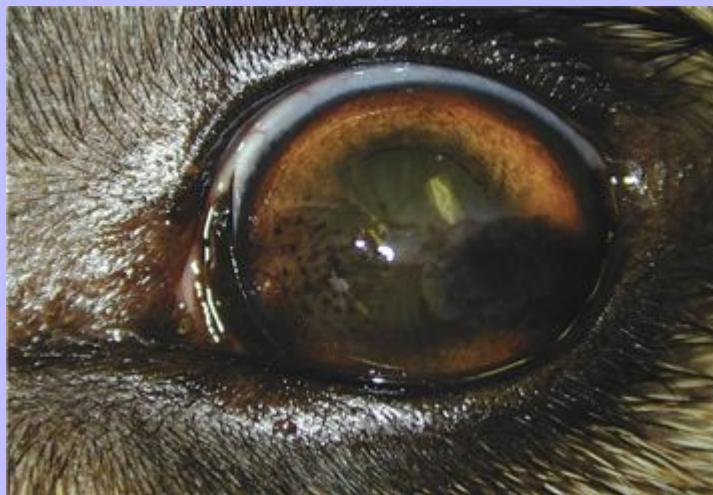

Figure 5-62 Pannus in a German shepherd dog. Note the asymmetry of the lesions.

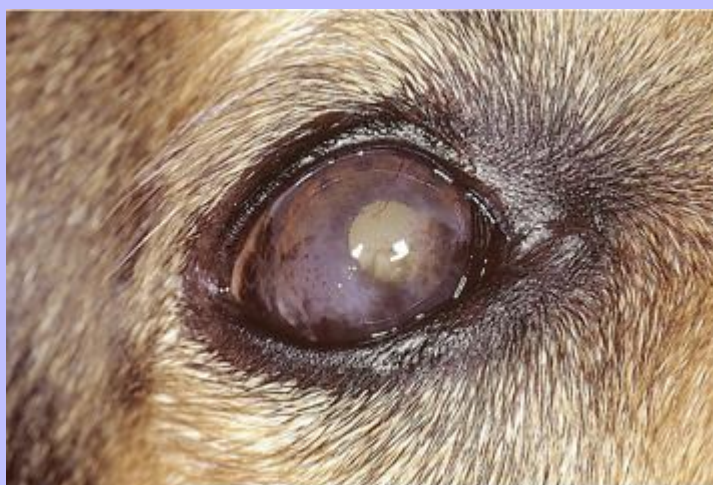

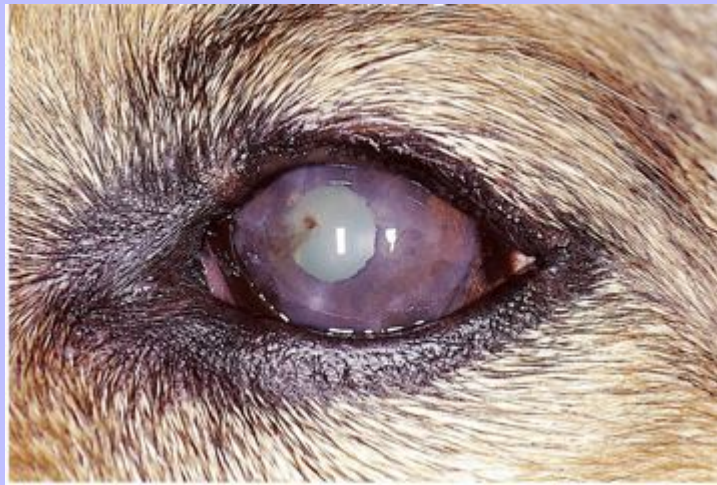

50

Figure 5-63 Pannus in a German shepherd dog. Neovascularization and granulation tissue are present.

51

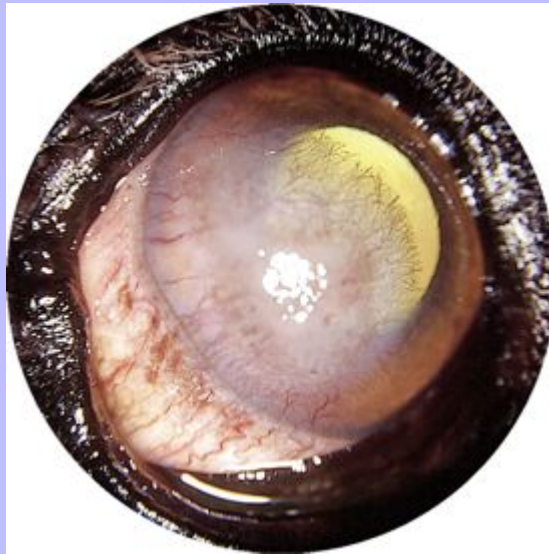

Color Atlas of Canine and Feline Ophthalmology

Figure 5-64 Pannus in a German shepherd dog. Pigmentation in the cornea with no fluorescein uptake after fluorescein staining.

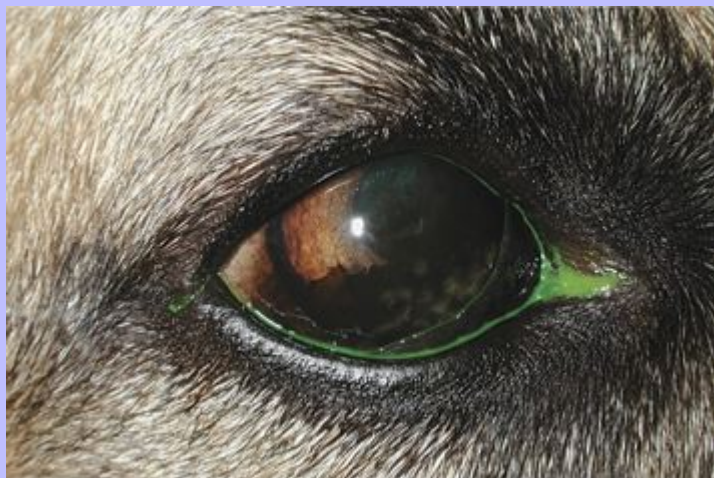

Figure 5-65 Pannus in a 5-year-old German shepherd dog being treated with topical dexamethasone.



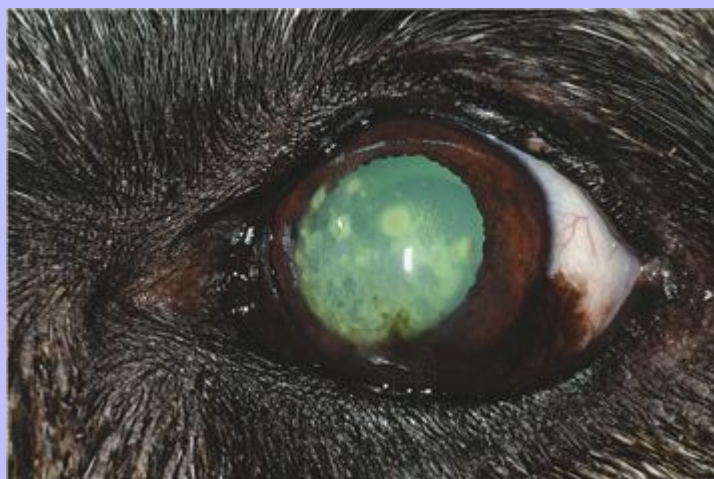

Color Atlas of Canine and Feline Ophthalmology

Figure 5-66 Occasionally pannus is seen in breeds other than the German shepherd. Pannus in a greyhound is shown here. Corneal scarring, neovascularization, and corneal deposit of lipid are present.



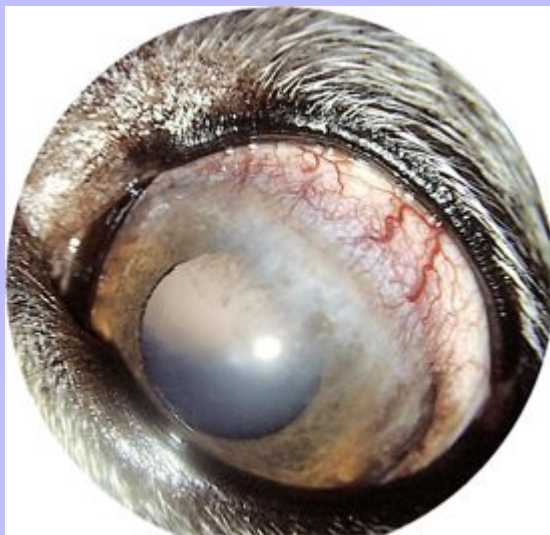

51

Figure 5-67 Pannus in a Pembroke Welsh corgi. Cellular infiltrates are present, as well as neovascularization in the temporal quadrant.

52



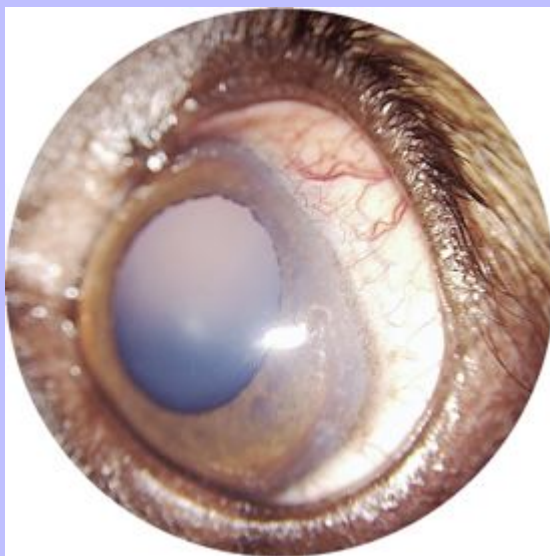

Color Atlas of Canine and Feline Ophthalmology

Figure 5-68 Corneal sequestrum in a cat. A corneal sequestrum is an area of necrotic stroma that takes on a brown color from the tear porphyrins. Sequestra can be associated with chronic ulceration, entropion, and herpesvirus keratitis, especially in animals undergoing treatment with corticosteroids.

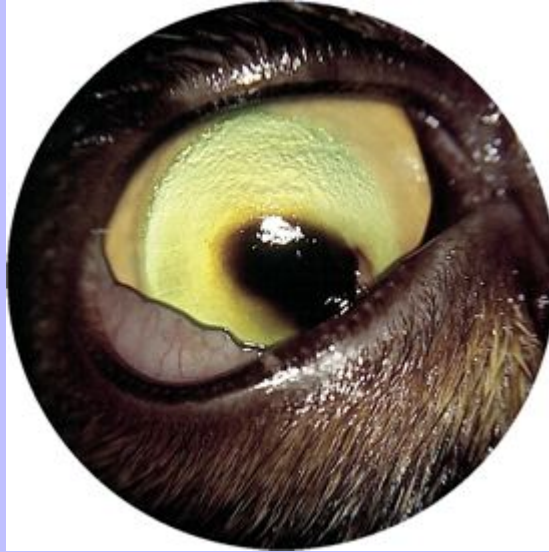

Figure 5-69 Corneal sequestrum in a cat (the faint brown opacity in the central cornea).



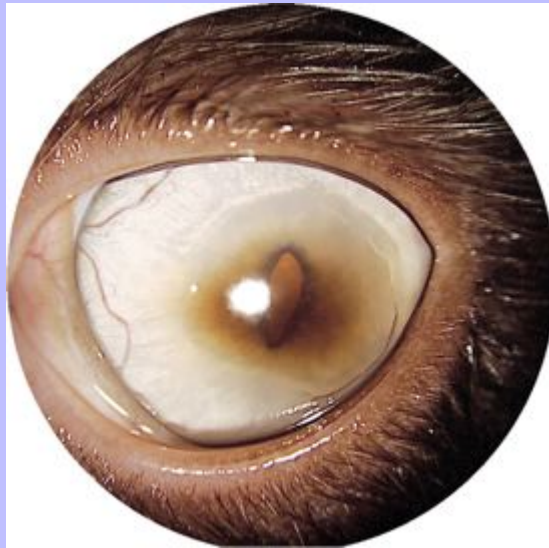

Color Atlas of Canine and Feline Ophthalmology

Figure 5-70 Sequestrum in a cat.



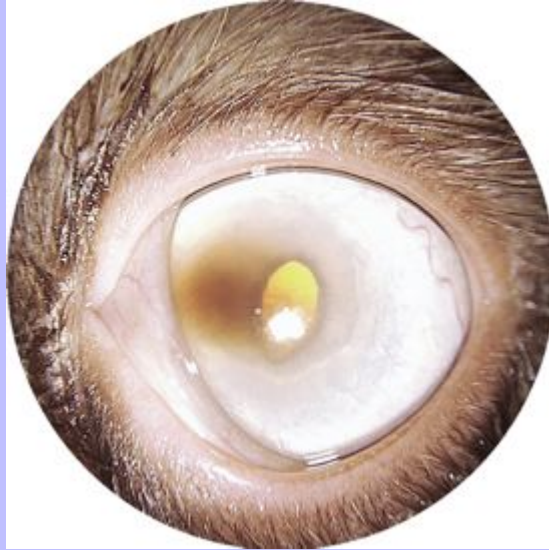

52

Figure 5-71 Corneal sequestrum in a cat.



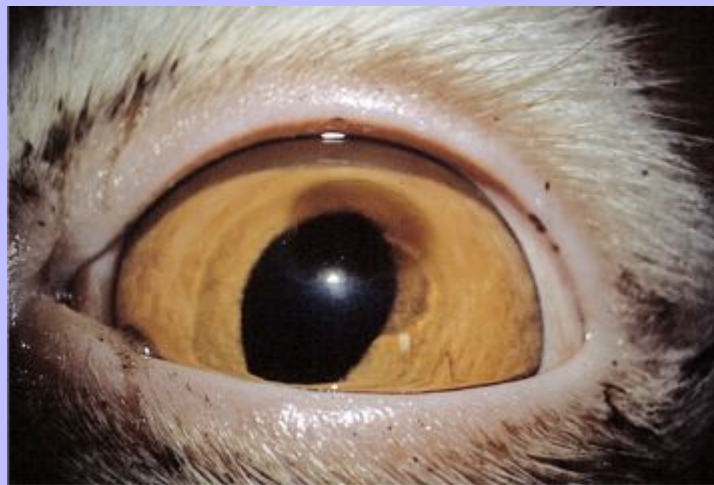

53

Color Atlas of Canine and Feline Ophthalmology

Figure 5-72 Sequestrum in a cat with lower eyelid entropion.

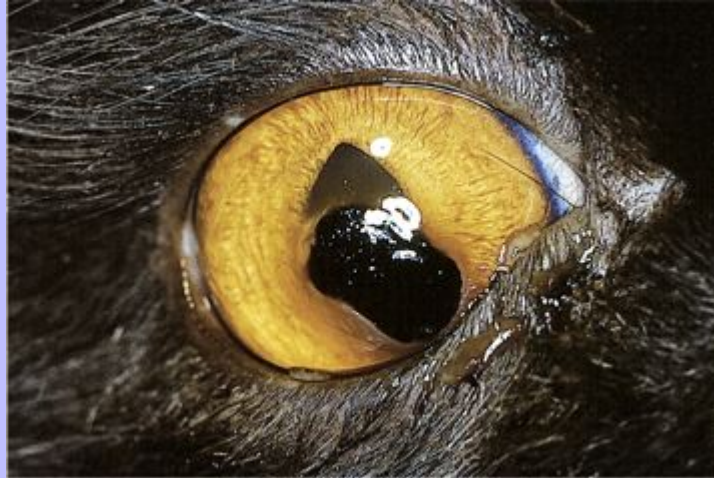

Figure 5-73 Typical doughnut-shaped inherited corneal stromal (lipid) dystrophy in a 4-year-old Siberian husky. Corneal dystrophies are a nebulous group of inherited, bilateral diseases that can affect epithelium, stroma, or endothelium. Stromal dystrophies are associated with deposition of lipids in the stroma.



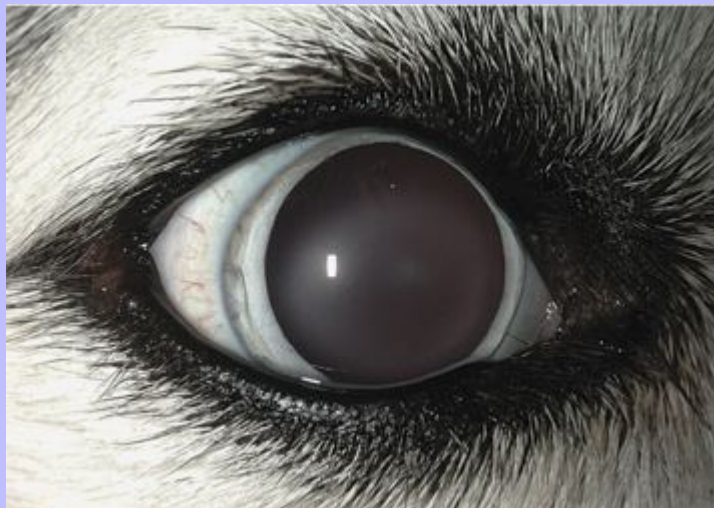

Color Atlas of Canine and Feline Ophthalmology

Figure 5-74 Corneal dystrophy in a Boston terrier. Lipid deposition has occurred in the central and temporal cornea.



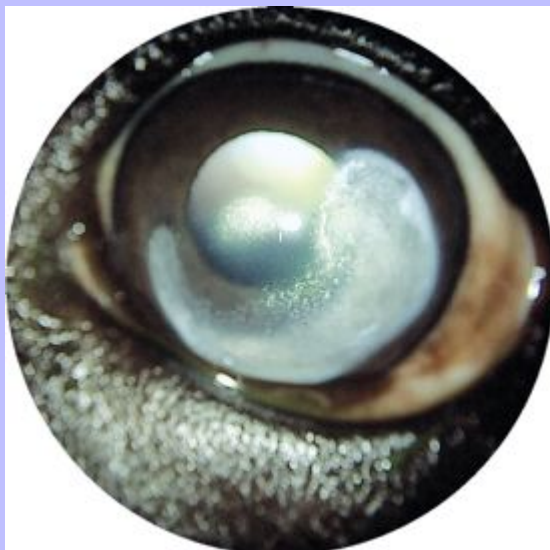

53

Figure 5-75 Stromal lipid dystrophy in a Shetland sheepdog.



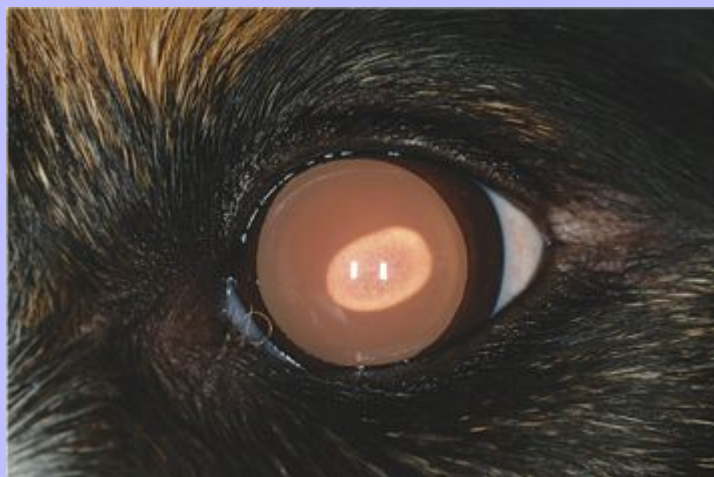

54

Color Atlas of Canine and Feline Ophthalmology

Figure 5-76 Inherited corneal dystrophy in a Shetland sheepdog. Lipid infiltrates and corneal neovascularization are present.

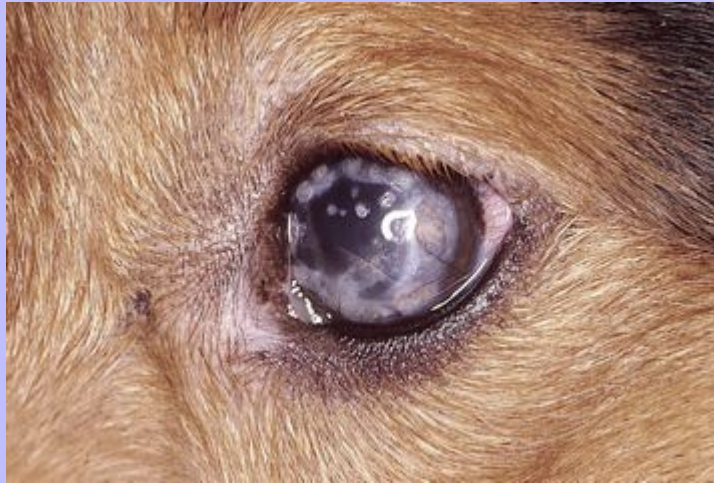

Figure 5-77 Inherited corneal dystrophy in a Shetland sheepdog. The opposite eye of the dog in [Figure 5-76](#) is shown.



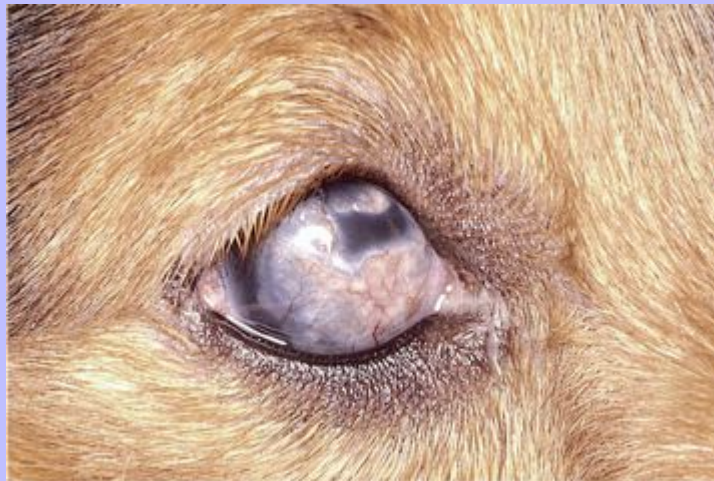

Color Atlas of Canine and Feline Ophthalmology

Figure 5-78 Corneal dystrophy with central anterior stromal lipid deposits in an Australian shepherd.



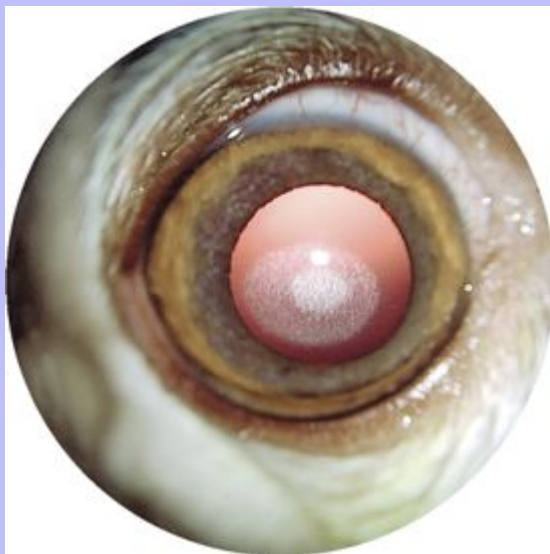

54

Figure 5-79 Endothelial dystrophy temporally (corneal edema [*small arrows*]), iris sphincter atrophy (*large arrow*), and incipient anterior cortical cataract in a Boston terrier.



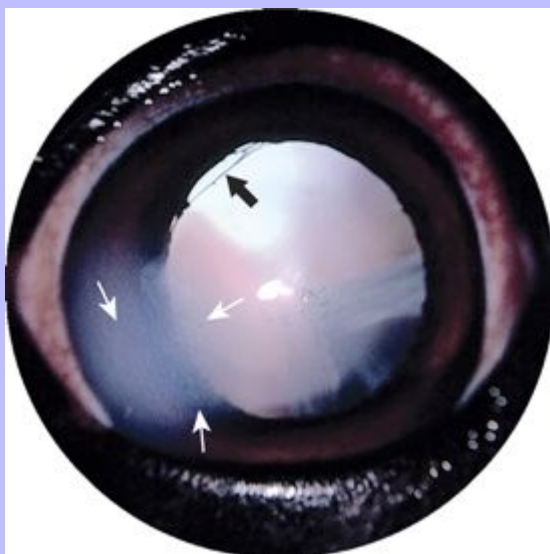

55

Color Atlas of Canine and Feline Ophthalmology

Figure 5-80 Endothelial dystrophy that is causing corneal edema in a Boston terrier.

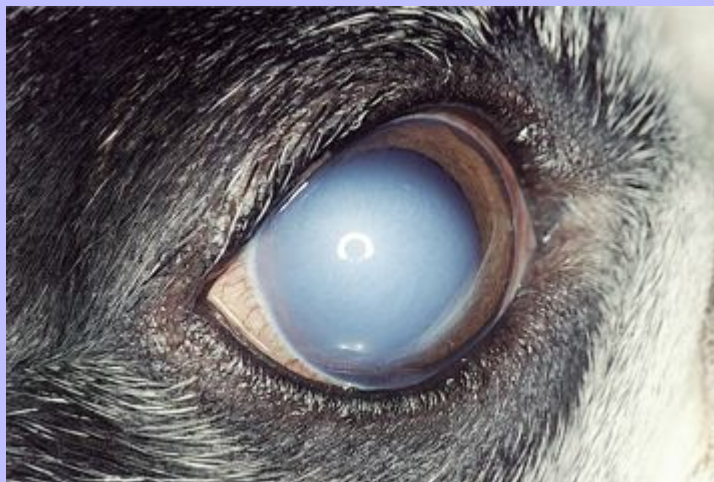

Figure 5-81 Corneal endothelial dystrophy in a basset hound. Corneal edema, vascularization, and scarring secondary to corneal erosions are present.



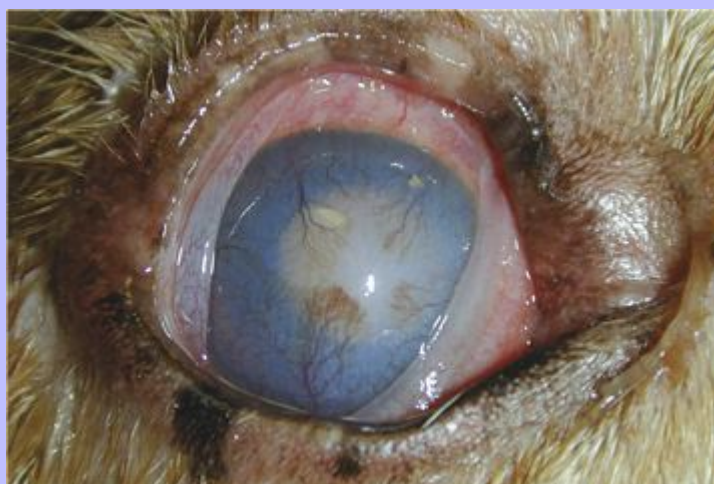

Color Atlas of Canine and Feline Ophthalmology

Figure 5-82 Diffuse corneal edema in a Boston terrier with endothelial dystrophy.



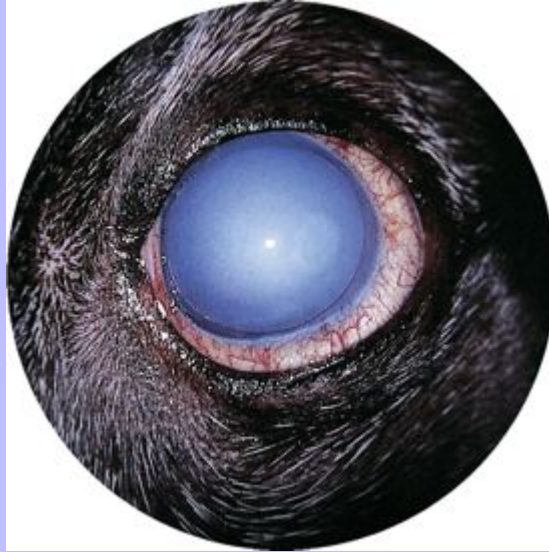

55

Figure 5-83 Slit lamp photograph of corneal endothelial dystrophy in a Chihuahua. Note the fluid-filled lacunae under the corneal epithelium.

56



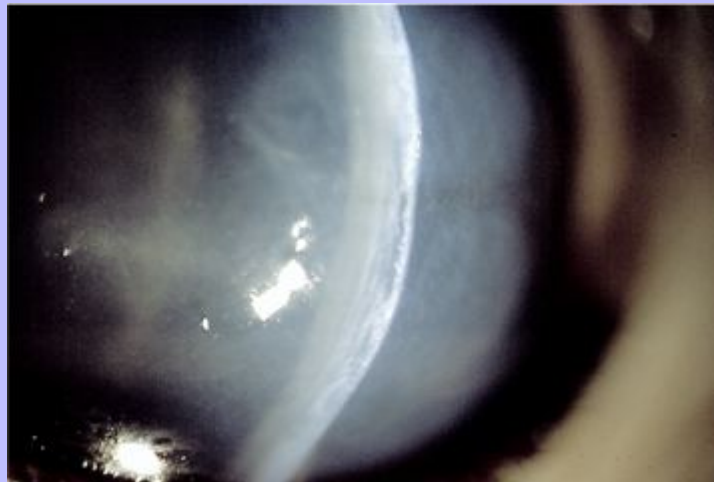

Color Atlas of Canine and Feline Ophthalmology

Figure 5-84 Lipid degeneration in a Shetland sheepdog crossbreed with hypothyroidism. Also present is iris sphincter atrophy. Lipid degenerations in the cornea usually appear in older dogs in which lipid or minerals are deposited in the corneal stroma.

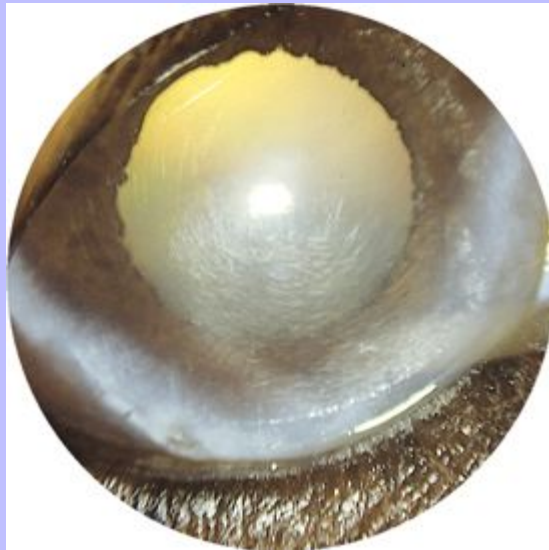

Figure 5-85 Lipid keratopathy in a Siamese cat with severe hypertriglyceridemia.



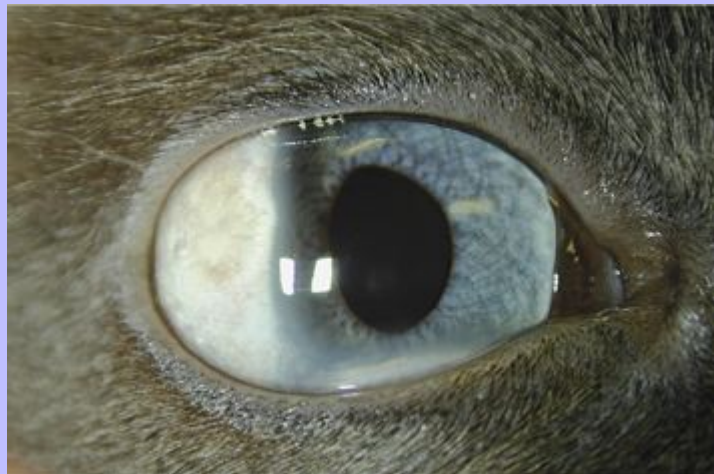

Color Atlas of Canine and Feline Ophthalmology

Figure 5-86 Perilimbal arcus lipoides in a German shepherd dog with hypothyroidism. Arcus lipoides is a bow-shaped area (arc) of lipid that parallels the limbus, usually with a clear area of cornea between the limbus and lipid.



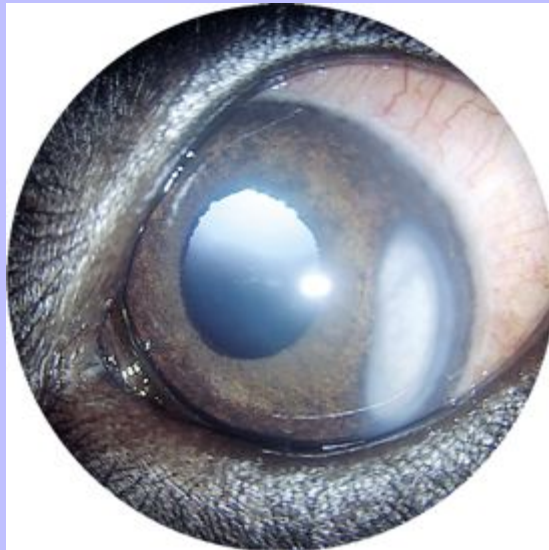

56

Figure 5-87 Cocker spaniel with arcus lipoides resulting from hypothyroidism.



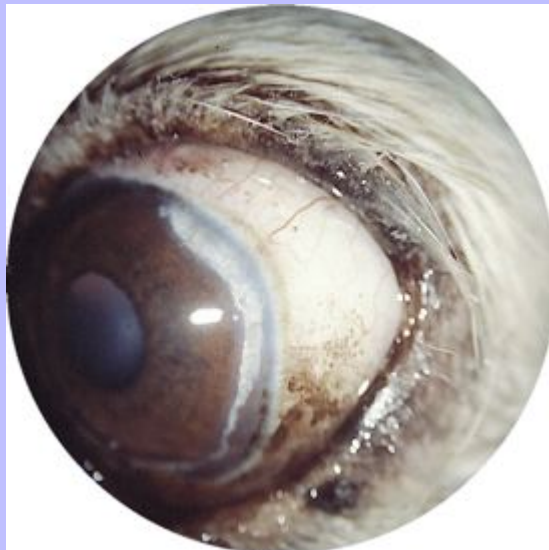

57

Color Atlas of Canine and Feline Ophthalmology

Figure 5-88 Dense infiltration of lipid in the corneal stroma with accompanying neovascularization. The cause of the condition was unknown.

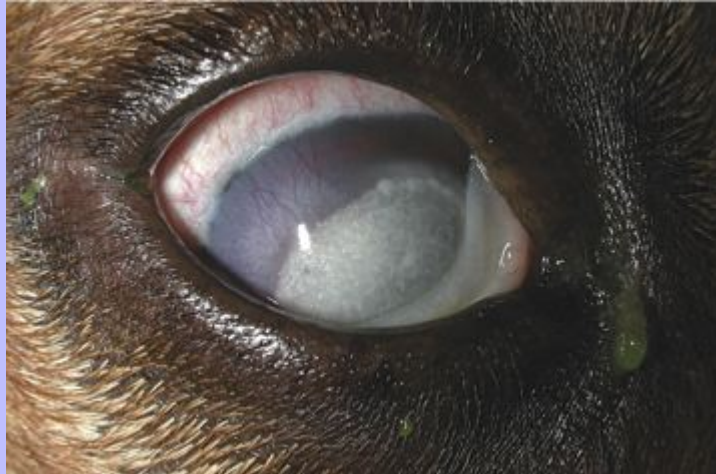

Figure 5-89 Corneal degeneration with lipid infiltrates and neovascularization, in a slit lamp photograph.



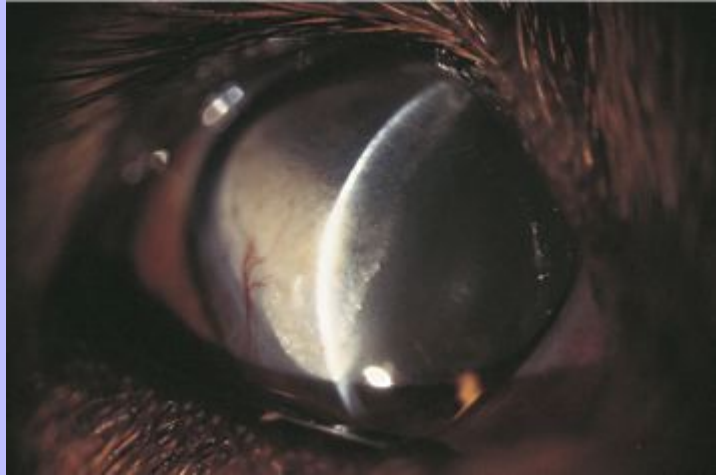

Color Atlas of Canine and Feline Ophthalmology

Figure 5-90 Slit lamp photograph of corneal degeneration in a dachshund. The white infiltrate is probably lipid. Flattening of the cornea has occurred centrally.



57

Figure 5-91 Perilimbal corneal degeneration in a Shetland sheepdog crossbreed with hypothyroidism. Lipid deposits in the stroma are present, as is neovascularization.

58

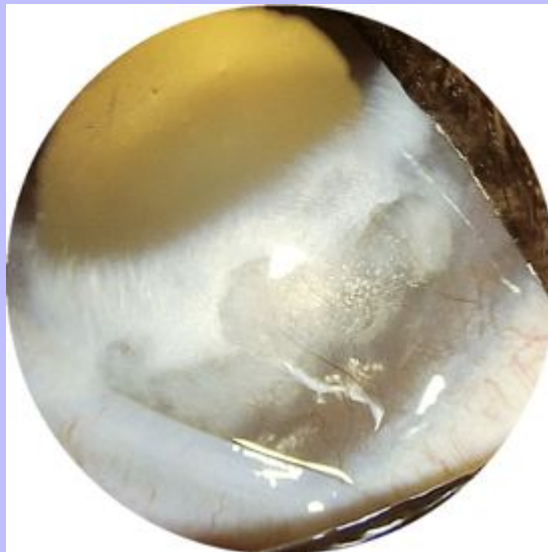

Color Atlas of Canine and Feline Ophthalmology

Figure 5-92 Corneal degeneration in a dog. Lipid deposition is present in the anterior corneal stroma.

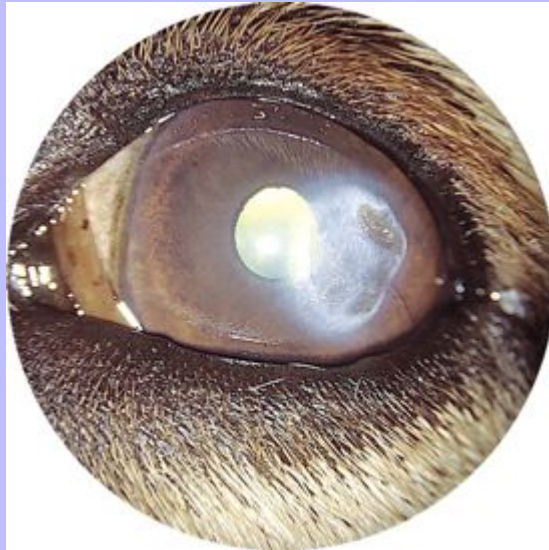

Figure 5-93 Corneal degeneration in an elderly mixed-breed dog. Thinning of the central corneal stroma with surrounding lipid and mineralization has occurred.



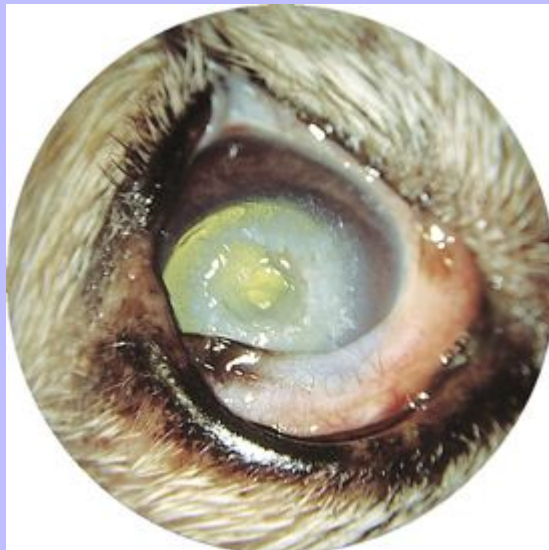

Color Atlas of Canine and Feline Ophthalmology

Figure 5-94 Corneal degeneration in a dog. Note the neovascularization and lipid deposition in the corneal stroma centrally.



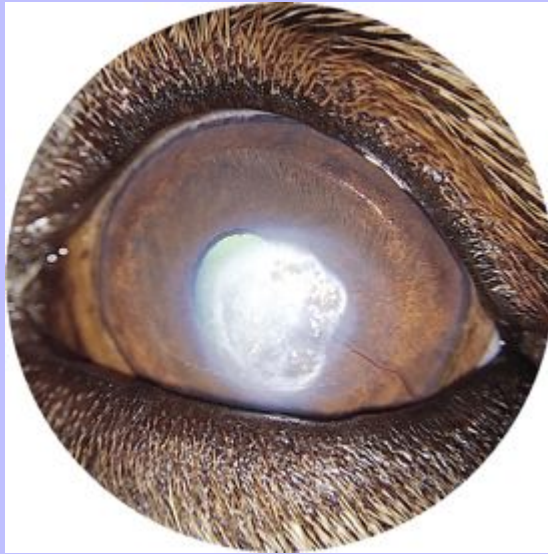

58

Figure 5-95 Corneal degeneration in an elderly dog. Anterior corneal stromal spicules are present. Negative fluorescein stain.



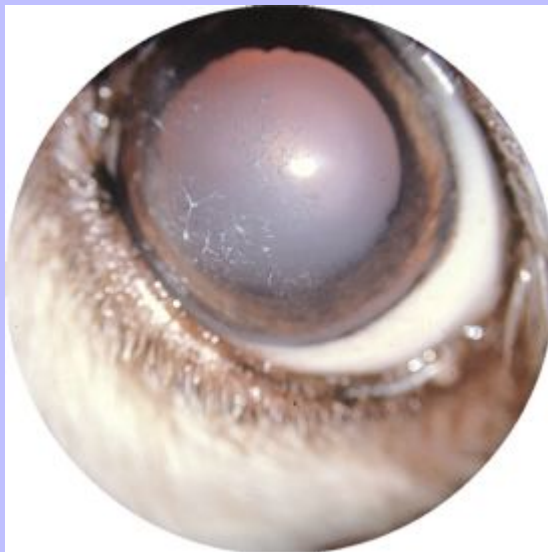

59

Color Atlas of Canine and Feline Ophthalmology

Figure 5-96 Intrastromal corneal hemorrhage (*arrows*), corneal neovascularization, and corneal lipid degeneration in a dog.

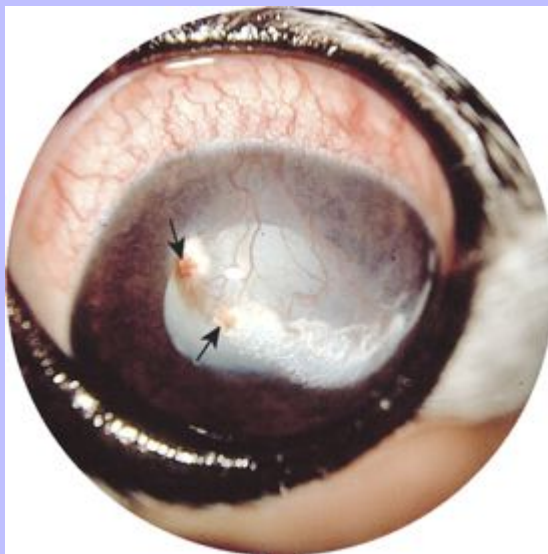

Figure 5-97 Medial trichiasis and pigmentary (superficial) keratitis. A hypermature cataract and mild lens-induced uveitis (diffuse corneal edema and dark iris pigmentation) are also present.



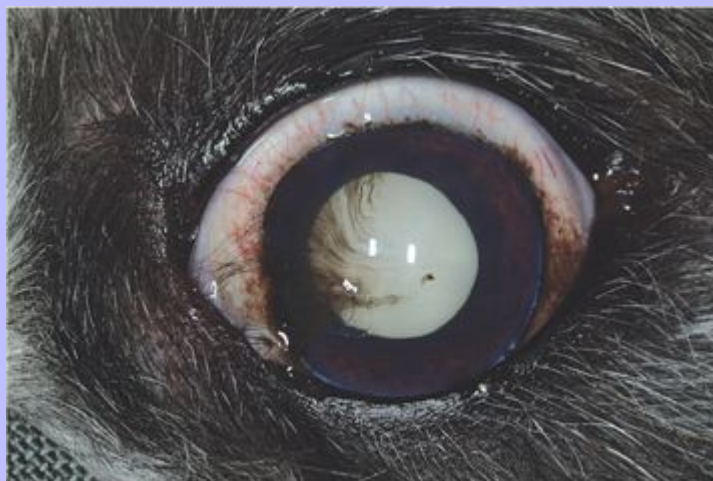

59

Figure 5-98 Pekingese with nasal fold trichiasis and KCS. Mucopurulent discharge adheres to the cornea, and superficial pigment has infiltrated the corneal epithelium.

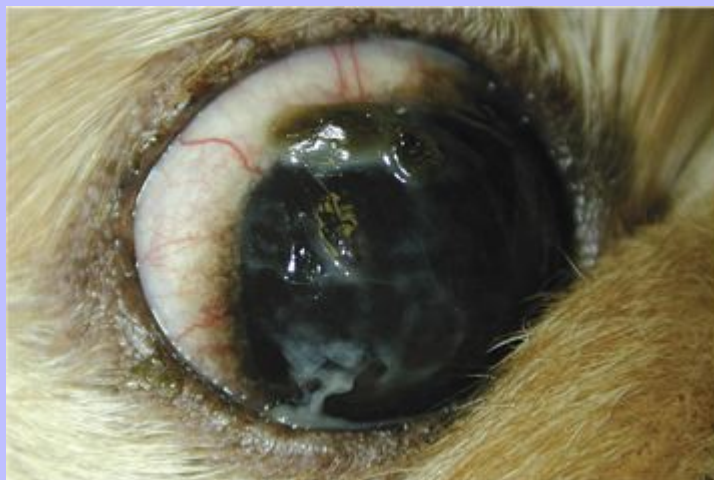

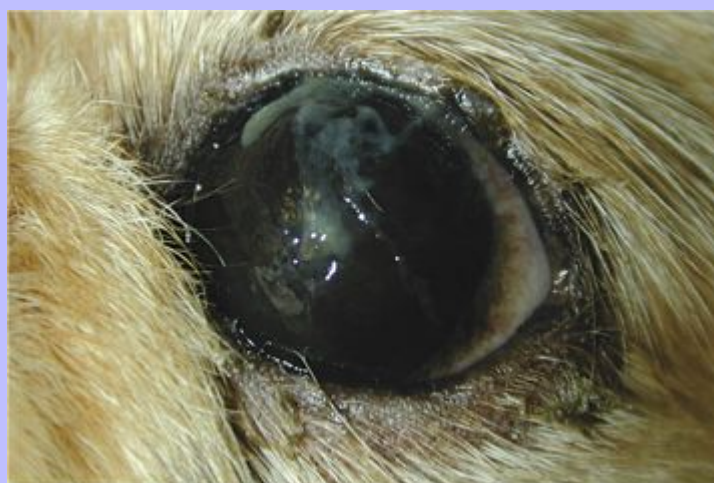

Color Atlas of Canine and Feline Ophthalmology

Figure 5-99 Endothelial pigmentation in an otherwise normal-appearing eye of an English pointer.



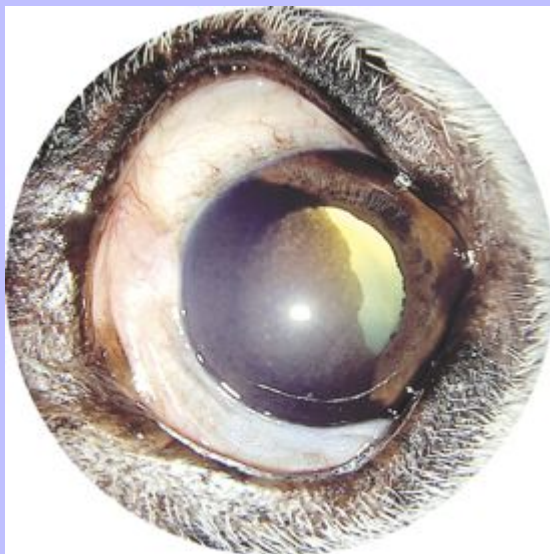

Figure 5-100 Presumed inclusion cyst at the level of Descemet's membrane in a bichon frise 1 year after cataract surgery. The lesion occurred at the site of the corneal incision.



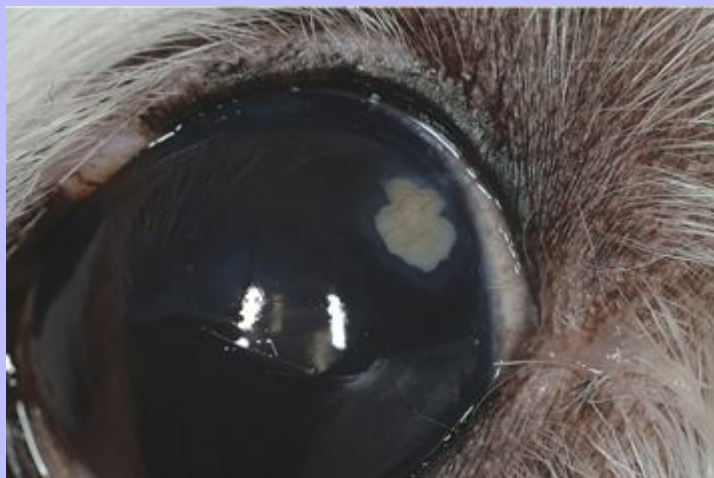

60

Figure 5-101 Epithelial inclusion cyst at the site of a previous corneal injury and ulceration.

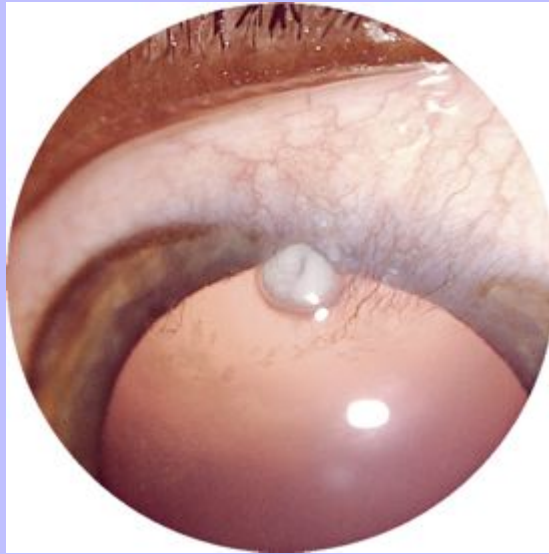

Figure 5-102 Nasal limbal hemangiosarcoma in a Boston terrier.



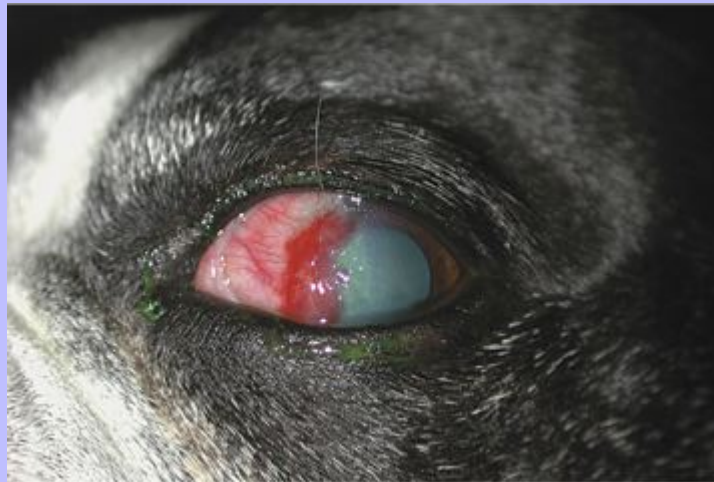

Color Atlas of Canine and Feline Ophthalmology

Figure 5-103 Limbal melanoma in a Labrador retriever.



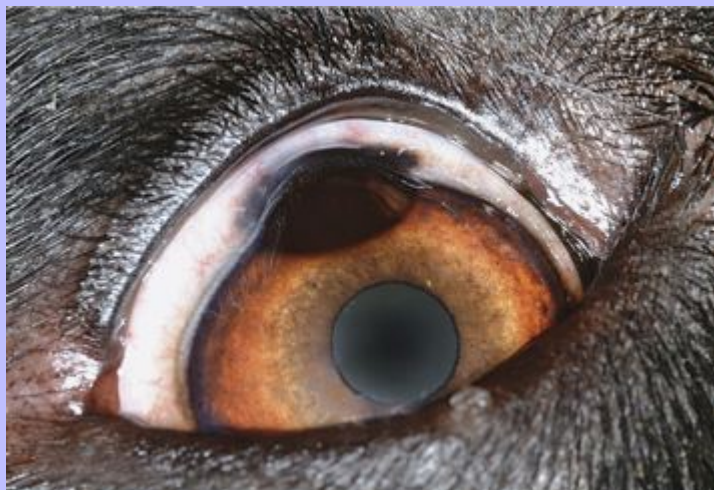

Figure 5-104 Limbal melanoma in a dog.



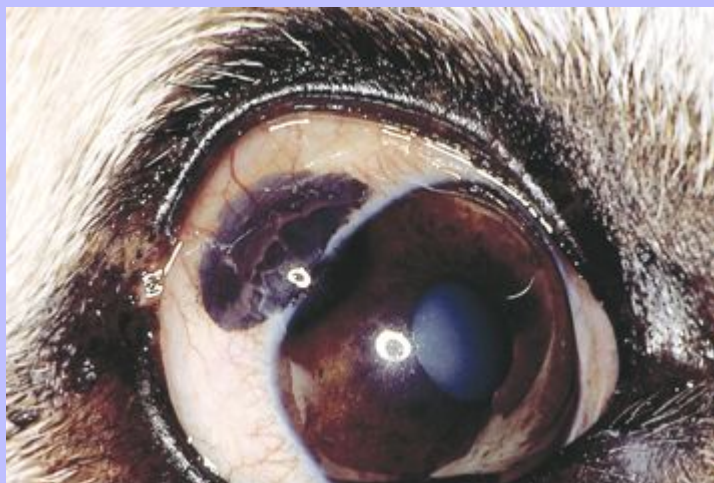

Color Atlas of Canine and Feline Ophthalmology

6 Chapter 6 Sclera

62

6.1 INTRODUCTION

The sclera is the fibrous outer coat of the eye—a continuation of the cornea, but, unlike the latter, nontransparent. Few conditions affect the sclera, and these are poorly understood. Episcleritis and nodular granulomatous episclerokeratitis are illustrated in this chapter.

Figure 6-1 “Red eye” resulting from episcleritis. Episcleritis is an inflammation of the superficial layers of the sclera, often presumed to be immune mediated.

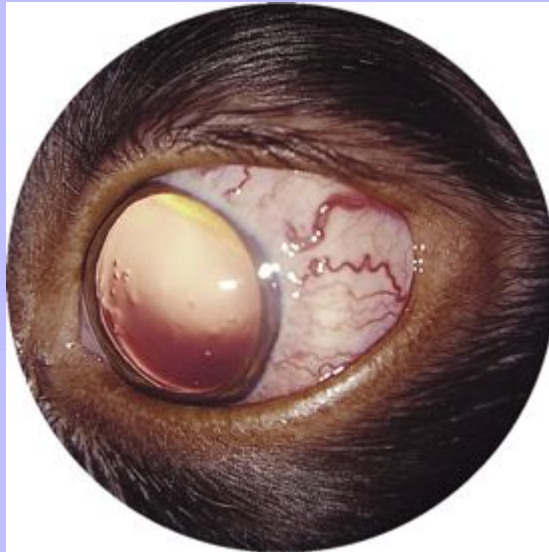

Figure 6-2 Episcleritis in an American cocker spaniel.



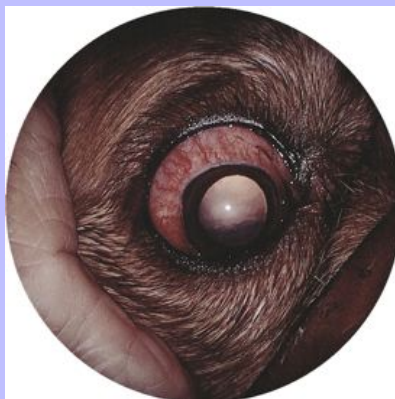

62

Figure 6-3 Episcleritis and associated corneal edema and neovascularization.
(Courtesy Dr. Robert Playter.)

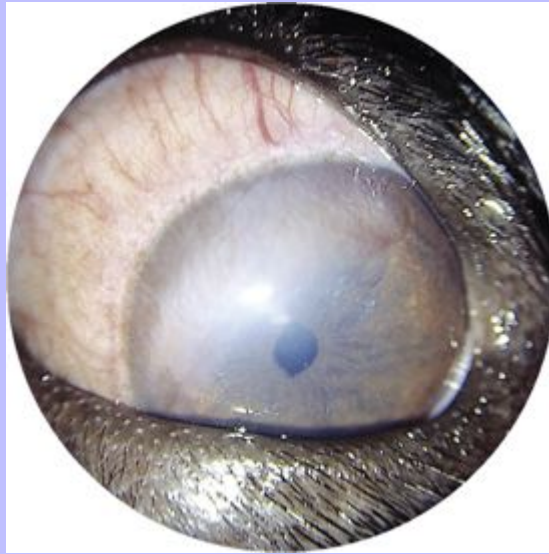

Figure 6-4 Episcleritis in a dog with associated corneal edema.



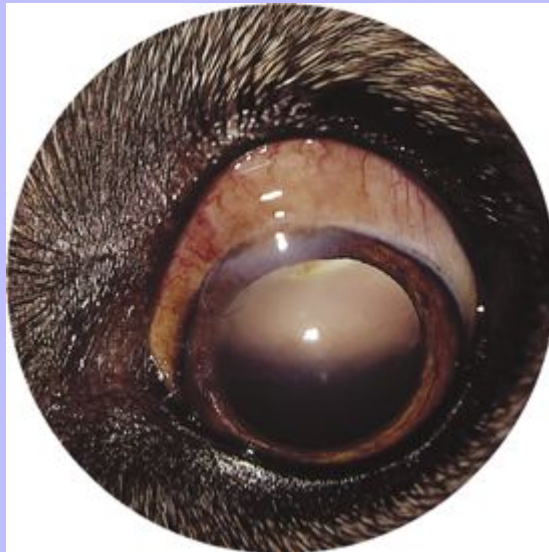

Color Atlas of Canine and Feline Ophthalmology

Figure 6-5 Episcleritis. Nodular swelling of the sclera is present.

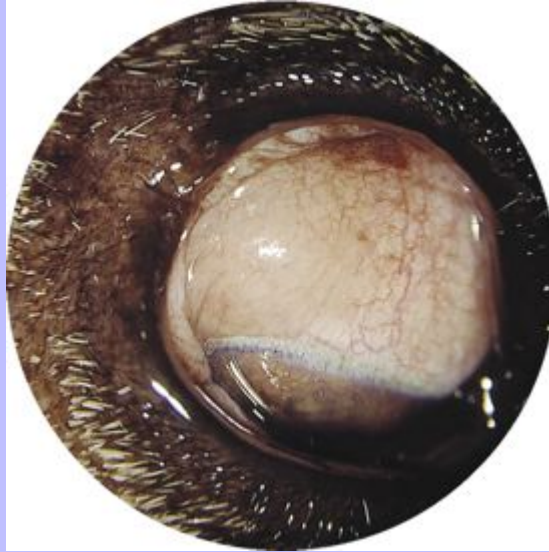

Figure 6-6 Vascular tumor in the sclera of a dog.



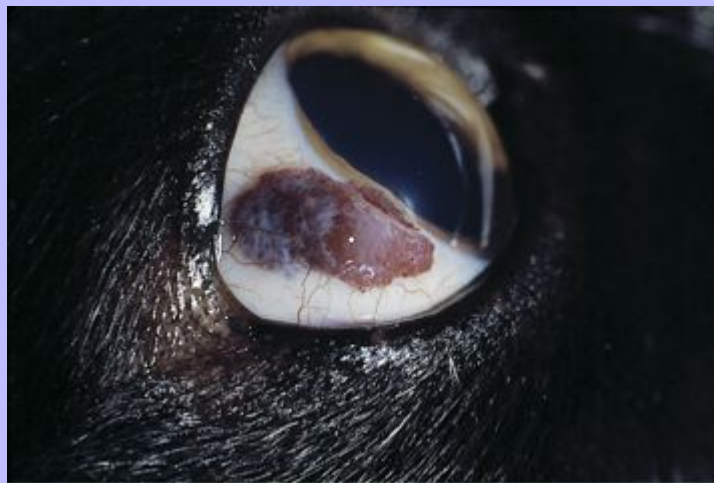

63

Figure 6-7 Nodular granulomatous episclerokeratitis (NGE) in a collie. NGE is a bilateral proliferative disease seen most commonly in collies and Shetland sheepdogs and is characterized by chronic granulomatous infiltrates of the sclera, eyelids, and cornea and occasionally the anterior chamber.



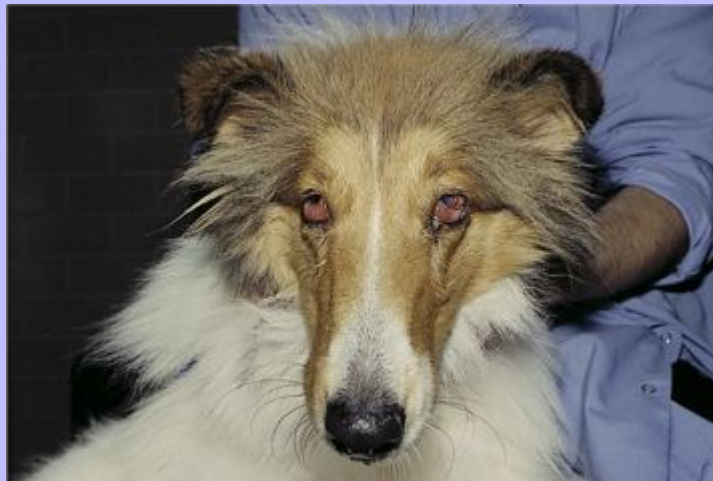

Figure 6-8 Close-up of the left eye of the collie in [Figure 6-7](#).



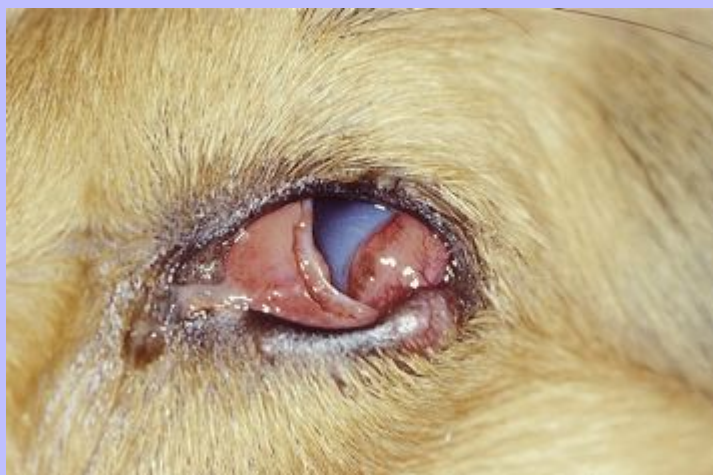

Color Atlas of Canine and Feline Ophthalmology

Figure 6-9 Close-up of the right eye of the collie in [Figure 6-7](#).

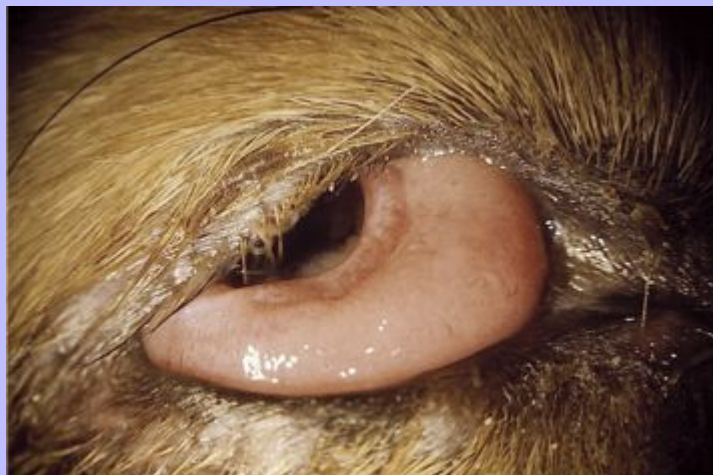

Figure 6-10 Collie in [Figures 6-7 to 6-9](#) after 2 weeks of treatment with Imuran and prednisone.



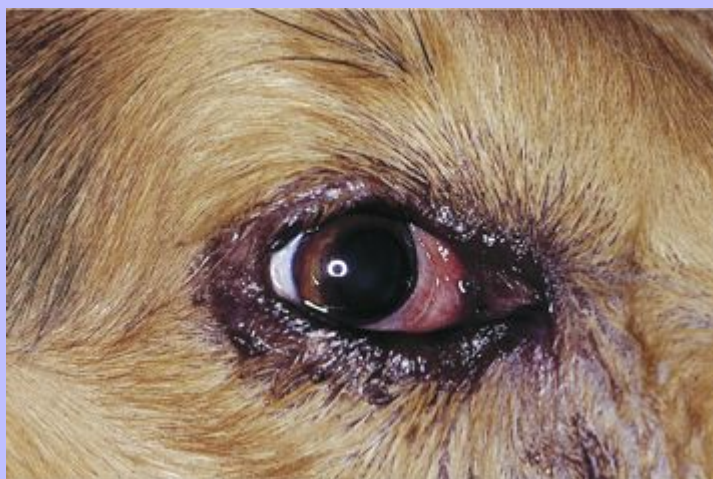

Color Atlas of Canine and Feline Ophthalmology

Figure 6-11 Episcleritis and corneal lipid infiltrate in a dog.



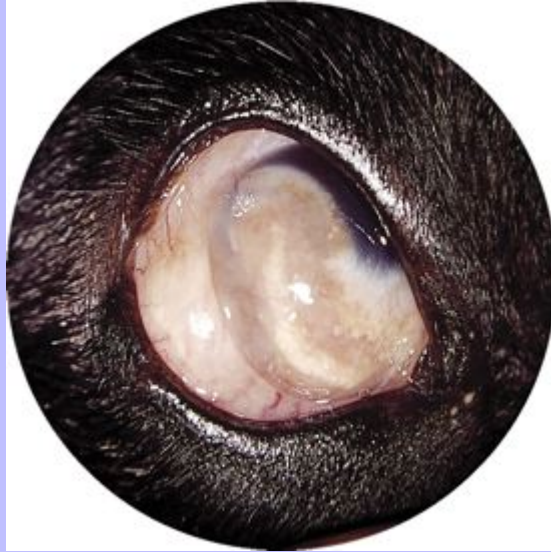

Color Atlas of Canine and Feline Ophthalmology

65

7 Chapter 7 Uvea

7.1 INTRODUCTION

The internal vascular layers of the eye—the iris and ciliary body in the anterior segment and the choroid of the posterior segment—make up the uvea. These layers are composed of dense networks of blood vessels of various sizes and have varying degrees of pigmentation. Consequently, the pathology that affects these layers reflects their vascular basis—inflammation, hematogenous spread of infectious agents, and neoplasms. The most significant lesions of the uvea are inflammatory. Various congenital uveal abnormalities, often hereditary, such as colobomas and persistent pupillary membranes, pigmentation variations, uveal cysts, and tumors, are also frequently seen in small animal practice.

Figure 7-1 Normal cat iris with major arterial circle.

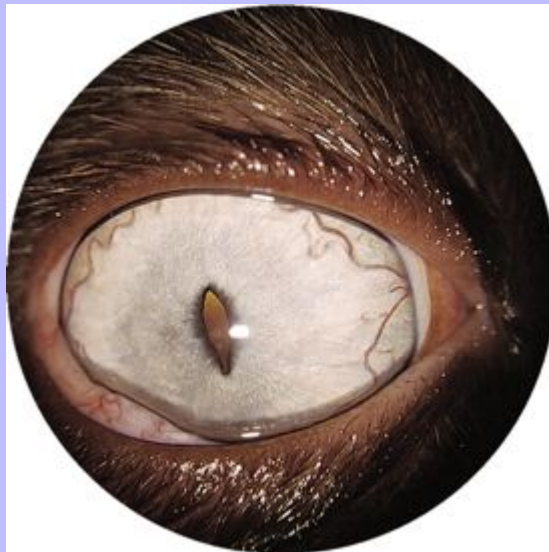

Figure 7-2 Aniridia in a dog.



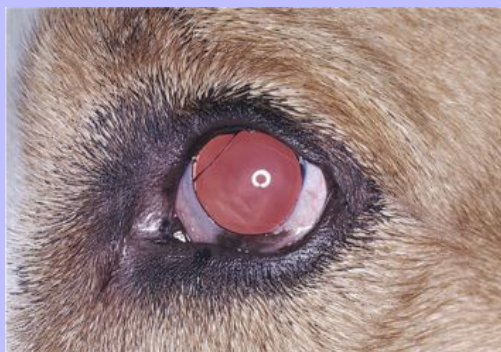

65

Figure 7-3 Iris coloboma extending nasally in an Australian shepherd. A coloboma is a congenital defect—in this case, in the nasal iris—that involves the sphincter muscle. Iris colobomas are hereditary in this breed and can be associated with multiple ocular anomalies.



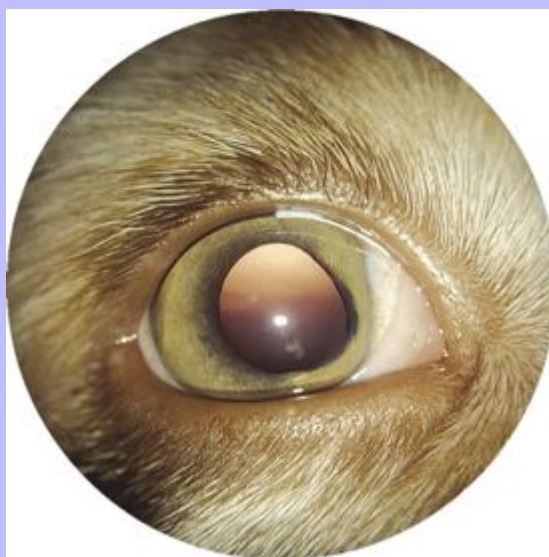

Figure 7-4 Iris coloboma extending nasally in the pupil of an Australian shepherd.

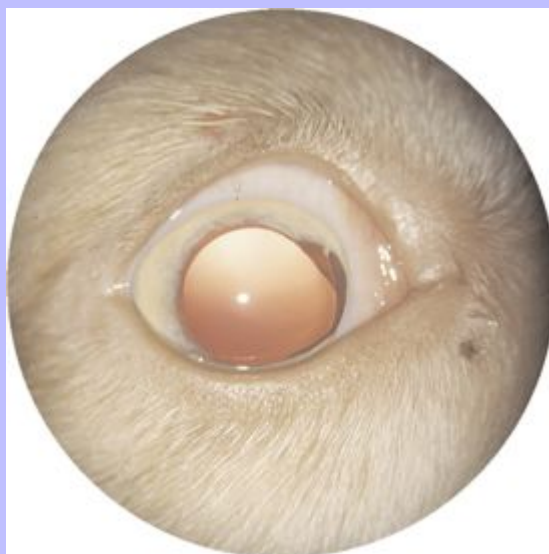

Color Atlas of Canine and Feline Ophthalmology

Figure 7-5 Australian shepherd with dyscoria. Dyscoria is abnormally shaped pupil; usually a dyscoric pupil is not round and is eccentric in the iris. The condition is hereditary in Australian shepherds and is associated with multiple ocular anomalies.



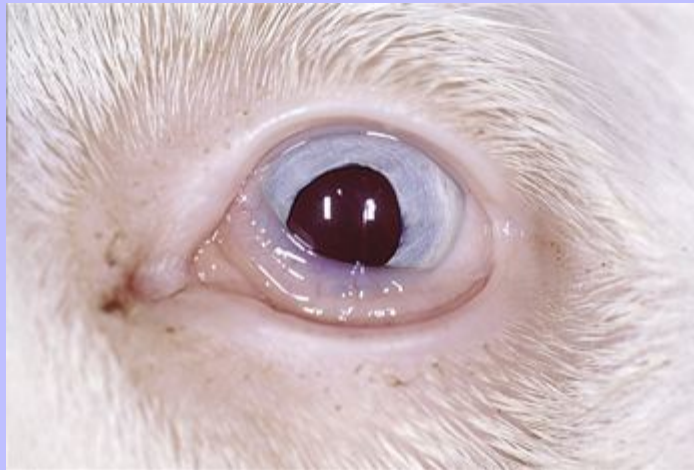

Figure 7-6 Iris coloboma.



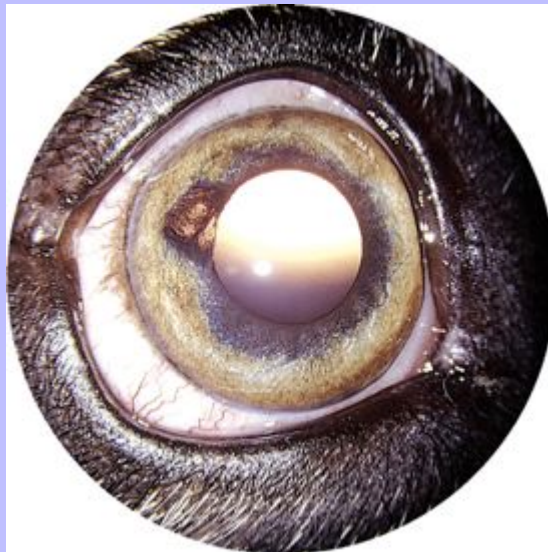

66

Figure 7-7 Iris coloboma extending nasally and heterochromia iridis in an Australian shepherd. This coloboma involves the iris dilator muscle.



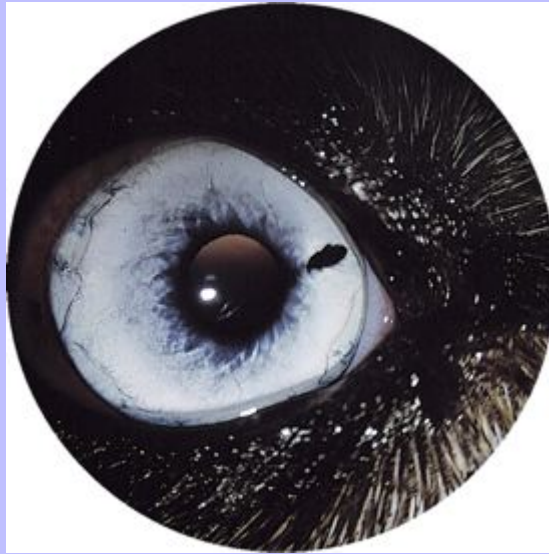

Figure 7-8 Iris-to-lens persistent pupillary membrane (PPM). PPMs are remnants of the vasculature that fills the anterior chamber during fetal development of the eye. Iris-to-lens PPMs are usually associated with cataracts where the PPM touches the lens capsule.



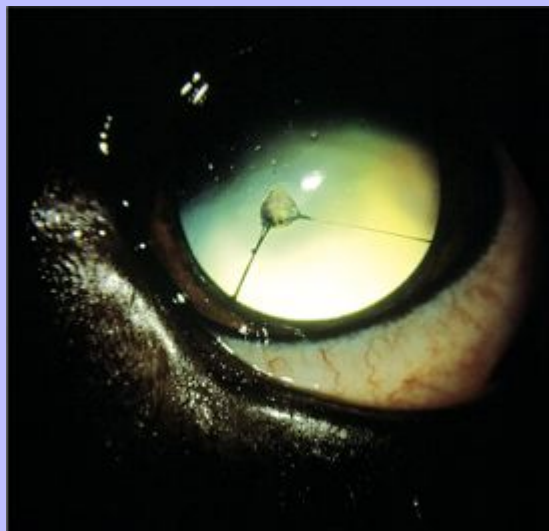

Color Atlas of Canine and Feline Ophthalmology

Figure 7-9 Iris-to-lens PPM showing attachment of the PPM to the iris collarette.



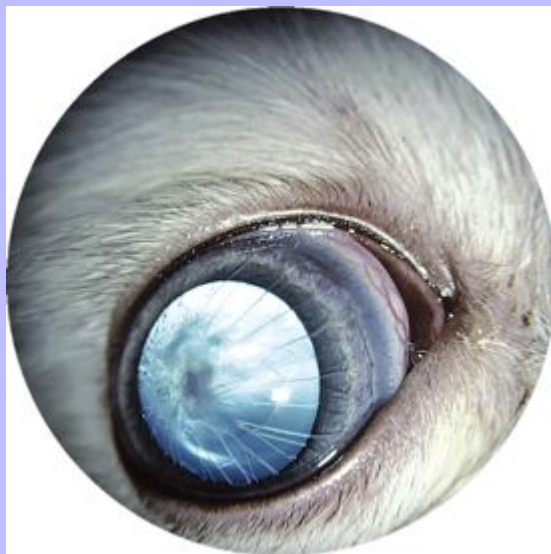

Figure 7-10 Iris-to-lens PPM. Same dog as in [Figure 7-9](#).



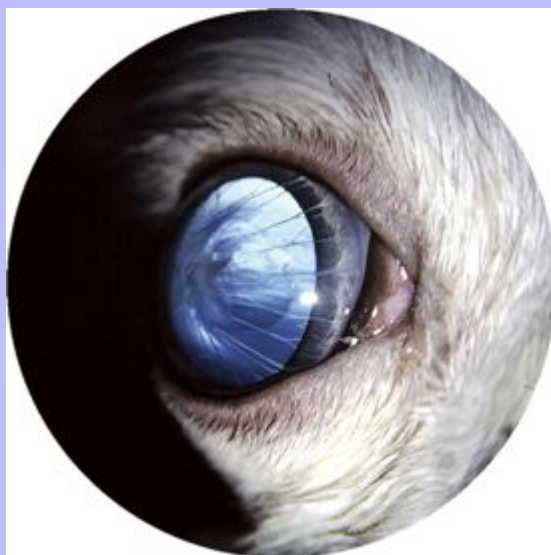

67

Figure 7-11 PPM: iris to lens and iris to iris.

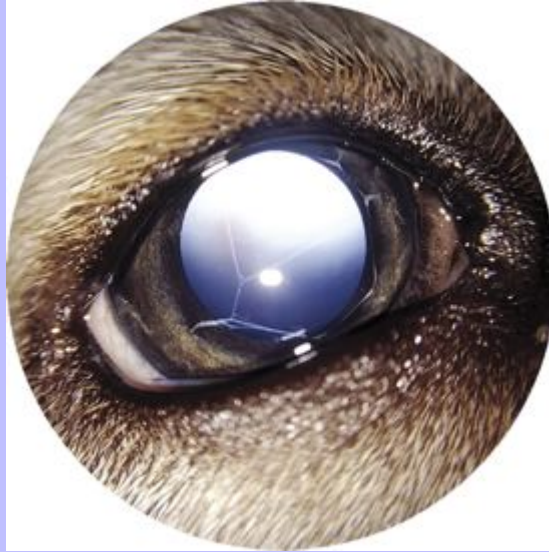

Figure 7-12 Iris-to-lens PPM in a Doberman pinscher.



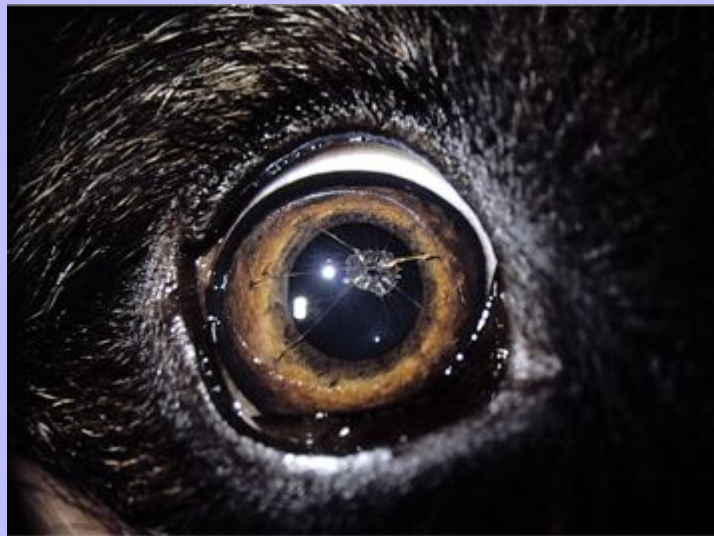

Color Atlas of Canine and Feline Ophthalmology

Figure 7-13 PPM: iris to lens capsule.



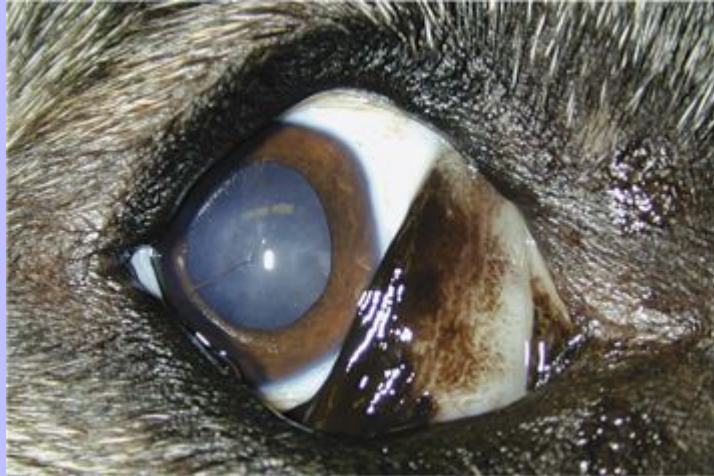

Figure 7-14 PPM remnants on the lens capsule. Linear opacity is a hair on the cornea. These small pigment deposits on the anterior lens capsule are seen in many dogs and rarely cause any vision-related or other problems. The heritability of these types of deposits is unknown.



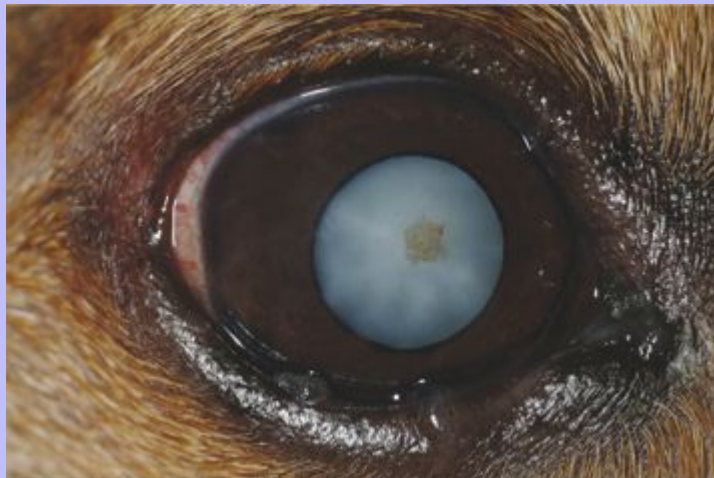

68

Figure 7-15 Iris-to-lens PPM with associated central cataract in a cat. (Courtesy Dr. Robert Playter.)



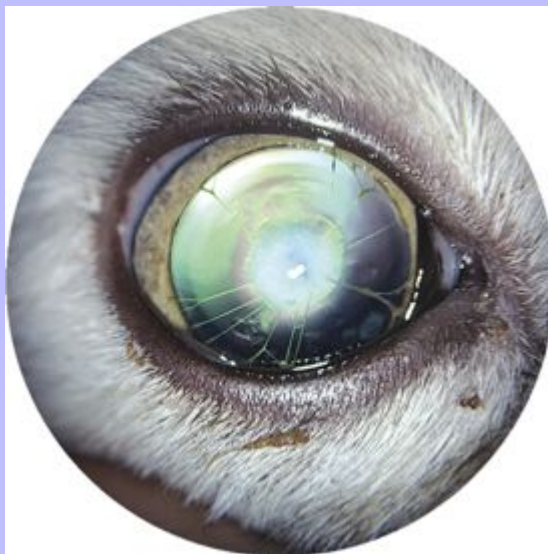

Figure 7-16 Young kitten with lipoprotein lipase deficiency and lipemia with patent PPMs and lipemic iridal vessels.

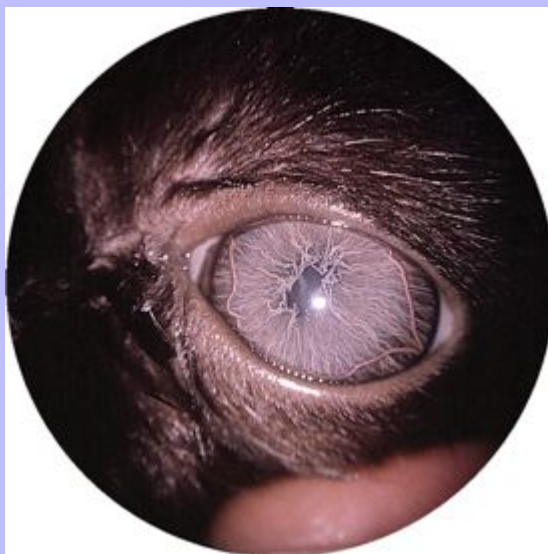

Color Atlas of Canine and Feline Ophthalmology

Figure 7-17 Same cat as in [Figure 7-16](#) at a later date. The PPMs have decreased.



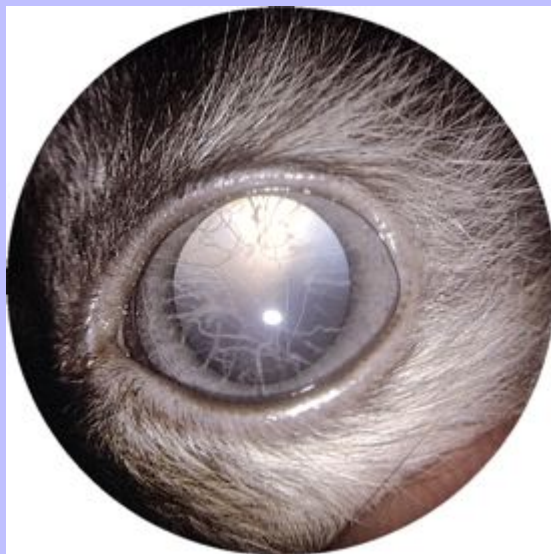

Figure 7-18 Iris-to-cornea PPM in a cat. Corneal edema may be present where the PPM touches the cornea.



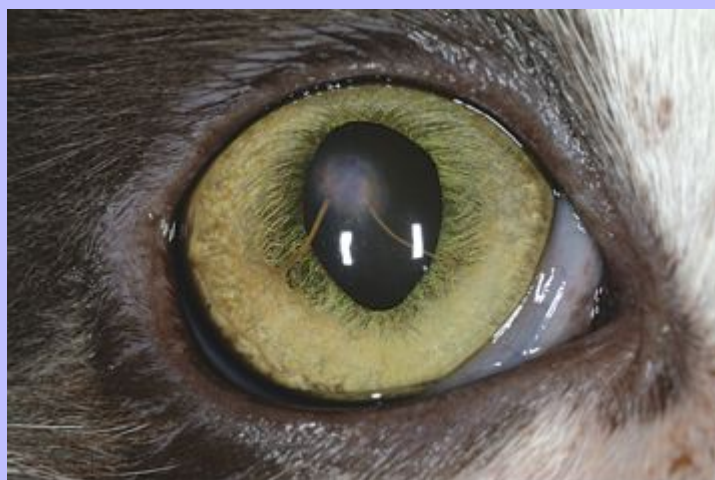

69

Figure 7-19 PPMs in a cat. Vascular remnants on the anterior lens capsule.

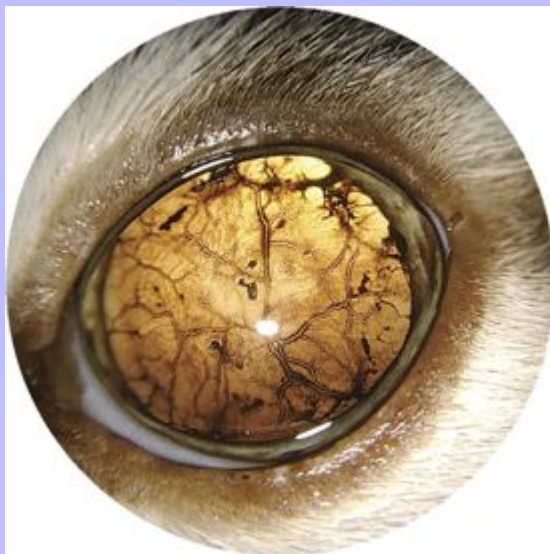

Figure 7-20 Heterochromia iridis. A marked reduction in pigmentation results in a blue color of the iris.



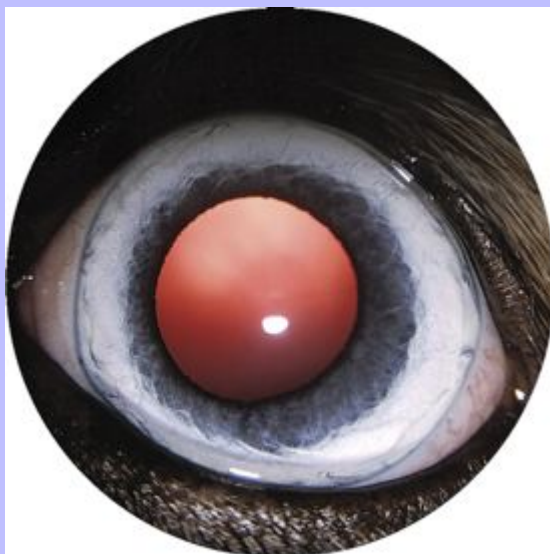

Color Atlas of Canine and Feline Ophthalmology

Figure 7-21 Heterochromia iridis. Heterochromia iridis is a condition in which a difference in color between the irides or in different parts of the same iris exists.

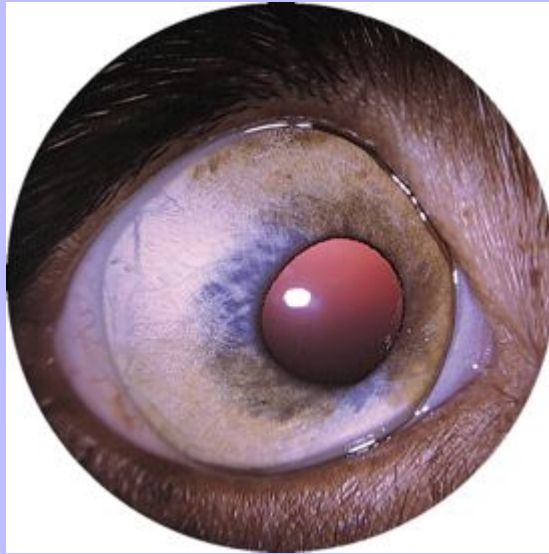

Figure 7-22 Heterochromia iridis in an Australian shepherd.



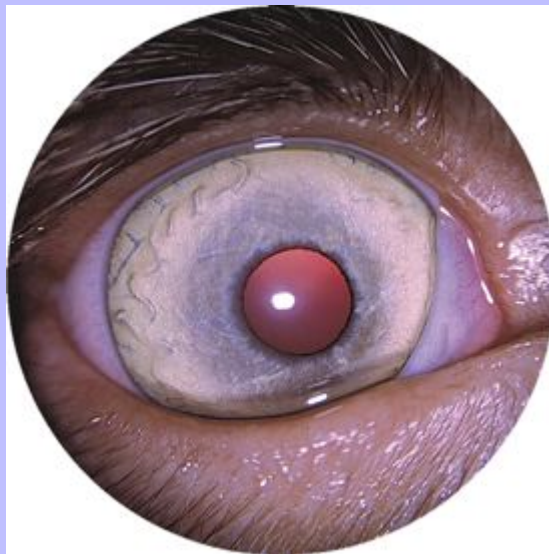

70

Figure 7-23 Subalbinotic iris.

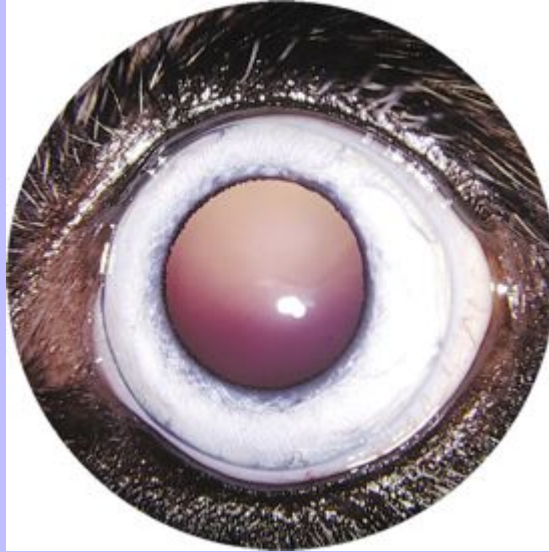

Figure 7-24 Heterochromia iridis.

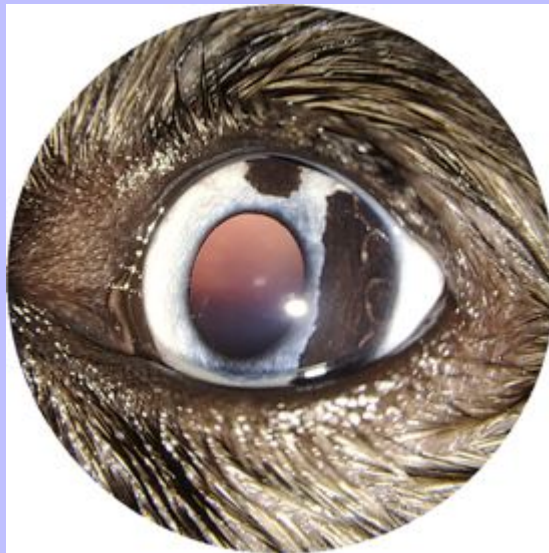

Figure 7-25 Heterochromia iridis.



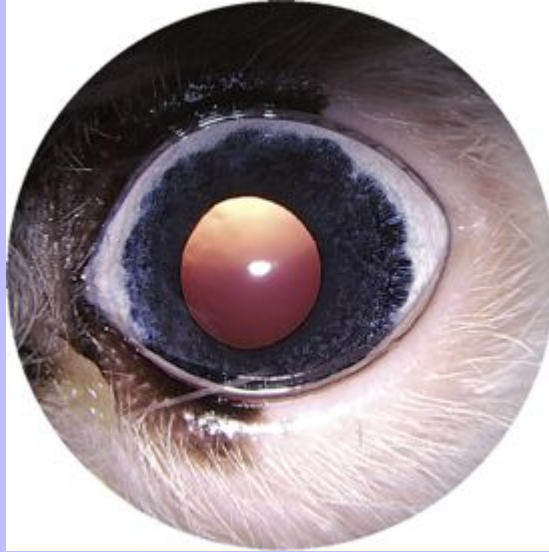

Figure 7-26 Heterochromia iridis.

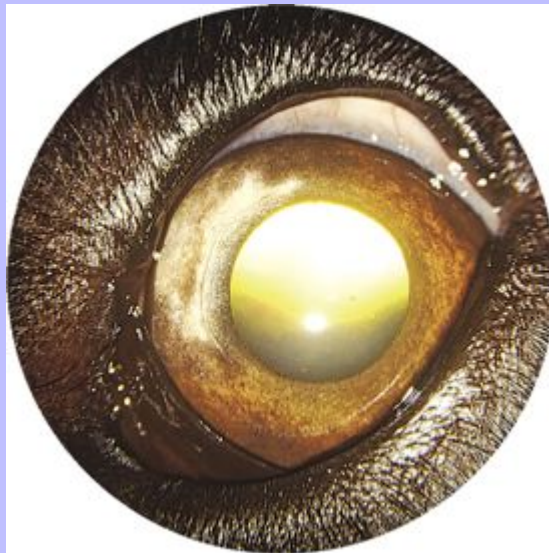

Figure 7-27 Iris dilator muscle atrophy. (Courtesy Dr. Robert Playter)

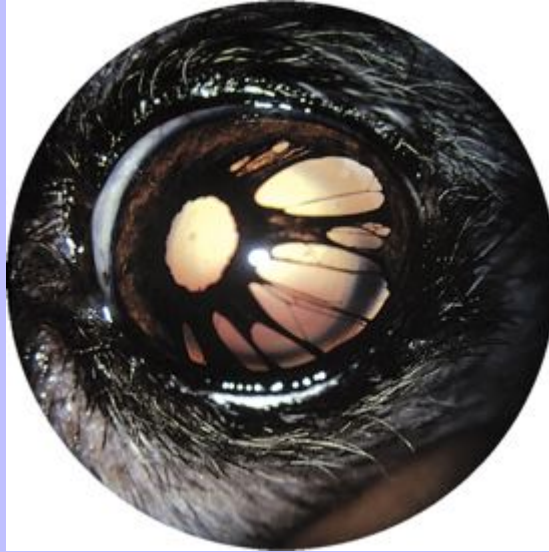

Figure 7-28 Iris dilator muscle atrophy.



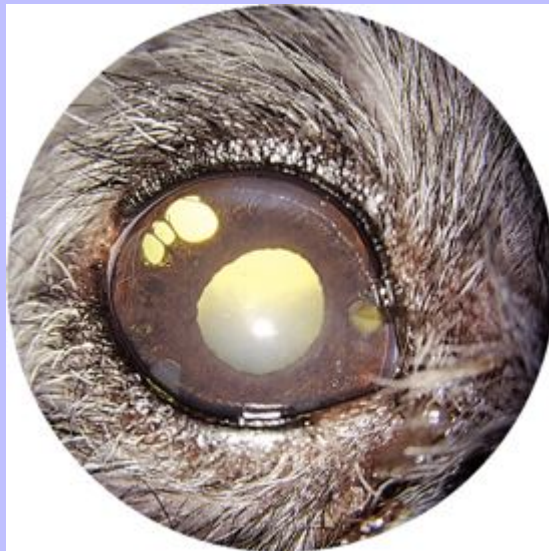

Color Atlas of Canine and Feline Ophthalmology

Figure 7-29 Iris sphincter and dilator muscle atrophy; nuclear sclerosis.

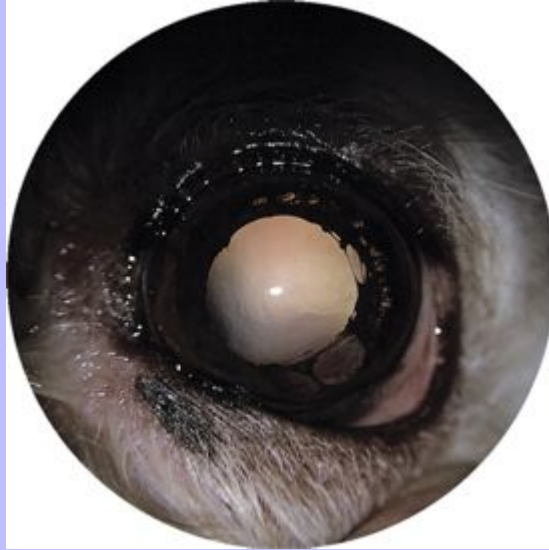

Figure 7-30 Thinned iris stroma (atrophy) in a blue-eyed cat.

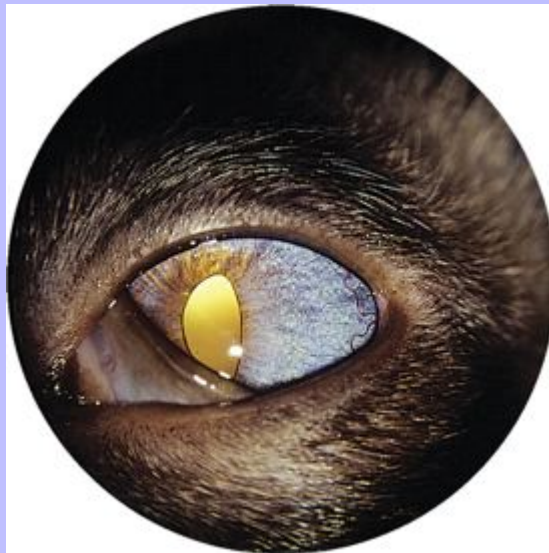

Figure 7-31 Thinned iris (atrophy) near the pupillary margin in a cat.



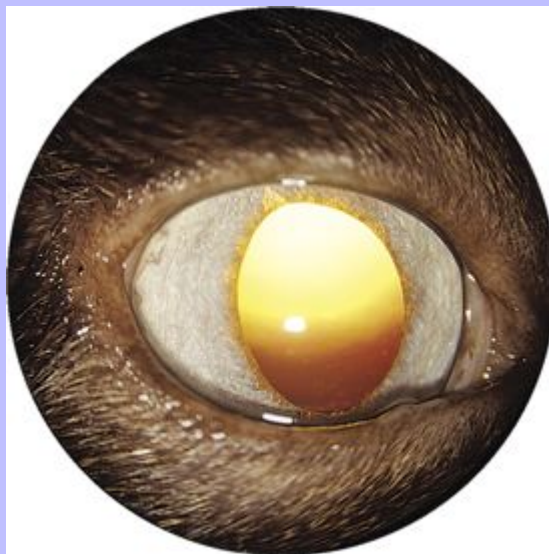

Figure 7-32 Nonpigmented cyst arising from the ciliary epithelium in a dog.



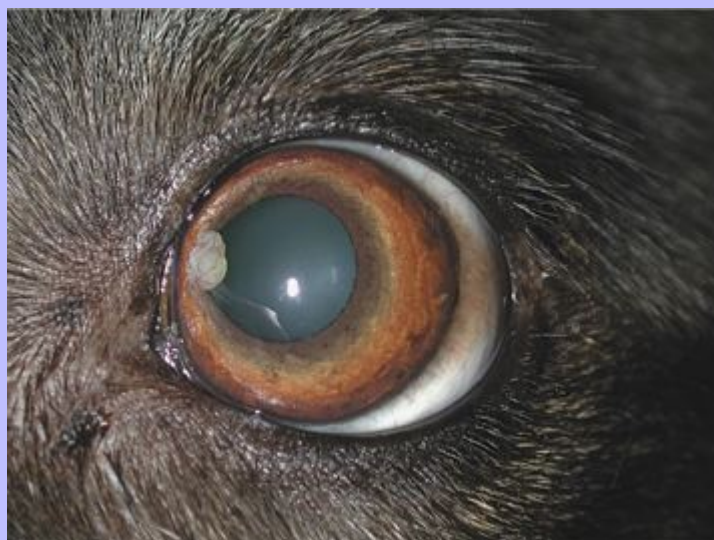

Color Atlas of Canine and Feline Ophthalmology

Figure 7-33 Close-up of cyst shown in [Figure 7-32](#).

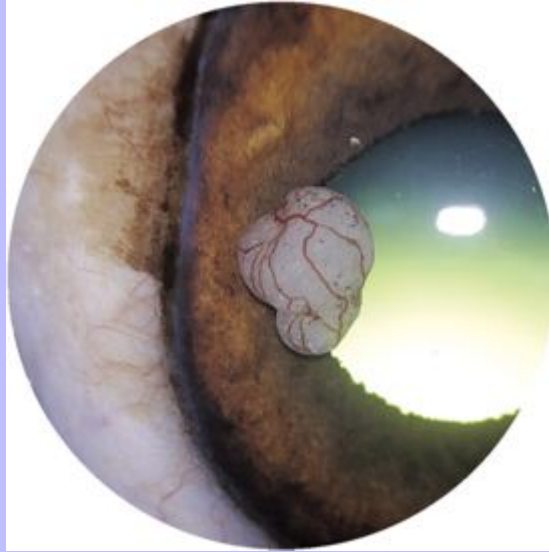

Figure 7-34 Free-floating iris cyst in anterior chamber in a dog; note the transillumination of the tapetal reflex through the cyst. These cysts must be distinguished from iris melanomas and rarely need treatment.

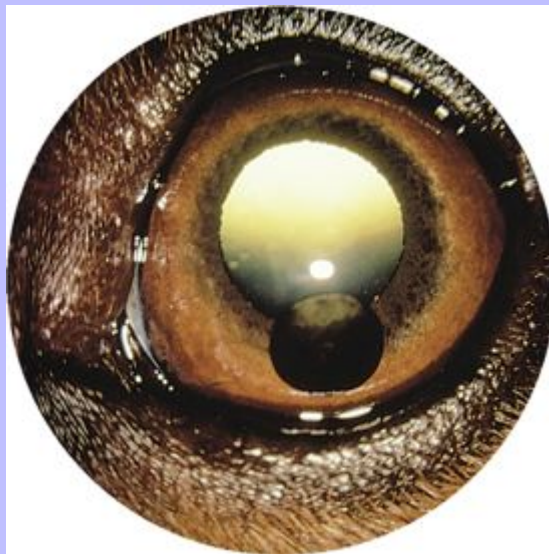

73

Figure 7-35 Free-floating iris cyst in the anterior chamber of a Boston terrier. Note the transillumination of the tapetal reflex. An immature cataract is incidentally present.



Figure 7-36 Iris cysts at the pupillary margin and in the anterior chamber in a 7-year-old Irish wolfhound.



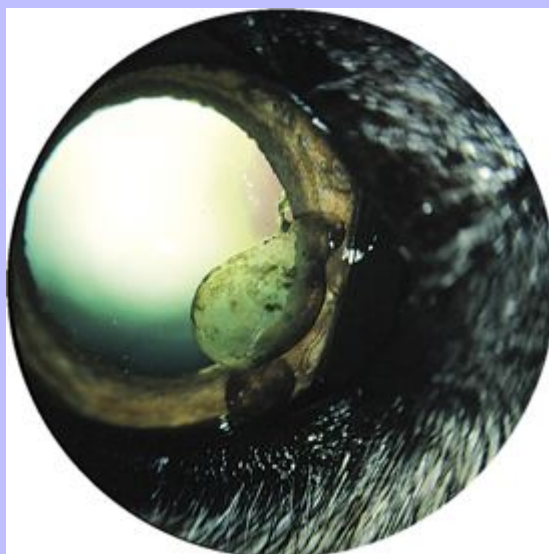

Color Atlas of Canine and Feline Ophthalmology

Figure 7-37 Multifocal small iris cysts at pupil margin of a dog with a cataract. Lipid keratopathy also is present.

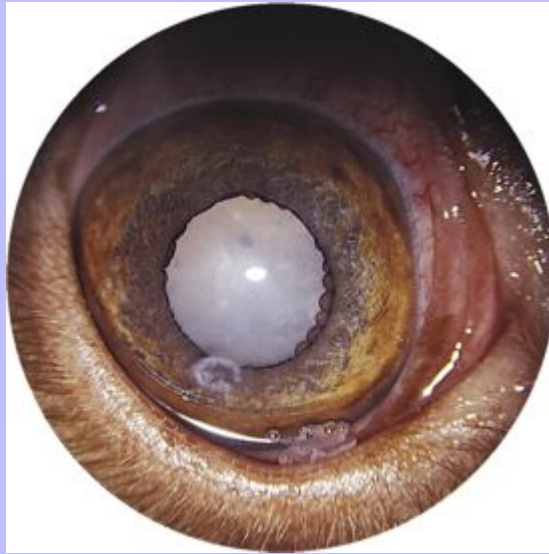

Figure 7-38 Iris cyst in a 4-year-old cat.

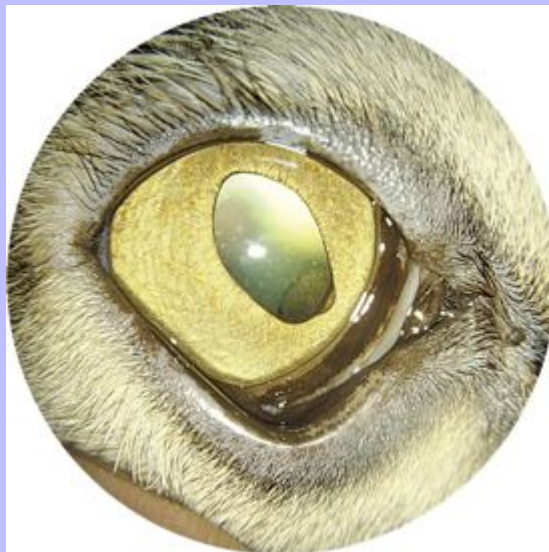

74

Figure 7-39 Iris cysts at the pupil margin of a cat.



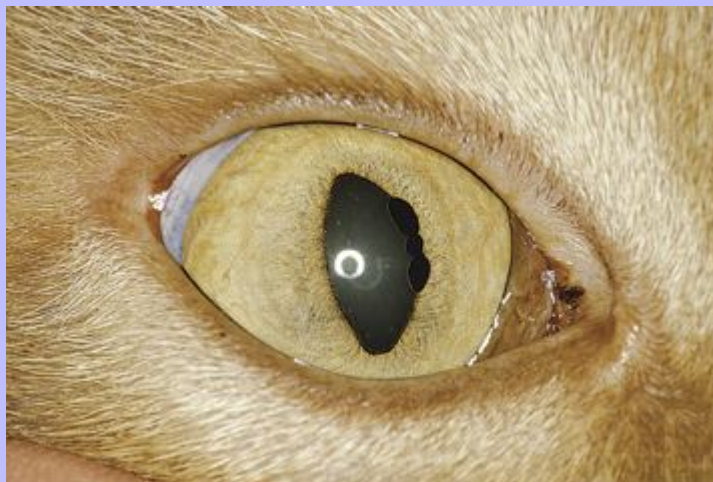

Figure 7-40 Iris and ciliary body cyst visible through the pupil of a cat.



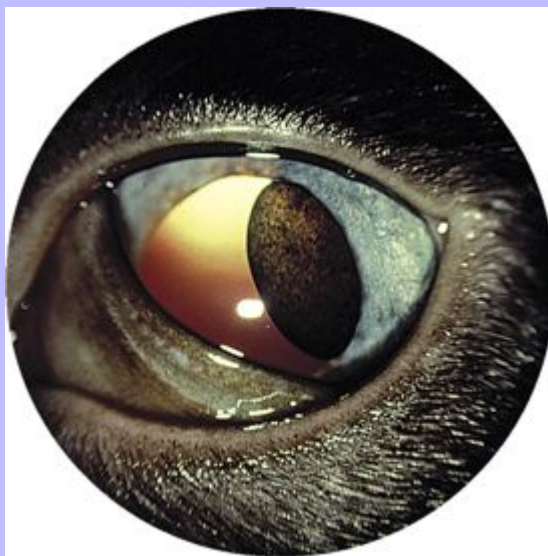

Color Atlas of Canine and Feline Ophthalmology

Figure 7-41 Iris cysts in a cat.



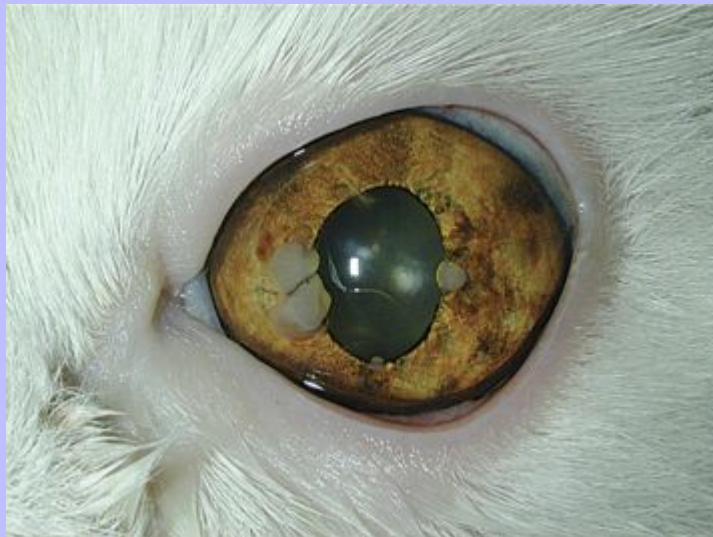

Figure 7-42 Nevus in the iris of a dog; the differential diagnosis is melanoma. A nevus is also called a *freckle*. Nevi are acquired lesions that are usually flat with the iris surface.



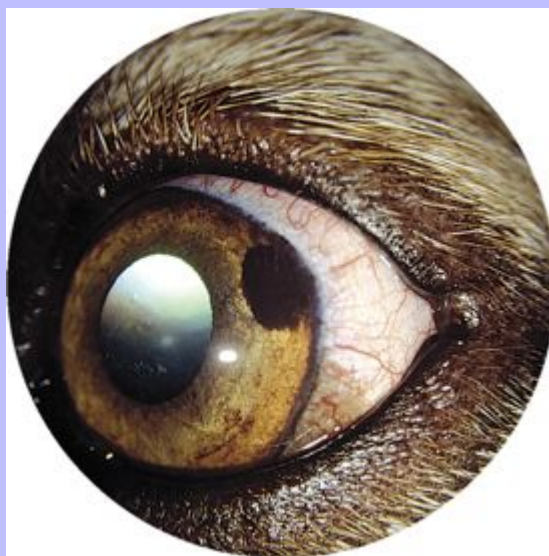

75

Figure 7-43 Large nevus in a dog's iris.

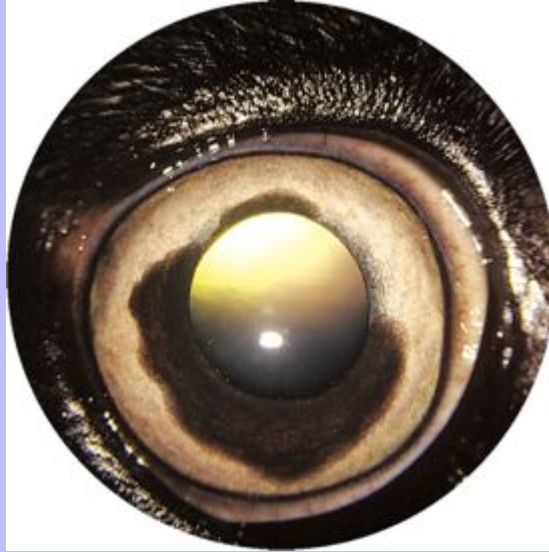

Figure 7-44 Nevus in the iris of a dog.

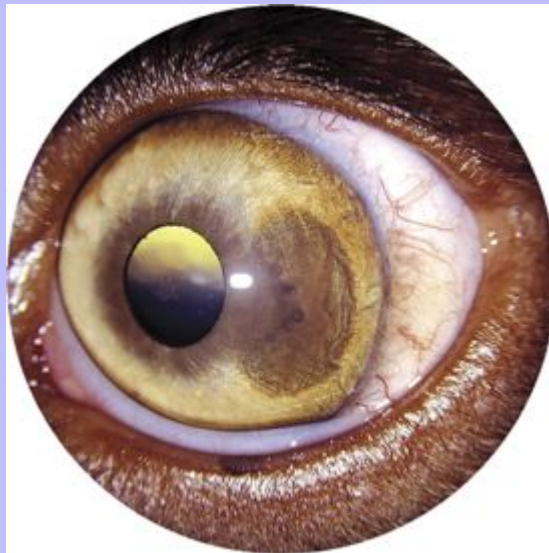

Color Atlas of Canine and Feline Ophthalmology

Figure 7-45 Nevus in a dog.



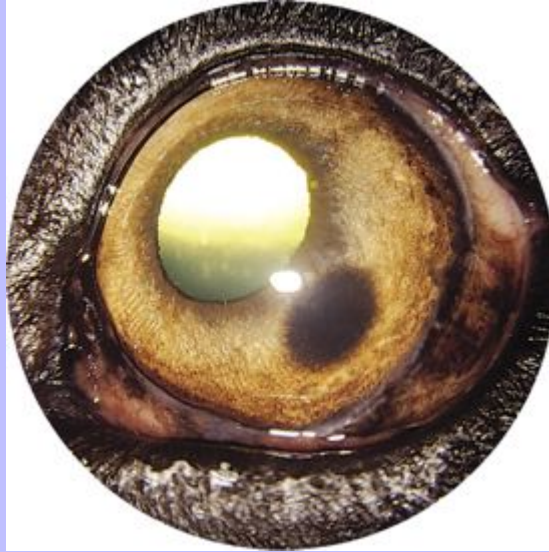

Figure 7-46 Nevus in a cat.



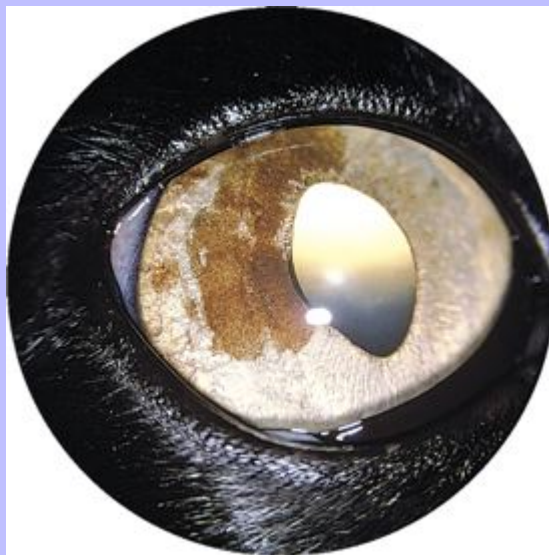

76

Figure 7-47 Nevus with area of ectropion uveae. Ectropion uveae is a swelling and rolling out of the posterior pigmented layer of the iris and can be seen at the papillary margin in cases of uveitis.

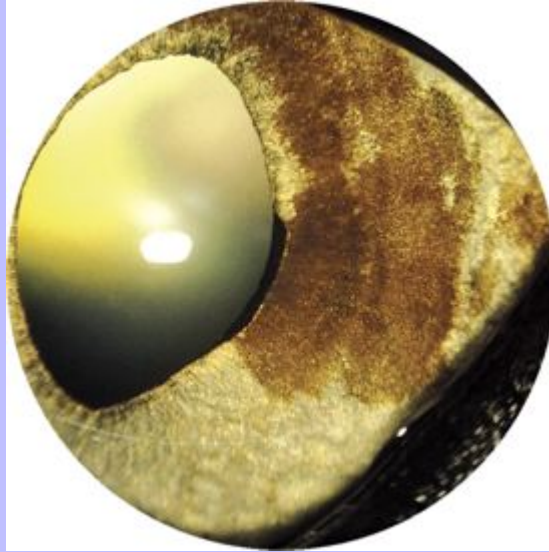

Figure 7-48 Iris mass of unknown cell type in a dog. Note the distortion of the pupil and “red eye” caused by inflammation resulting from the tumor.



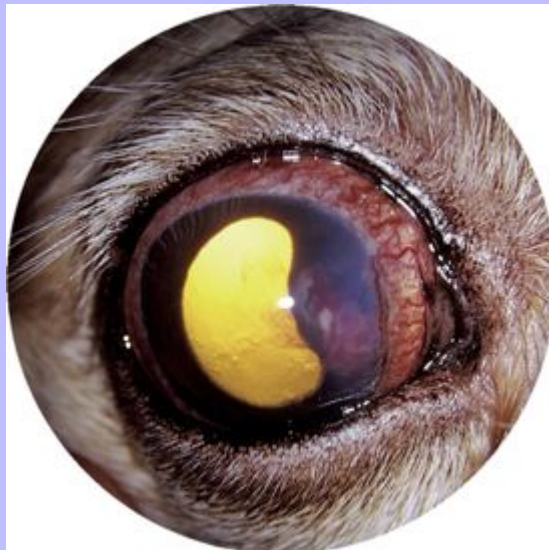

Color Atlas of Canine and Feline Ophthalmology

Figure 7-49 Iris melanoma. The majority of the tumor is inferior, but increased pigmentation is present throughout the iris. Pupil distortion extends 360 degrees.

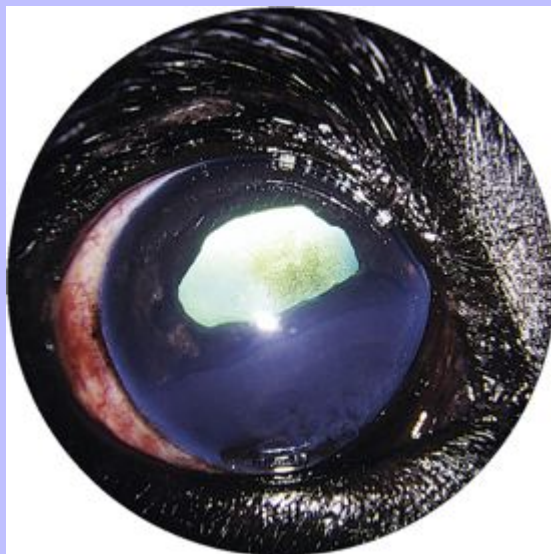

Figure 7-50 Ciliary body adenoma in a dog. Iris distortion and uveitis are present.



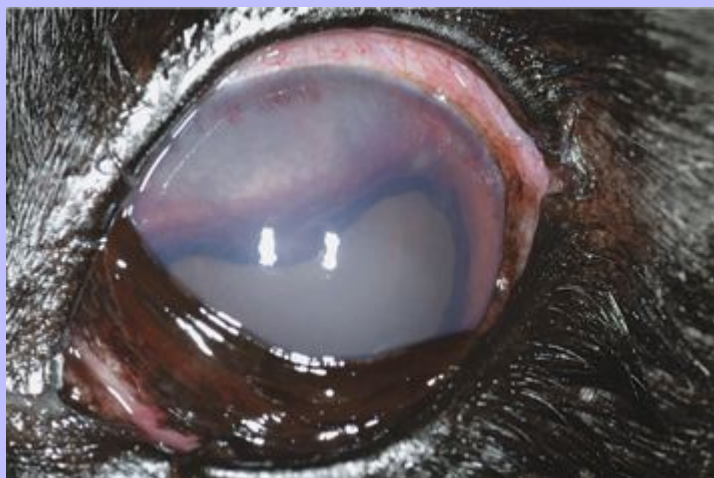

77

Figure 7-51 Standard poodle with uveal melanoma that is causing lens subluxation (the lens is cataractous).

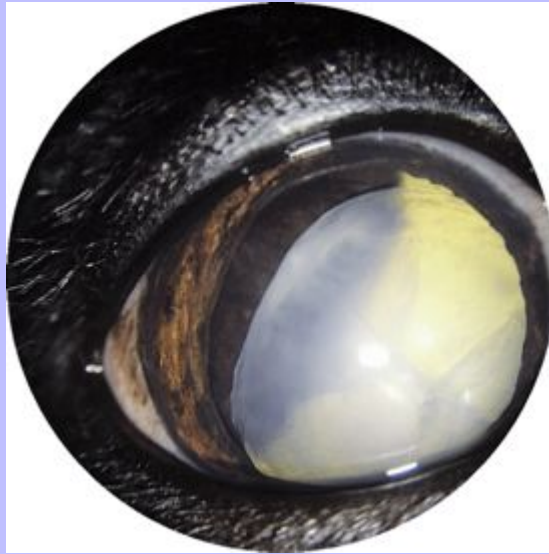

Figure 7-52 Uveal melanoma in a dog. The melanoma has distended and is eroding through the fibrous coats of the globe ventrally and laterally.



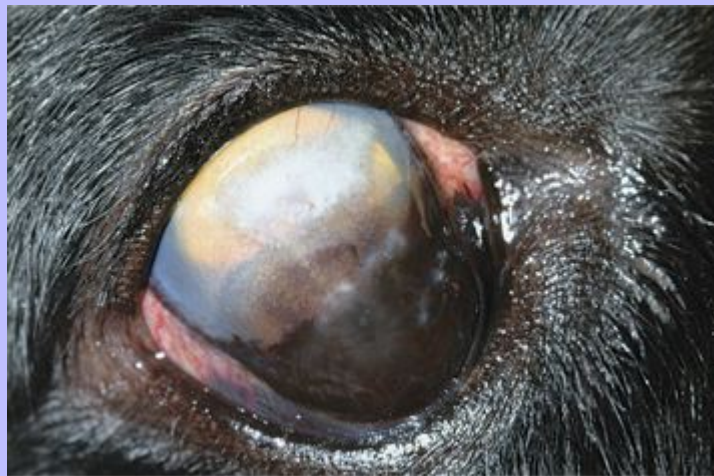

Color Atlas of Canine and Feline Ophthalmology

Figure 7-53 Iris melanoma visible on gonioscopy. The drainage angle is distorted by the melanoma.

Figure 7-54 Ciliary adenocarcinoma in a Labrador retriever seen through the pupil and causing swelling and distortion of the iris.



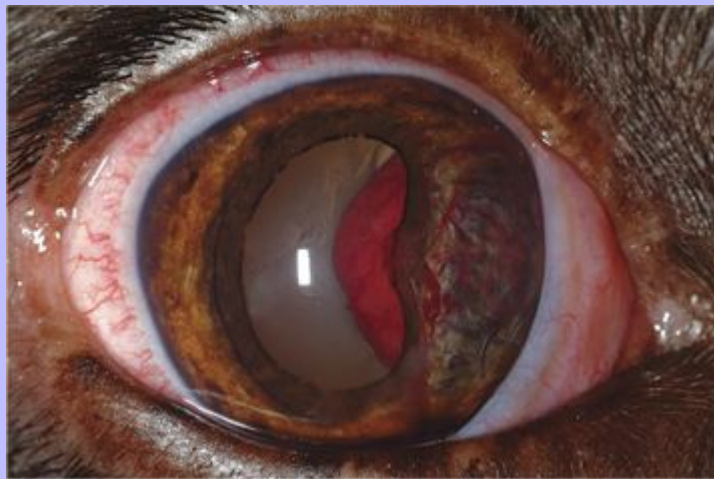

78

Figure 7-55 Iris tumor of unknown cell type in a dog.

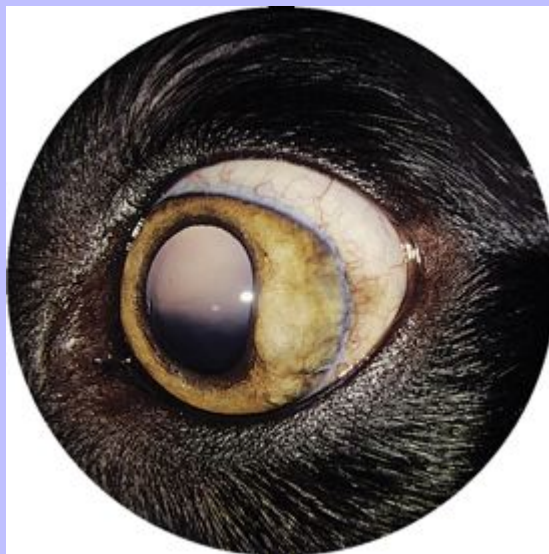

Figure 7-56 Undefined tumor invading the anterior chamber of a dog. (Courtesy Dr. Robert Playter.)



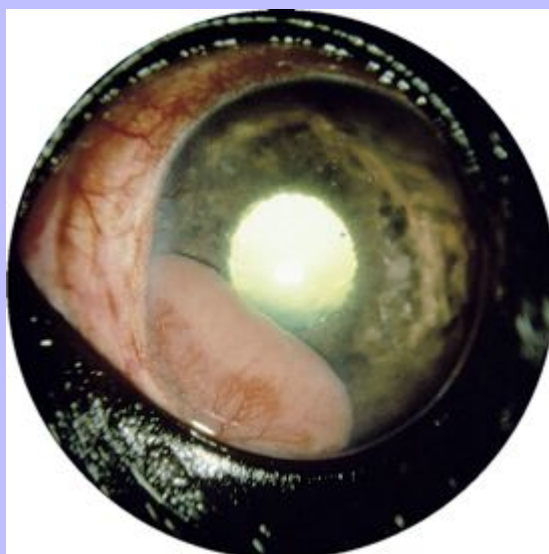

Color Atlas of Canine and Feline Ophthalmology

Figure 7-57 Diffuse iris melanoma in a cat. This pupil did not constrict as well as did the opposite pupil. The neoplastic nature of the tumor was confirmed on histopathology of the enucleated eye. Differential diagnosis is nevus. This type of diffuse melanoma, which has been described in the veterinary literature only in the cat eye, metastasizes readily.

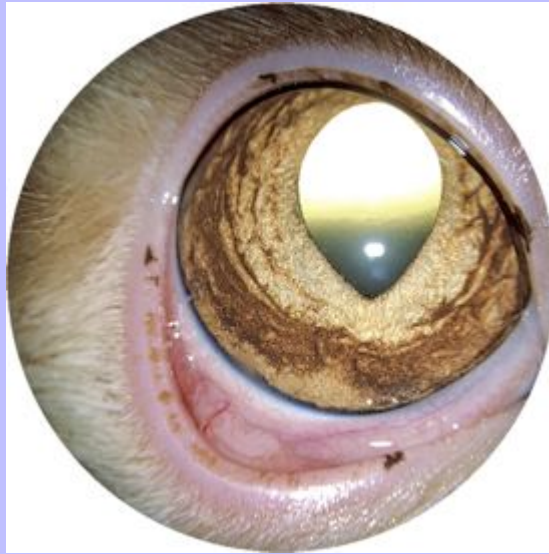

Figure 7-58 Extension of diffuse iris melanoma into the iridocorneal angle of a cat. The pigment in the angle results in a chronic insidious rise of intraocular pressure (glaucoma) if the eye is not enucleated early.

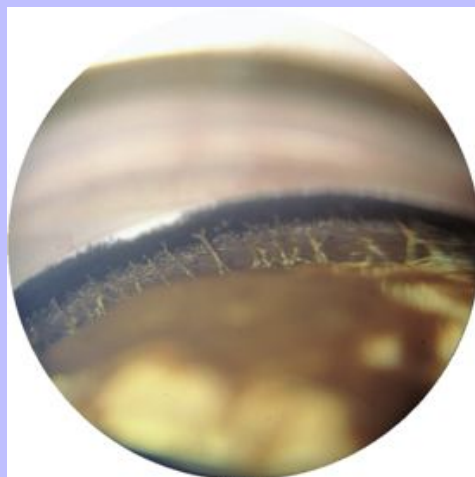

Figure 7-59 Goniophotograph of increased drainage angle pigmentation in a cat with diffuse iris melanoma.

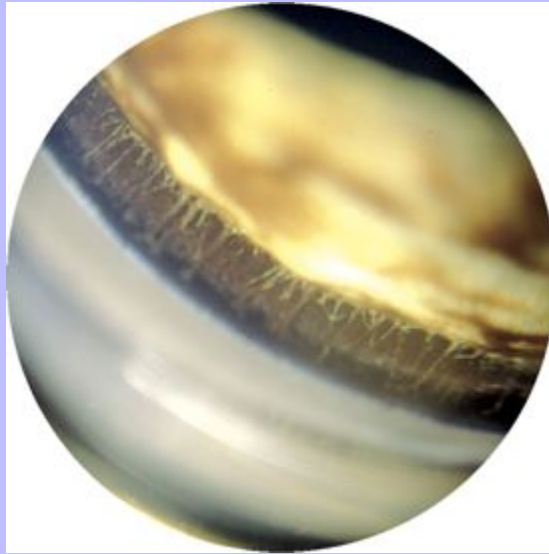

Figure 7-60 Diffuse iris melanoma in a Siamese cat, with an increase in pigmentation and thickening of the iris stroma.



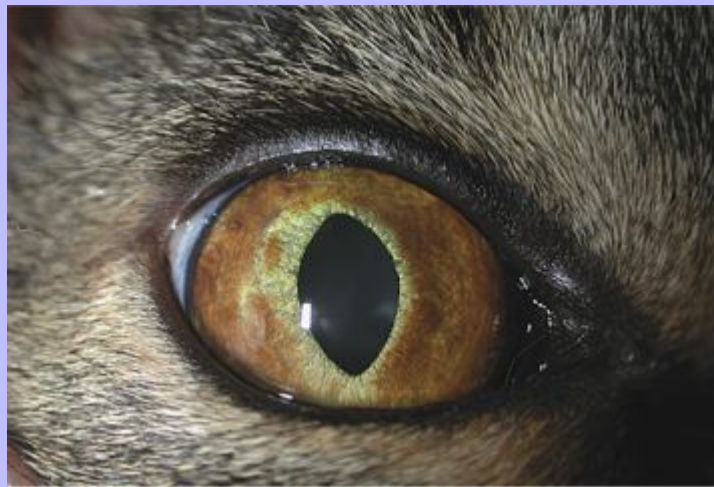

Color Atlas of Canine and Feline Ophthalmology

Figure 7-61 Ciliary adenoma in a cat.



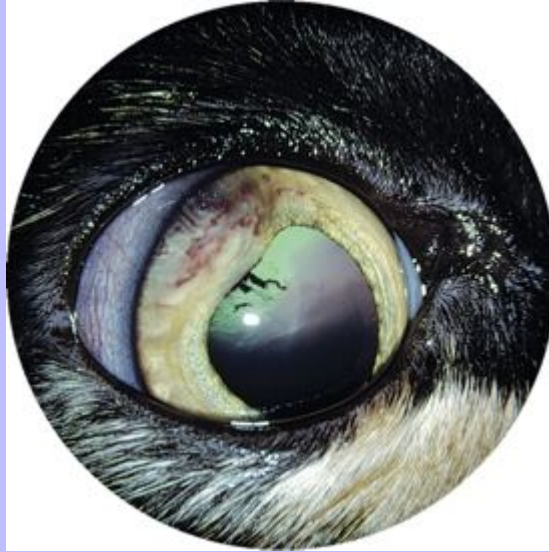

80

7.2 UVEITIS

81

Uveitis is an inflammation of the uveal tract—the iris, ciliary body, and choroid. Uveitis begins with an insult of some sort. Inflammatory mediators such as prostaglandins are released. Just as in other parts of the body, the release of inflammatory mediators leads to increased blood flow (“red eye”); leakage of blood vessels (edema of the iris as well as the choroid and retina) and other tight junctions (anterior chamber flare, hypopyon, hyphema, and keratic precipitates); and muscle spasms (miosis and ciliary muscle spasms that cause pain). Uncontrolled inflammation then leads to posterior synechiae (adhesions of the iris to the lens) and peripheral anterior synechiae (adhesions of the iris to the cornea at the drainage angle), which lead to glaucoma and cataracts. Retinal detachments can be associated with choroidal inflammation. The clinician's job is to determine the cause of the uveitis, treat the cause if possible, and moderate the inflammatory response of the eye in order to maintain vision. In many of the photographs of uveitis, the pupil is large. In all cases this reflects the fact that the pupil was dilated with tropicamide before the photo was taken.

Color Atlas of Canine and Feline Ophthalmology

Figure 7-62 Miosis, one of the hallmarks of uveitis. The differential diagnosis in a patient with miosis is Horner's syndrome.



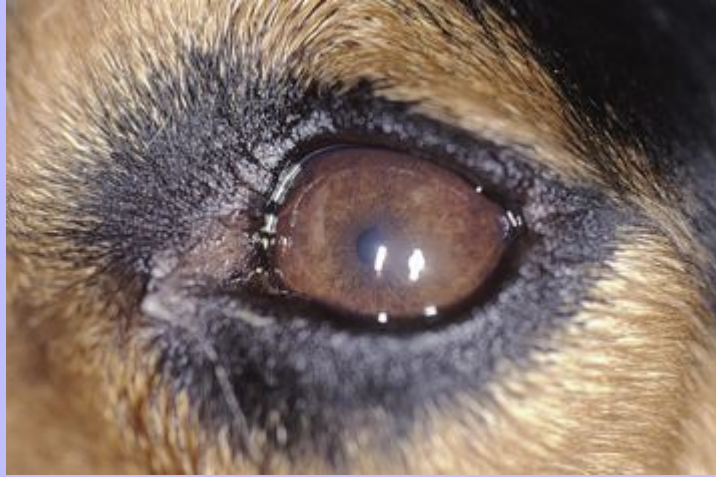

Figure 7-63 Acute uveitis. Miosis, cloudy aqueous, and subconjunctival hemorrhage are present.



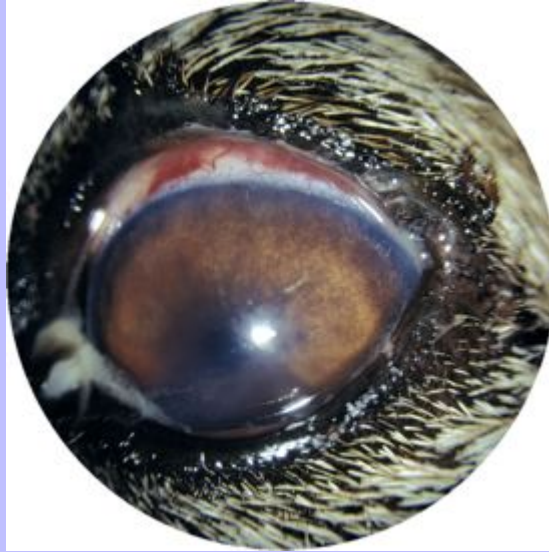

81

Figure 7-64 Trauma-induced uveitis in a husky. The normally blue iris has become yellowish. Dilation of the iridal blood vessel and inherited cataract are present.

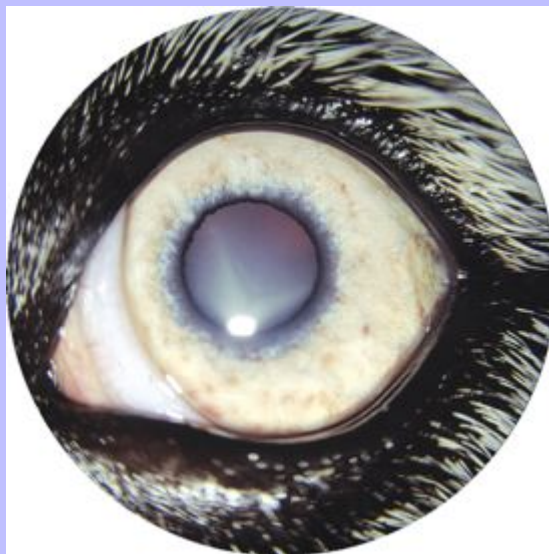

Figure 7-65 Thickened swollen iris (iritis). Surface features are rendered less distinct.

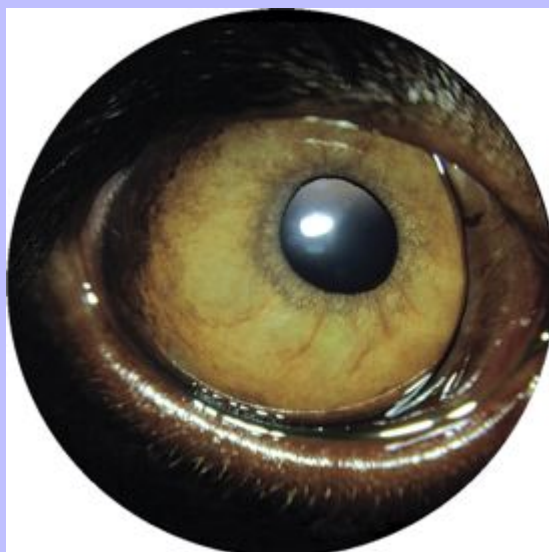

Color Atlas of Canine and Feline Ophthalmology

Figure 7-66 Thickened swollen iris in a pit bull with uveitis.



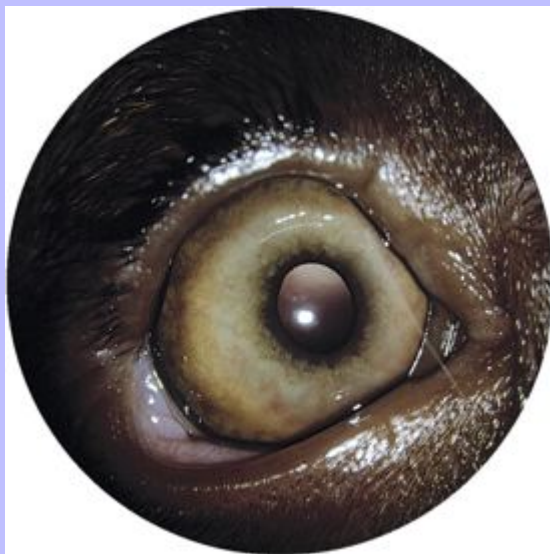

Figure 7-67 Acute uveitis. Miosis and “red eye” can be seen.



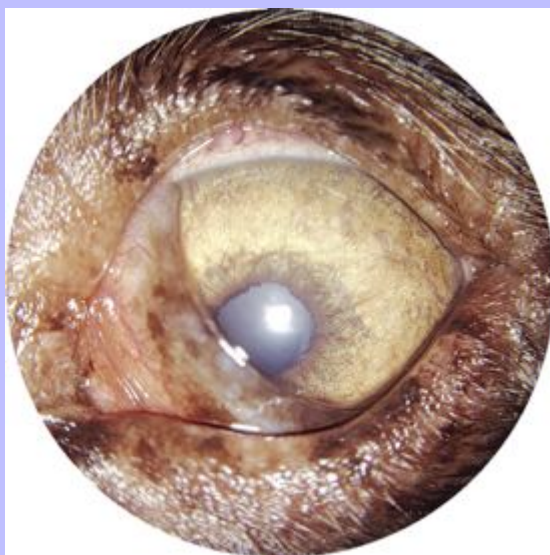

82

Figure 7-68 Mature cataract and uveitis in a dog with *Brucella canis*.

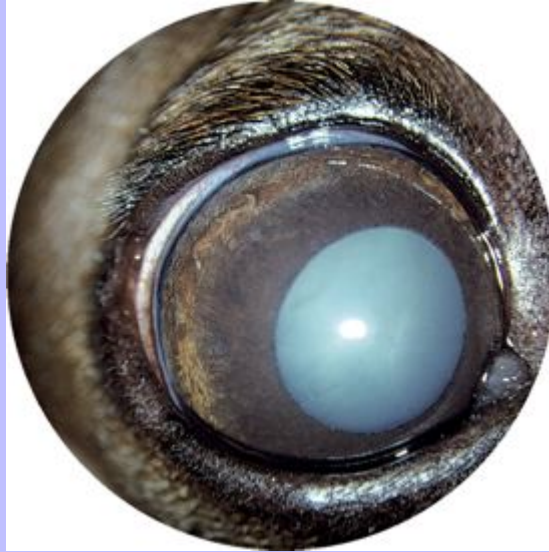

Figure 7-69 Cat with keratic precipitates. Keratic precipitates are inflammatory cells that have settled on the endothelial surface of the cornea; they usually are most obvious on the inferior aspect of the cornea.



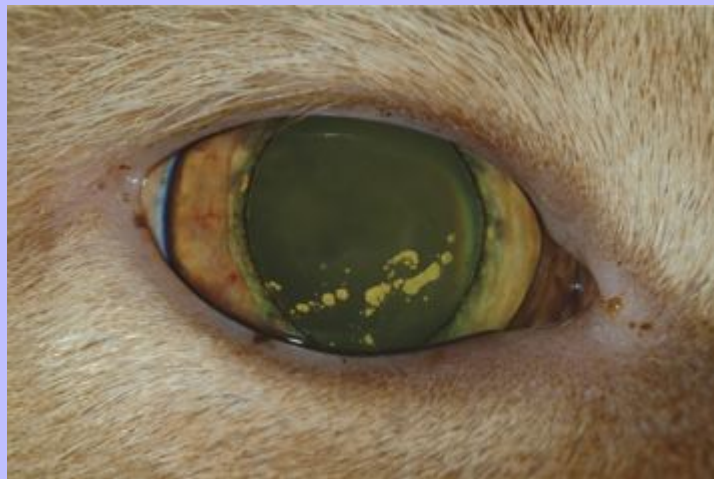

Color Atlas of Canine and Feline Ophthalmology

Figure 7-70 Keratic precipitates in a cat.

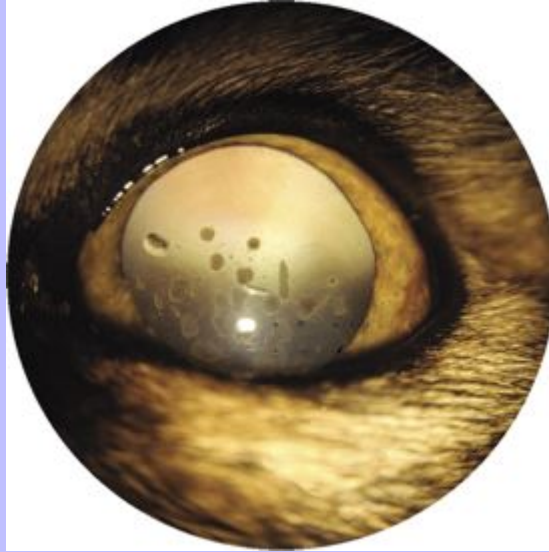

Figure 7-71 Hyphema—the presence of red blood cells in the anterior chamber. Hyphema can result from uveitis, especially with vasculitis, but can also be seen with systemic bleeding disorders, ocular tumors, trauma, and retinal detachments.



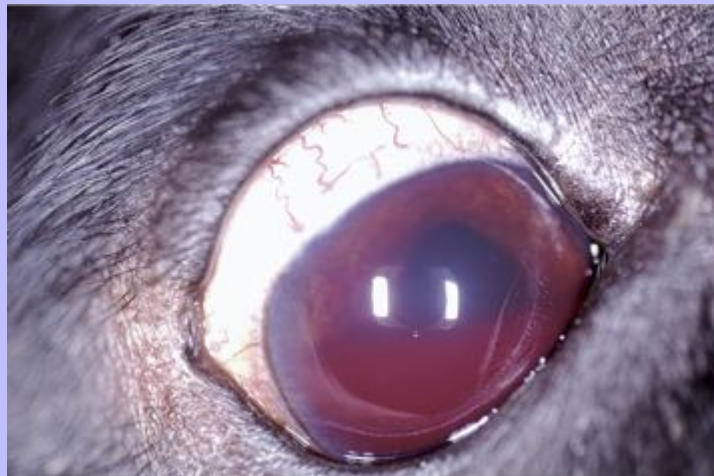

83

Figure 7-72 Hyphema and iridal swelling in a dog after cataract surgery.

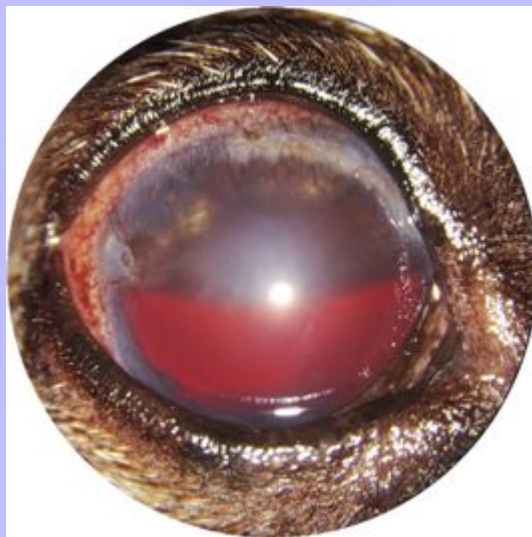

Figure 7-73 Hyphema associated with intraocular neoplasia in a rottweiler.

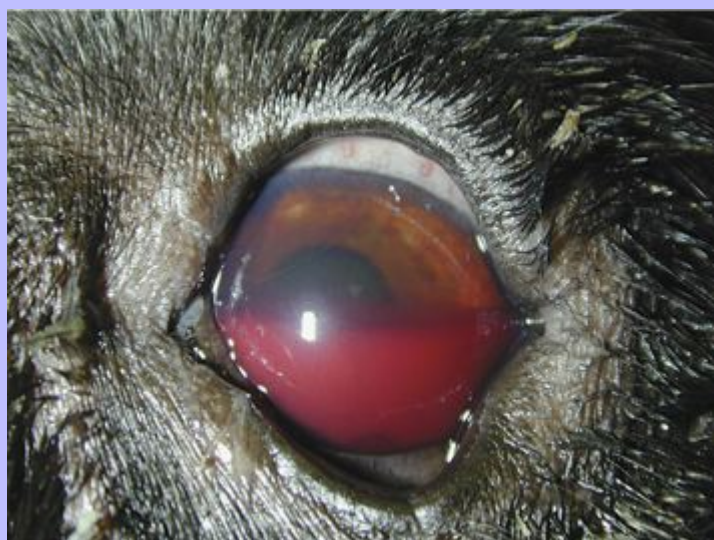

Color Atlas of Canine and Feline Ophthalmology

Figure 7-74 Hyphema.



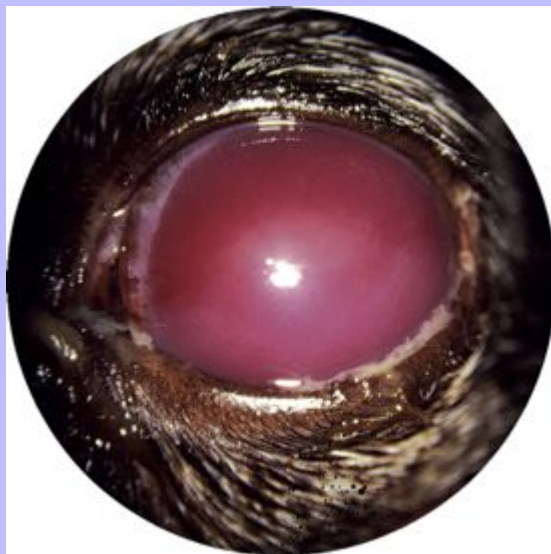

Figure 7-75 Hyphema. There is a red tinge to the aqueous, and a line of red cells has settled out inferiorly.



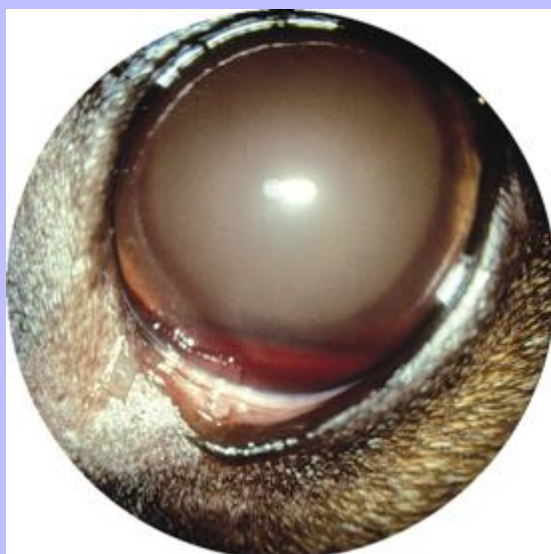

84

Figure 7-76 Corneal edema resulting from canine adenovirus infection. (Courtesy Dr. Robert Playter.)



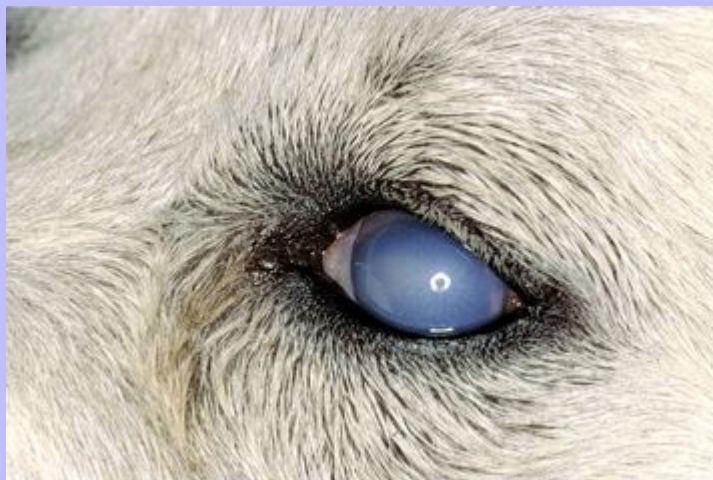

Figure 7-77 Uveitis with a reddened, swollen iris, corneal edema, and neovascularization.



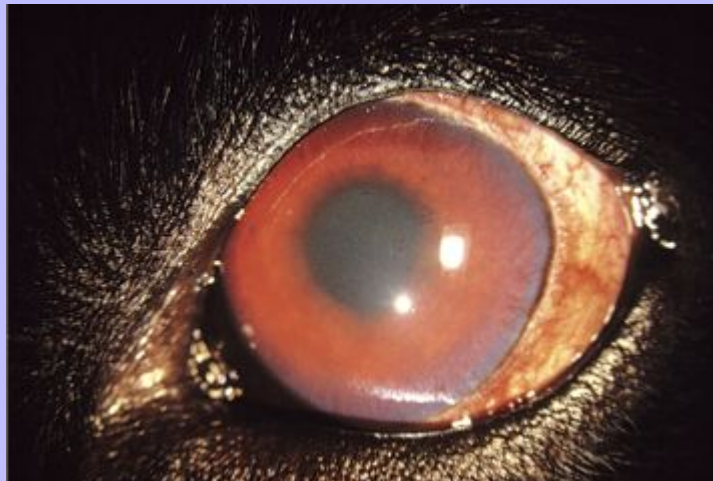

Color Atlas of Canine and Feline Ophthalmology

Figure 7-78 Ectropion uveae, corneal neovascularization and edema, and cataract and pigment on the anterior lens capsule. Ectropion uveae is a swelling and rolling out of the posterior pigmented layer of the iris and can be seen at the pupillary margin in cases of uveitis.

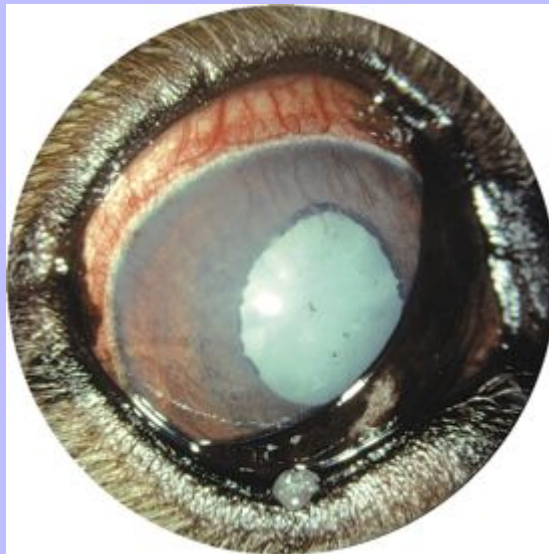

Figure 7-79 Dog with anterior uveitis and glaucoma. Note the increased iris pigmentation, which can be seen in chronic cases of uveitis.



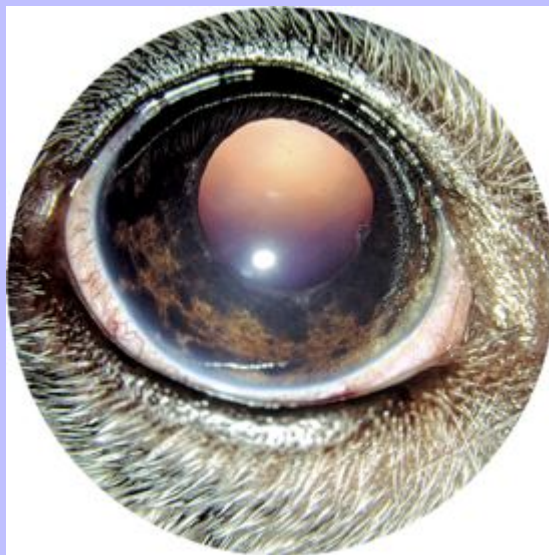

85

Figure 7-80 Corneal edema in a greyhound with uveitis. Inflammation can interfere with the corneal endothelial pump and lead to diffuse corneal edema.

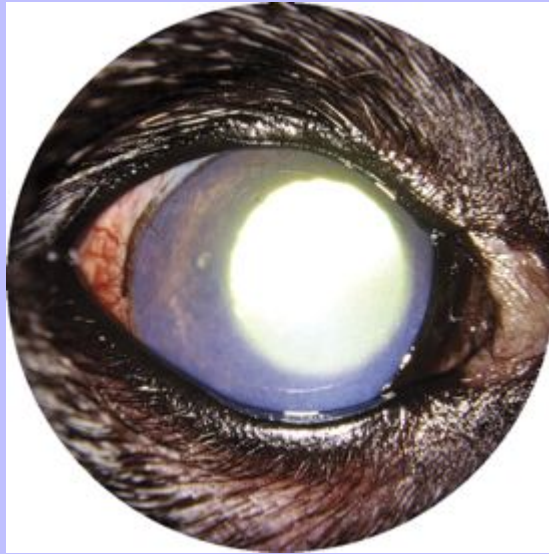

Figure 7-81 Posterior synechiae, iris bombé, and cataract associated with a high enzyme-linked immunosorbent assay titer to *Borrelia burgdorferi* in a mixed-breed dog. (The linear opacity on the cornea is a hair.)

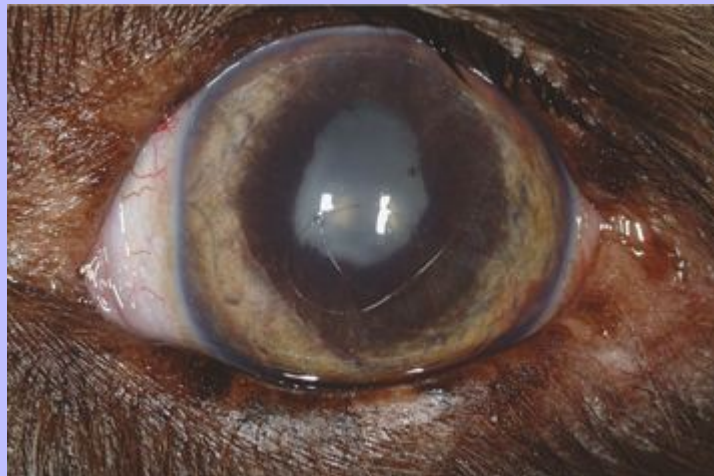

Color Atlas of Canine and Feline Ophthalmology

Figure 7-82 Uveitis. “Red eye,” ectropion uveae, and cataract are present in this American cocker spaniel.



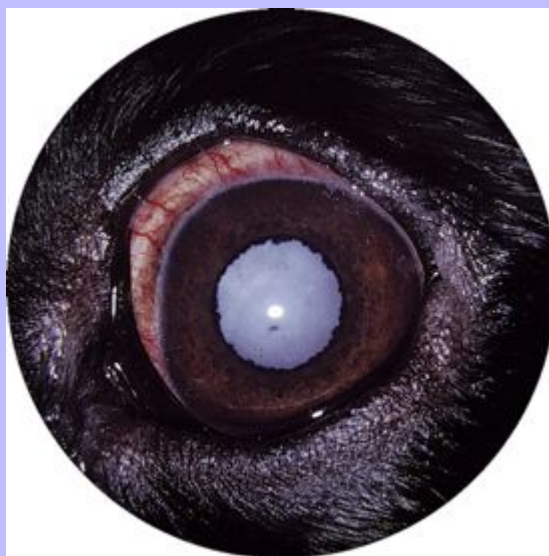

Figure 7-83 Immature cataract and uveitis can be seen in this miniature poodle that was hit in the eye with a tennis ball.



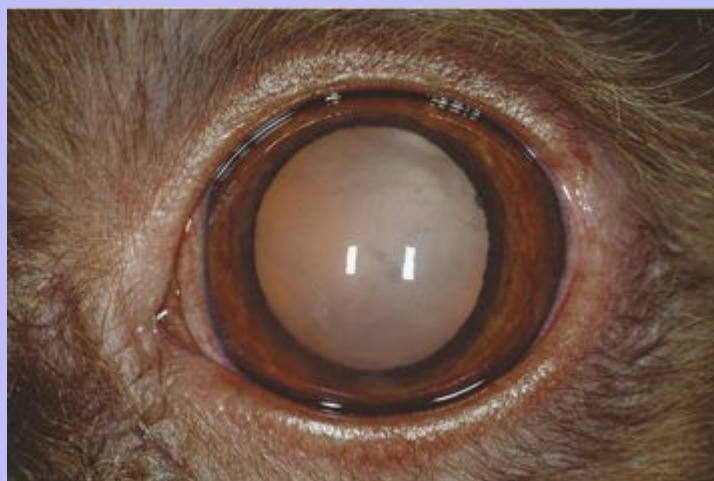

86

Figure 7-84 Opaque, vascularized cornea and hypopyon (white cells in the aqueous, which have settled out inferiorly) resulting from uveitis.



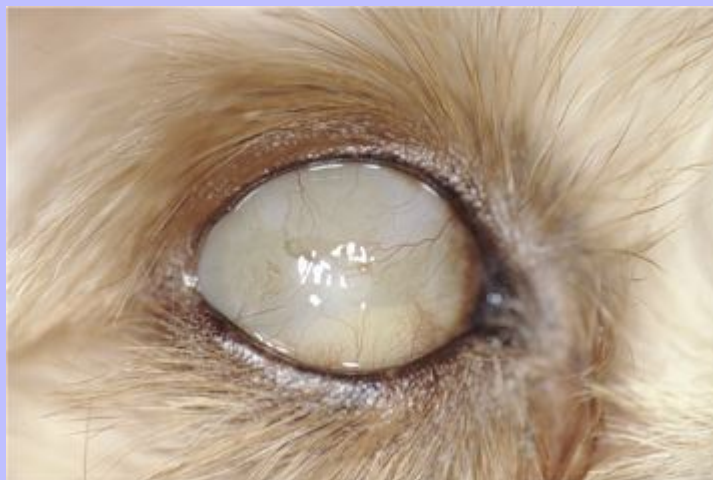

Figure 7-85 Bilateral hypopyon in a dog with lymphosarcoma and leukemia.

Color Atlas of Canine and Feline Ophthalmology

Figure 7-86 Hypopyon in a dog after cataract surgery.



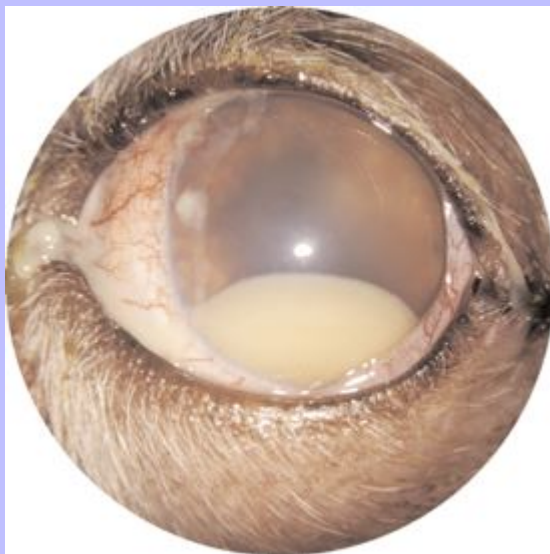

Figure 7-87 Subadult *Dirofilaria* organism in the eye is causing corneal edema and uveitis.



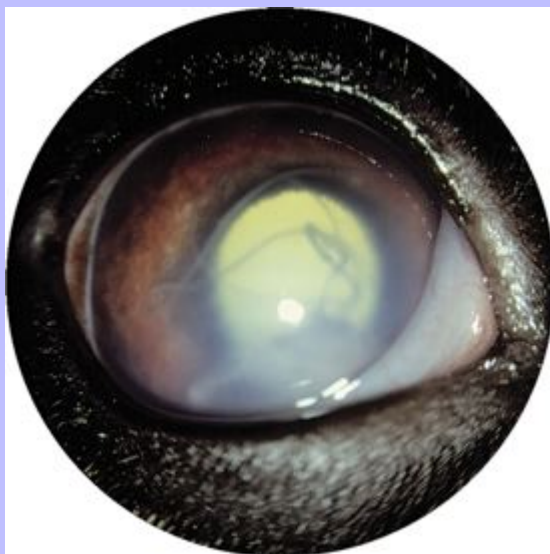

87

Figure 7-88 Dog on the left is an adult border collie cross-breed, shown before the onset of Vogt-Koyanagi-Harada syndrome (VKH). VKH is an immune-mediated disease of dogs and humans in which melanin is perceived as foreign. Patients develop vitiligo (depigmentation of skin, especially the planum nasale, lip, and eyelid margins); poliosis (whitening of dark hairs); and bilateral, severe uveitis.



Figure 7-89 The dog shown in [Figure 7-88](#) after the onset of VKH. Poliosis, bilateral uveitis, and secondary glaucoma in the left eye are present.



Color Atlas of Canine and Feline Ophthalmology

Figure 7-90 Close-up of the dog shown in [Figures 7-88](#) and [7-89](#). Poliosis, bilateral uveitis, and secondary glaucoma in the left eye are present.



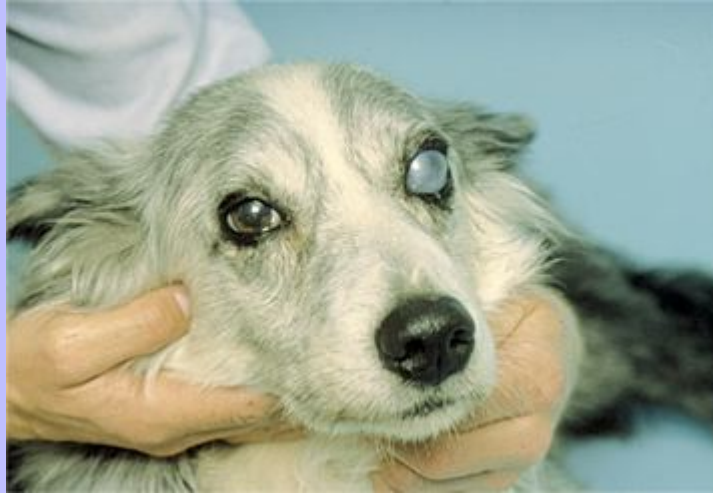

Figure 7-91 Dog with VKH. Vitiligo, alopecia, and bilateral uveitis with secondary glaucoma are present.



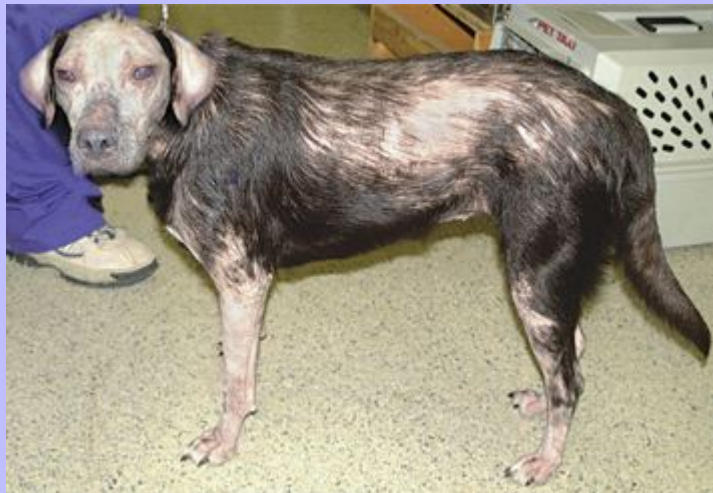

88

Figure 7-92 Close-up of dog shown in [Figure 7-91](#) that shows uveitis and secondary glaucoma in the left eye. The eye is buphthalmic, corneal edema and neovascularization are present, and the pupil is mid-dilated. Poliosis and vitiligo are also present.

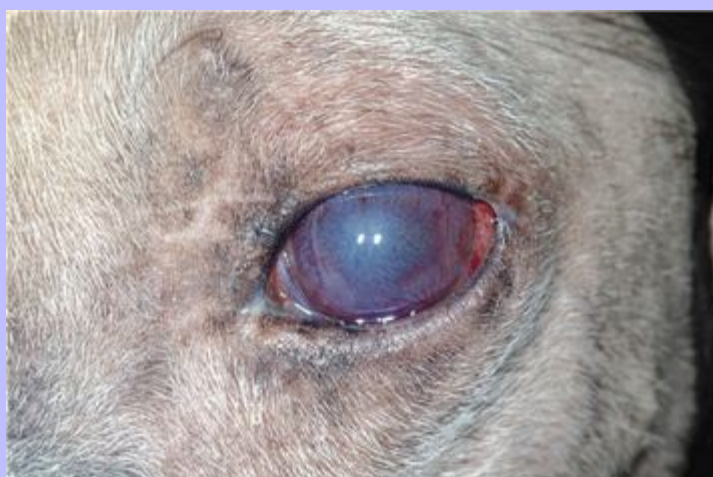

Figure 7-93 VKH in an Australian shepherd. Mucocutaneous junction depigmentation (vitiligo) and erythema around the eyelids and the external nares, anterior uveitis with corneal edema and vascularization, and aqueous flare and miosis are present.



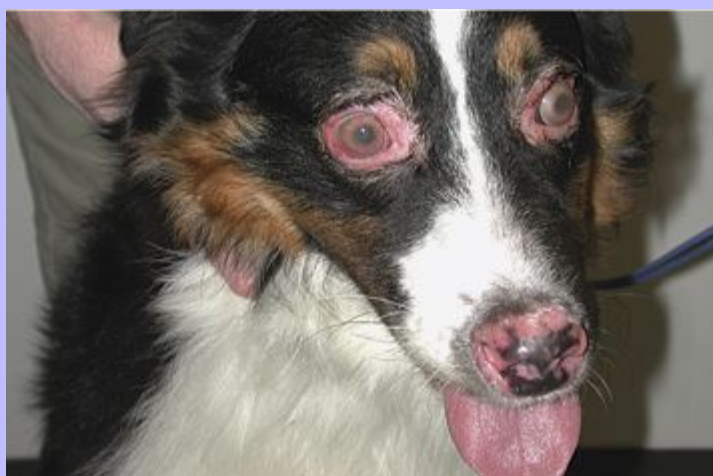

Color Atlas of Canine and Feline Ophthalmology

Figure 7-94 Corneal edema and uveitis in an Akita with possible VKH (swollen iris, posterior synechiae, and pigment on the anterior lens capsule).

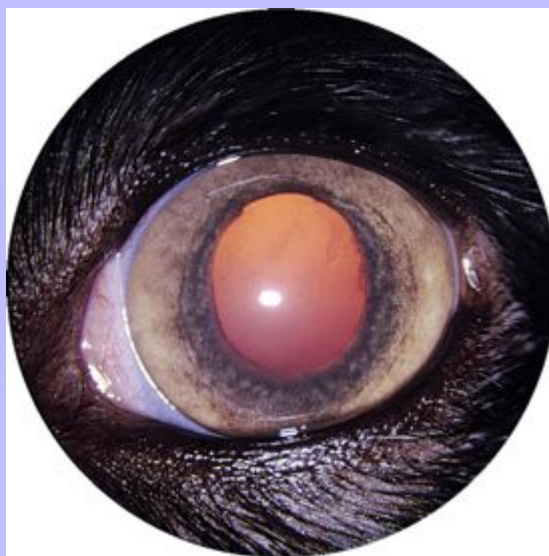

Figure 7-95 Chronic uveitis and secondary glaucoma in a golden retriever with VKH. Posterior synechiae, corneal neovascularization, corneal edema, and “red eye” are present.



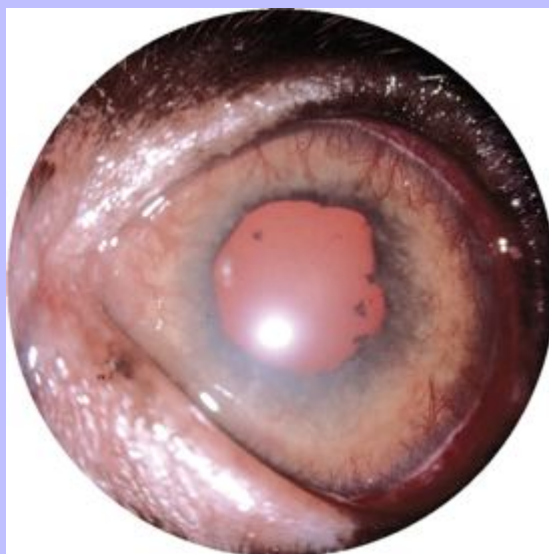

89

Figure 7-96 Iris color change in the right eye resulting from uveitis.



Figure 7-97 Change in color of the left iris in a cat with anterior uveitis. Endothelial keratic precipitates and mild corneal edema are also present.



Color Atlas of Canine and Feline Ophthalmology

Figure 7-98 Normal iris the left eye in a cat that tested positive for feline leukemia virus.

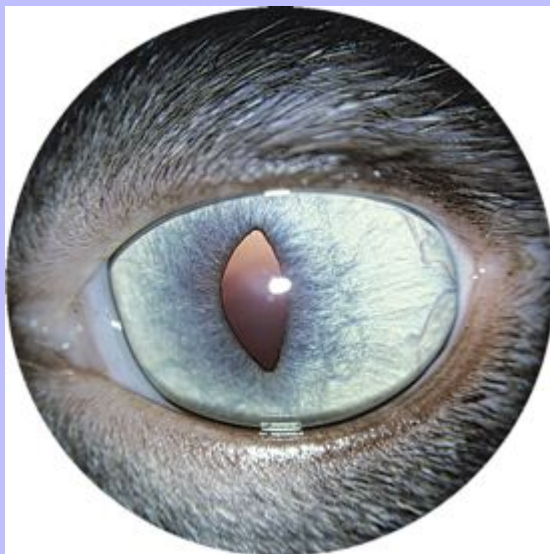

Figure 7-99 Iris color change resulting from uveitis in the right eye of the cat shown in [Figure 7-98](#).



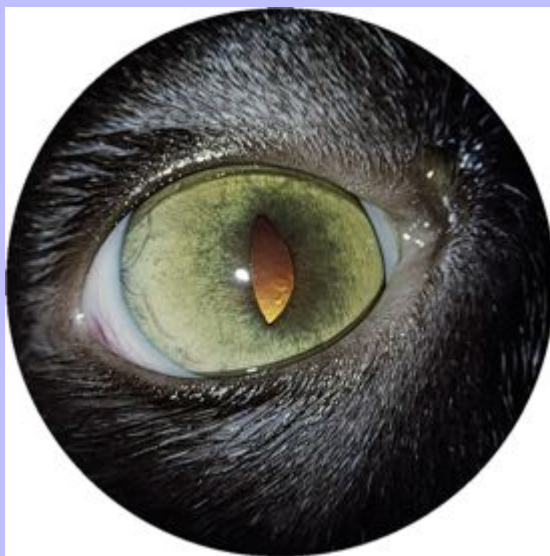

90

Figure 7-100 Rubeosis iridis and pigment deposits on the anterior lens capsule in a cat with chronic low-grade anterior uveitis.



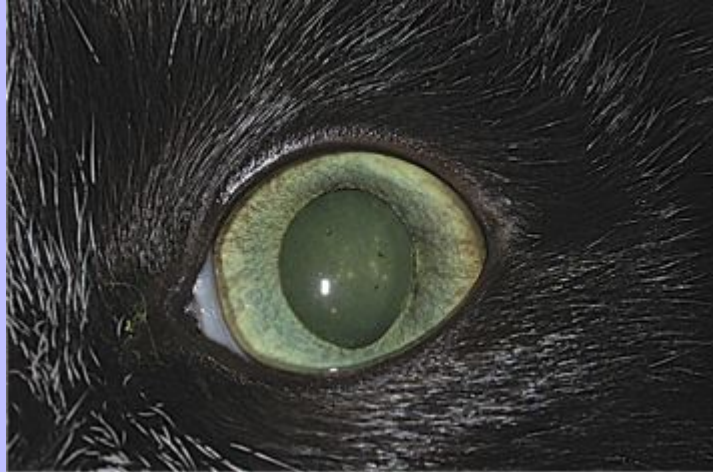

Figure 7-101 Cat with chronic uveitis. Corneal edema extends inferonasally over the area with endothelial keratic precipitates. Pigment from the posterior iris epithelium is present on the anterior lens capsule, and an immature cataract with anterior sutures is visible.

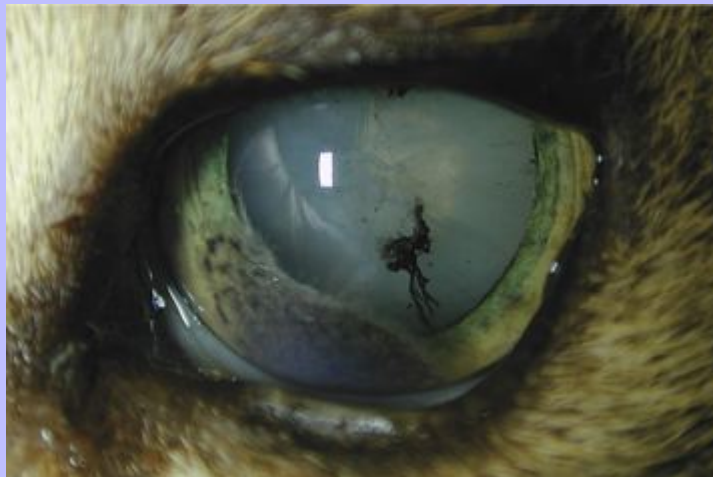

Color Atlas of Canine and Feline Ophthalmology

Figure 7-102 Focal idiopathic iritis in a cat.



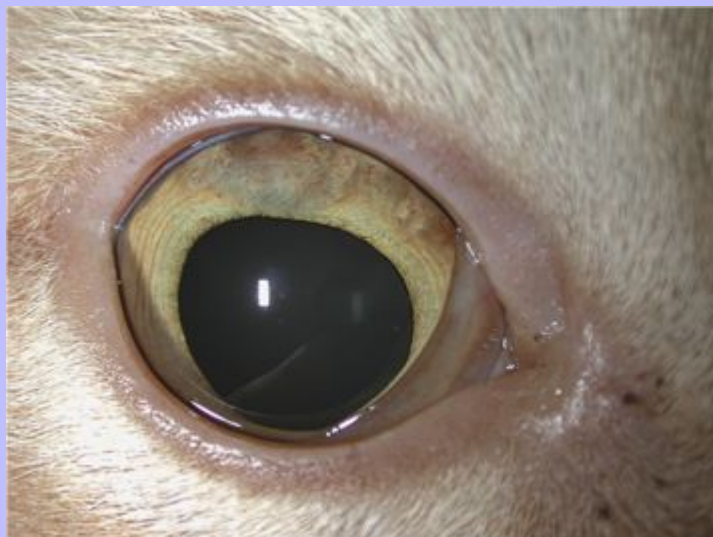

Figure 7-103 Cat with iritis, pigment deposits on the anterior lens capsule, and vitreal exudate secondary to chorioretinitis resulting from lymphosarcoma.



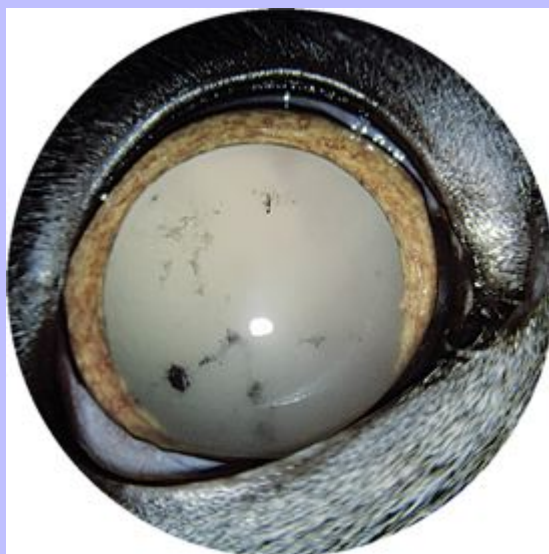

97

Figure 7-104 Rubeosis iridis in a cat with lymphosarcoma and feline leukemia virus infection.

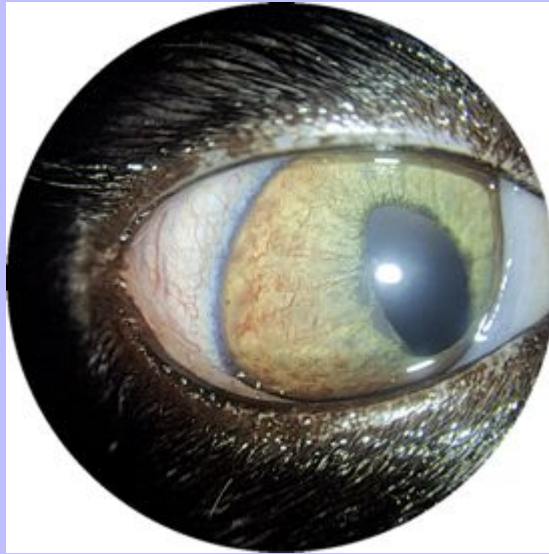

Figure 7-105 Keratic precipitates in a cat with uveitis.



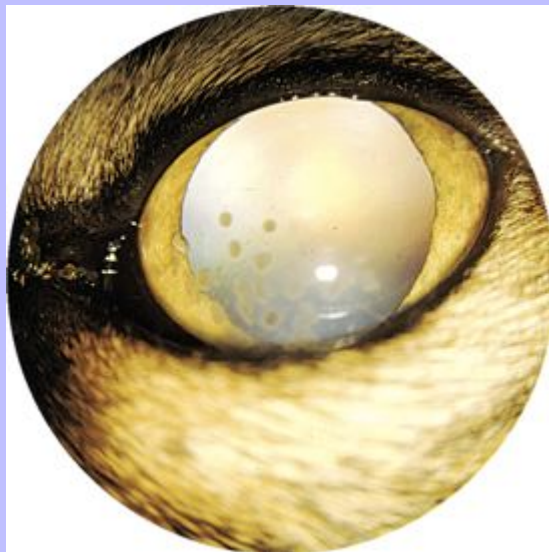

Color Atlas of Canine and Feline Ophthalmology

Figure 7-106 Cat with rubeosis iridis, cataract, and fibrin clot positioned inferiorly in the anterior chamber. The cat had lymphosarcoma and had tested positive for feline leukemia virus.

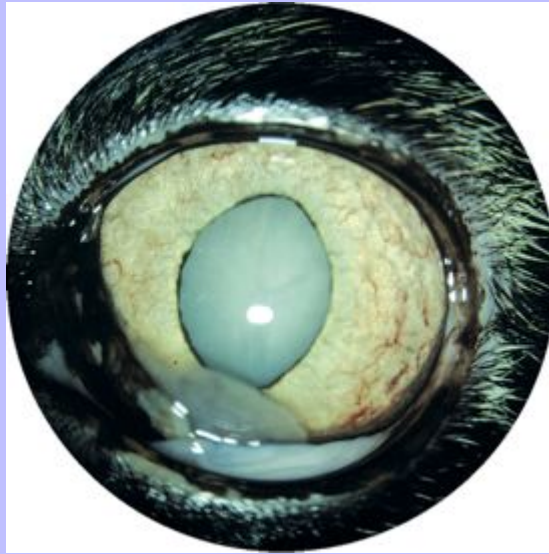

Figure 7-107 Cat with lymphosarcoma. Conjunctival infiltrates and uveitis with secondary corneal edema.



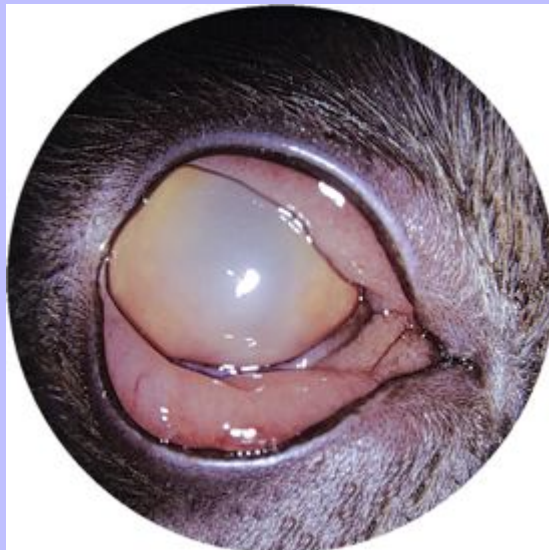

92

Figure 7-108 Uveitis in a cat that tested positive for feline leukemia virus. Posterior synechiae are present, as is a fibrin clot in the anterior chamber.

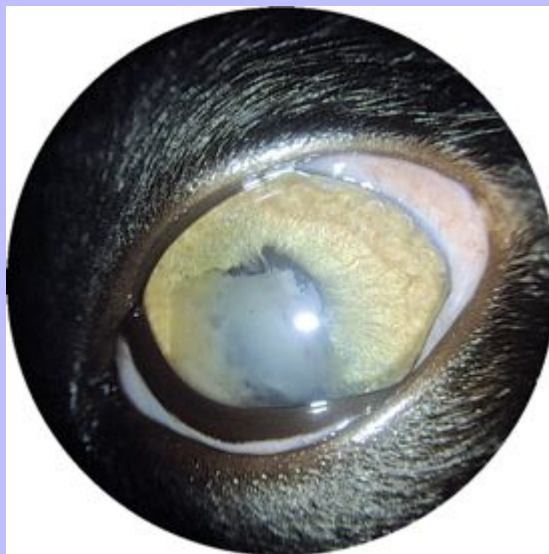

Figure 7-109 Keratic precipitates in a cat with uveitis caused by feline infectious peritonitis (FIP).



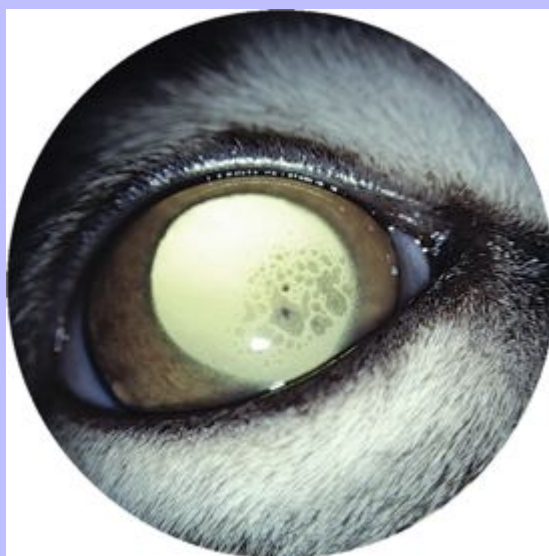

Color Atlas of Canine and Feline Ophthalmology

Figure 7-110 Keratic precipitates in a cat with FIP uveitis. Posterior synechiae are causing dyscoria.

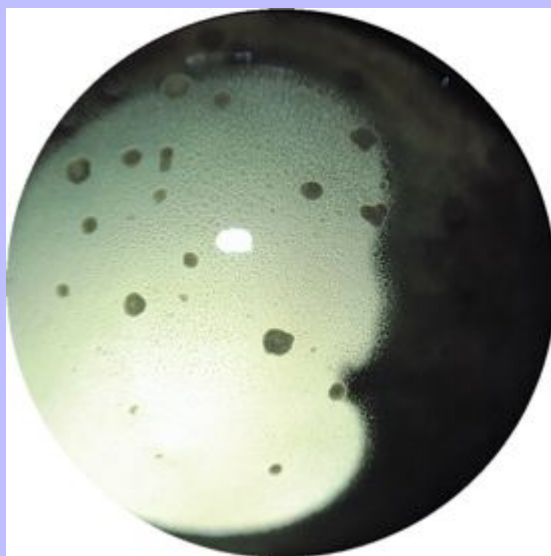

Figure 7-111 Posterior synechiae secondary to trauma in a cat.

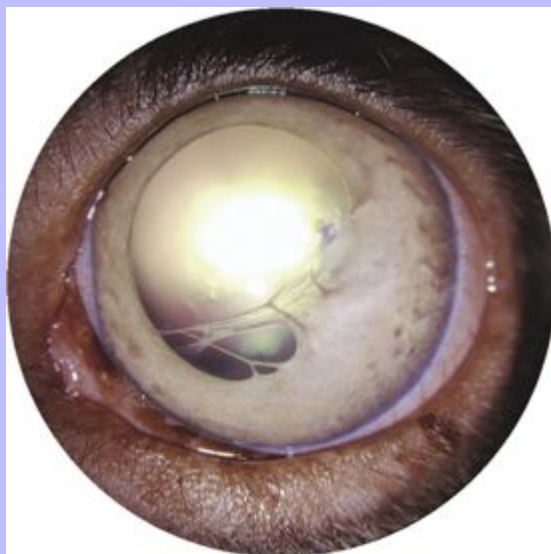

93

Figure 7-112 Cat with uveitis. Iris bombé, a fibrovascular membrane that extends across the iris temporally, and posterior synechiae are present. Iris bombé is the result of 360-degree posterior synechiae. Aqueous, which is formed in the posterior chamber, no longer has access through the pupil to the drainage angle. Aqueous pushes the iris forward so that it bulges into the anterior chamber.



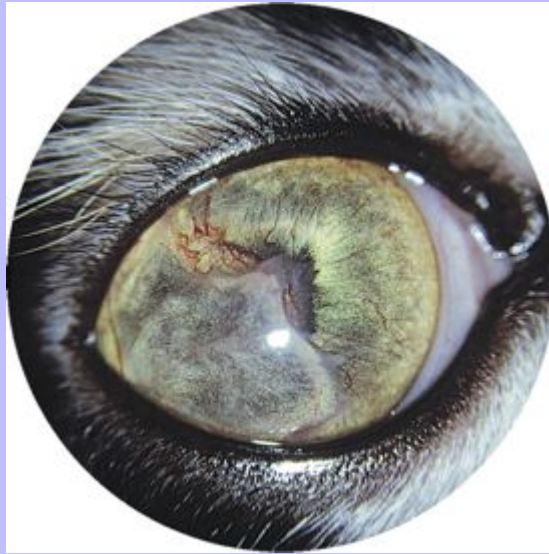

Figure 7-113 Chronic uveitis, iris bombé, fibrovascular iridal membranes, and secondary glaucoma are present in the left eye of a cat. Both eyes had chronic uveitis as a result of iatrogenic lens capsular rupture. Traumatic sarcoma was diagnosed on evisceration.



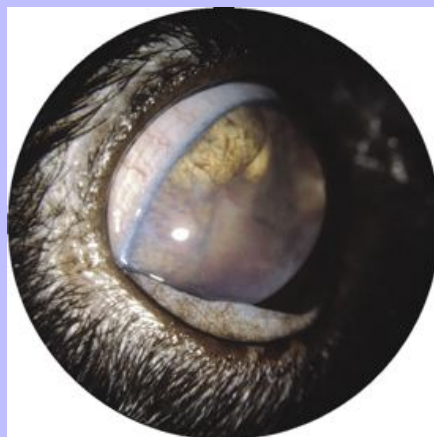

Color Atlas of Canine and Feline Ophthalmology

Figure 7-114 Another view of the left eye in [Figure 7-113](#), showing chronic uveitis, iris bombé, fibrovascular iridal membranes that have grown across the pupil, and secondary glaucoma. Traumatic sarcoma was diagnosed on evisceration.

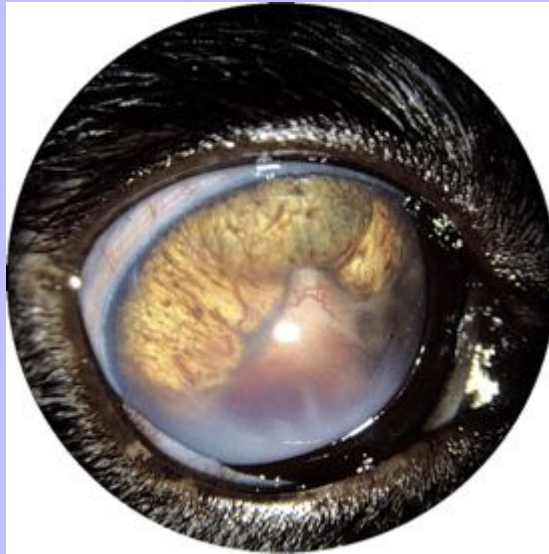

Figure 7-115 Iris bombé with vascularization of the anterior lens capsule in a cat.



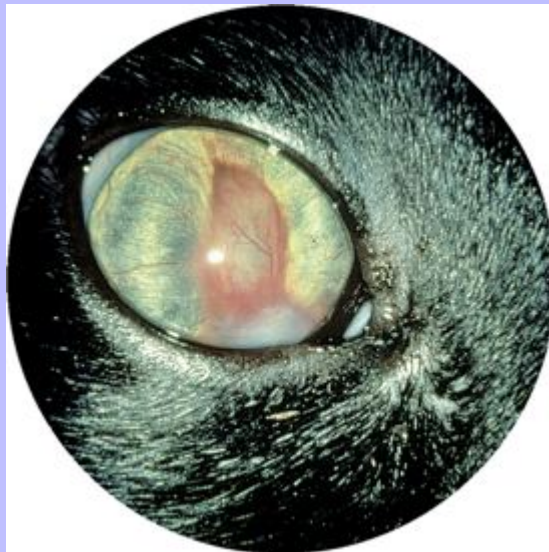

94

Figure 7-116 Limbal (scleral) staphyloma secondary to ocular trauma in a 3-year-old cat.

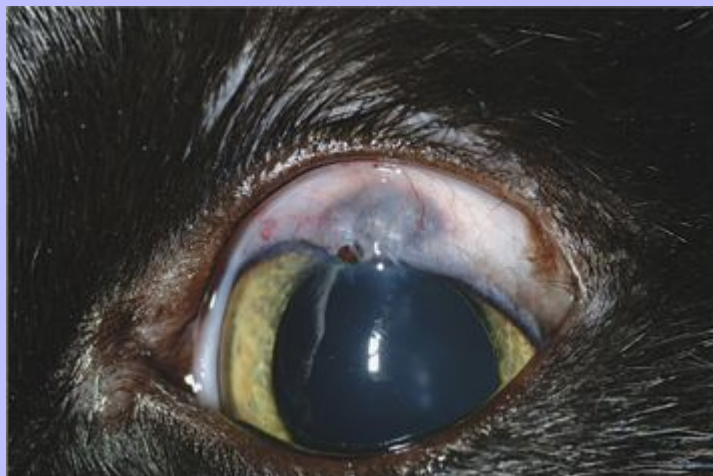

Figure 7-117 Iridodialysis—traumatic separation of the iris from the sclera at the level of the ciliary cleft—in a cat.



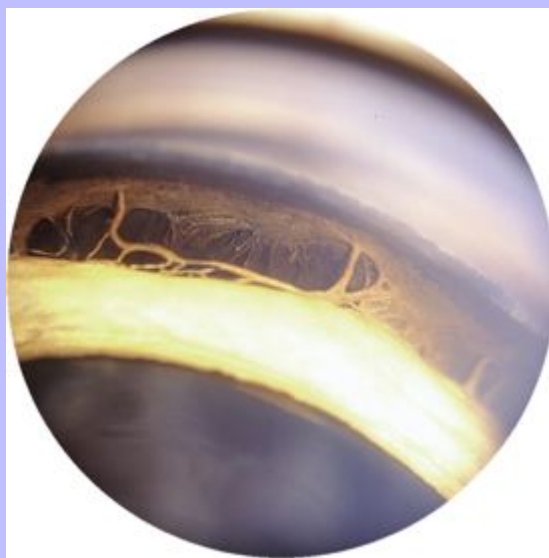

8 Chapter 8 Lens

8.1 INTRODUCTION

Most pathology that affects the lens, aside from rare congenital defects, is described as a *cataract*. A cataract is an opacity in the lens that can vary from a small defect visible only under magnification to an opacity that affects the entire lens and causes blindness. Most cataracts in dogs of any age are hereditary. Diabetic cataracts are also fairly common. Most cataracts in cats are secondary to uveitis.

Descriptions of cataracts include the location of the cataract, the causes of the cataract, and the stage of cataract development. Early, small opacities that do not interfere with vision and may not progress are referred to as *incipient*. Cataracts that are *immature* involve more of the lens and, depending on their size and location, may affect vision. When the entire lens is involved and no tapetal reflex is seen through the lens, the cataract is called *mature*. Immature and mature cataracts can liquefy, and lens proteins can leak out of the lens capsule, leading to shrinkage of the lens. At this stage the cataract is called *hypermaturing*.

Figure 8-1 Microphakia and cataract in a Labrador retriever. Zonules are seen nasally.



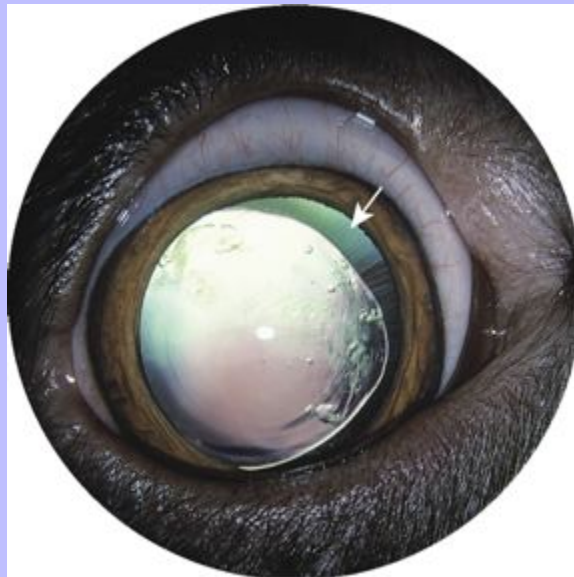

Color Atlas of Canine and Feline Ophthalmology

Figure 8-2 Close-up of [Figure 8-1](#) that shows intact zonules nasally in a Labrador retriever.



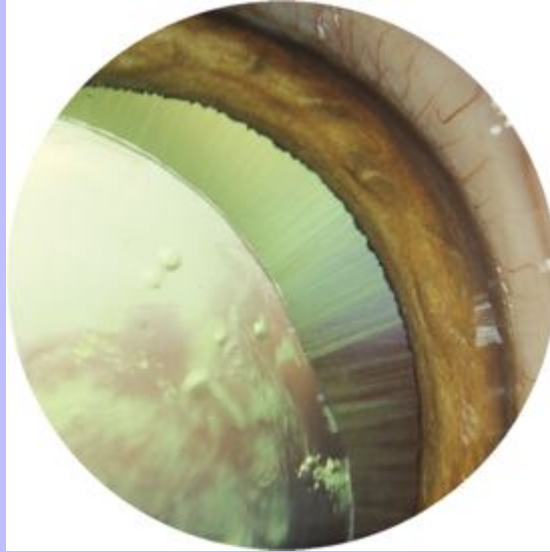

96

Figure 8-3 Lens coloboma and microphakia. A lens coloboma is a congenitally missing section of lens and often zonules. Here the coloboma is visible as a malformed lens equator in the superior sector.



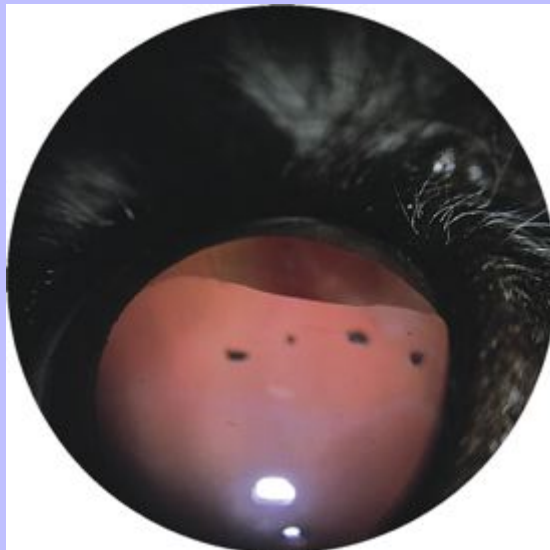

97

Color Atlas of Canine and Feline Ophthalmology

Figure 8-4 Microphakia in an Australian shepherd. Stretched ciliary processes can be seen.

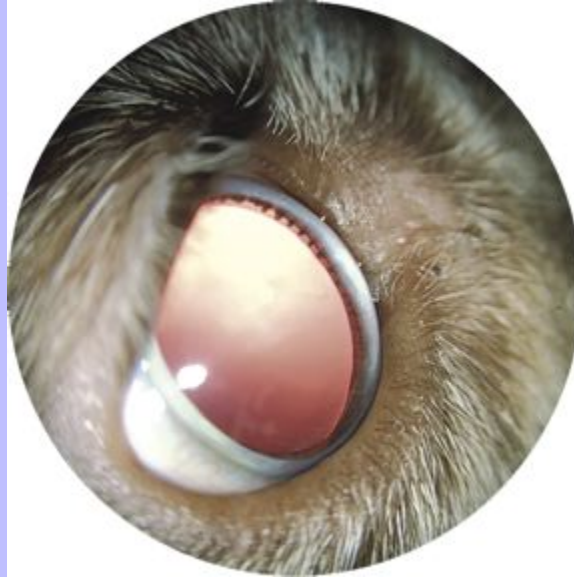

Figure 8-5 Nuclear sclerosis. The nucleus of the lens becomes sclerotic with age and is visible as a circular area of “frosted glass” inside the “clear glass” of the lens equator. No visual impairment occurs in animals.



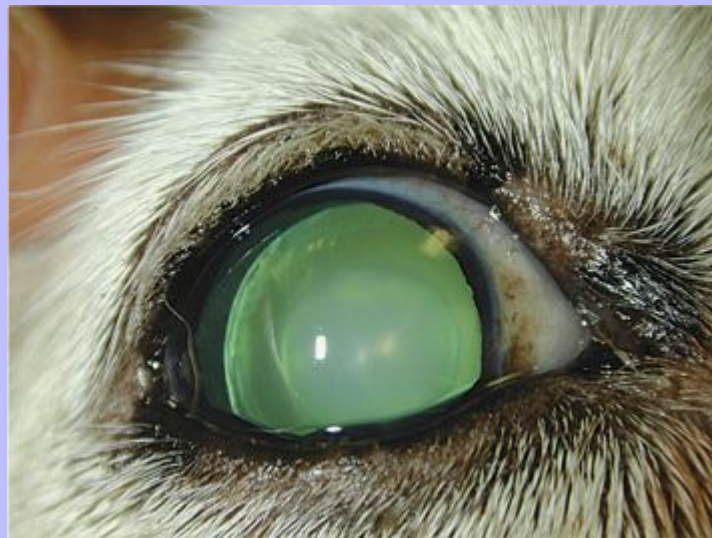

Color Atlas of Canine and Feline Ophthalmology

Figure 8-6 Nuclear sclerosis.



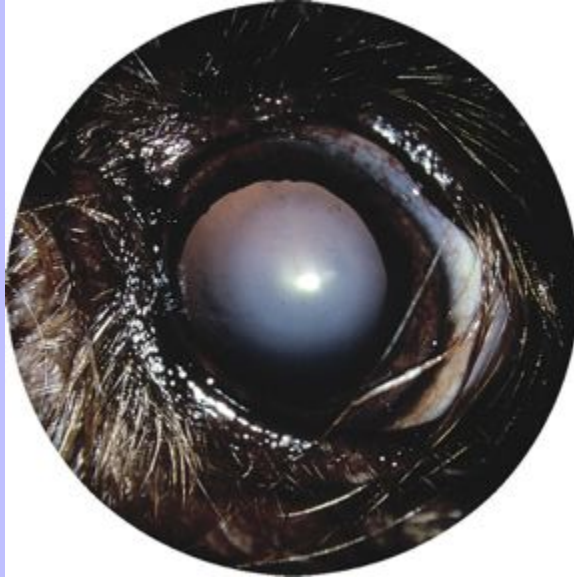

97

Figure 8-7 Nuclear sclerosis.



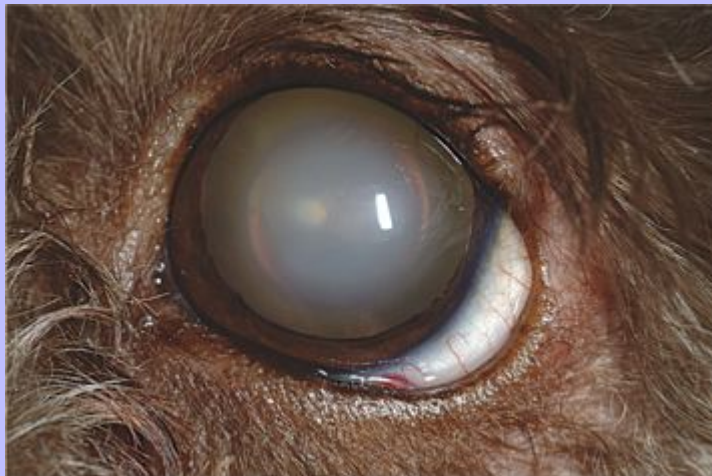

98

Color Atlas of Canine and Feline Ophthalmology

Figure 8-8 Nuclear sclerosis and asteroid hyalosis. Asteroid hyalosis produces “stars” in the vitreous—calcium-lipid complexes that do not interfere with vision.

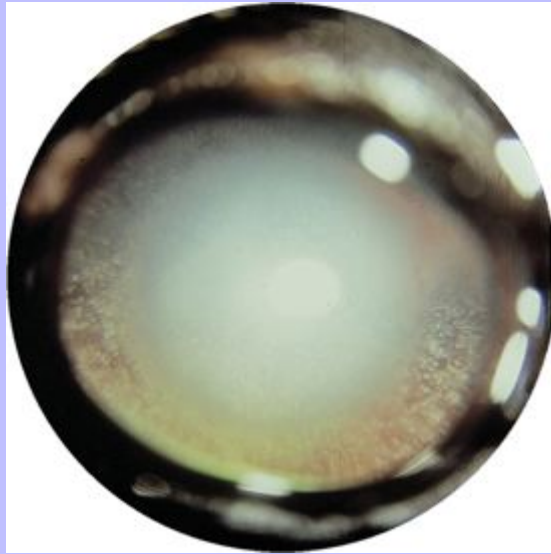

Figure 8-9 Incipient posterior cortical cataract in a cat.



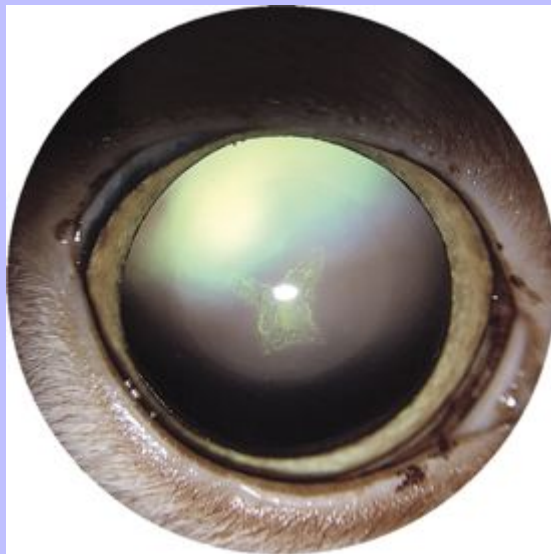

Color Atlas of Canine and Feline Ophthalmology

Figure 8-10 Nuclear sclerosis with focal anterior cortical cataracts.

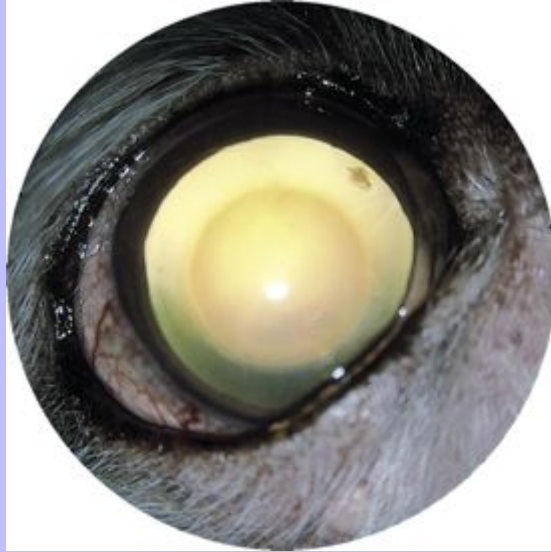

Figure 8-11 Peripheral vacuolar cataracts.



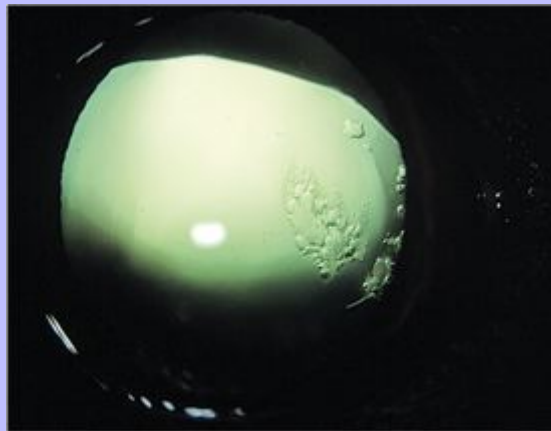

98

Figure 8-12 Posterior Y-suture cataract in a golden retriever.

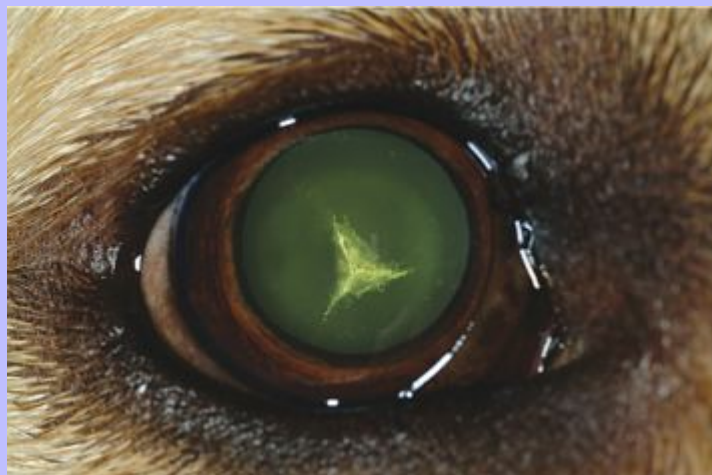

Figure 8-13 Posterior polar Y-suture cataract in a retriever.



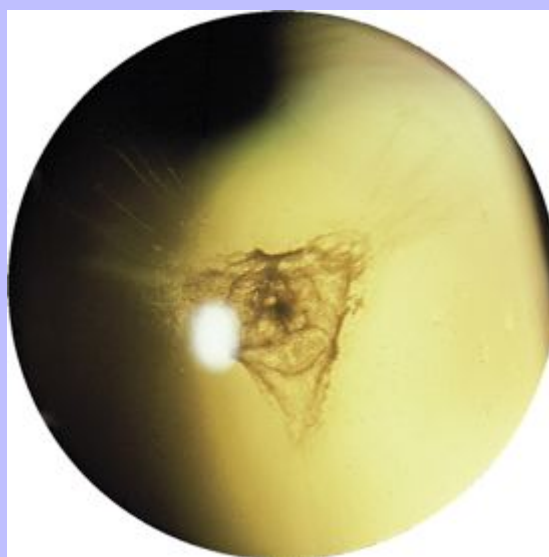

Color Atlas of Canine and Feline Ophthalmology

Figure 8-14 A-B Incipient anterior and posterior cortical cataracts in a standard poodle. **A**, The anterior cataracts in focus. **B**, Feathering of the posterior Y sutures in focus.

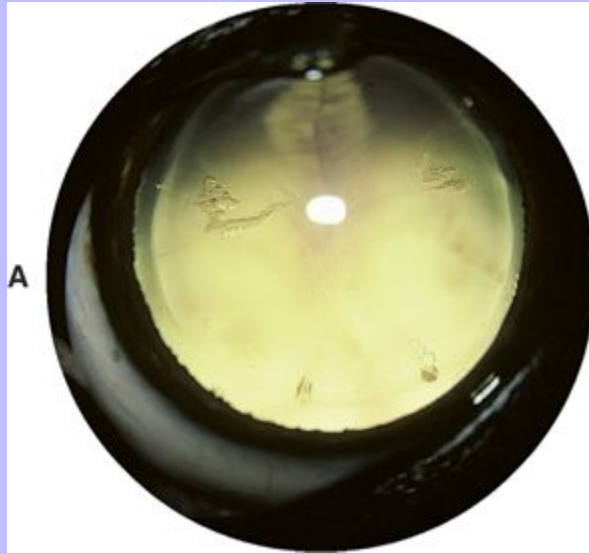

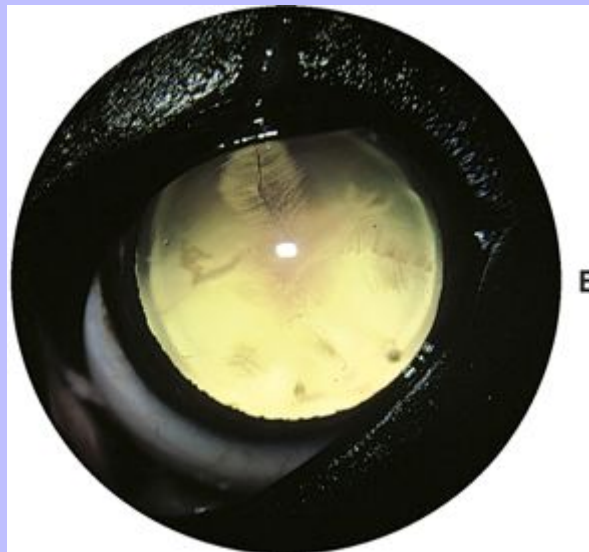

99

Figure 8-15 Incipient cataracts (vacuoles) positioned equatorially in a dog with hypertensive retinopathy.



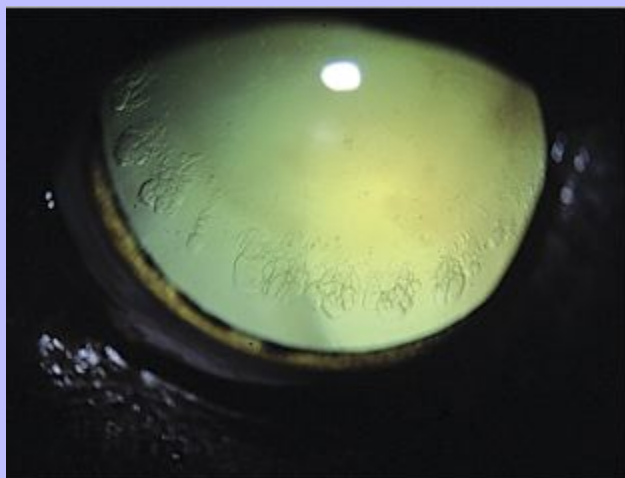

Figure 8-16 Diffuse posterior cataracts with peripheral equatorial vacuoles in a dog with diabetes mellitus.



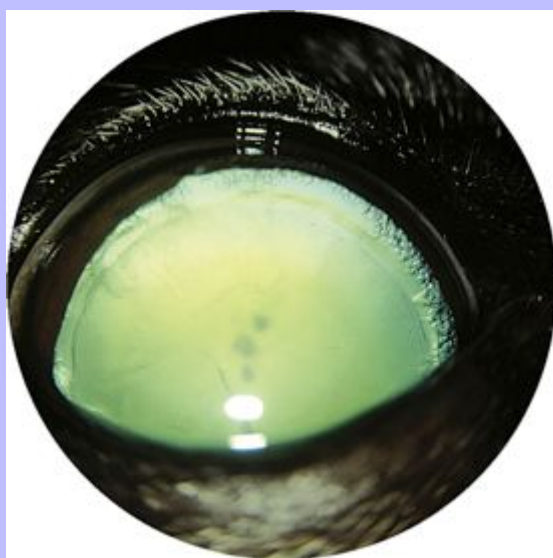

Color Atlas of Canine and Feline Ophthalmology

Figure 8-17 Incipient posterior polar, Y-suture cataract in a rottweiler.

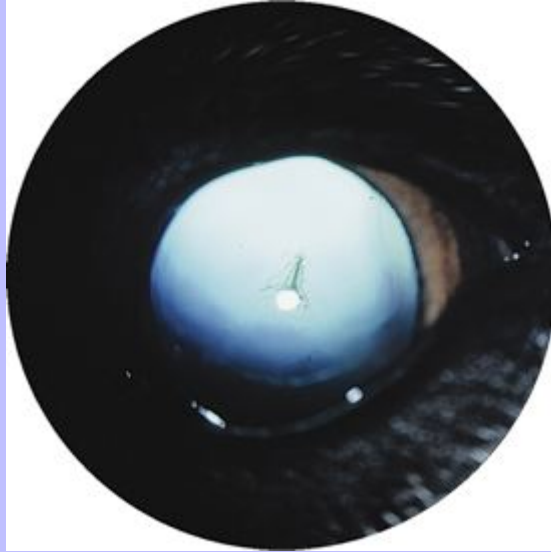

Figure 8-18 Nuclear cataract caused by a milk supplement that was given when this dog was a puppy.



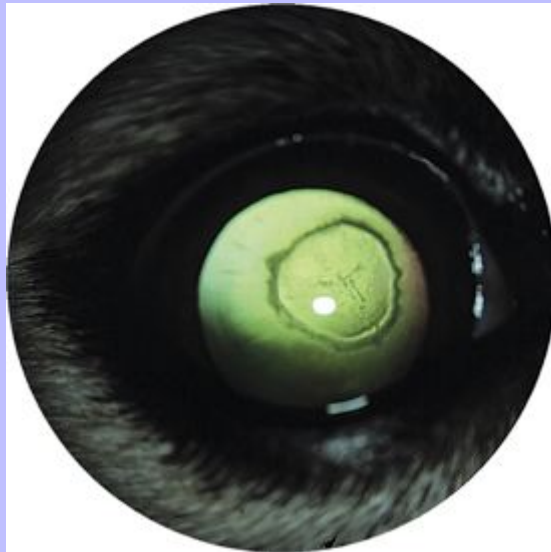

100

Figure 8-19 Incipient cataract in the lens periphery associated with progressive retinal atrophy (PRA) in a dog.

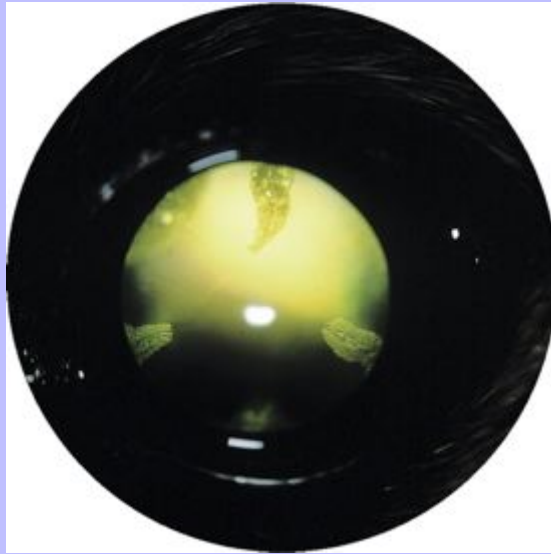

Figure 8-20 Incipient cortical cataract associated with PRA in a dog.



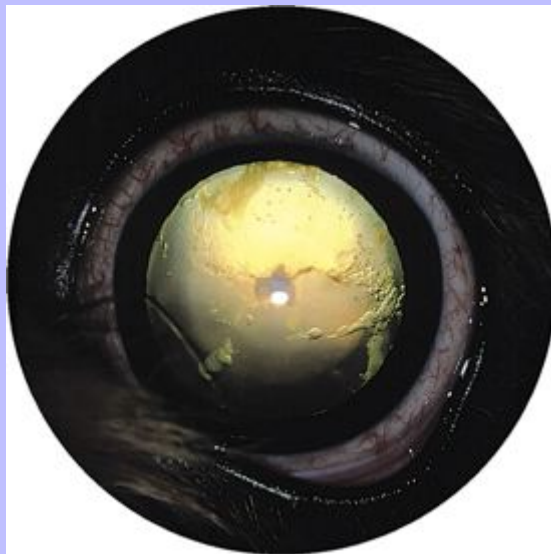

Color Atlas of Canine and Feline Ophthalmology

Figure 8-21 Posterior axial cortical cataract in a Siberian husky.



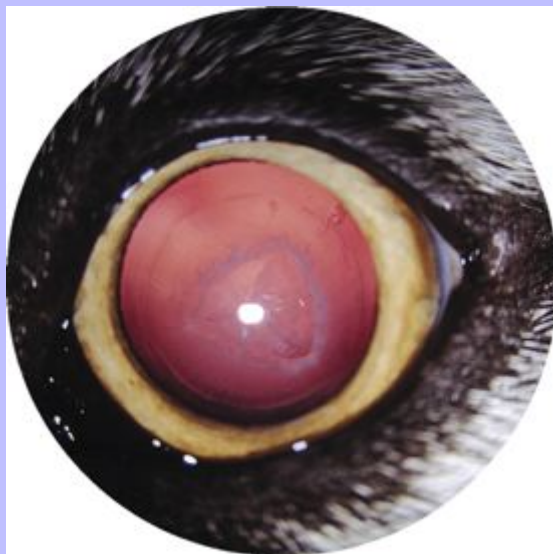

Figure 8-22 Nuclear and posterior subcapsular cataract in a 7-year-old Siberian husky.

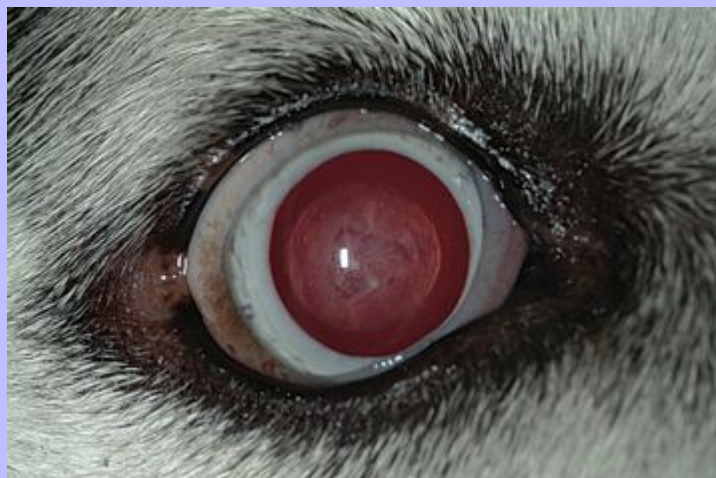

101

Figure 8-23 Immature cataract.



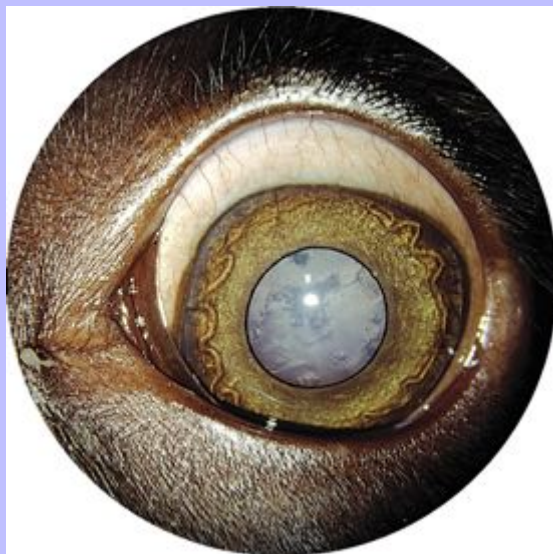

Figure 8-24 Immature cataract in a Siberian husky.



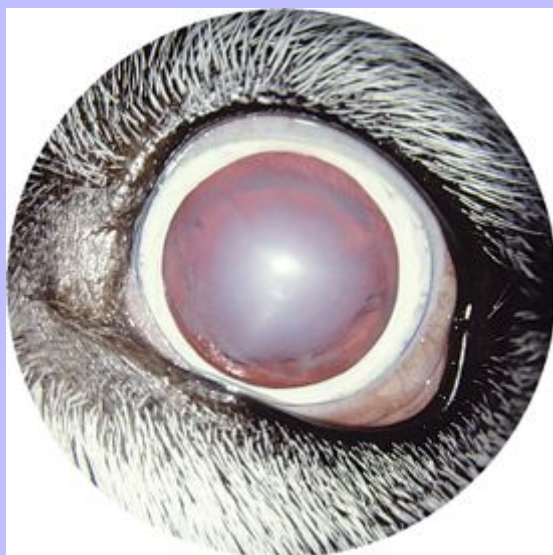

Color Atlas of Canine and Feline Ophthalmology

Figure 8-25 Immature cataract in a miniature poodle.

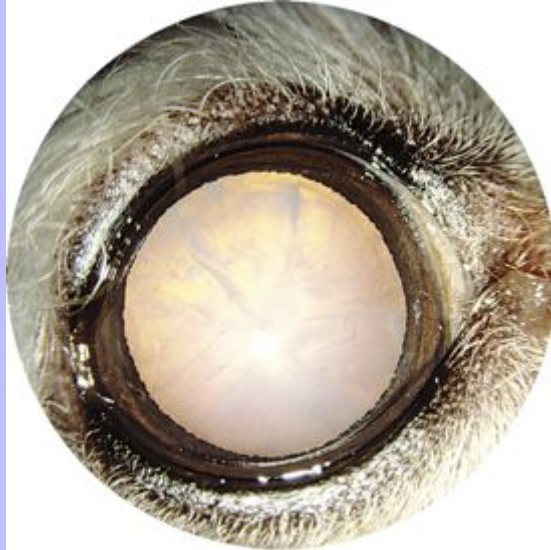

Figure 8-26 Immature cataract in a 2-year-old Boston terrier.

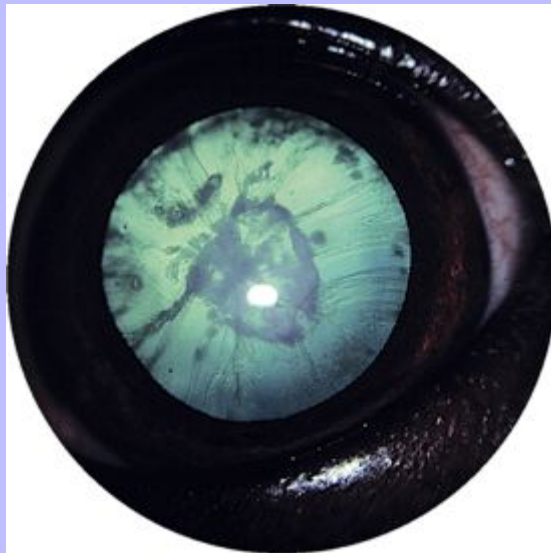

102

Figure 8-27 Immature anterior and posterior cortical opacities in a 4-year-old cocker spaniel.



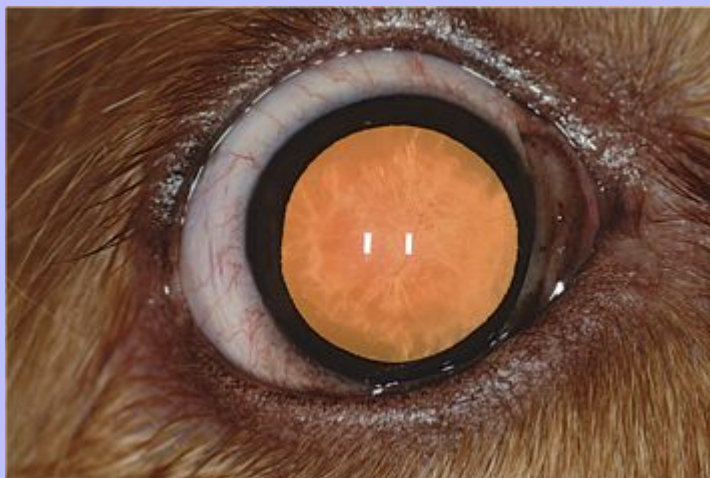

Figure 8-28 Immature cataract in a miniature schnauzer.

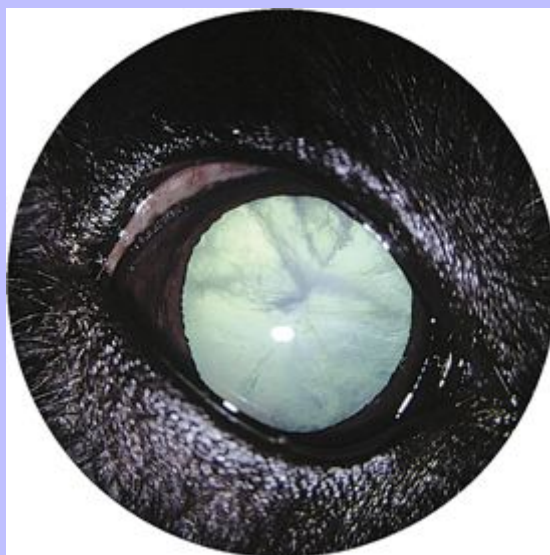

Color Atlas of Canine and Feline Ophthalmology

Figure 8-29 Immature cataract in a 6-year-old Boston terrier.



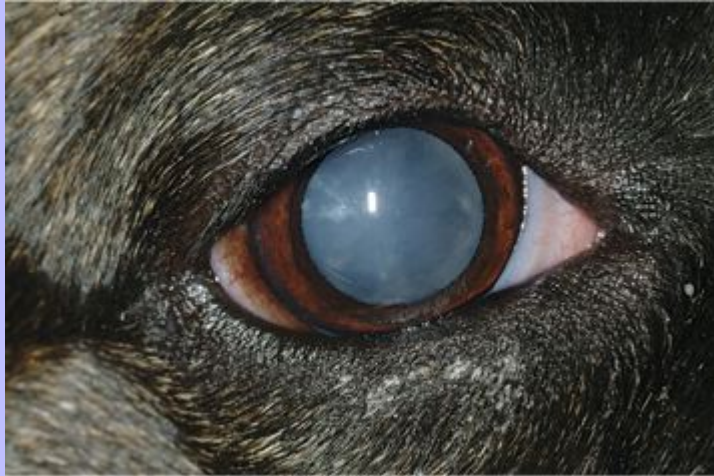

Figure 8-30 Immature cataract in a 3-year-old Afghan hound.



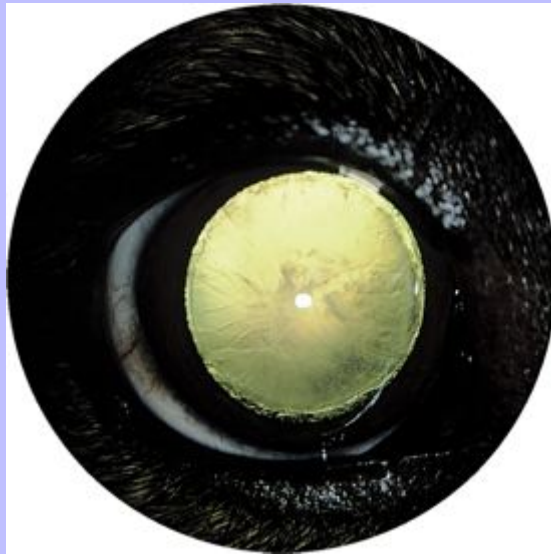

103

Figure 8-31 Immature cataract and nuclear sclerosis in a poodle. Note the prominent anterior suture lines.



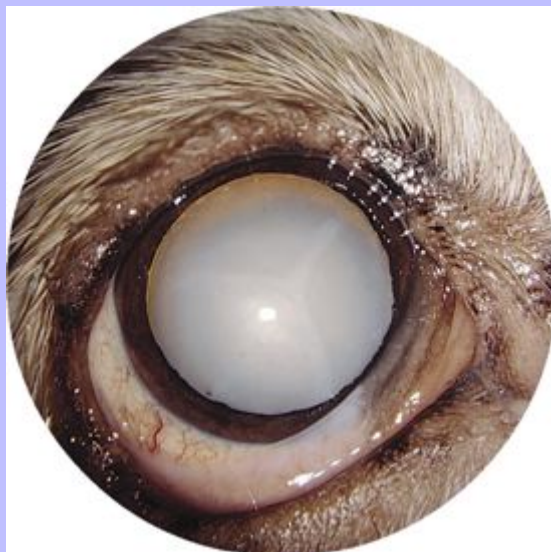

Figure 8-32 Immature cataract and nuclear sclerosis.



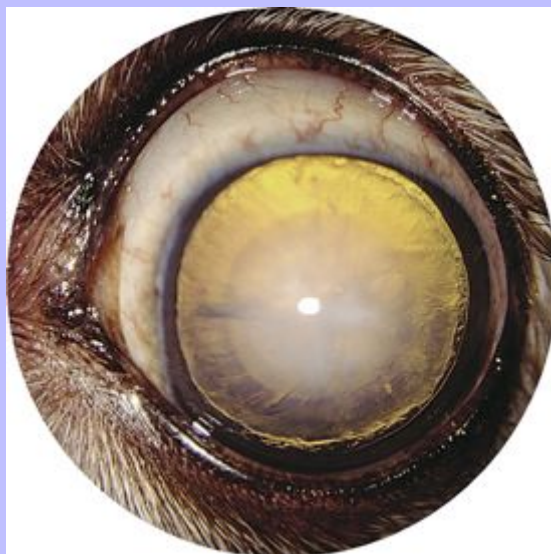

Color Atlas of Canine and Feline Ophthalmology

Figure 8-33 Incipient-to-immature cataract in a miniature poodle with PRA.

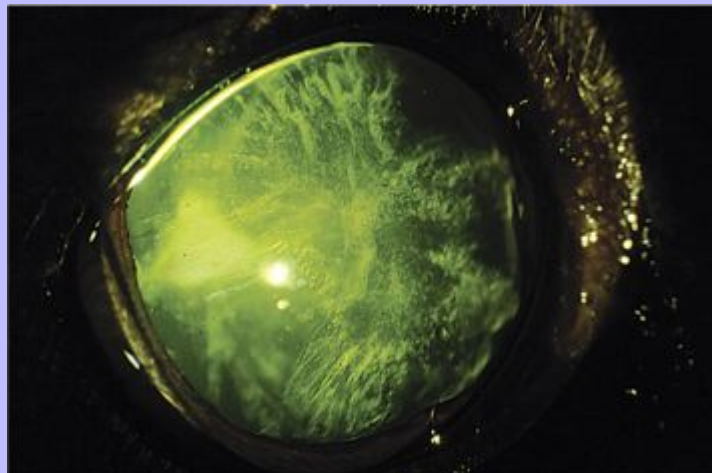

Figure 8-34 Incipient cortical cataract associated with PRA in a 5-year-old Labrador retriever. Note the brightness of the tapetal reflex—the result of retinal thinning.



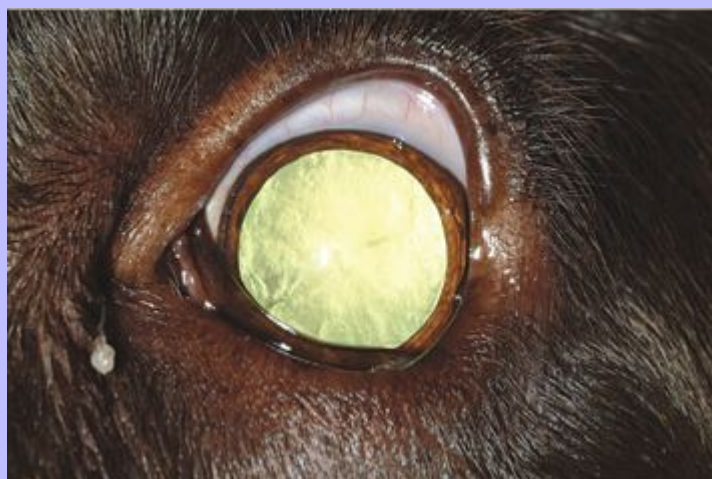

104

Figure 8-35 Mature cataract, “red eye,” and corneal edema. Leakage of lens protein from a cataractous lens can cause lens-induced uveitis, because lens proteins are perceived as foreign substances.



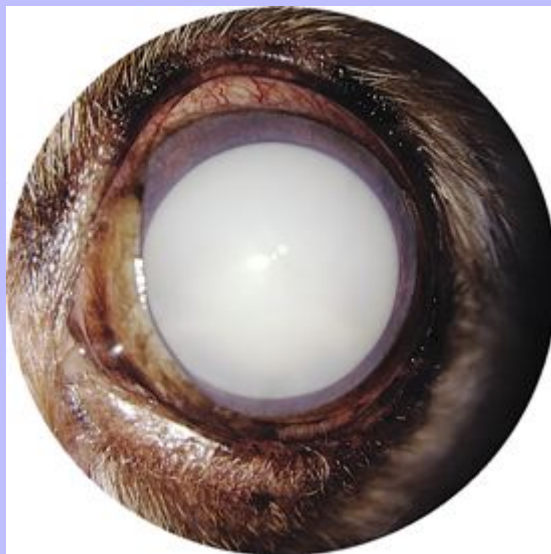

Figure 8-36 Mature cataract.

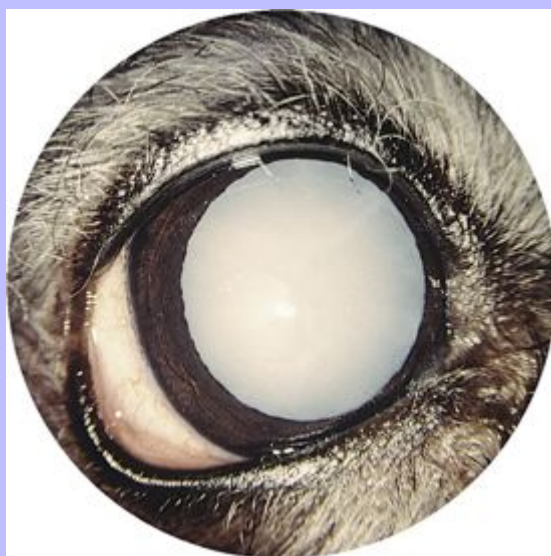

Figure 8-37 Mature cataract.

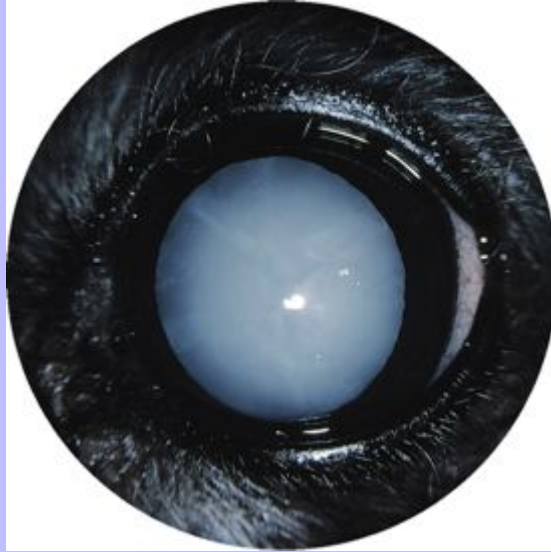

Figure 8-38 Mature cataract with prominent anterior Y sutures. Suture lines are formed where rows of lens fibers meet.



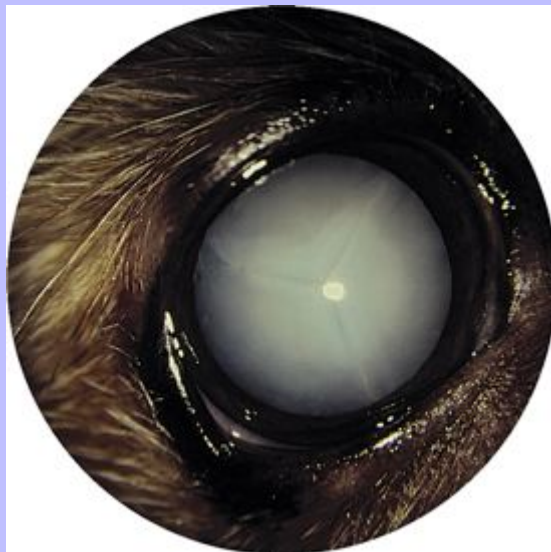

105

Figure 8-39 Intumescent diabetic cataract. Lens fibers separate at the anterior Y sutures.

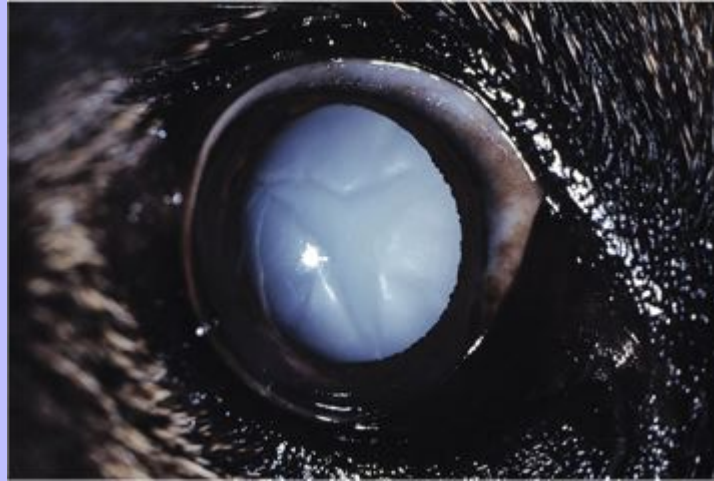

Figure 8-40 Hypermature cataract. The lens capsule is wrinkling, and most of the lens has disappeared.

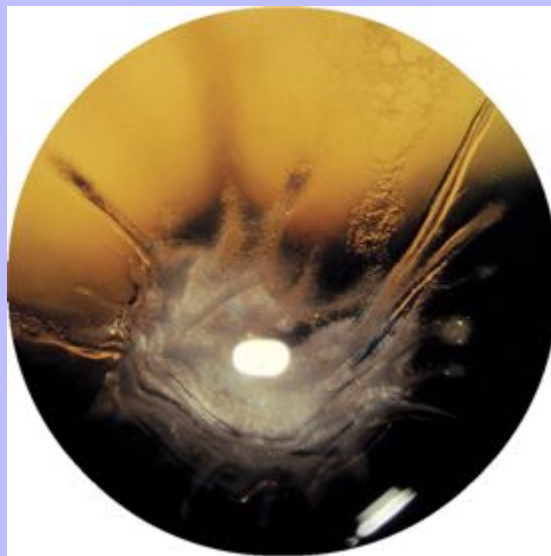

Color Atlas of Canine and Feline Ophthalmology

Figure 8-41 Hypermature cataract with liquefaction of much of the lens.



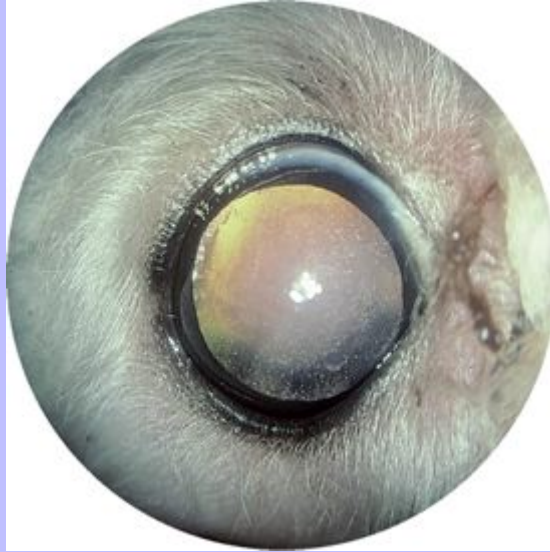

Figure 8-42 Hypermature cataract with liquefaction of much of the lens.



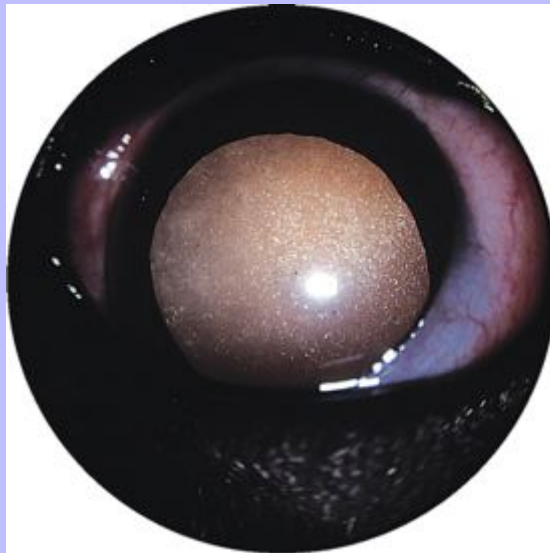

106

Figure 8-43 Morgagnian cataract in a keeshond. Much of the lens has been resorbed, the remaining cortex is liquefied, and the nucleus has dropped inferiorly in the lens. Pigment is present on the anterior lens capsule.

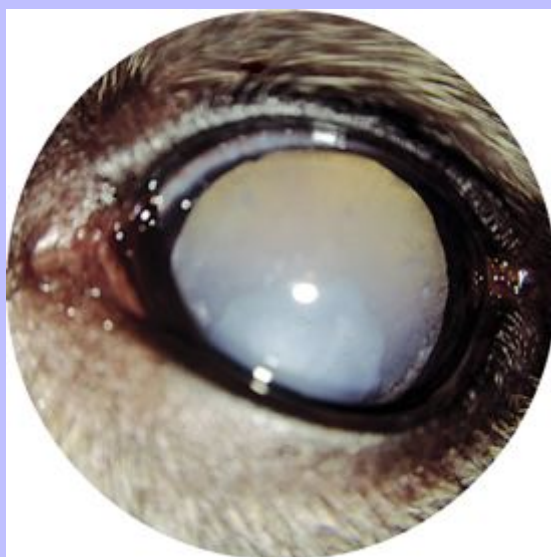

Figure 8-44 Morgagnian cataract.



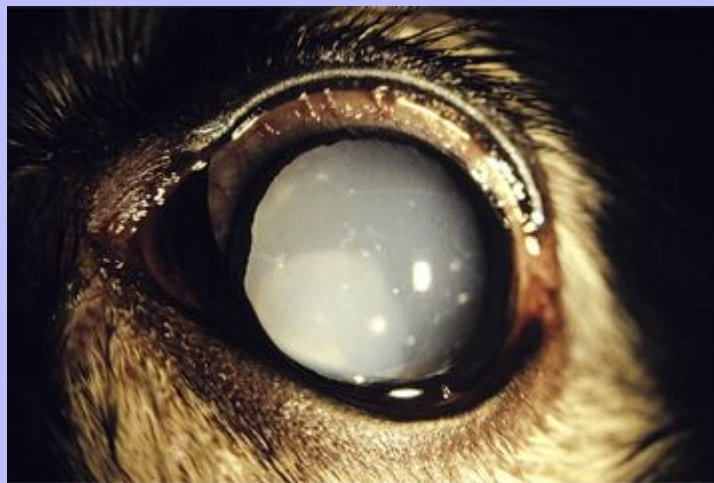

Color Atlas of Canine and Feline Ophthalmology

Figure 8-45 Slit lamp photograph of a Morgagnian cataract.

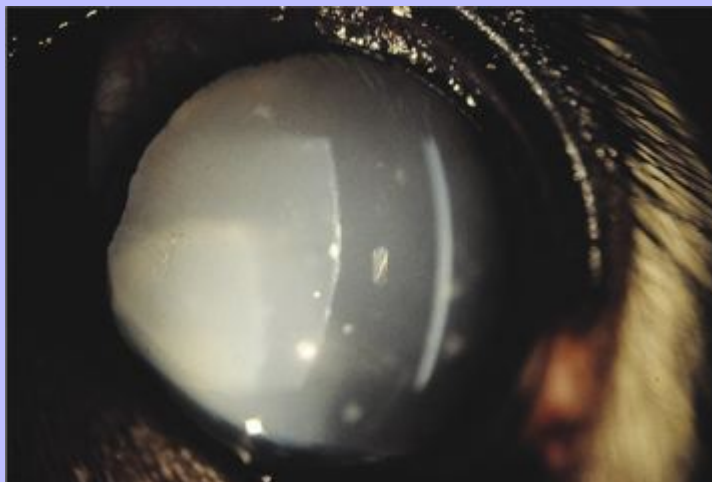

Figure 8-46 Hypermature cataract with wrinkling of the capsule in a poodle.



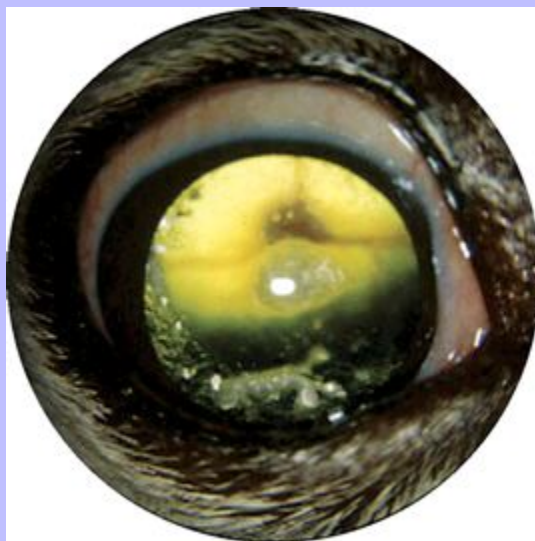

107

Figure 8-47 Hypermature cataract with wrinkling of the capsule.

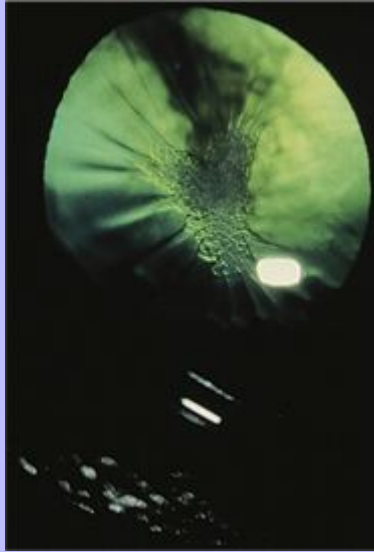

Figure 8-48 Hypermature cataract with liquefaction of the cortex. (Courtesy Dr. Robert Playter.)



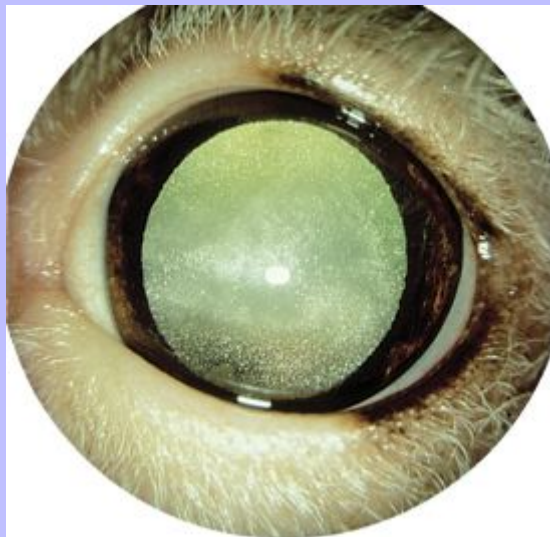

Color Atlas of Canine and Feline Ophthalmology

Figure 8-49 Hypermature cataract. The nucleus is visible in the center of the liquefied cortex.

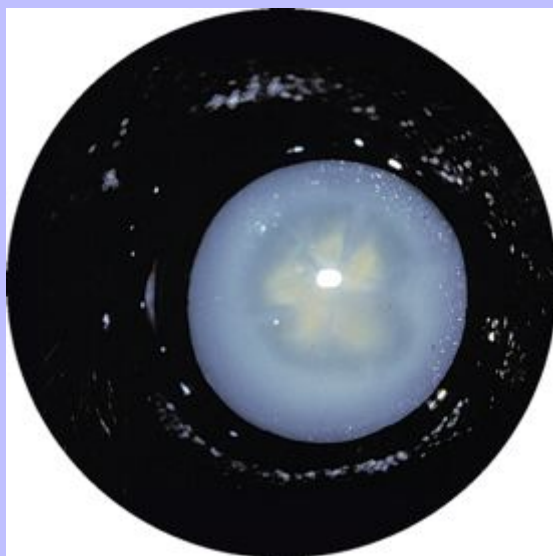

Figure 8-50 Slit lamp photograph of a liquefied, hypermature cataract.



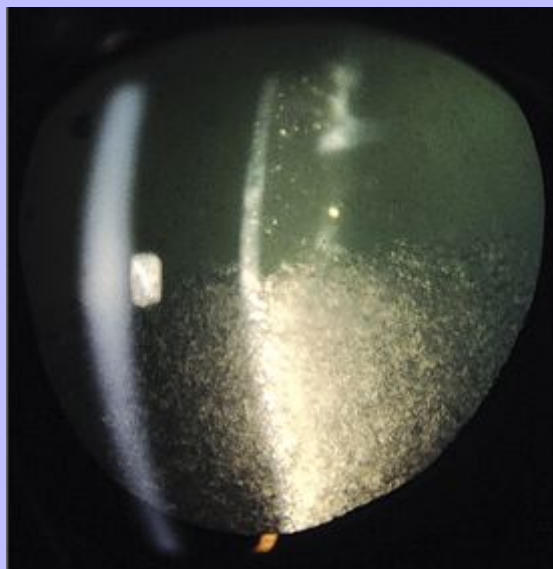

108

Figure 8-51 Hypermature cataract, glaucoma, and retinal detachment in a poodle. Lens-induced uveitis can lead to secondary glaucoma, especially in a predisposed animal. As the lens shrinks, vitreous moves anteriorly, possibly resulting in a retinal tear and detachment.

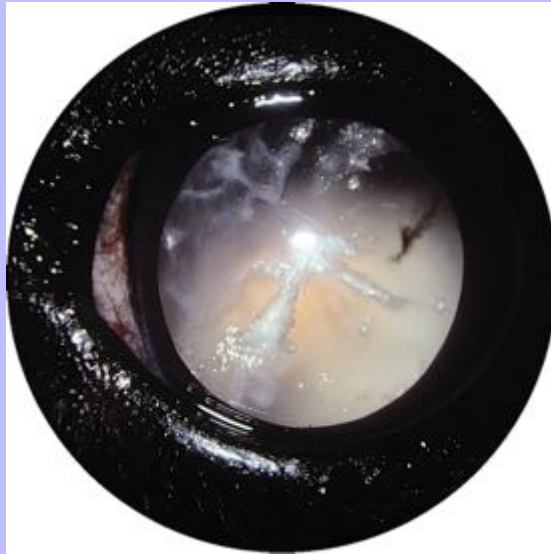

Figure 8-52 Hypermature cataract in a dog.



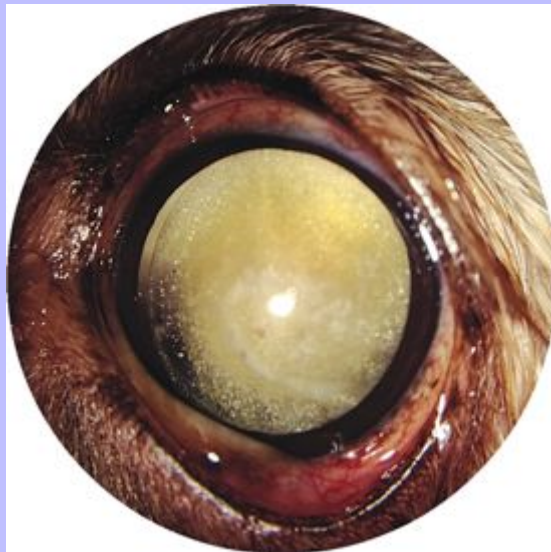

Color Atlas of Canine and Feline Ophthalmology

Figure 8-53 Hypermature cataract in a dog.

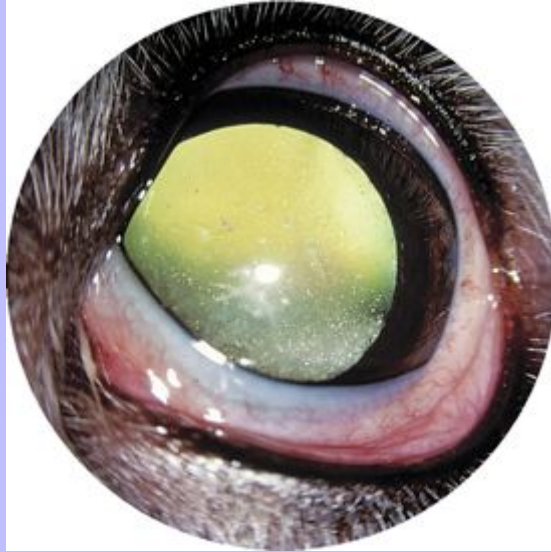

Figure 8-54 Hypermature cataract with a change in the smooth contour of the anterior lens capsule associated with leakage of lens protein into the surrounding media.



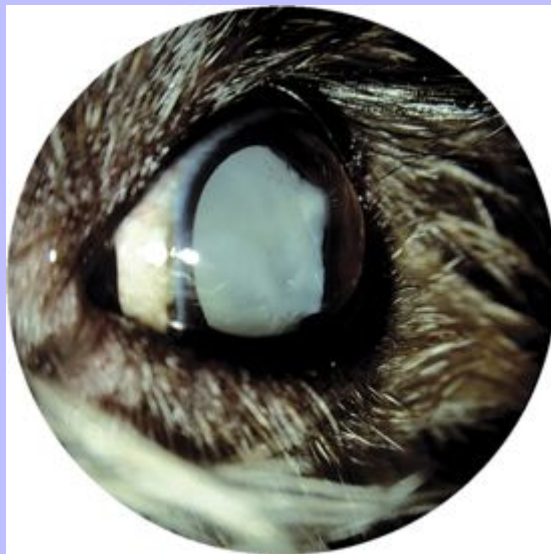

109

Figure 8-55 Distichia, ectropion, and a mature cataract in a Saint Bernard.



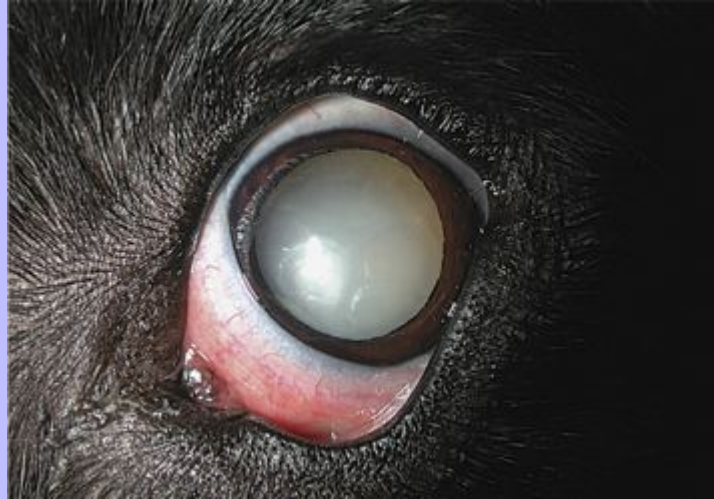

Figure 8-56 Cataract and lens-induced uveitis in a German shepherd dog. Note the mature cataract, keratic precipitates on the corneal endothelium, and posterior synechiae.

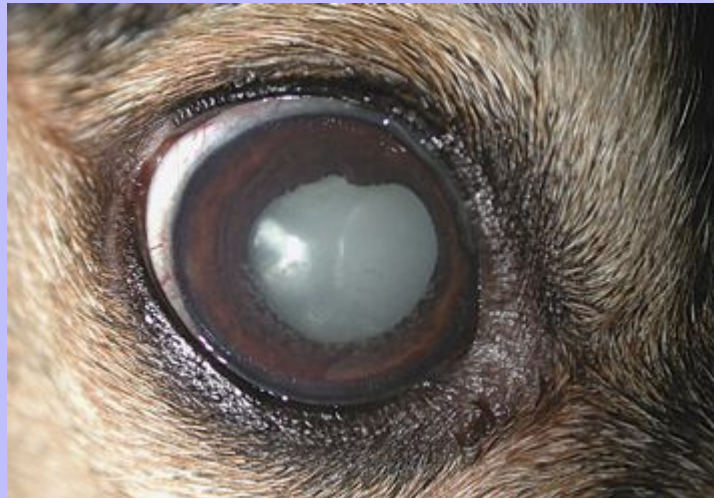

Color Atlas of Canine and Feline Ophthalmology

Figure 8-57 Incipient cataract in a cat. The red reflex is from a subalbinotic fundus.

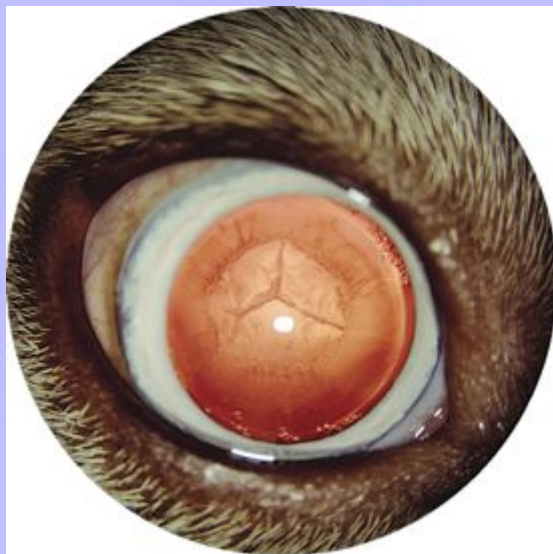

Figure 8-58 Incipient suture line cataract and equatorial vacuoles in the cat shown in [Figure 8-57](#).

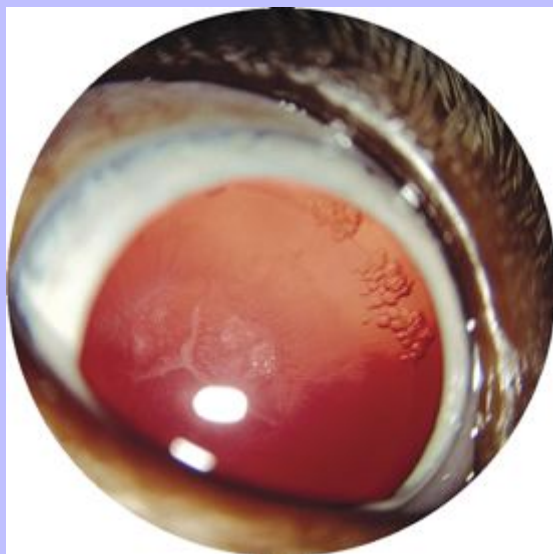

110

Figure 8-59 The eyes of canine cataract patients after surgery. Lenses were removed using phacoemulsification, and an intraocular lens (IOL) made of polymethylmethacrylate (PMMA) was placed in the capsular bag. The small hole in the anterior capsule can be seen in all of these photographs, as can the springy haptics on the IOL, which keep the optic portion of the IOL centered in the capsular bag.



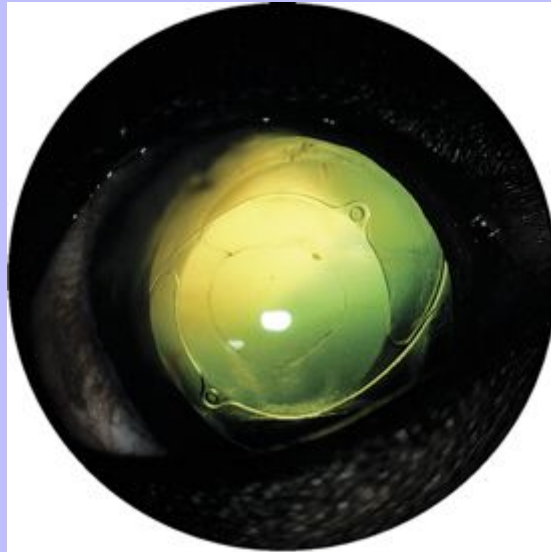

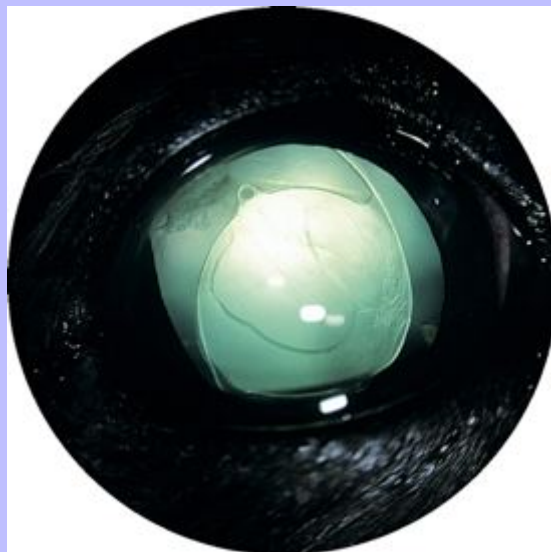

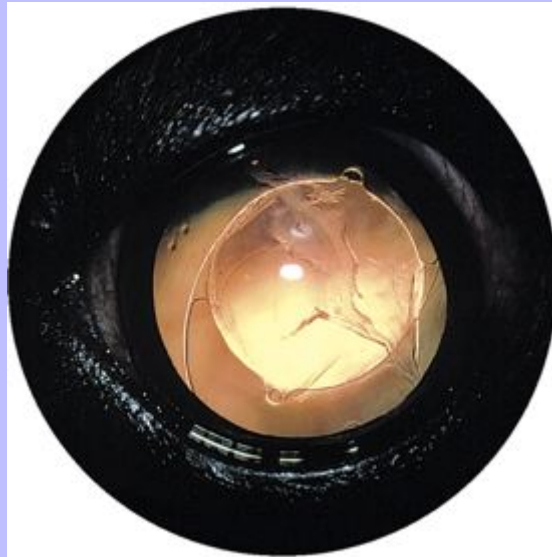

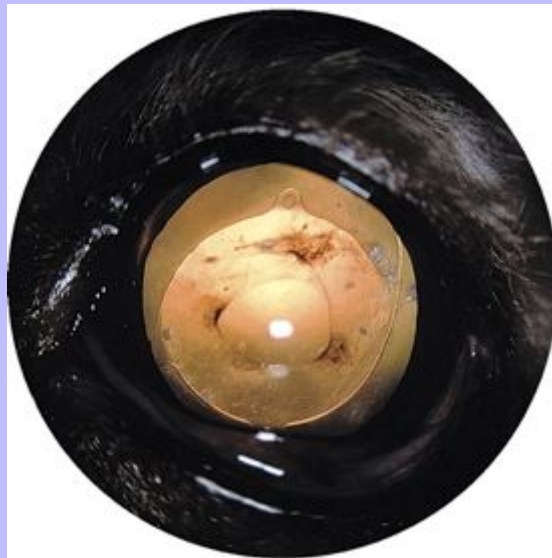

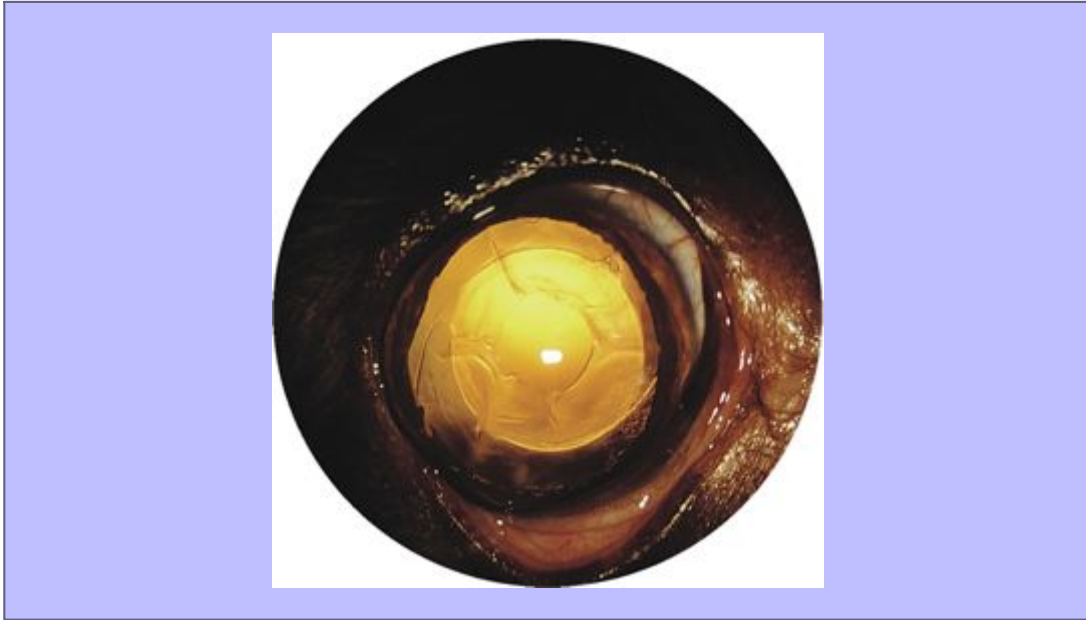

111

Figure 8-60 Close-up of an IOL 1 week after surgery in a dog.

112



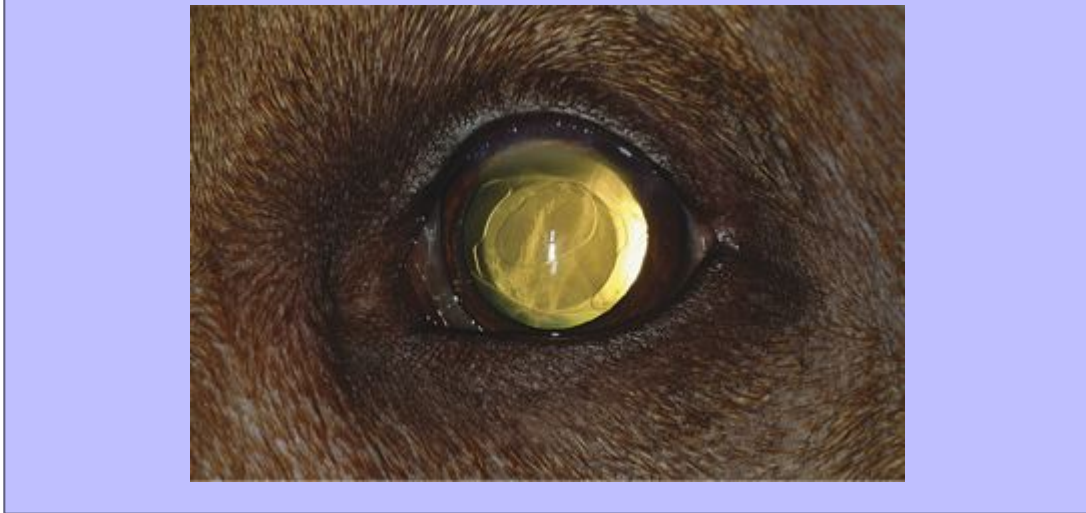

8.2 LUXATED LENSE

Luxated lenses occur when the zonules, which hold the lens in place, break down and allow the lens to move from its normal position. The lens can move anteriorly to the iris; this is called an *anterior luxation*. With the lens in this position, pupillary block glaucoma can occur and endothelial touch causes central corneal edema. The lens can luxate posteriorly into the vitreous and, if it stays there, may cause minimal problems or could lead to retinal detachment. If only some of the zonules break down, the lens shifts slightly and vitreous can be seen in the

Color Atlas of Canine and Feline Ophthalmology

anterior chamber. Many luxations seen in dogs are hereditary. Luxation secondary to buphthalmia and stretching and breaking of the zonules is also common. In cats, luxations are often associated with chronic low-grade uveitis.

Figure 8-61 Lens subluxation in a fox terrier. White wisps of vitreous are present in the anterior chamber. A focal posterior synechia adheres to the anterior lens capsule at the 2 o'clock position.



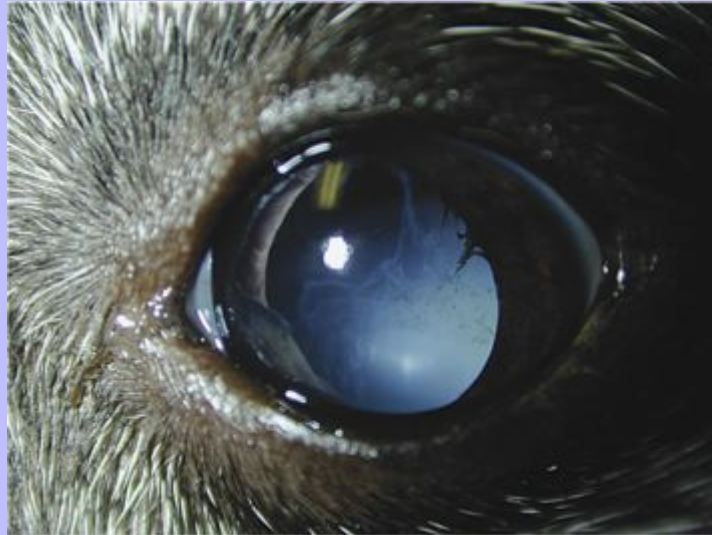

Figure 8-62 Slit lamp photograph of vitreous in the anterior chamber because of a subluxated lens. The vitreous is visible as white fibrils in the anterior chamber.

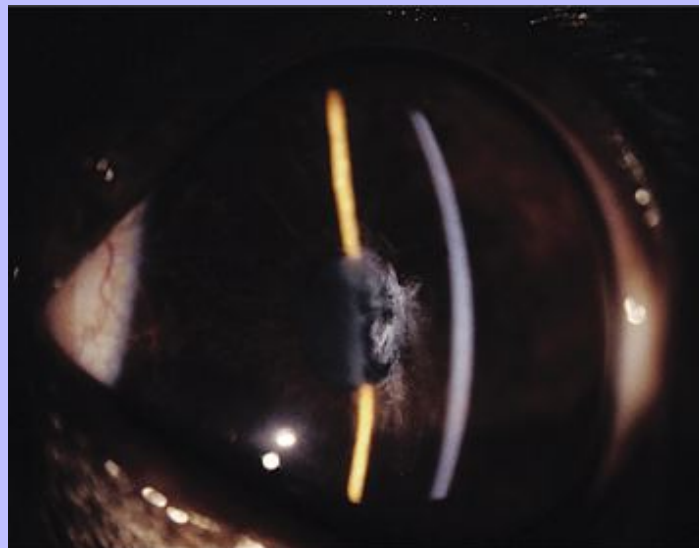

Figure 8-63 Anteriorly luxated lens.

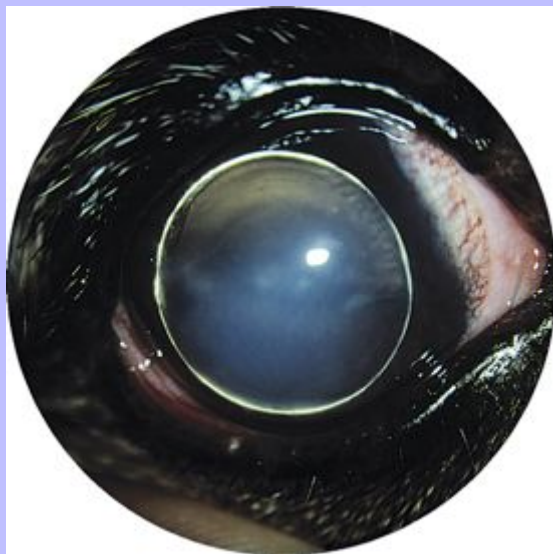

Figure 8-64 Anteriorly luxated lens. The edge of the lens appears temporally. Focal corneal edema is the result of endothelial touch by the lens.

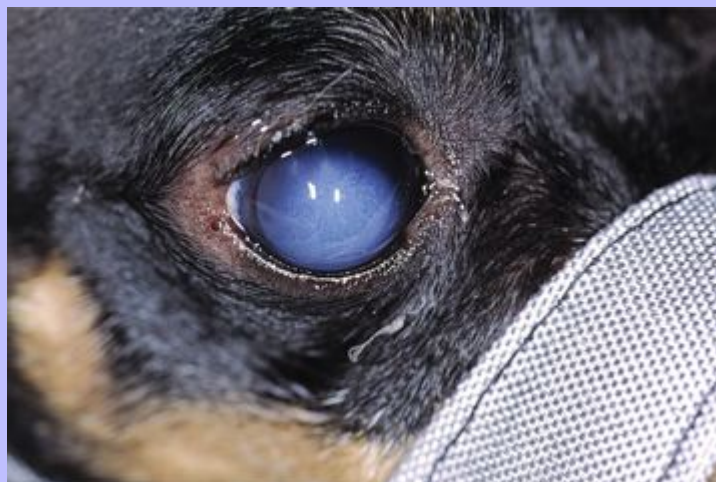

Color Atlas of Canine and Feline Ophthalmology

Figure 8-65 Anteriorly luxated lens. (Courtesy Dr. Robert Playter.)



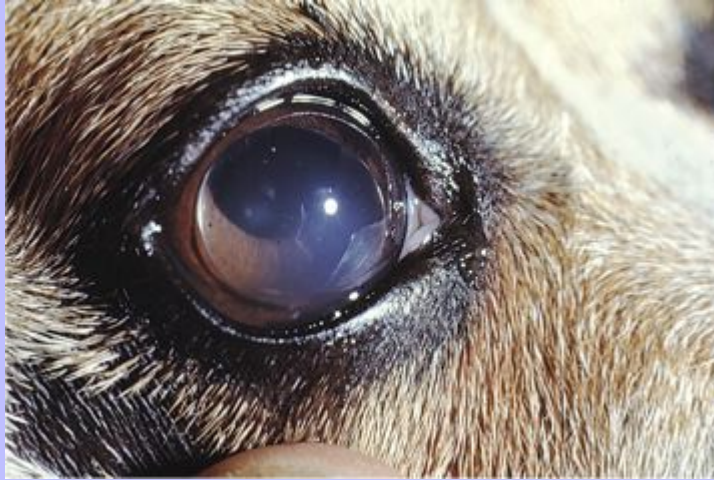

Figure 8-66 Anteriorly luxated, cataractous lens.



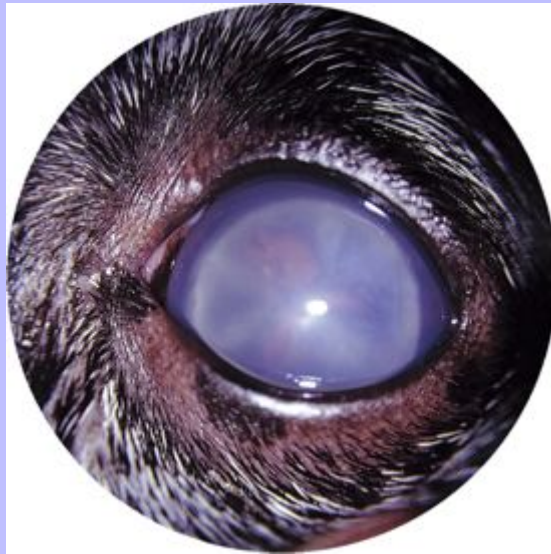

113

Figure 8-67 Anteriorly luxated, cataractous lens. “Red” eye is the result of glaucoma.

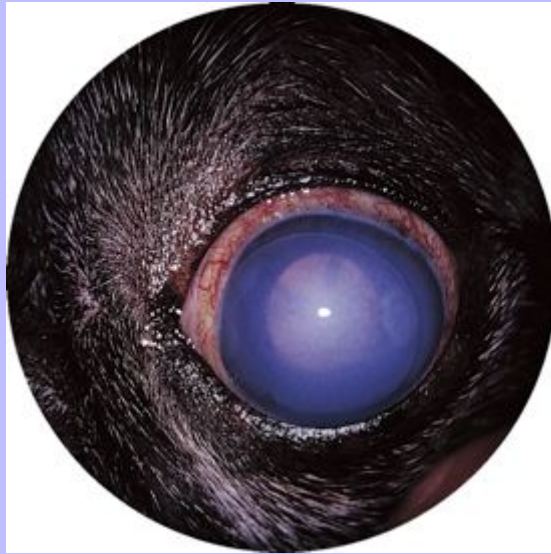

Figure 8-68 Anteriorly luxated lens with central corneal edema in a golden retriever.



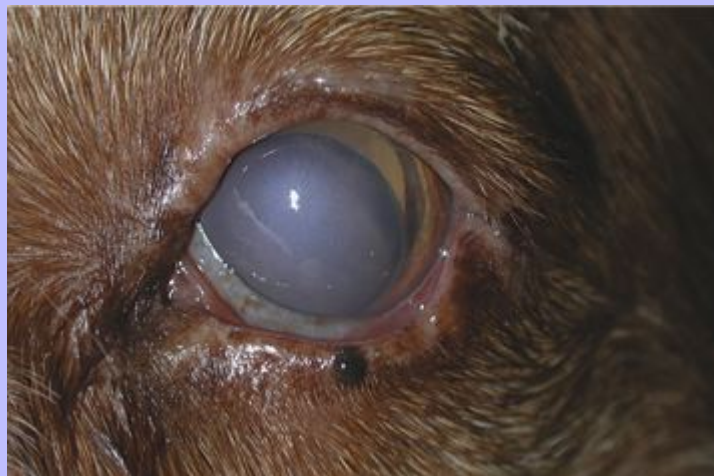

Color Atlas of Canine and Feline Ophthalmology

Figure 8-69 Lens luxation with secondary glaucoma in a mixed-breed dog.



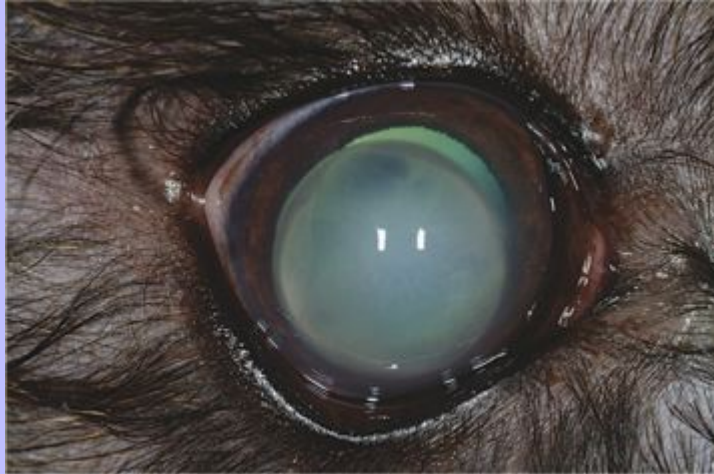

Figure 8-70 Anterior lens luxation and mild corneal edema occurring centrally in a dog.



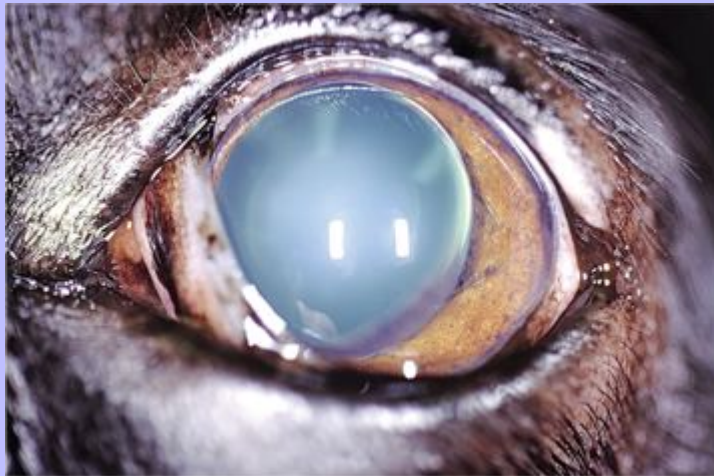

114

Figure 8-71 Anterior lens luxation in a 4-year-old fox terrier.

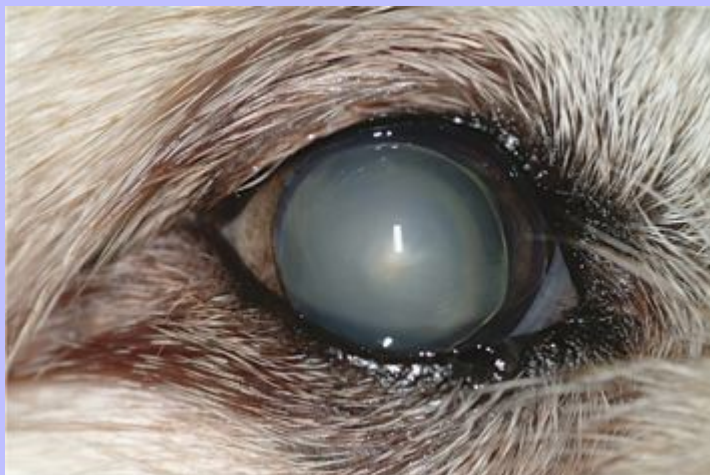

Figure 8-72 Posteriorly luxated lens in a shar-pei. Note the broken zonules on the lens equator.



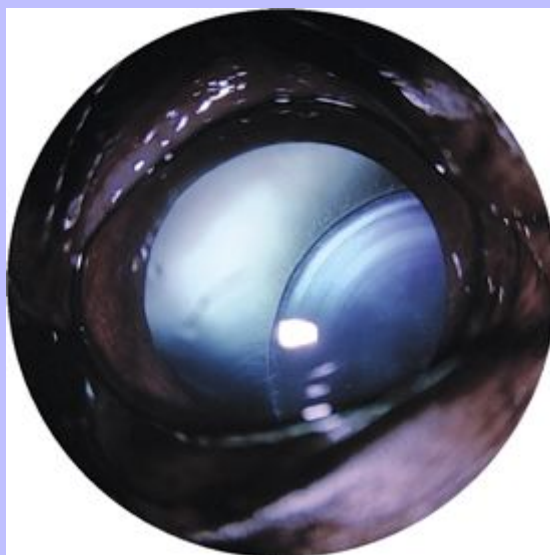

Color Atlas of Canine and Feline Ophthalmology

Figure 8-73 Posteriorly luxated lens visible just behind the pupil. The fundus is clearly visible without an indirect lens.

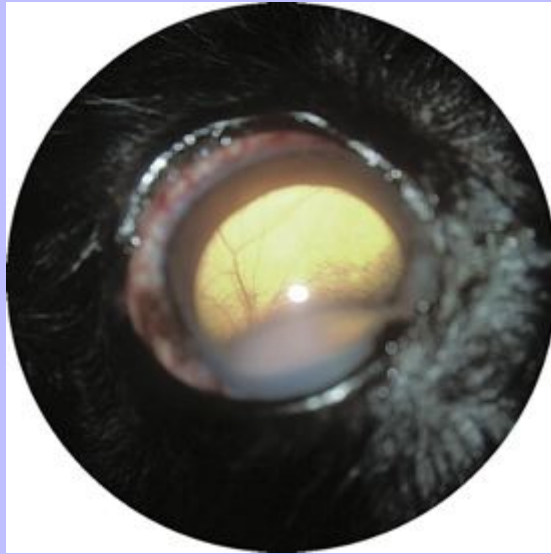

Figure 8-74 Posteriorly luxated lens; aphakic crescent is visible temporally. Aphakic crescent is the crescent-shaped space between the pupil margin and the lens equator.



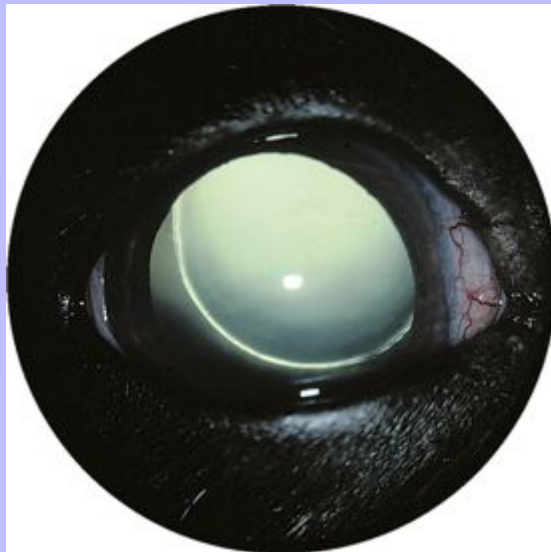

115

Figure 8-75 Posteriorly luxated lens; aphakic crescent is visible inferiorly. Secondary glaucoma is present.

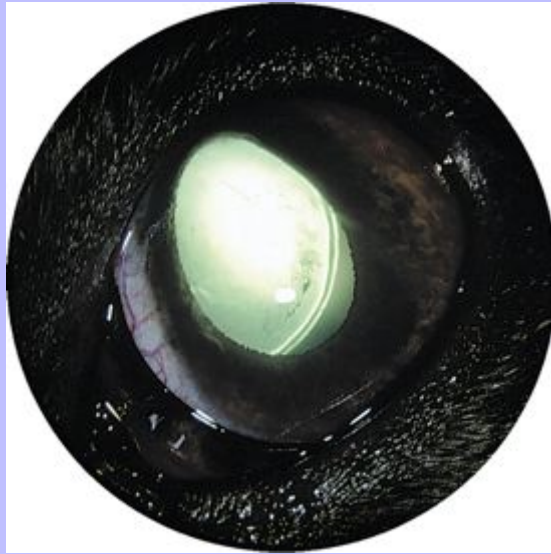

Figure 8-76 Posteriorly luxated lens with incipient cataracts.



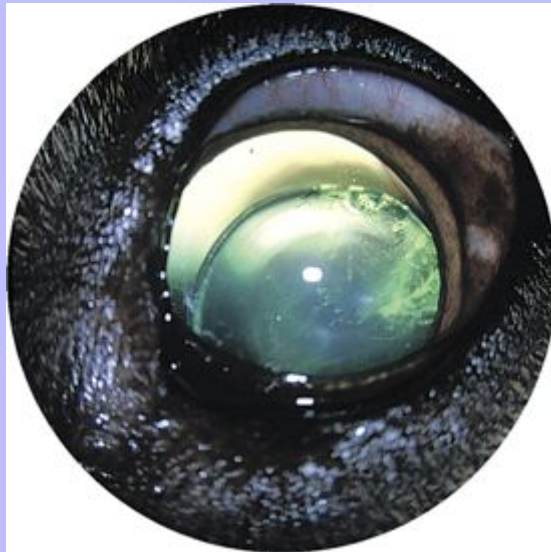

Color Atlas of Canine and Feline Ophthalmology

Figure 8-77 Cat with subluxated lens. The lens is displaced temporally.

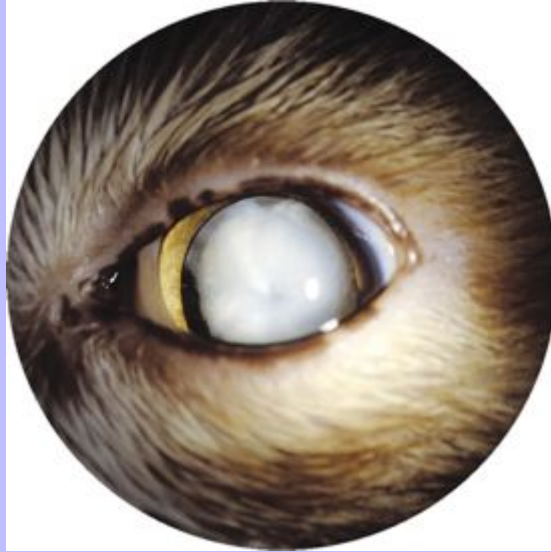

Figure 8-78 Anteriorly luxated lens with incipient cataracts in a cat.



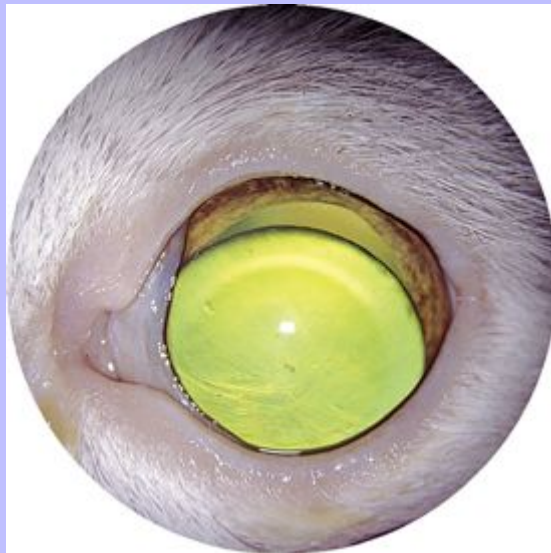

Color Atlas of Canine and Feline Ophthalmology

9 Chapter 9 Glaucoma

117

9.1 INTRODUCTION

Glaucoma, a disease that affects the optic nerve, is characterized by the death of ganglion cells and is associated with a pathologic elevation of the intraocular pressure. Little doubt exists that some of the clinical signs of the disease (e.g., corneal edema and posterior cupping of the optic nerve) are directly related to the increased pressure in the eye. The cause of the elevated pressure is poorly understood in many cases. A reduction of the outflow of aqueous humor from the eye in the face of continued secretion appears to be involved. It is presumed that the major obstruction to aqueous outflow from the eye is the result of either an anatomic or a physiologic abnormality in the outflow mechanism through the iridocorneal angle—the site of the bulk of the aqueous drainage in most mammalian species. Glaucoma can be a primary (and eventually bilateral) inherited disease (certainly the case in dogs), or it can develop secondarily to other ocular conditions in which the flow of aqueous in the eye is impeded or the outflow pathways are obstructed. Obstruction may occur if the lens is abnormally positioned (lens luxation) and when cells or inflammatory debris blocks the drainage angle (as is the case with uveitis, neoplasia, and hemorrhage). Many cases of glaucoma in cats are associated with uveitis. Glaucoma is often a painful, blinding disease in small animals. It is essential that the clinical features of glaucoma are recognized, because therapy for other causes of a red, painful eye may be contraindicated in patients with glaucoma. Only in cases in which the diagnosis is made and treatment started early does any hope exist that the disease may be controlled even remotely for any length of time.

117

Figure 9-1 Normal iridocorneal angle in a dog.

118



Color Atlas of Canine and Feline Ophthalmology

Figure 9-2 Normal iridocorneal angle in a dog.

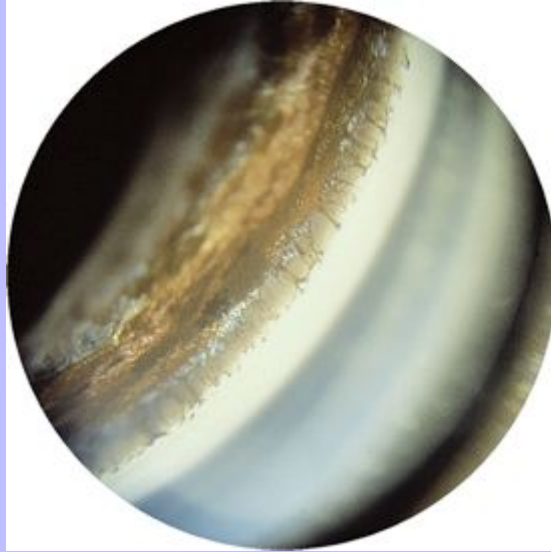

Figure 9-3 Normal iridocorneal angle in a dog.

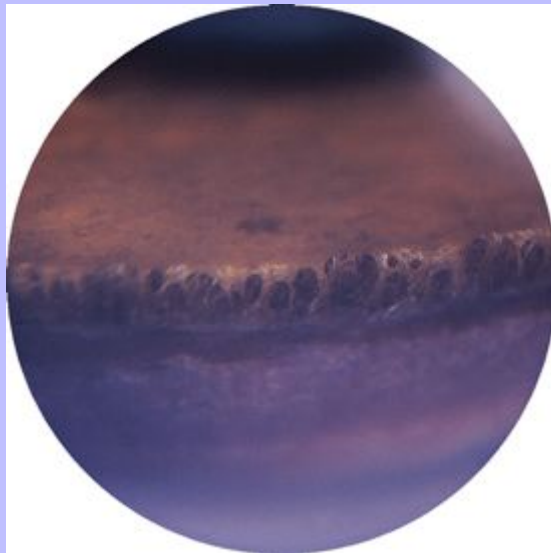

Figure 9-4 Normal iridocorneal angle in a dog.



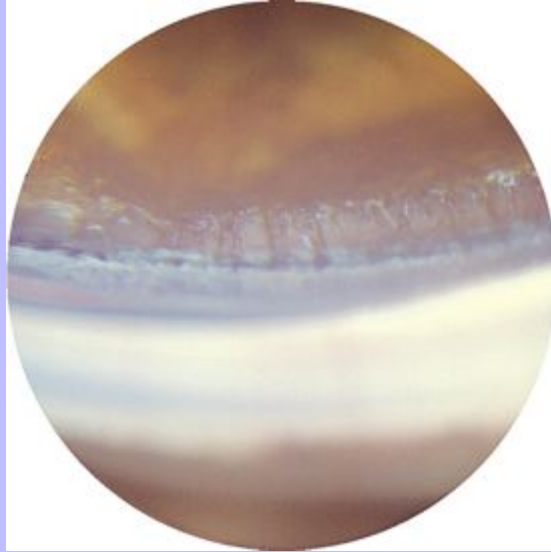

118

Figure 9-5 Normal iridocorneal angle in a dog.



119

Figure 9-6 Closed iridocorneal angle.

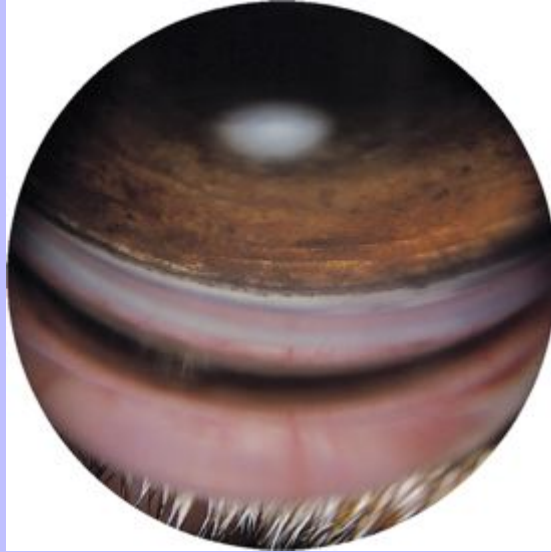

Figure 9-7 Primary open-angle glaucoma in a beagle. The iridocorneal angle is open.



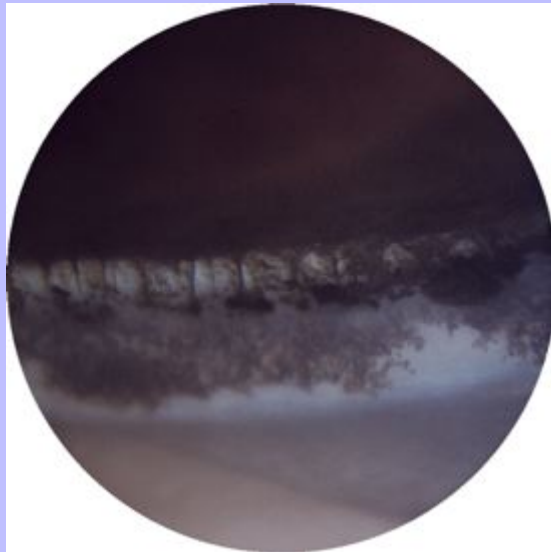

Color Atlas of Canine and Feline Ophthalmology

Figure 9-8 Cat with diffuse iris melanoma. A highly pigmented iridocorneal angle is present.



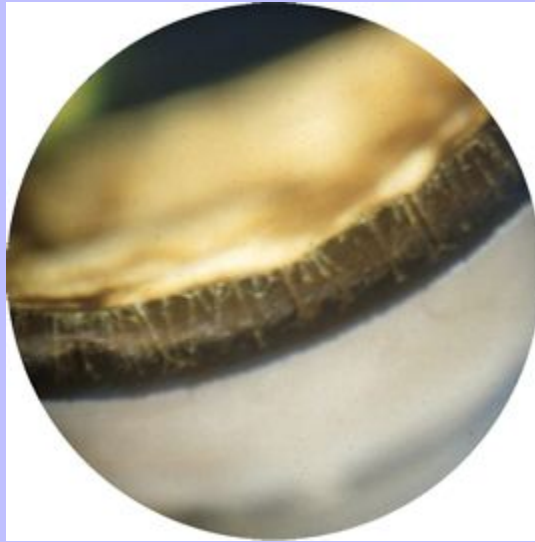

119

Figure 9-9 Beagle with primary open-angle glaucoma. “Red eye,” corneal edema, and dilated pupil are present.



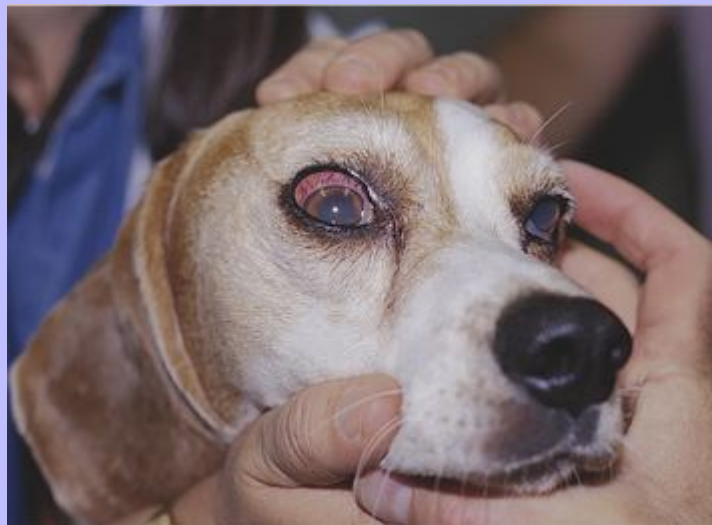

120

Color Atlas of Canine and Feline Ophthalmology

Figure 9-10 Glaucoma in a dog. “Red eye,” corneal edema, and dilated pupil are present.

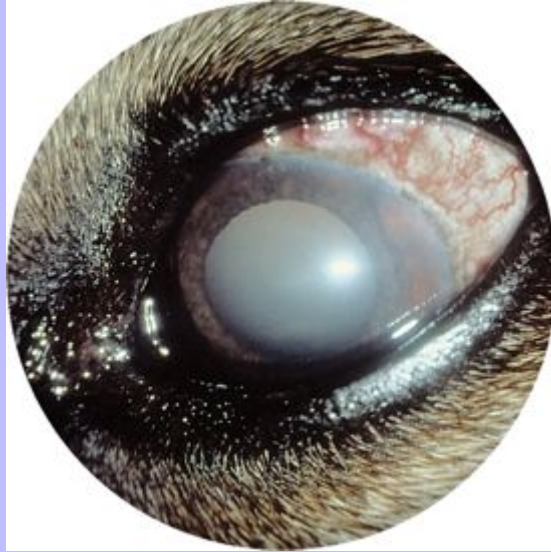

Figure 9-11 American cocker spaniel with fairly acute closed-angle glaucoma. “Red eye,” corneal edema, peripheral corneal neovascularization, and dilated pupil are present.



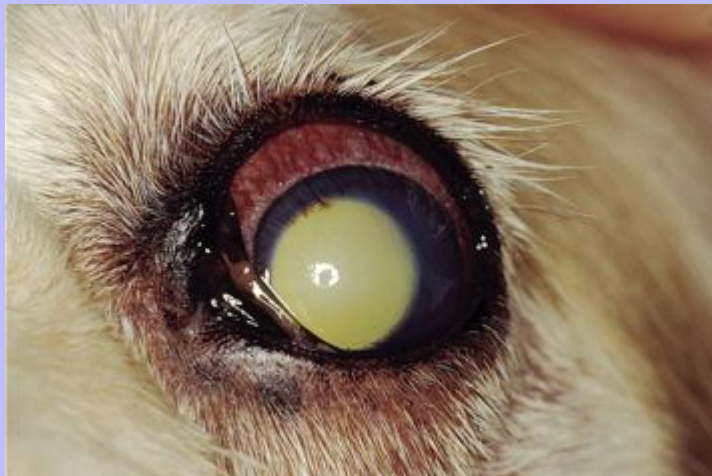

Color Atlas of Canine and Feline Ophthalmology

Figure 9-12 Acute glaucoma in a dog. “Red eye,” mild corneal edema, and dilated pupil are present.



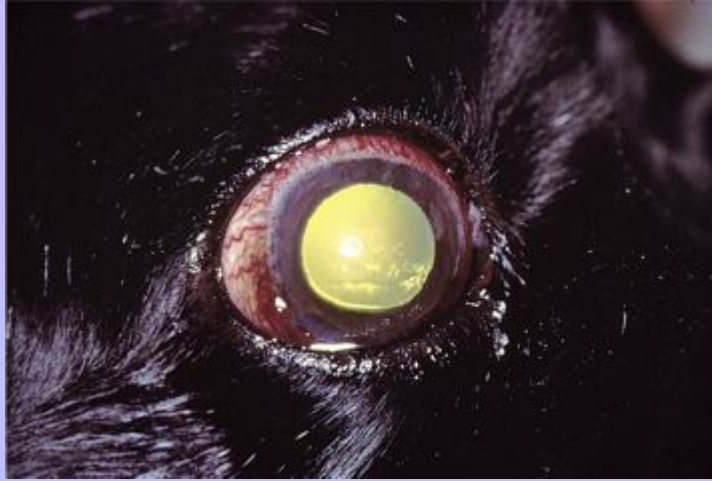

120

Figure 9-13 Corneal edema resulting from glaucoma in a dog. The intraocular pressure was 60 mm Hg.



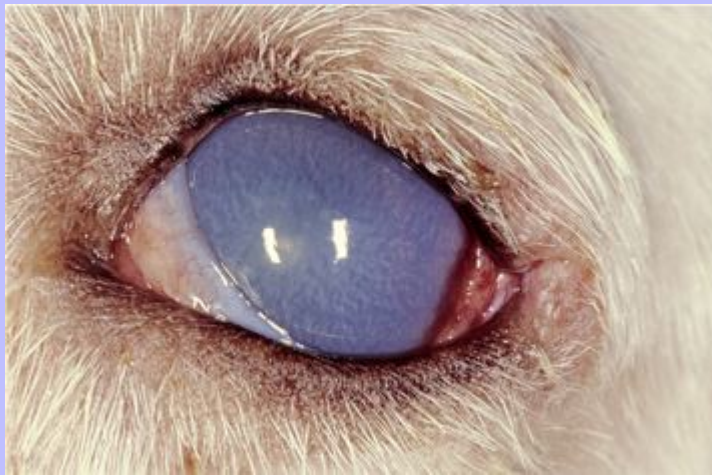

121

Color Atlas of Canine and Feline Ophthalmology

Figure 9-14 “Red eye,” corneal neovascularization, and edema in a dog with glaucoma.

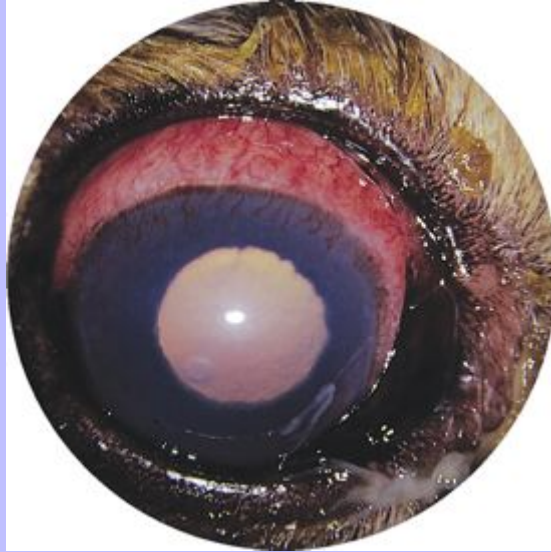

Figure 9-15 Acute glaucoma in an American cocker spaniel. Note the injected conjunctival vessels, corneal edema, and dilated pupil.



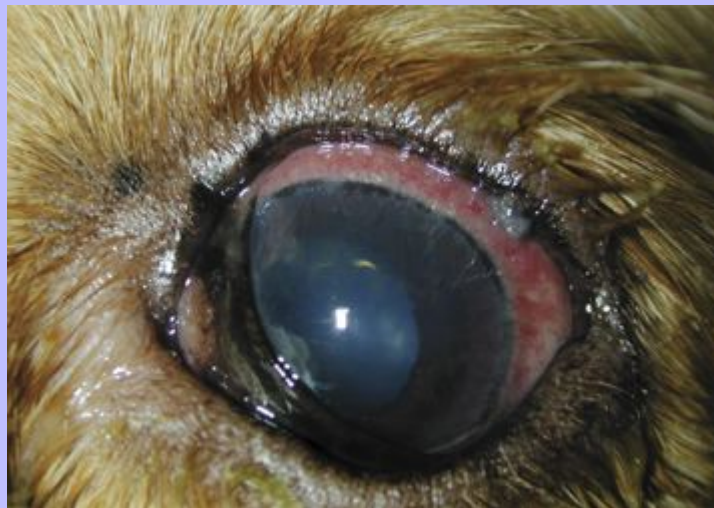

Color Atlas of Canine and Feline Ophthalmology

Figure 9-16 Basset hound 48 hours after implantation of an Ahmed valve for glaucoma. Corneal edema and vascularization are present. A strand of fibrin extends to the end of the valve tubing in the anterior chamber.



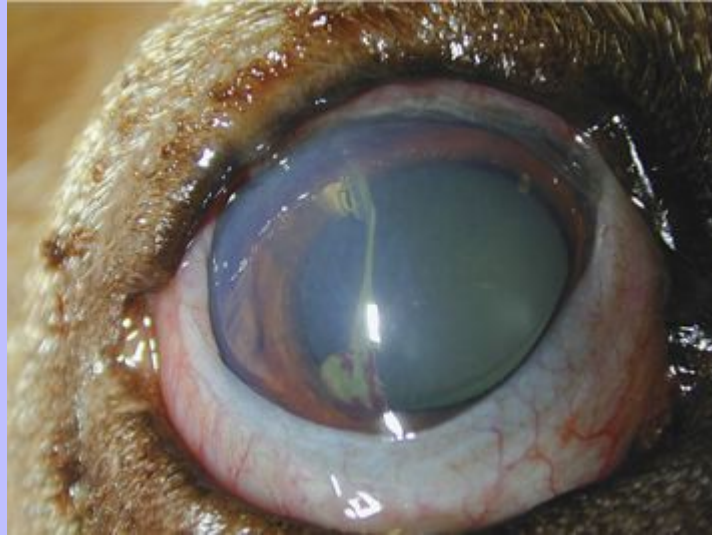

121

Figure 9-17 Australian shepherd with chronic glaucoma secondary to traumatic uveitis. The right eye is buphthalmic, with corneal edema and vascularization. Buphthalmos in the right eye is accentuated by congenital microphthalmos in the left eye.

122



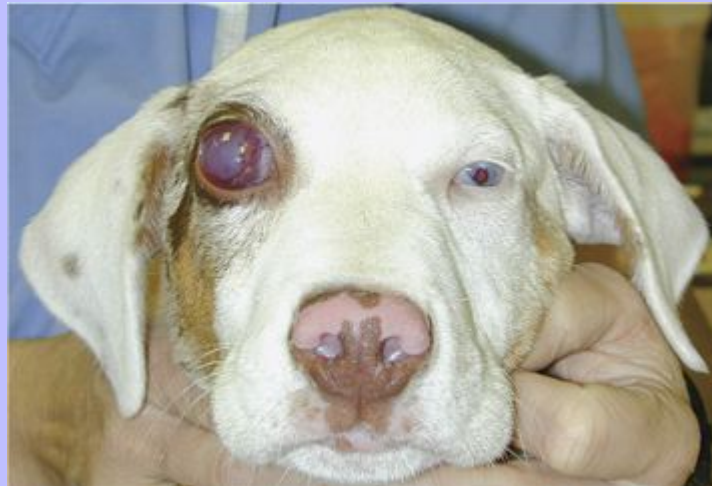

Color Atlas of Canine and Feline Ophthalmology

Figure 9-18 Chronic glaucoma in a dog, with buphthalmos, injected conjunctival and scleral vessels, mild corneal edema, dilated pupil, and a posteriorly luxated lens with an aphakic crescent superiorly.

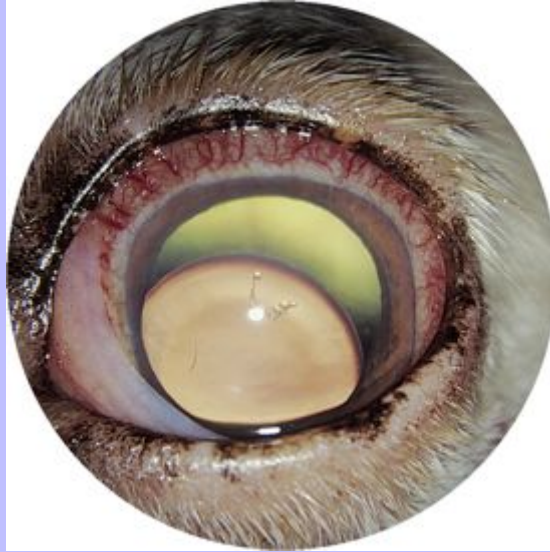

Figure 9-19 Basset hound with chronic glaucoma, buphthalmos, “red eye,” corneal edema, dilated pupil, and tears in Descemet's membrane.



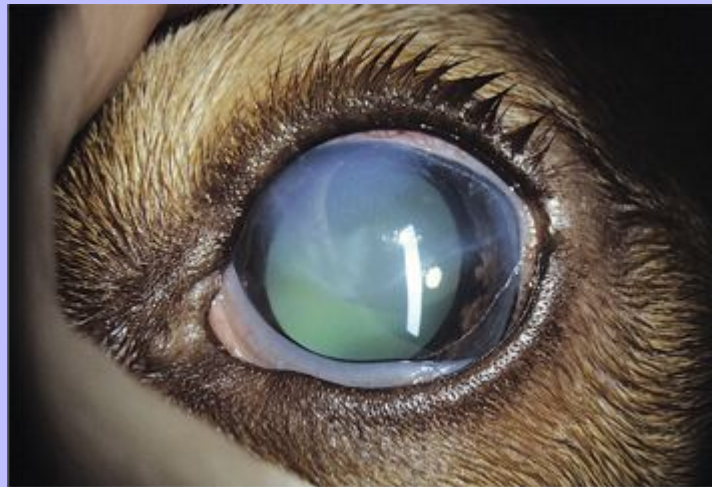

Color Atlas of Canine and Feline Ophthalmology

Figure 9-20 Weimaraner with chronic glaucoma in the left eye secondary to bilateral uveitis from *Rickettsia rickettsii* infection. Buphthalmia is present in the left eye, with corneal edema.



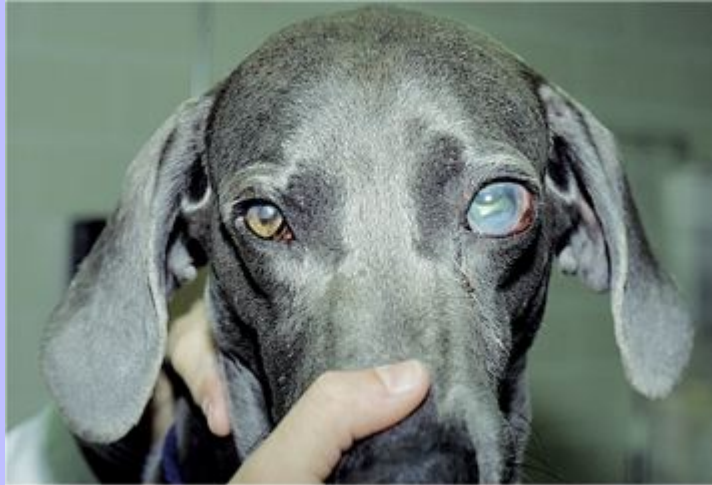

122

Figure 9-21 Ocular pigment depositions and glaucoma in a Cairn terrier. There is pigment in the sclera and at the limbus, and corneal edema.

123

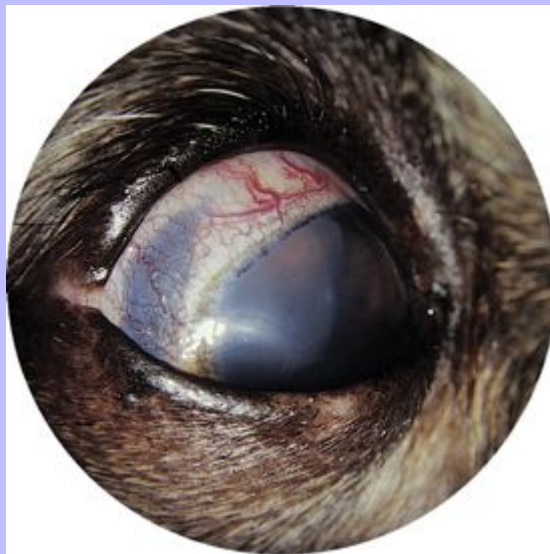

Color Atlas of Canine and Feline Ophthalmology

Figure 9-22 Glaucoma with buphthalmos and secondary lens subluxation in a basset hound. A ventral aphakic crescent is seen.

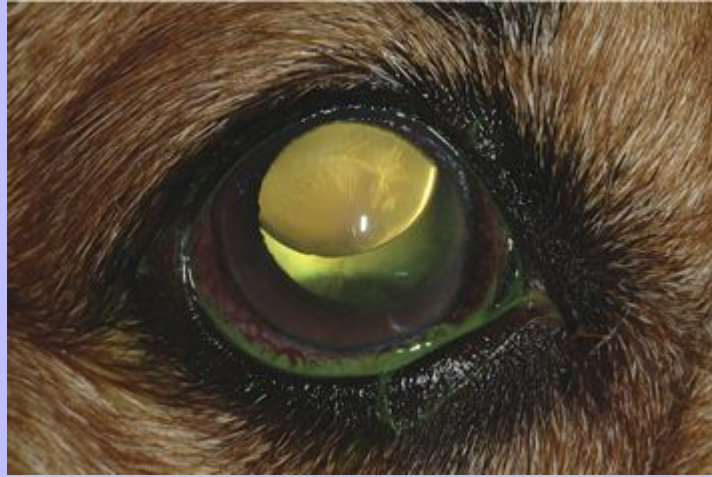

Figure 9-23 Shetland sheepdog with glaucoma, buphthalmos and exposure keratitis secondary to multiple myeloma with ocular involvement.



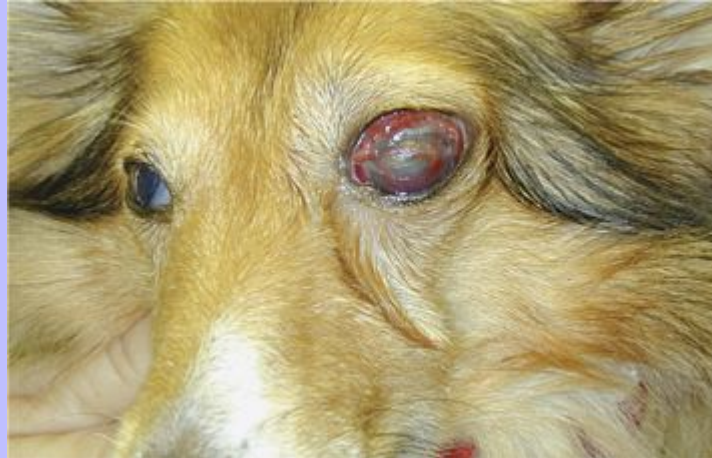

Color Atlas of Canine and Feline Ophthalmology

Figure 9-24 Dog with chronic glaucoma, buphthalmos, “red eye,” corneal edema, corneal neovascularization, tears in Descemet's membrane, and dilated pupil.



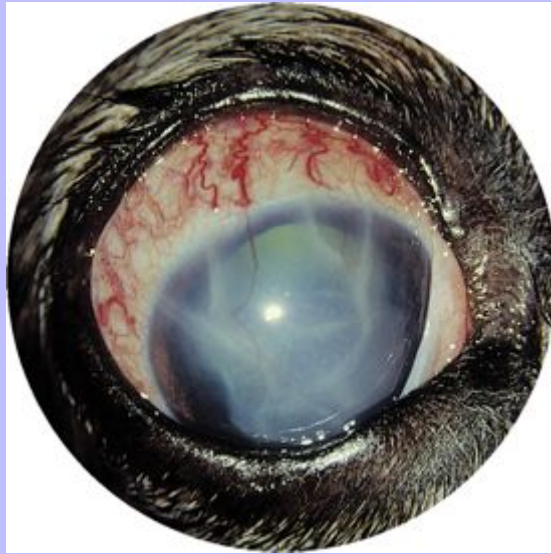

123

Figure 9-25 Bilateral uveitis with secondary glaucoma in the right eye with buphthalmos and corneal exposure.



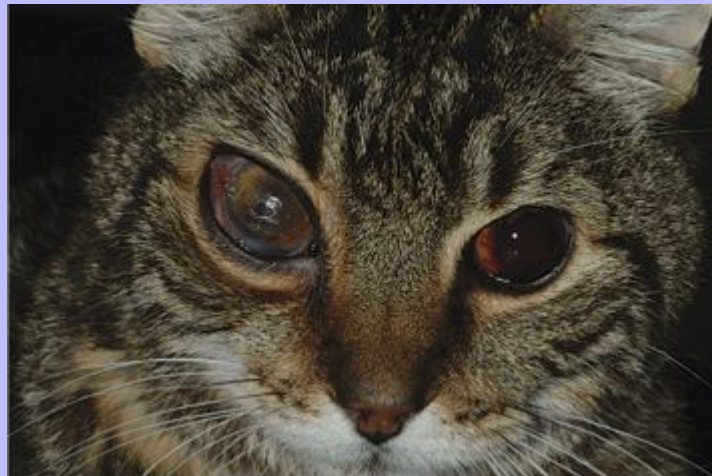

124

Color Atlas of Canine and Feline Ophthalmology

Figure 9-26 Siamese cross-breed with chronic bilateral low-grade uveitis and glaucoma in the left eye. The left pupil is dilated and nonresponsive. Keratic precipitates appear as a faint opacity in the inferonasal portion of the right cornea.



Figure 9-27 Cat with bilateral glaucoma, buphthalmos, and exposure keratitis and drying resulting from the buphthalmos.



Color Atlas of Canine and Feline Ophthalmology

Figure 9-28 Cat with bilateral glaucoma, buphthalmos, dilated pupils, and posteriorly subluxated lenses.



124

Figure 9-29 Acute optic nerve and peripapillary edema in a dog immediately after emergency treatment for acute glaucoma.



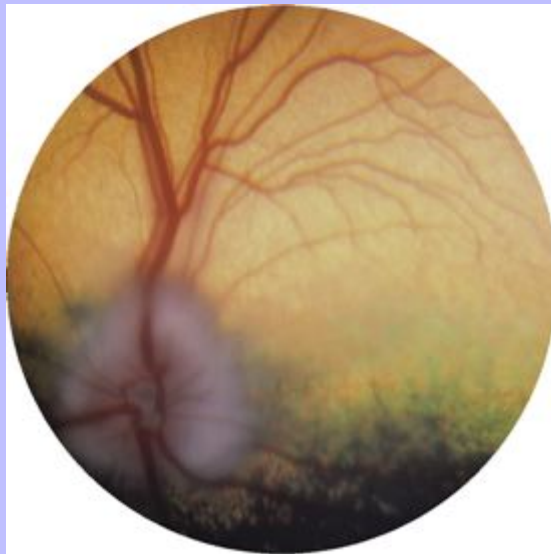

125

Color Atlas of Canine and Feline Ophthalmology

Figure 9-30 Optic nerve and retinal atrophy in a dog with chronic glaucoma.

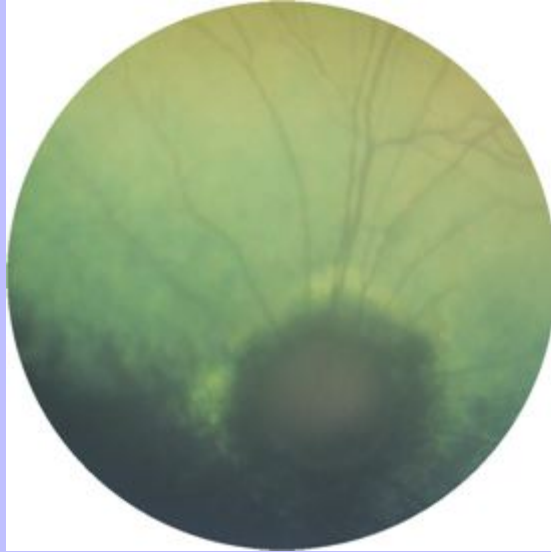

Figure 9-31 Optic nerve cupping and atrophy in a dog with glaucoma. Note the areas of retinal edema in the temporal (left) retina.

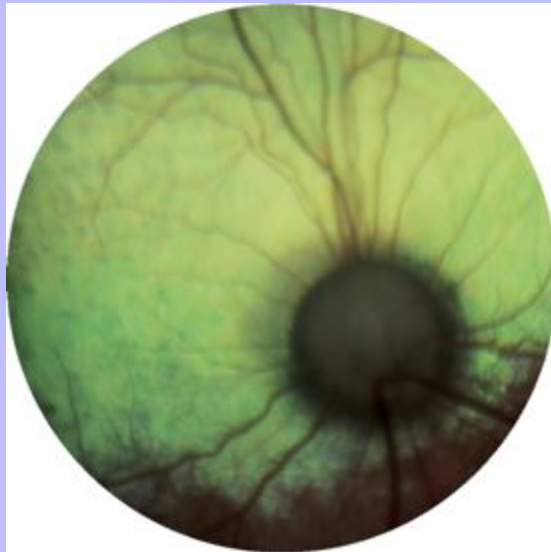

Figure 9-32 Advanced optic nerve cupping and retinal atrophy in a dog with Vogt-Koyanagi-Harada syndrome and secondary glaucoma. Note the loss of all retinal blood vessels.

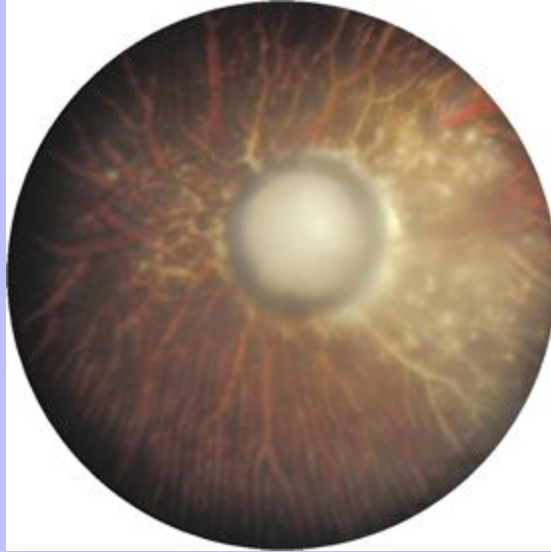

10 Chapter 10 Vitreous

10.1 INTRODUCTION

The vitreous is a gel composed of collagen fibrils, mucopolysaccharides, and water (98%). It is normally optically transparent. It maintains the shape of the eye and aids in keeping the retina opposed to the underlying layers. Pathologically it may be affected by changes associated with aging (asteroid hyalosis); liquefaction (syneresis), which often accompanies inflammation of the uvea and retina; degeneration; and the deposition of various chemical and cellular infiltrates (inflammatory and neoplastic cells), blood, or cholesterol (synchysis scintillans).

Figure 10-1 Persistent hyaloid remnant in an Old English sheepdog. The hyaloid artery supplies blood to the developing eye in utero. Around the time of birth, it normally atrophies and disappears. The hyaloid remnant in this figure remains attached axially to the posterior lens capsule. It is not patent. (Courtesy Dr. E. Dan Wolf.)



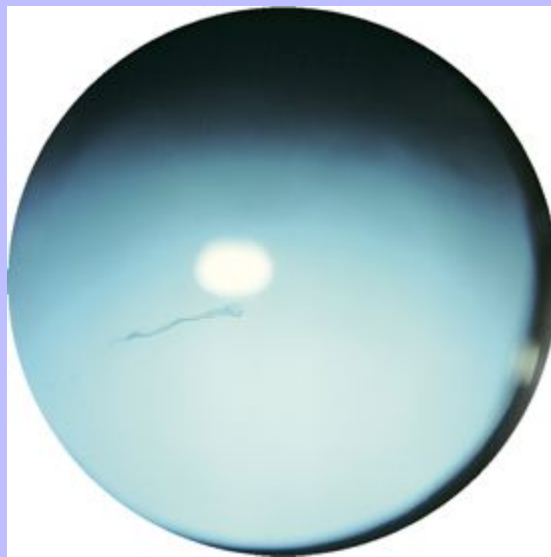

Color Atlas of Canine and Feline Ophthalmology

Figure 10-2 Persistent hyperplastic tunica vasculosa lentis (PHTVL) and persistent hyperplastic primary vitreous (PHPV) in a young Doberman pinscher. This is a hereditary, congenital lesion, shown in this figure as vessels on the posterior lens capsule. More severe lesions can cause blindness.



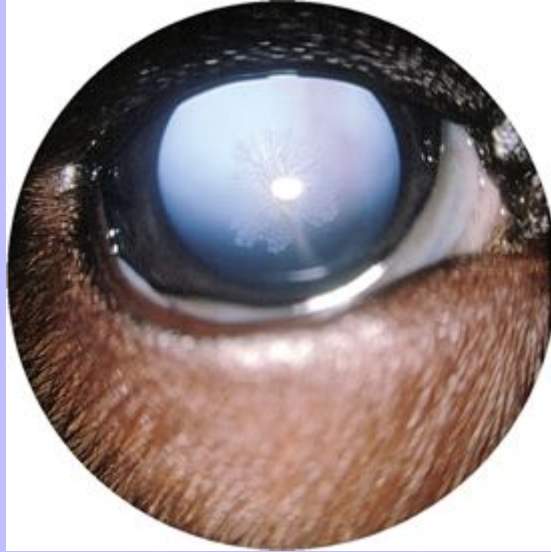

126

Figure 10-3 PHTVL and PHPV in a dog with blood vessels over the posterior lens capsule. A posterior capsular opacity is seen above the flash reflection.

127

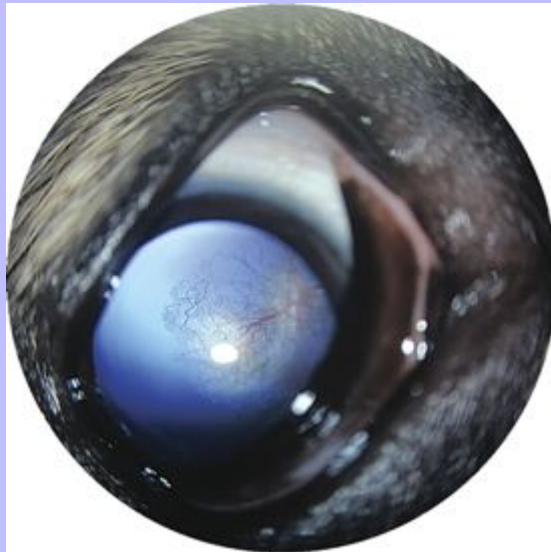

Color Atlas of Canine and Feline Ophthalmology

Figure 10-4 Cataract, PHTVL, and PHPV in a pointer. Intralenticular hemorrhage is seen inferiorly.

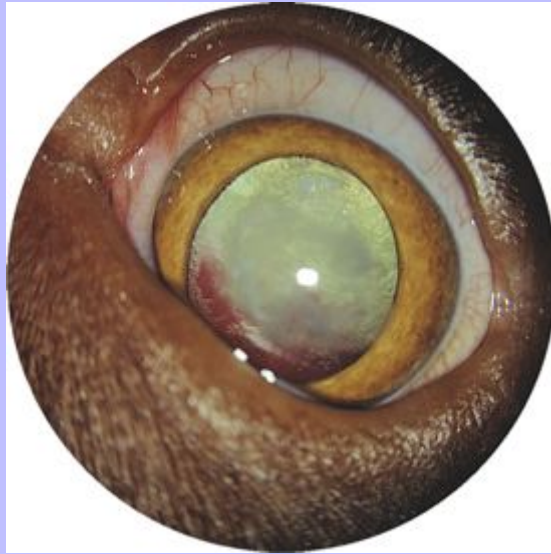

Figure 10-5 Asteroid hyalosis in a golden retriever.



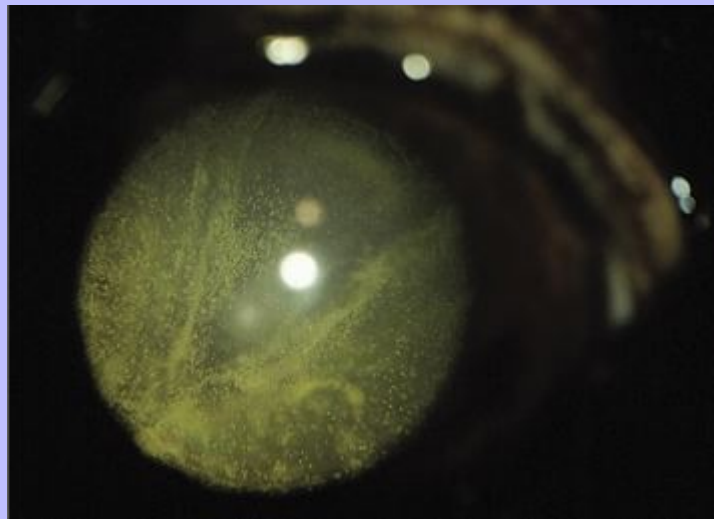

Color Atlas of Canine and Feline Ophthalmology

Figure 10-6 Asteroid hyalosis in the opened eye of an aged dog. Asteroid hyalosis is characterized by small refractile opacities in the vitreous. These lipid-laden opacities are usually seen in older dogs, can be unilateral or bilateral, and rarely cause visual problems.



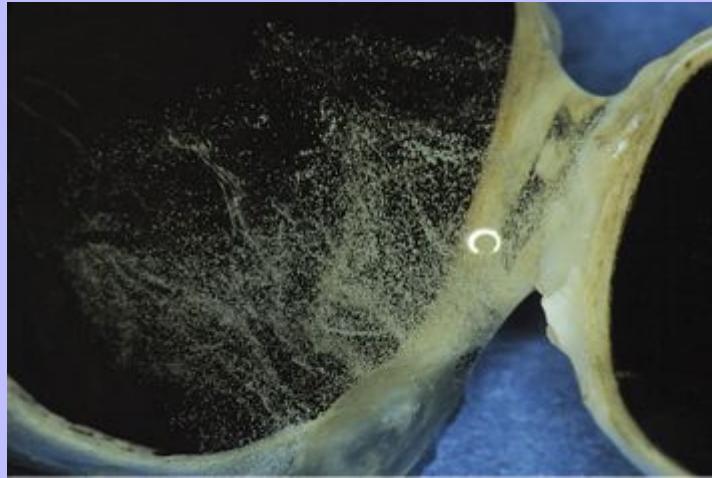

127

Figure 10-7 Hyphema and vitreal hemorrhage. Causes of bleeding in the eye include systemic clotting disorders, vasculitis, intraocular tumor, and retinal detachment.



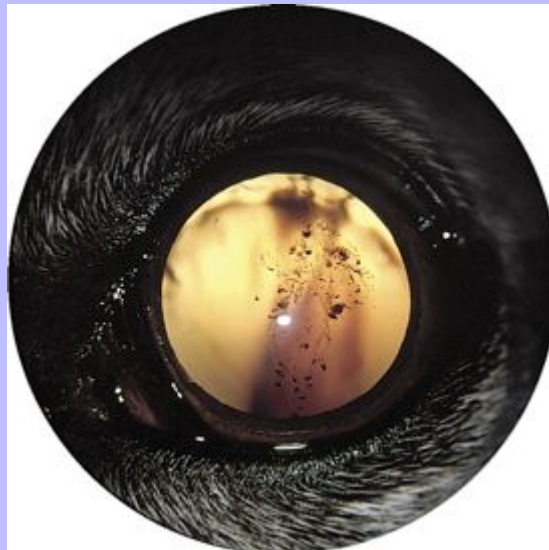

128

Color Atlas of Canine and Feline Ophthalmology

11 Chapter 11 Retina, Choroid, Sclera

129

11.1 INTRODUCTION

The retina is a multicellular layer 100 to 250µm thick that lines the posterior segment of the eye. It is sandwiched between the vitreous and retinal pigment epithelium (RPE) and choroid, from which its outer layers receive nutrition. The normal retina is almost transparent; the cellular arrangement is such that light can pass through the retina with limited impediment to reach the photoreceptors (rods and cones) that absorb light and convert it into electrochemical energy. The photoreceptors are adjacent to the RPE. Some light is absorbed by the retinal layers, however, which becomes evident when the retina undergoes degeneration and becomes thinner. In dogs and cats some of the light incident on the retina is absorbed as it passes through the photoreceptor layer. The light then hits the tapetum cellulosum in the choroid, which acts as a mirror and reflects the light back via the retina, where more is absorbed to maximize the light-gathering power of the eye. For this to be possible, little light must be absorbed in the intervening RPE cell layer, and it is for this reason that the RPE is largely nonpigmented over the area of the tapetal fundus. The tapetal fundus occupies the upper hemisphere of the fundus. The nontapetal fundus occupies the lower hemisphere of the posterior segment and also surrounds the periphery of the tapetal fundus superiorly, nasally, and temporally.

The layered structure of the retina, RPE, choroid, and sclera can be reduced to a schematic to illustrate how in various areas of the normal fundus the ophthalmoscopic view appears as it does. The appearance of and variations in the fundus owe much to the pigmentation in the eye as a whole, which can vary considerably among species and individual animals or even between the two eyes of an animal.

11.2 NORMAL FUNDUS IN DOGS

11.2.1 Normal Tapetum in Dogs

When a dog's tapetal fundus is viewed ophthalmoscopically, retinal vessels are superimposed on the highly colored tapetum. The only visible components of the retina are the blood vessels. The RPE in this region is nonpigmented to allow light to reach and be reflected by the tapetum. Therefore, the RPE layer is not visible either. The tapetum is visible as the aggregate of numerous tapetal cells that overlap one another to make a layer of variable thickness, depending on the location in the posterior segment, and varies between eyes according to the amount of pigment in the eye because the tapetum consists of modified pigment cells. The tapetum may be gray, violet, blue, green, yellow, or reddish orange. The surface area of the posterior segment covered by the tapetum also may vary, tending to occupy a larger area in larger dog breeds (and including the optic nerve in the tapetal area) and a smaller area (usually more on the temporal area of the fundus) in small breeds. Some dogs have no tapetum at all. The border of the tapetal and nontapetal fundus may be sharply defined (usually more likely in short-coated breeds) or irregular with interlocking of tapetal and nontapetal regions (in longer-coated animals). Dogs of same breeds often have the same tapetal appearance and often color.

129

130

Because the tapetum acts as a mirror to reflect light for a second pass through the retina, the underlying choroid and sclera in the tapetal area of the fundus are not usually visible (at least if the tapetum is well developed).

Color Atlas of Canine and Feline Ophthalmology

Figure 11-1 This schematic shows a cross-section through a normally pigmented tapetal area of the fundus. The vitreous is not shown but would be above the retina in this figure. RPE overlying the tapetum is not pigmented. Black dots in the choroid represent melanin, because the choroid in these animals is pigmented, although this cannot be seen ophthalmoscopically. The viewer looks down on these layers from above.

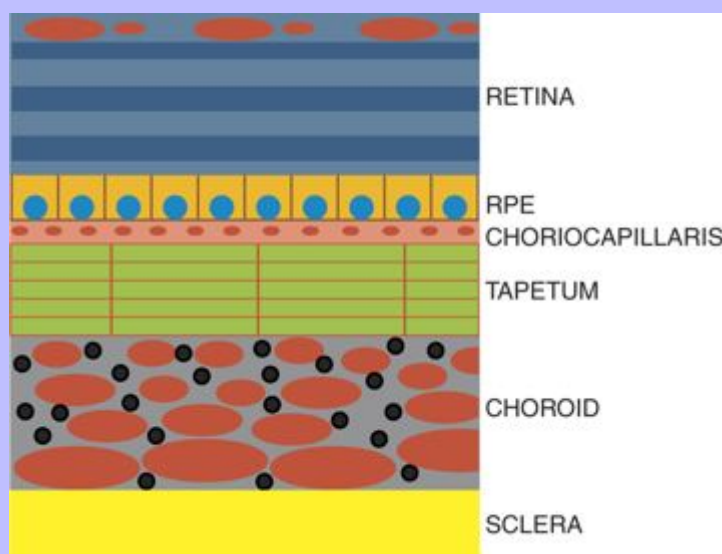

Figure 11-2 Normal retina. Some myelination of the optic disc is visible.

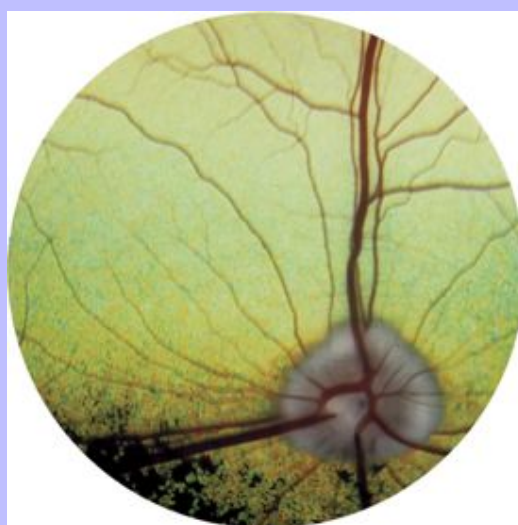

Figure 11-3 Normal retina with a speckled tapetum, the result of variable thickness of the tapetal cell layer.

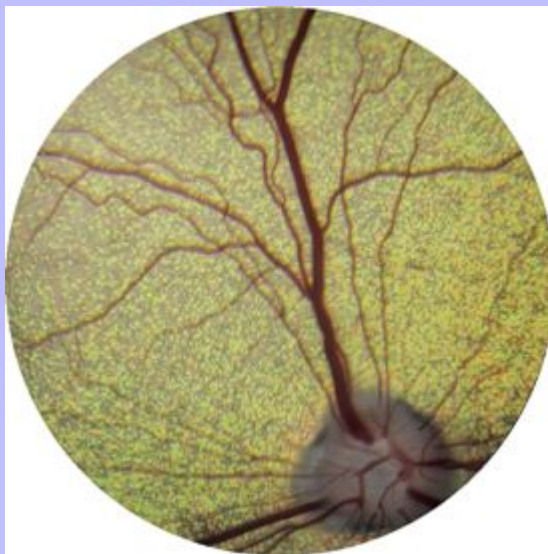

Figure 11-4 Normal retina in a springer spaniel. The tapetum is orange.



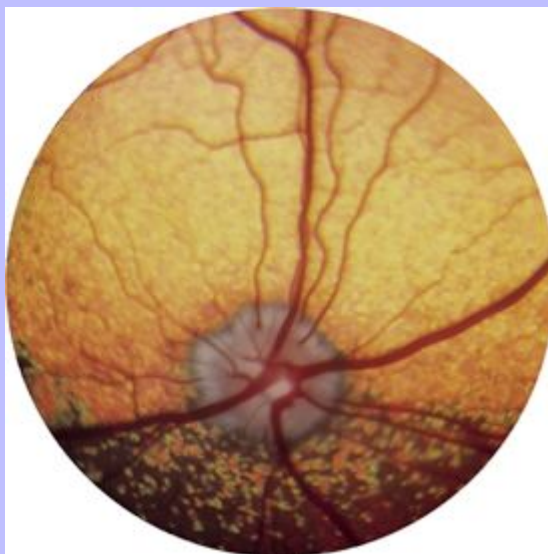

Color Atlas of Canine and Feline Ophthalmology

Figure 11-5 Normal retina. The tapetum is speckled.

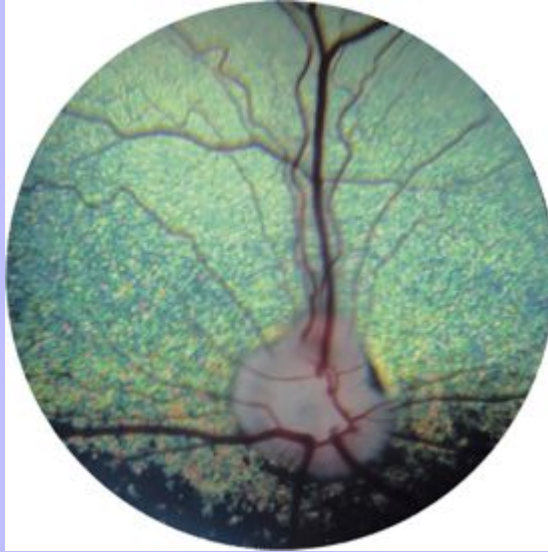

Figure 11-6 Normal retina in a black Labrador retriever. Typical tapetum in many canine breeds.



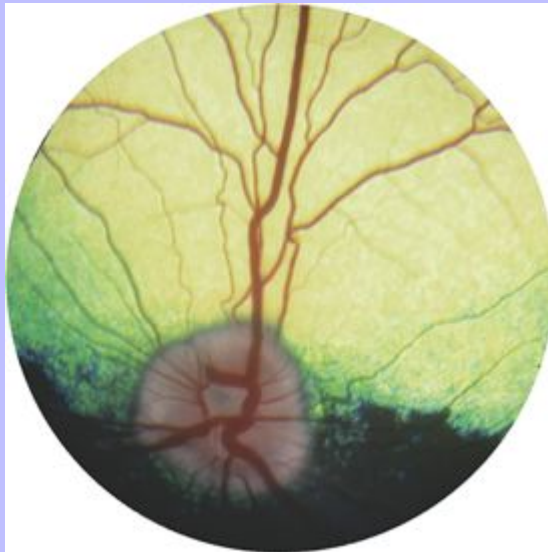

131

Figure 11-7 Normal fundus in a German shorthaired pointer with a large amount of optic nerve myelination.

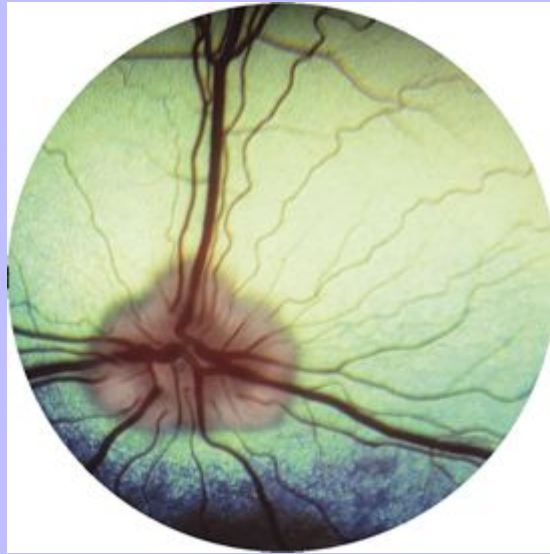

Figure 11-8 Normal retina with a yellow-orange tapetum in a golden retriever.



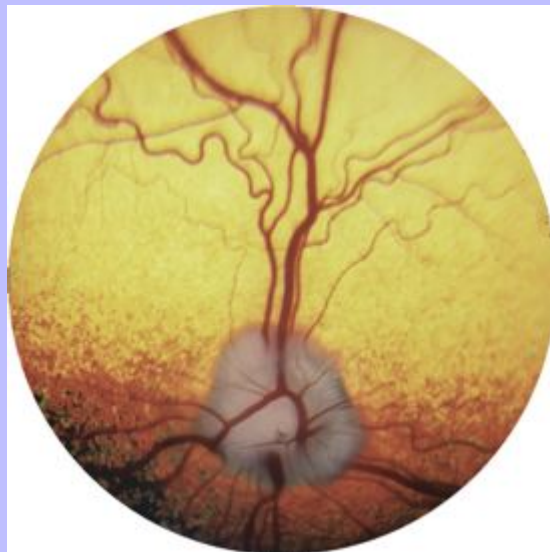

Color Atlas of Canine and Feline Ophthalmology

Figure 11-9 Normal retina with a yellow-red tapetum and a well-myelinated disc.

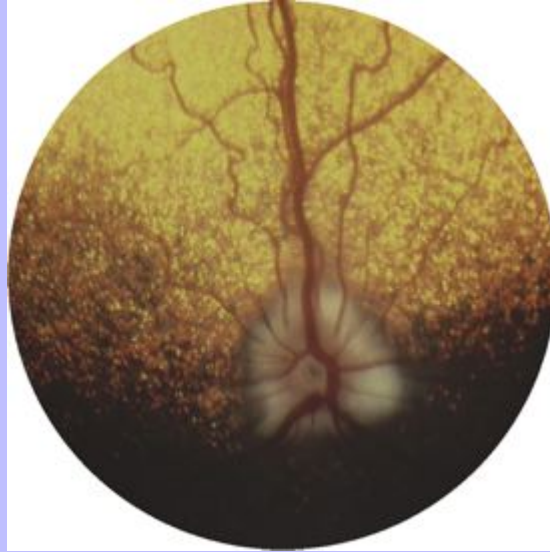

Figure 11-10 Normal retina. The dark areas around the disc are areas where the tapetum ends before the optic disc begins; choroidal pigment is visible here (sometimes called *conus*).

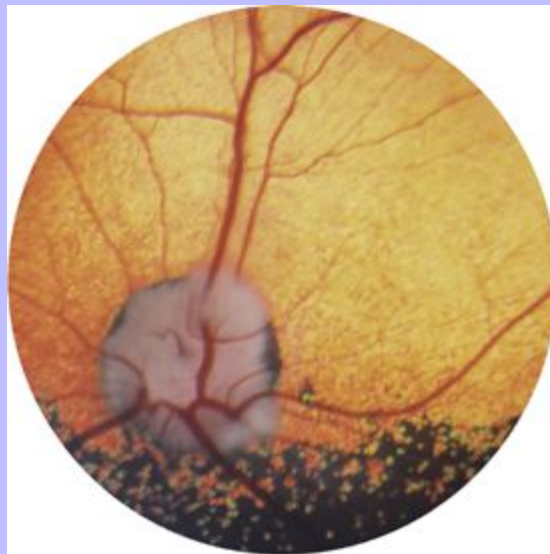

132

Figure 11-11 Normal retina with odd myelination of the optic disc. The dark areas around the disc are areas where the tapetum ends before the optic disc begins; choroidal pigment (conus) is visible here.



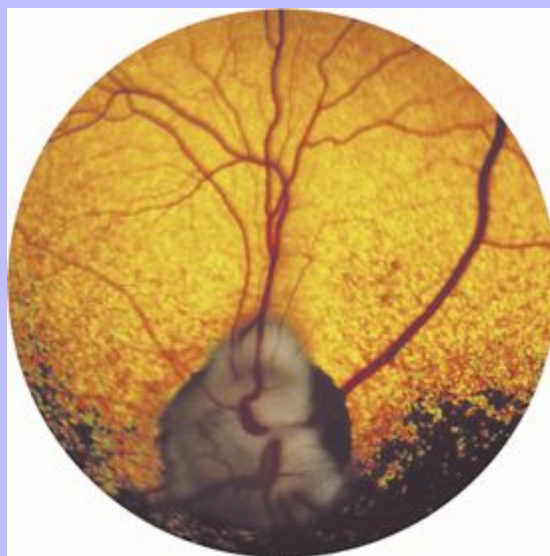

Figure 11-12 Normal retina. Tapetal and nontapetal junction is feathered (scalloped); the disc is circular, because little extension of myelination is present along the axons in the retina around the disc.



Color Atlas of Canine and Feline Ophthalmology

Figure 11-13 Normal retina. Extension of myelin out from the disc is limited, and a small pigmented conus surrounds the disc.

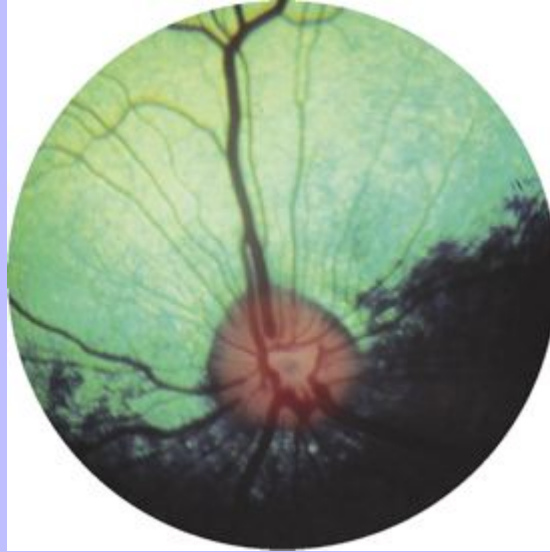

Figure 11-14 Normal retina. A physiologic cup is visible in the center of the optic nerve. The circular outline of the optic nerve can be seen inside the myelinated area of the nerve head. The neurons at the edge of the nerve are losing myelin (hence the gray tint to the nerve).



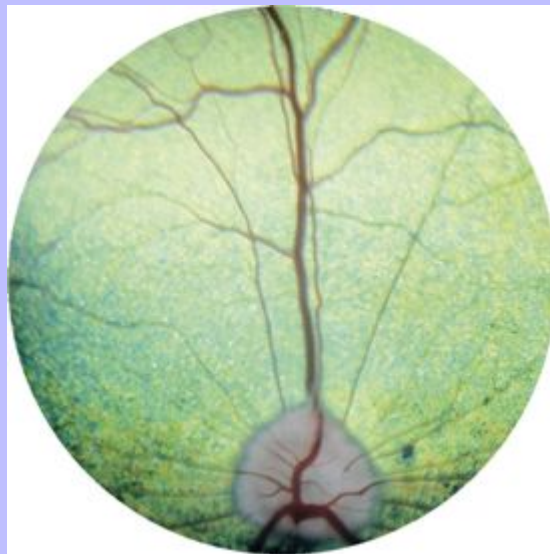

133

Figure 11-15 Normal retina. Variable color is present in the tapetum. Note the variable filling of the vessels on the disc. Arterioles tend to be more tortuous than the retinal veins.



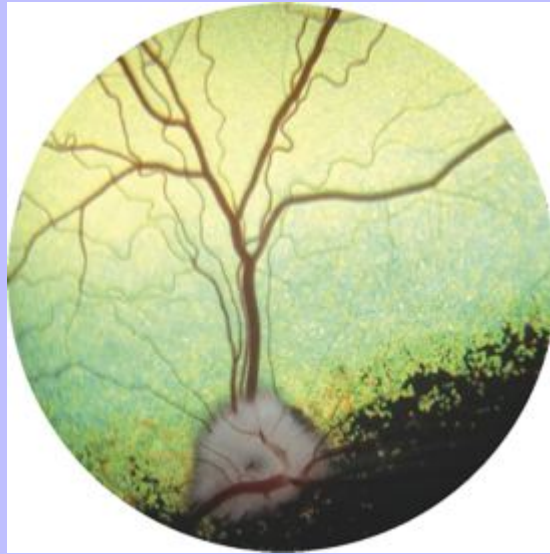

Figure 11-16 Normal retina. The arterioles are tortuous but still within normal limits.



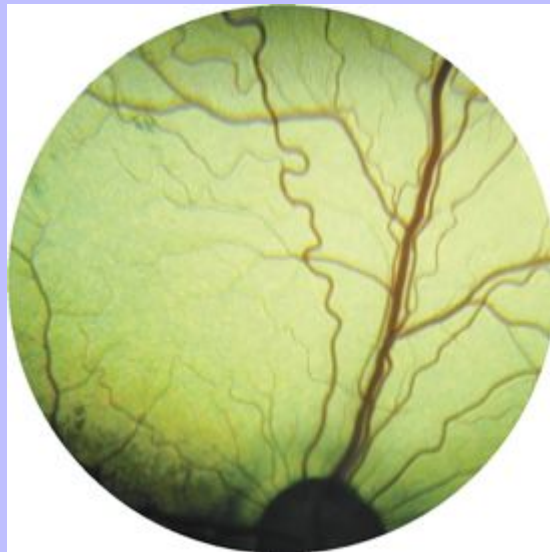

Color Atlas of Canine and Feline Ophthalmology

Figure 11-17 Normal retina. End-on capillaries (regularly spaced dark spots) can be seen in parts of the tapetum (similar to stars of Winslow in the horse).



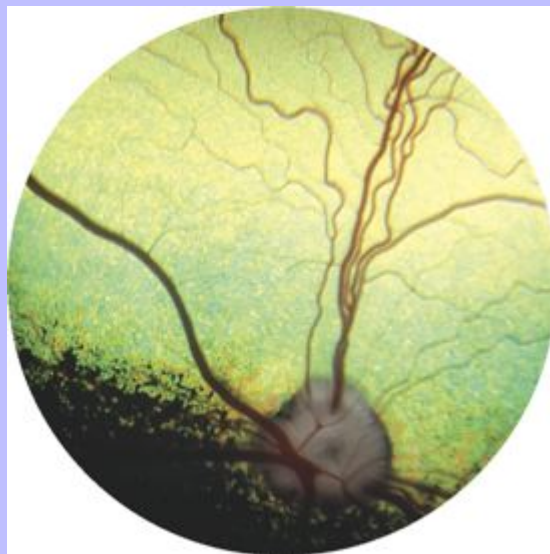

Figure 11-18 Normal retina. The vessels over the optic nerve are prominent; the arterioles are tortuous but normal.



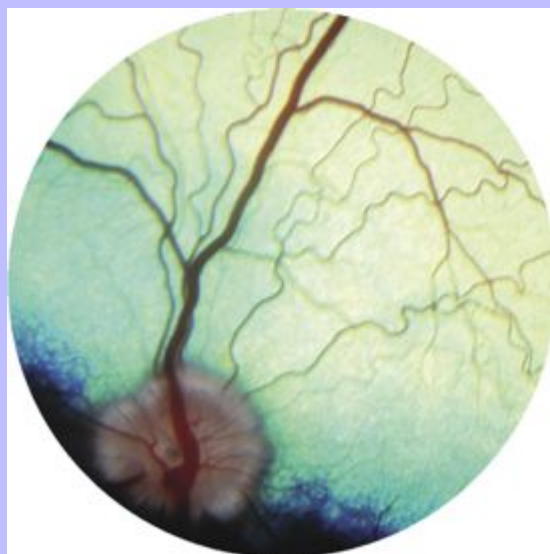

134

Figure 11-19 Normal canine retina with poor myelination in the optic nerve. A pigmented conus is present around the nerve. The arrangement of both arterioles and veins arising toward the edge of the nerve is more typical of the feline fundus. In dogs the veins usually arise more centrally on the optic nerve.

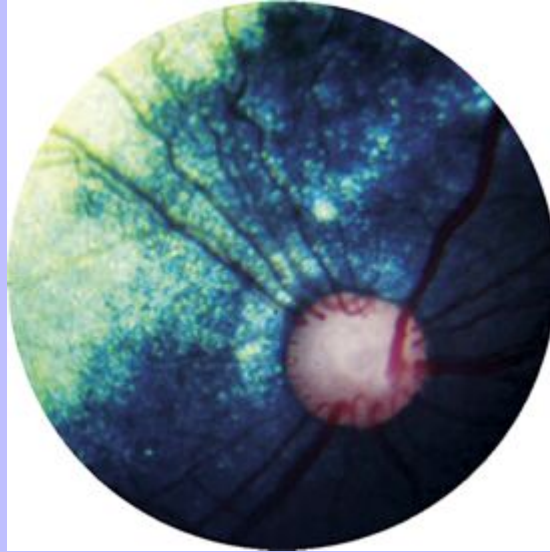

Figure 11-20 Normal retina. Pigment varies at the tapetal-nontapetal junction; pigment is present in the tapetum.



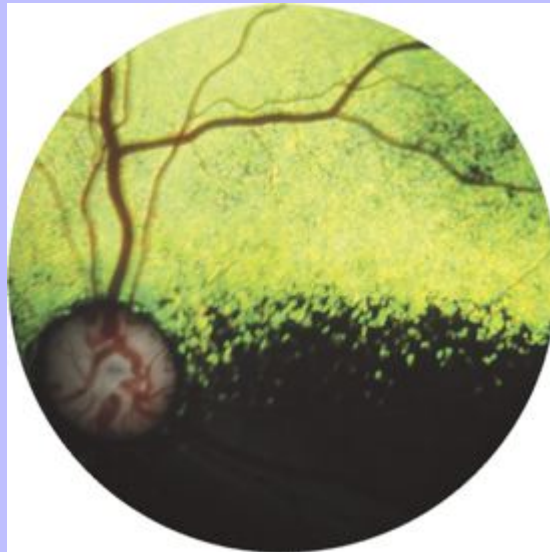

Color Atlas of Canine and Feline Ophthalmology

Figure 11-21 Normal retina. A pigmented conus is present around the optic disc; the blue-green speckling throughout the tapetum is the result of variable thickness of the tapetal cell layer.

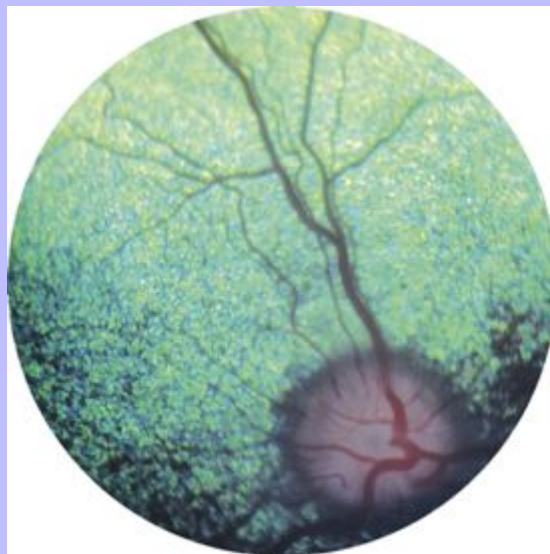

Figure 11-22 Peripheral tapetum in a normal dog. The radiating dark lines appear to correspond to underlying choroidal blood vessels. This should be differentiated from thinning of the peripheral retina in dogs with degenerative retinopathies (e.g., progressive retinal atrophy [PRA]).

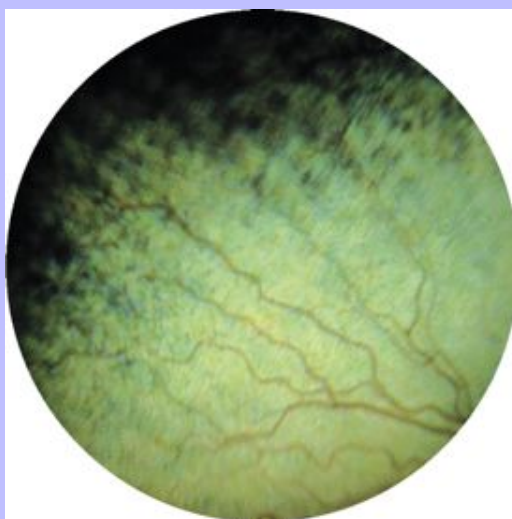

Figure 11-23 Normal weimaraner. The tapetal reflex through the pupil is white.



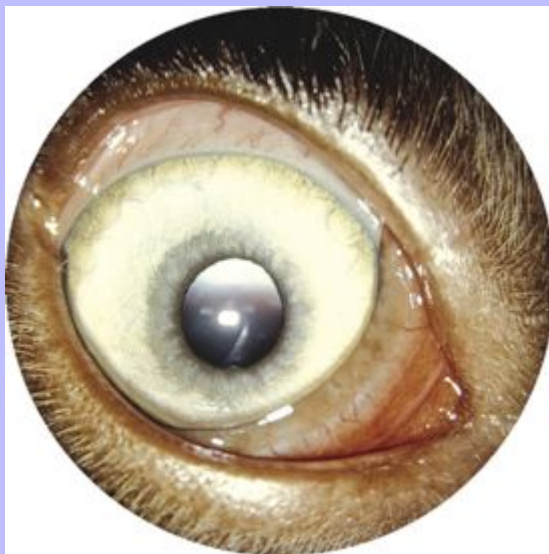

Figure 11-24 Normal retina in an Australian shepherd with a light-colored tapetum.

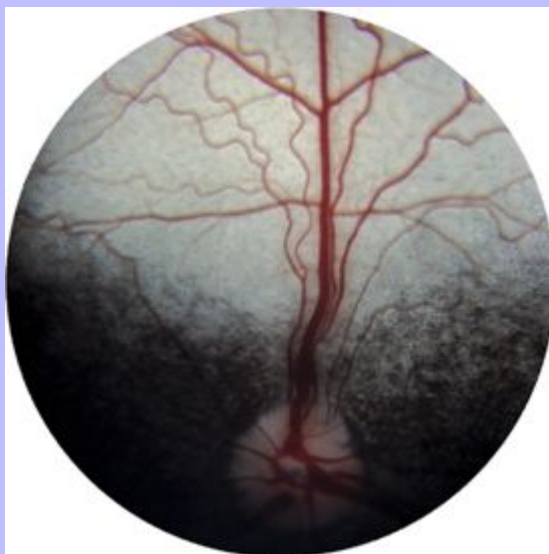

Figure 11-25 Normal retina with a gray tapetal color.

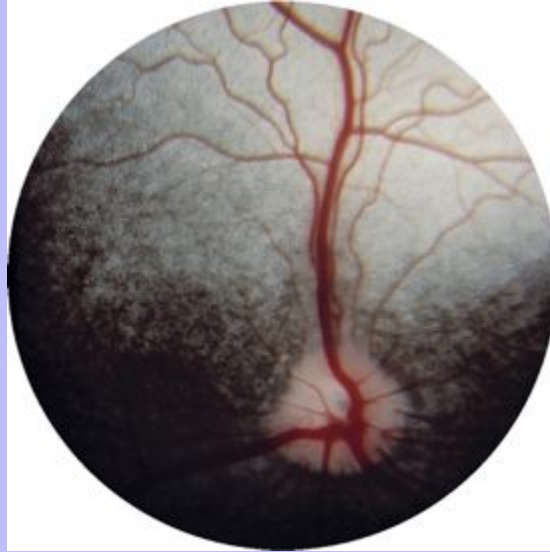

Figure 11-26 Normal retina. The tapetum is white with dark spots, which are the end-on view of capillaries passing through the tapetum from the deeper choroidal vessels to reach the choriocapillaris layer beneath the RPE. The nontapetum is subalbinotic.



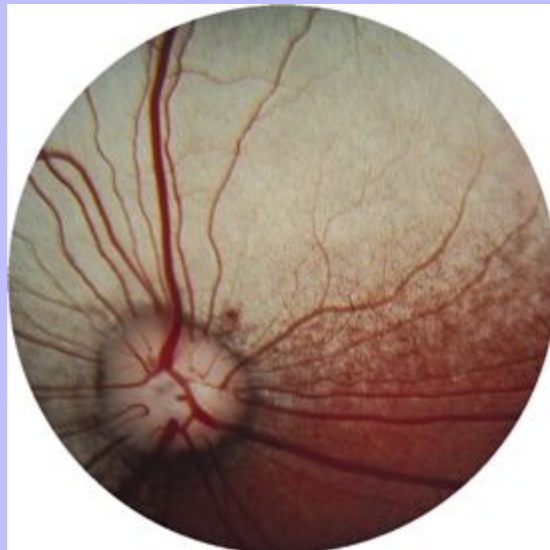

136

Figure 11-27 Juvenile fundus. In a very young dog the tapetum is a gray to lilac color, which changes to mature tapetal color during the first 3 months of life.

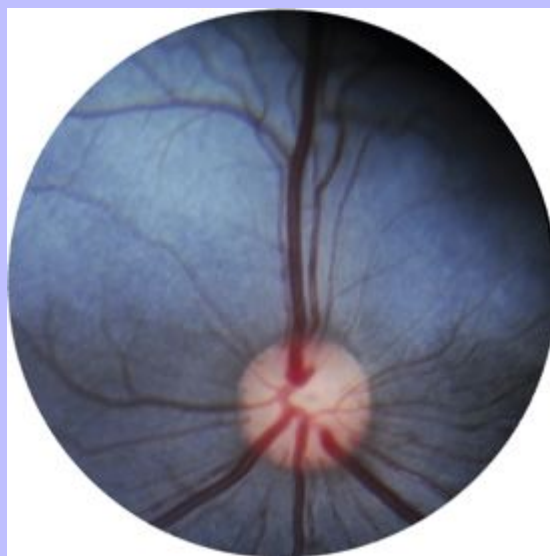

Figure 11-28 Normal retina in a young dog; the tapetum is starting to take on its adult color.



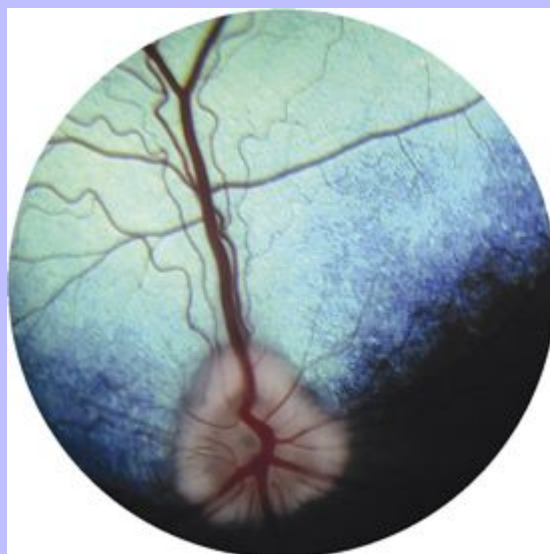

Color Atlas of Canine and Feline Ophthalmology

Figure 11-29 Normal basset hound puppy at ages **A**, 4, **B**, 8, **C**, 13, and **D**, 18 weeks. A change in tapetal color occurs with the change in age.





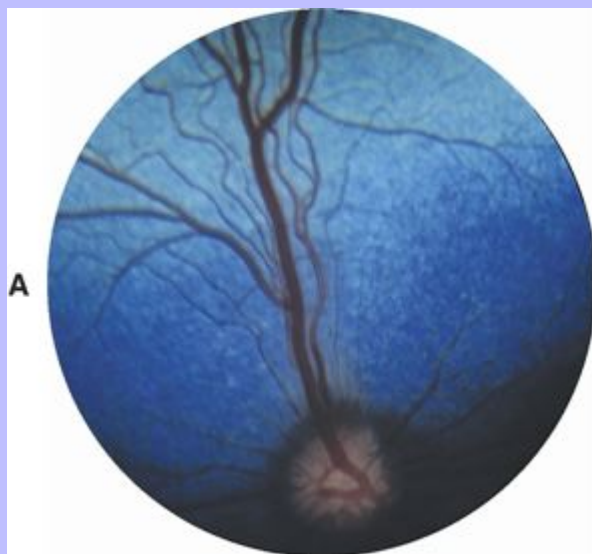

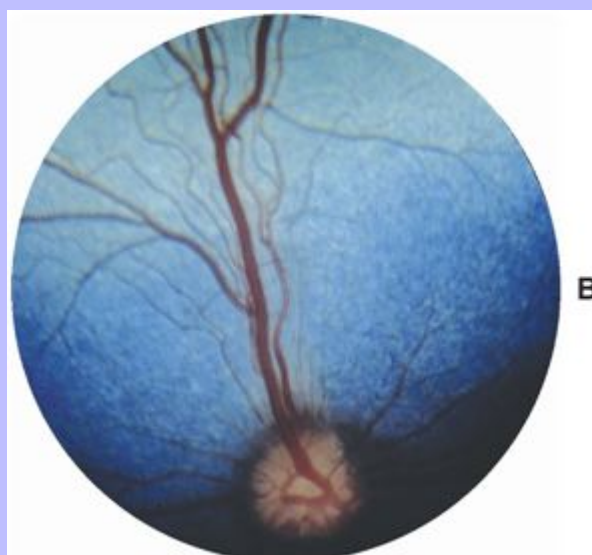

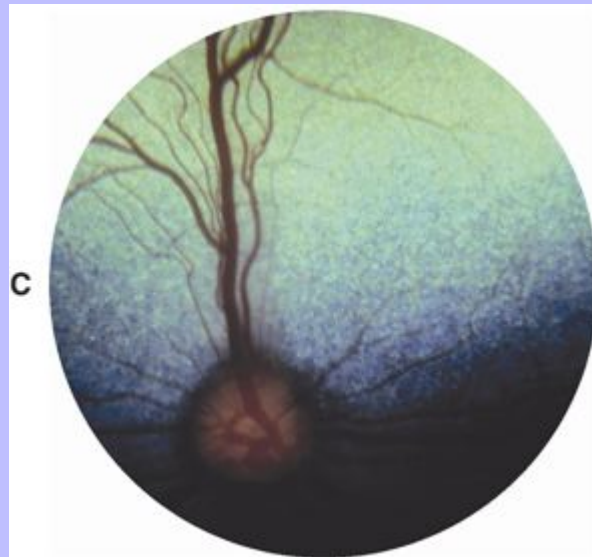

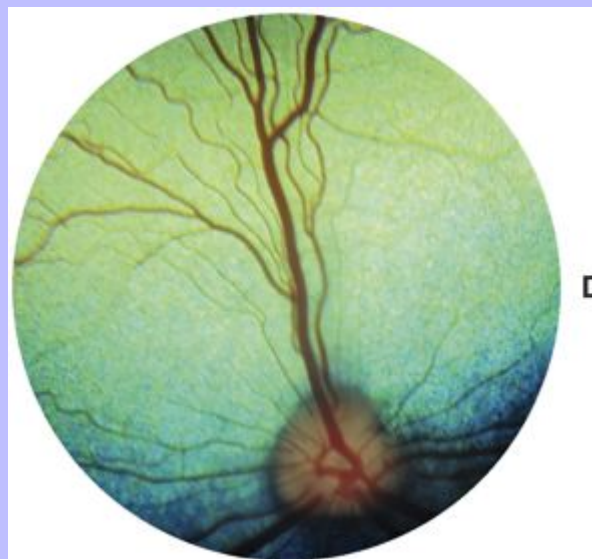

137

Figure 11-30 Tapetal hypoplasia. If the pigment is absent in the RPE, as it is in the diagram, an area of thin or absent tapetum reveals choroidal vessels and pigment as islands within the tapetal fundus. Areas of absent tapetum may also be present with pigment in the RPE, which is visible as pigmented spots in the superior fundus or as a greatly enlarged nontapetum and reduced-to-absent tapetum (this is not illustrated).

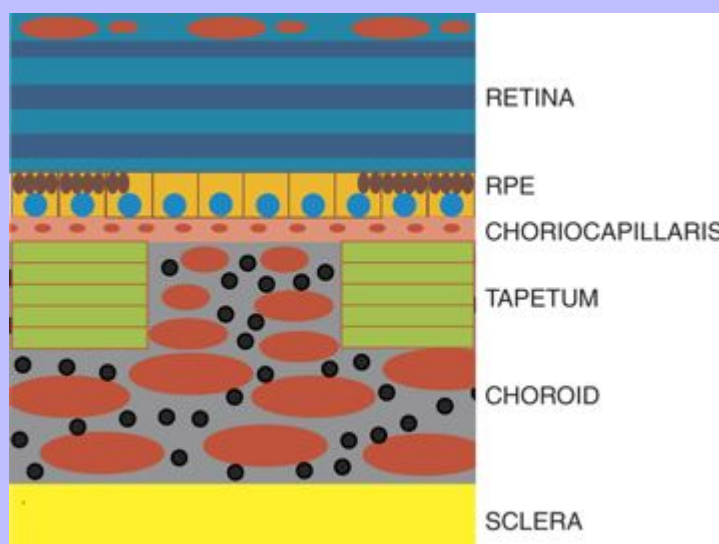

Figure 11-31 Normal retina in a young dog. Small focal absences of tapetum are present, and RPE pigment at the tapetal-nontapetal junction and choroidal vessels is visible.

Figure 11-32 Normal retina. The tapetum has thinned areas through which choroidal vessels are showing.



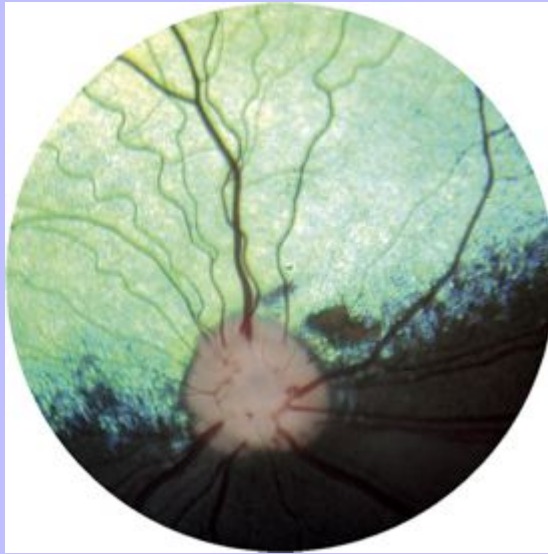

138

Figure 11-33 Normal tapetal-nontapetal junction in a dalmatian. Choroidal vessels are showing through in patches where the tapetum is missing and the RPE is nonpigmented.



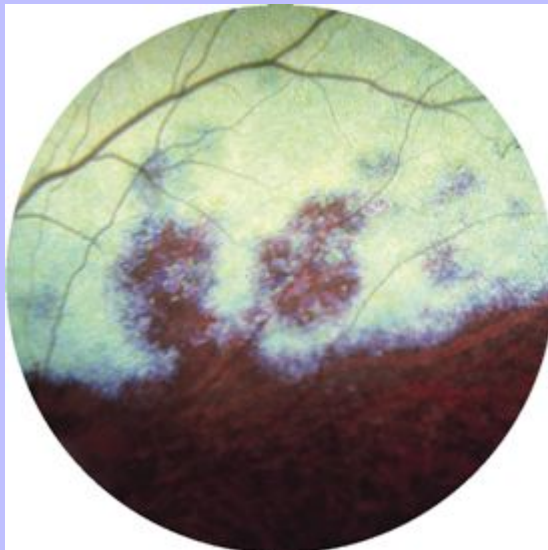

139

Color Atlas of Canine and Feline Ophthalmology

Figure 11-34 Normal retina in a collie. The tapetum consists of sparse, white islets of tapetal cells. The RPE is sparsely pigmented, resulting in the showing of choroidal vessels through the retina. (Courtesy Dr. E. Dan Wolf.)

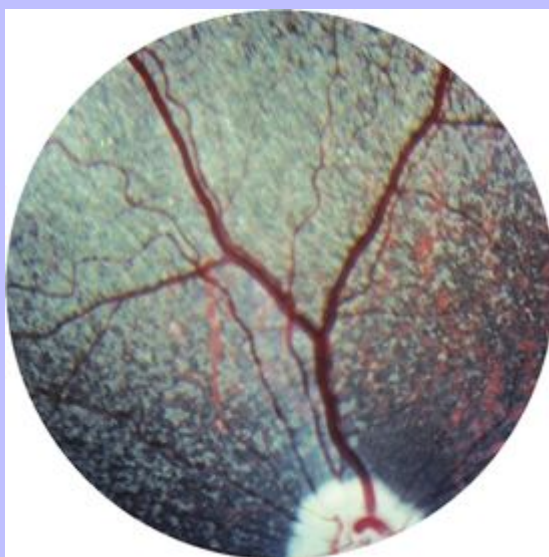

Figure 11-35 Normal retina. The tapetal-nontapetal junction is scalloped, the tapetum is missing in large areas, and the RPE is heavily pigmented.



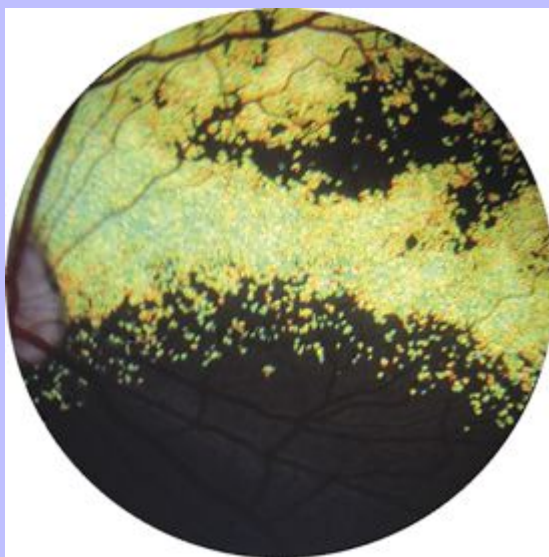

Color Atlas of Canine and Feline Ophthalmology

Figure 11-36 Normal retina in an Australian shepherd. Few tapetal cells are present, and RPE is pigmented in the superior fundus. End-on vessels can be seen in the tapetum.



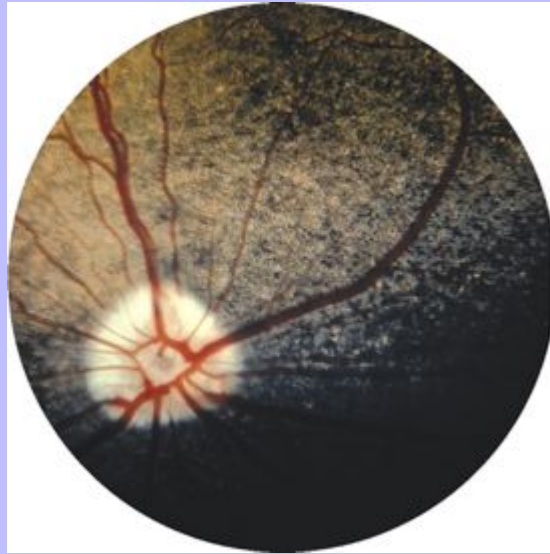

139

Figure 11-37 Normal retina. The tapetum is poorly developed; speckled tapetal cells of green and yellow predominate. Superiorly the tapetal color is somewhat diluted and is highlighted by reflection from the inner limiting membrane of the retina.

140



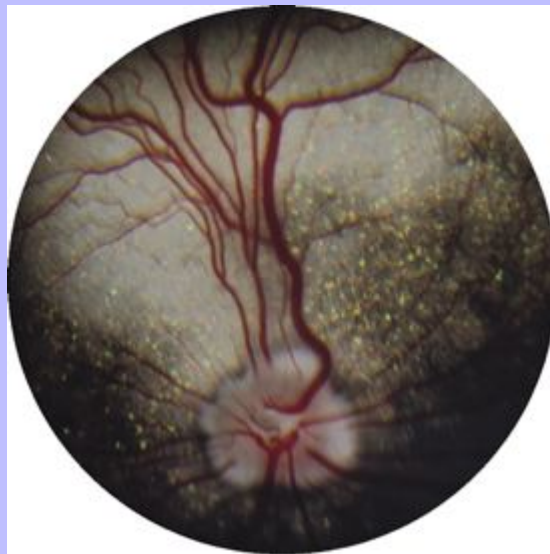

Color Atlas of Canine and Feline Ophthalmology

Figure 11-38 Normal Australian shepherd. The thin tapetum shows speckles of color throughout the superior fundus. The grayish reflex is a reflection from the inner limiting membrane of the retina.

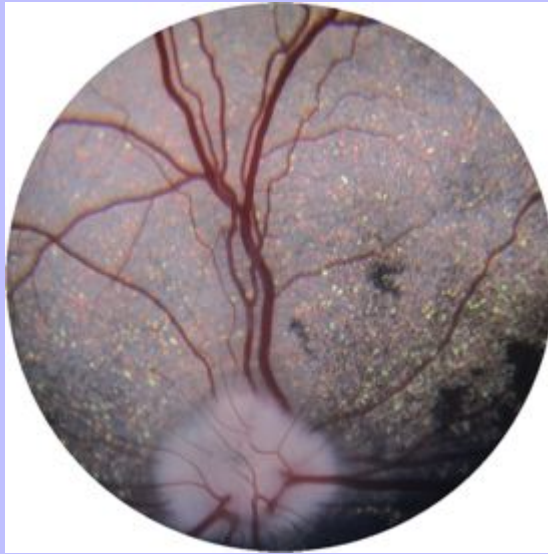

Figure 11-39 Normal retina with a sparse, white tapetum.



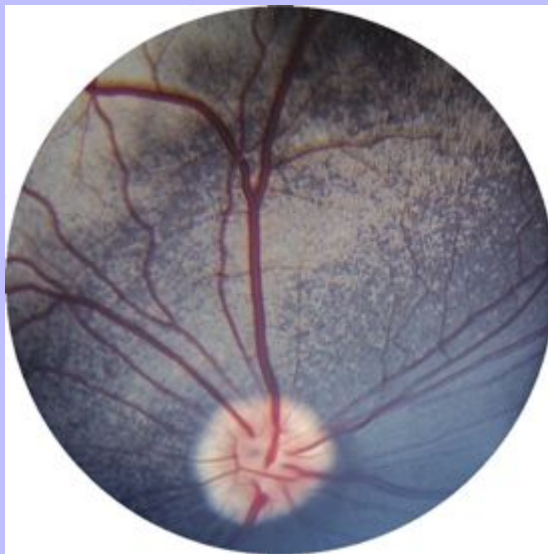

Color Atlas of Canine and Feline Ophthalmology

Figure 11-40 Normal tapetum in a Border collie. Sparse tapetum is visible as red tapetal islets. The superior gray color is a flash artifact from the inner limiting membrane.



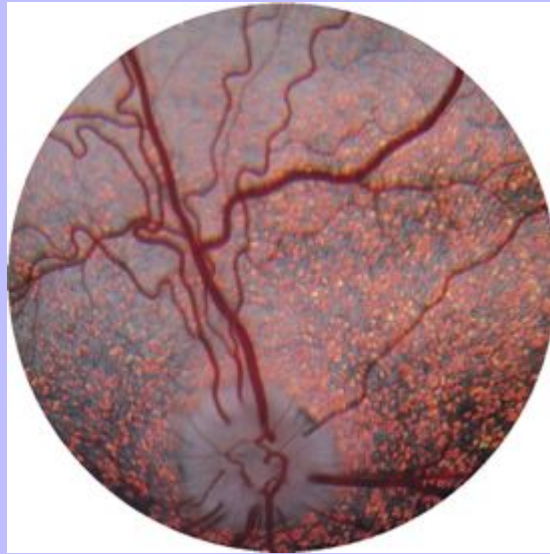

140

Figure 11-41 Normal retina. Small areas of tapetum are visible. Superiorly choroidal vessels can be seen through a sparsely pigmented RPE.



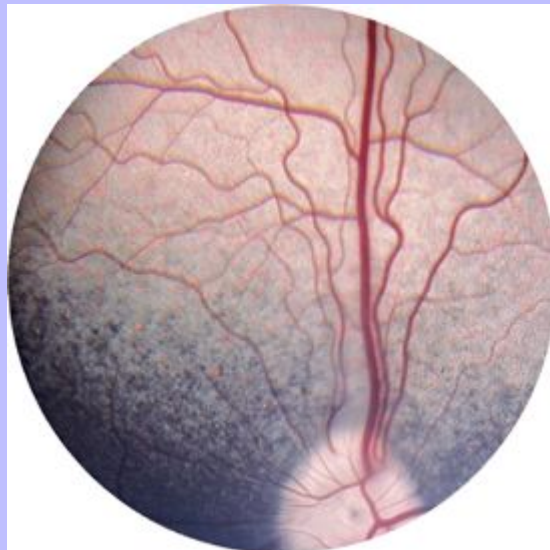

141

Color Atlas of Canine and Feline Ophthalmology

Figure 11-42 Normal retina. Small islets of tapetum are present in the superior fundus.

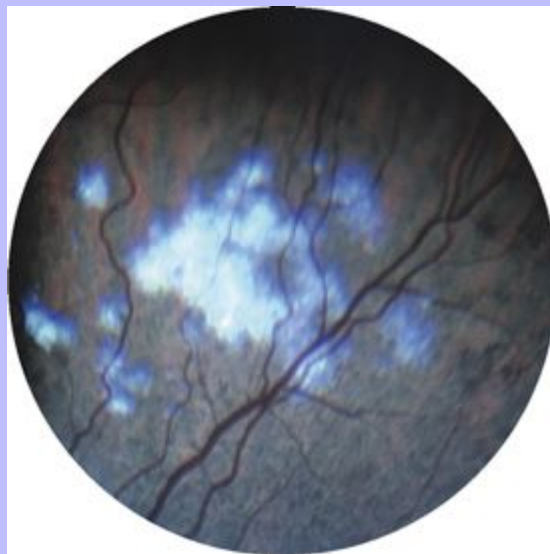

Figure 11-43 Normal retina. A few islets of tapetal cells are present superiorly. When such islets are present they are often in the temporal area of the fundus.

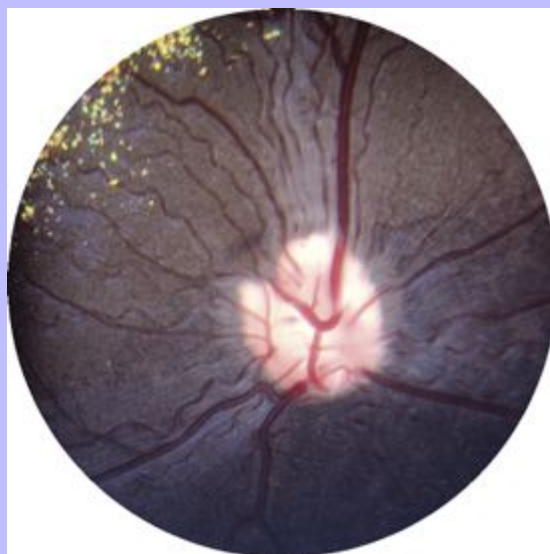

Figure 11-44 Normal retina. Several tapetal islets are shown.



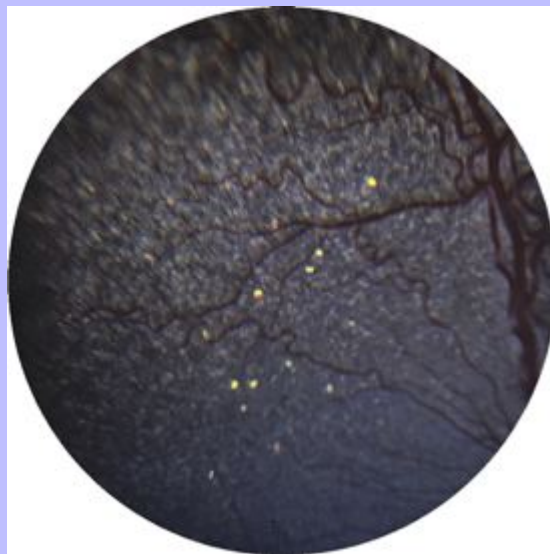

141

Figure 11-45 Normal retinas in a miniature longhaired dachshund. The tapetum is very poorly developed; choroidal vessels can be seen through sparsely pigmented RPE.

142



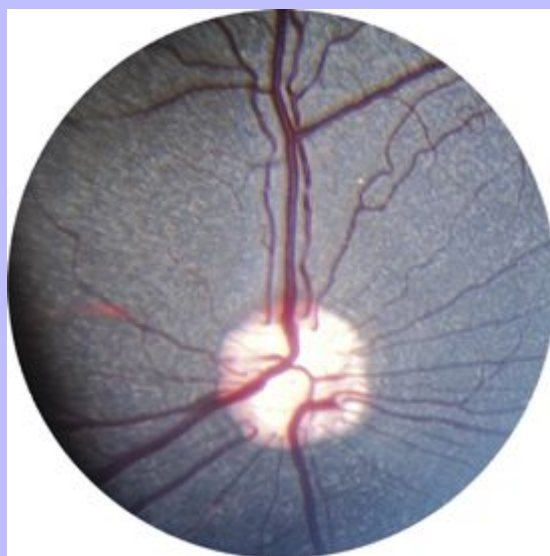

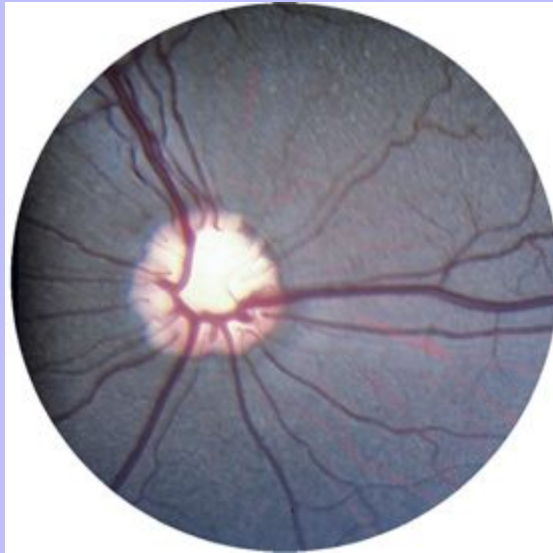

Figure 11-46 Normal retina in an Australian shepherd. The tapetum is sparse and white; choroidal vessels can be seen through a minimally pigmented RPE.



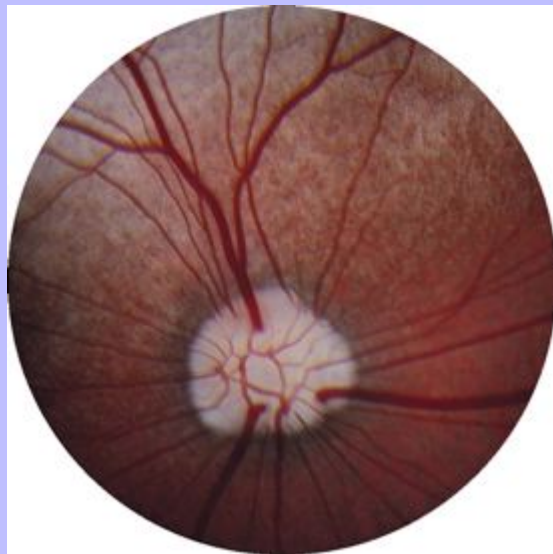

Color Atlas of Canine and Feline Ophthalmology

Figure 11-47 Normal retina. No tapetum is present. The RPE is pigmented superiorly, so this part of the fundus looks dark brown. The RPE is sparsely pigmented inferiorly where the red glow from the choroidal vessels is visible.



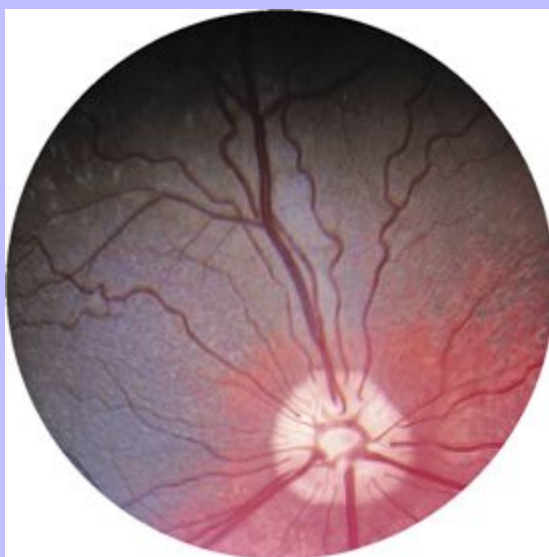

142

Figure 11-48 Normal, juvenile fundus. Disc is not well myelinated. The tapetum is poorly developed at this age.



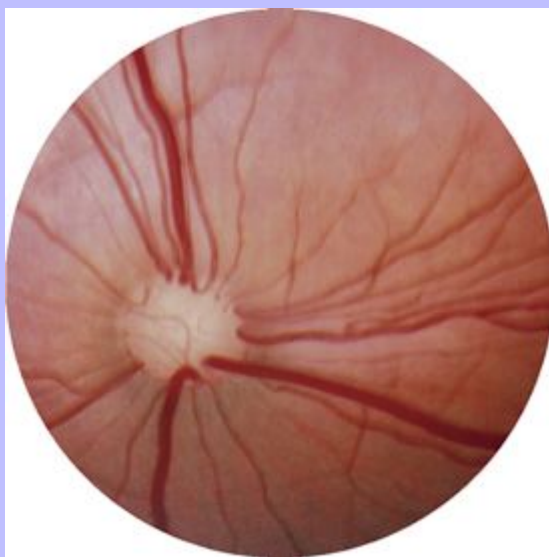

143

Color Atlas of Canine and Feline Ophthalmology

11.2.2 Normal Nontapetum in Dogs

In the nontapetum of a normally pigmented dog the RPE is pigmented. The ophthalmoscopic appearance of the nontapetum is brown to black, with retinal vessels overlying the RPE.

Figure 11-49 Schematic diagram of the nontapetum of a dog. The RPE is pigmented (brown ovals in the cells represent pigment granules). When the fundus is viewed, the choroid and sclera cannot be seen because of the overlying RPE pigment.

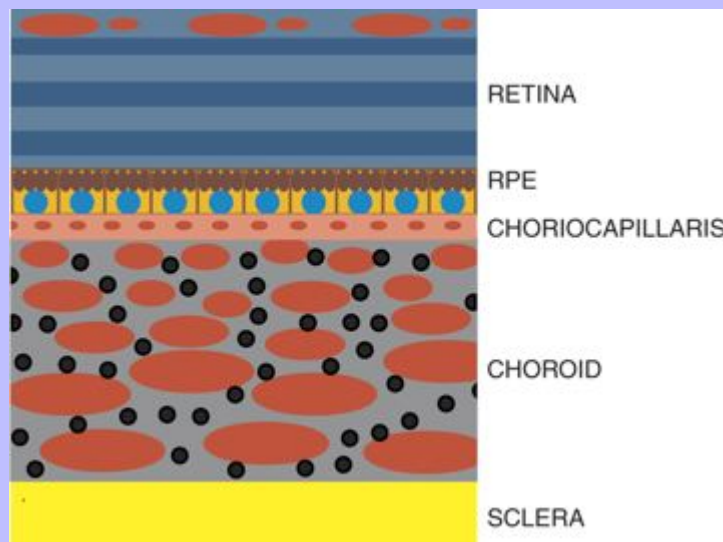

Figure 11-50 Normal dark-colored canine iris, which would be associated with a well-pigmented fundus. (Courtesy Dr. Robert Playter.)



Figure 11-51 Normal dog. The nontapetal color is dark brown.

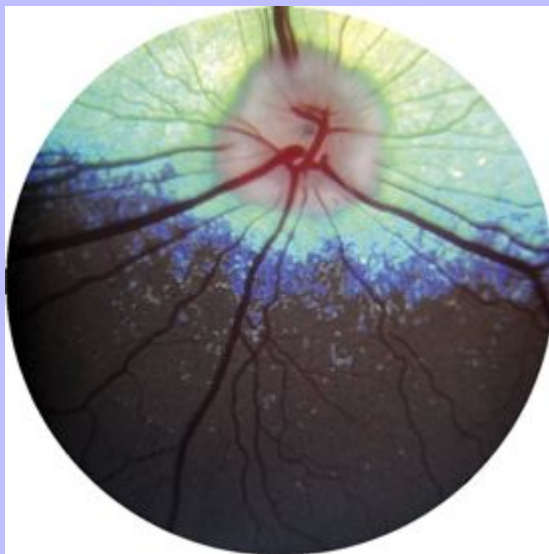

Figure 11-52 Normal dog. This is a typical dark-brown nontapetum.



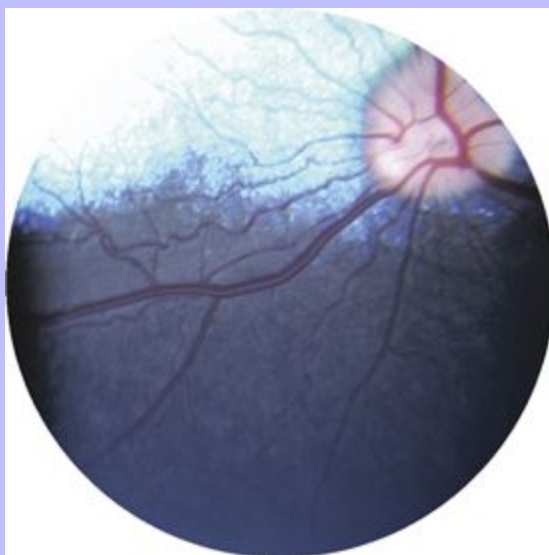

Color Atlas of Canine and Feline Ophthalmology

Figure 11-53 Normal dog. The diffuse mottling of the superior nontapetum is common.

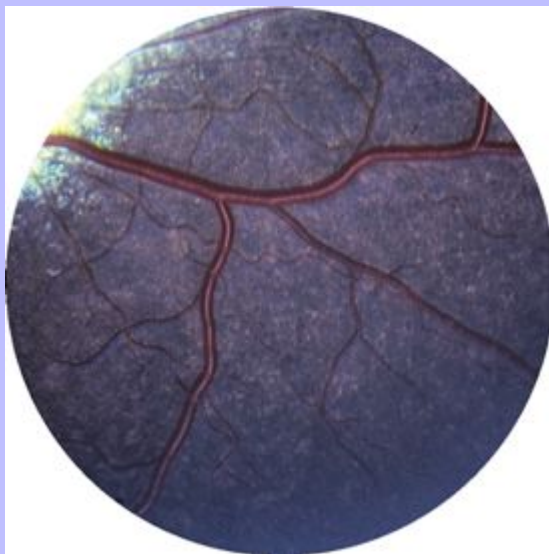

Figure 11-54 Normal dog. The tortuous retinal venules are a normal variation.



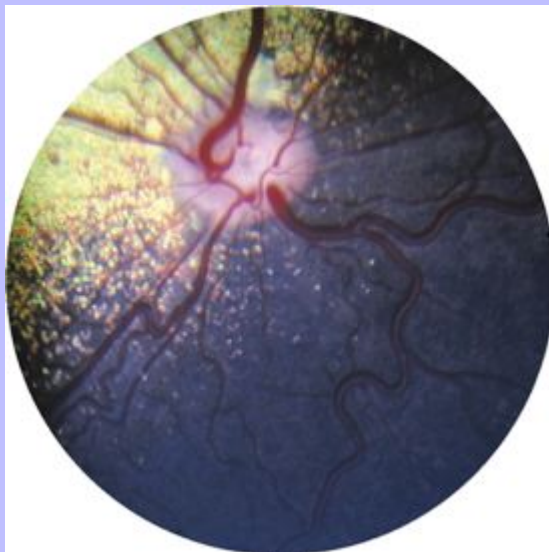

144

Figure 11-55 Normal dog nontapetum; the blue color is the effect of the camera flash distributed across the retina. This view is of a more peripheral area of the nontapetum seen in [Figure 11-53](#).

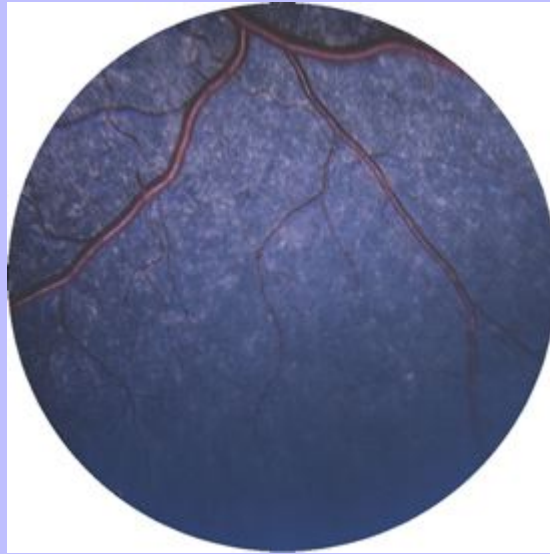

Figure 11-56 Normal dog. Myelinated nerve fibers are visible as arcing white lines in an American cocker spaniel (blue color is camera flash artifact).

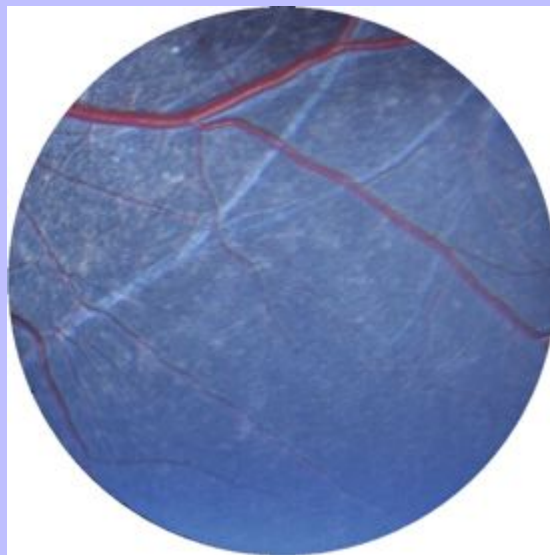

Color Atlas of Canine and Feline Ophthalmology

Figure 11-57 In dogs with a light (color dilute) coat color (e.g., chocolate Labrador retriever) the iris is a light brown, as in this German short-haired pointer, and fundus pigmentation can be expected to be correspondingly reduced.



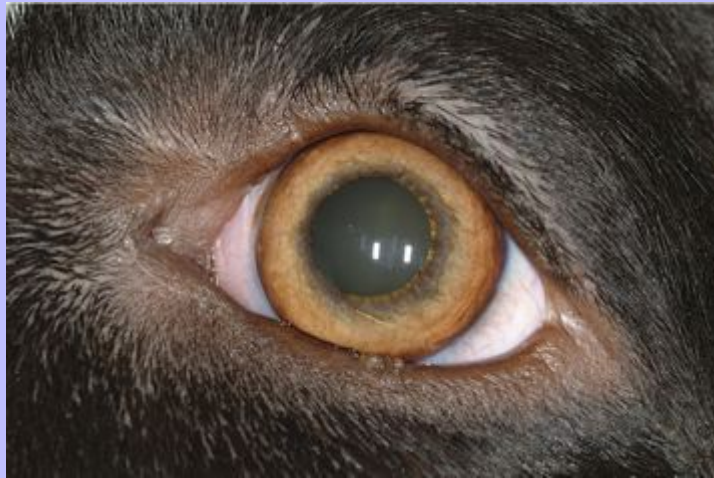

Figure 11-58 Normal dog. The chocolate-brown color of the nontapetum is usually associated with a color dilute coat (e.g., a chocolate Labrador retriever).



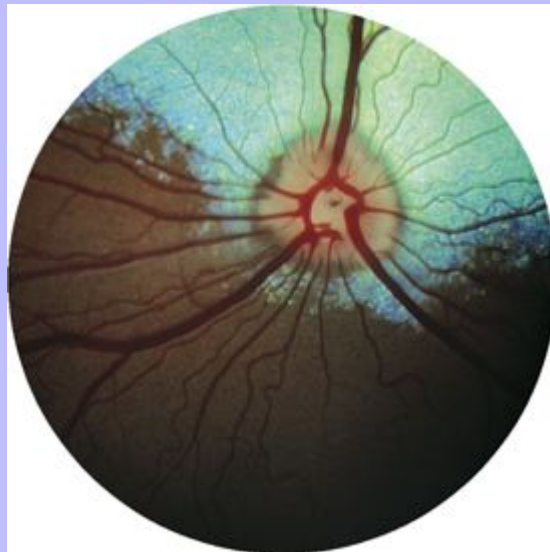

145

Figure 11-59 Normal fundus in a liver-colored German shorthaired pointer. The RPE in the nontapetum is less pigmented than that of non-color-dilute dogs and looks reddish brown because of the underlying choroidal vessels and the bright reflection from the flash.

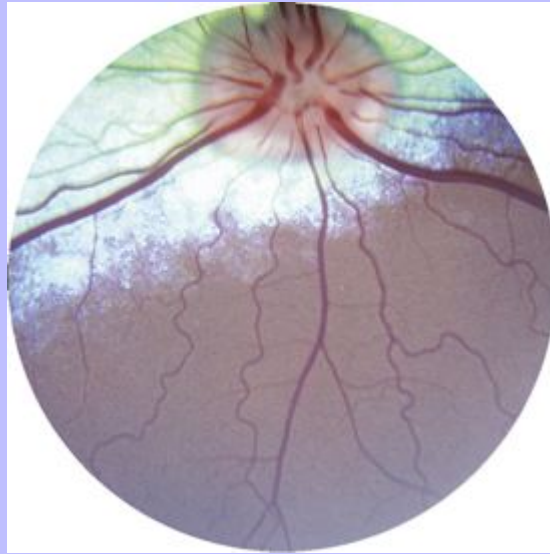

Figure 11-60 Normal dog with a color-dilute coat and reddish-brown nontapetum.



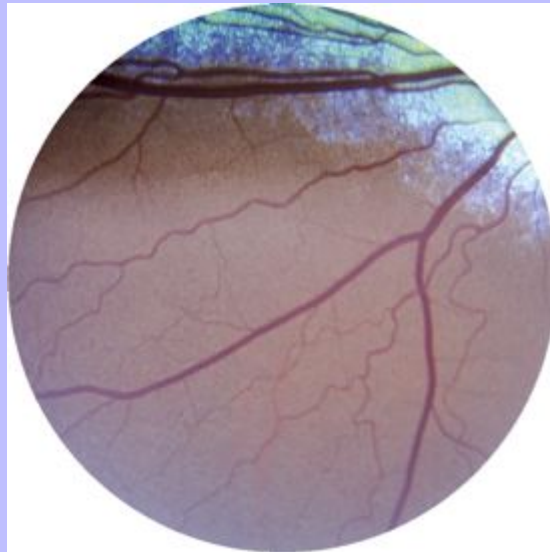

Color Atlas of Canine and Feline Ophthalmology

Figure 11-61 Normal greyhound; choroidal vessels can be seen in the periphery of the nontapetum because of absence of pigment in the RPE.

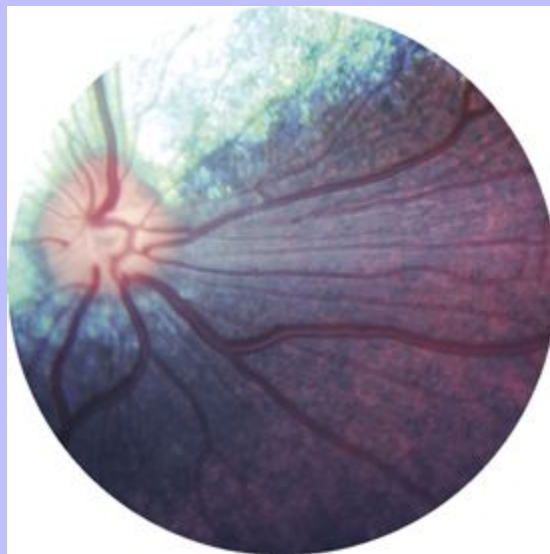

Figure 11-62 Red fundus. This phenomenon appears in some breeds with a poorly developed or absent tapetum but with some pigment in the RPE. The red appearance is assumed to be an optical effect of viewing red blood in the choroidal vessels through a thin layer of pigment.



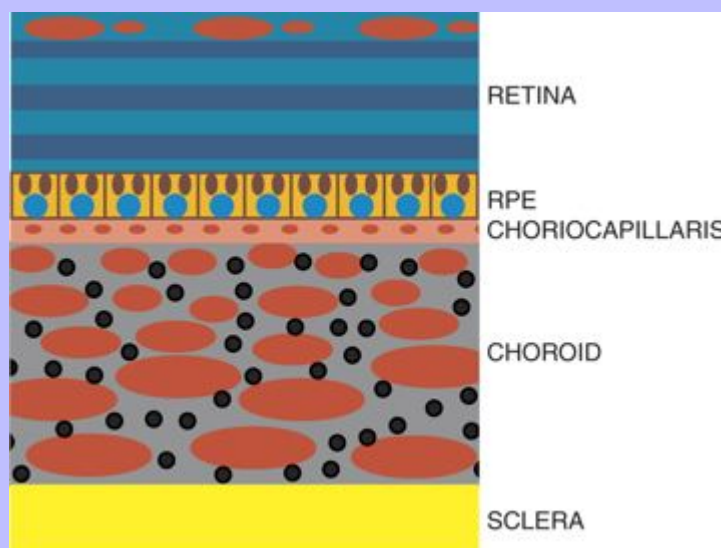

146

Figure 11-63 Normal Siberian husky. A light-colored iris with reduced pigment in the fundus gives a reddish glow to the fundic reflex visible through the pupil.



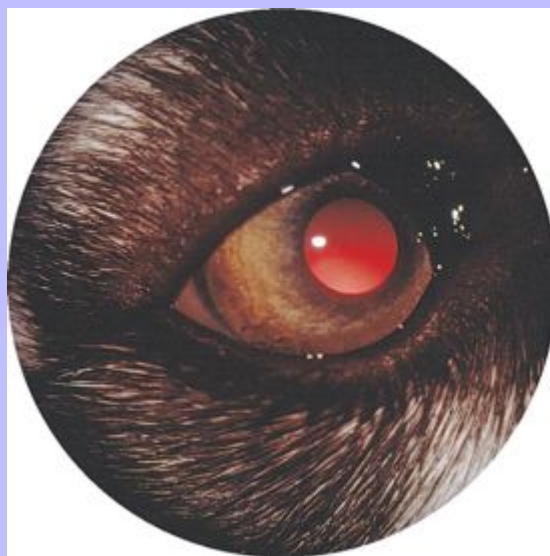

Figure 11-64 Normal Australian shepherd. Development of the tapetum is very limited, most evident in the temporal fundus.

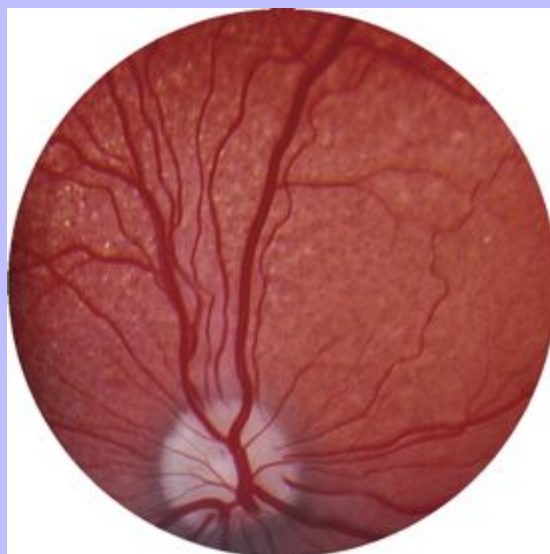

Figure 11-65 Normal tapetal fundus. Note scattered tapetal islets.

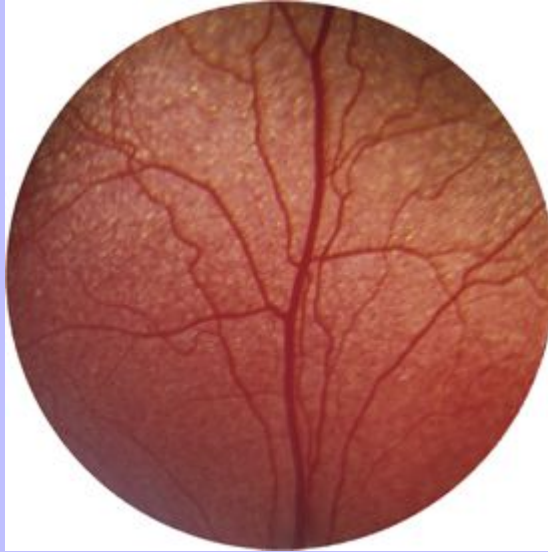

Figure 11-66 Normal juvenile fundus.



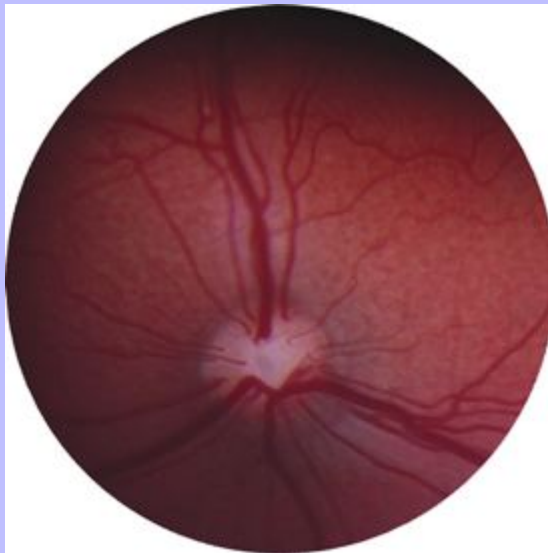

147

Figure 11-67 Nontapetum in a normal Australian shepherd.

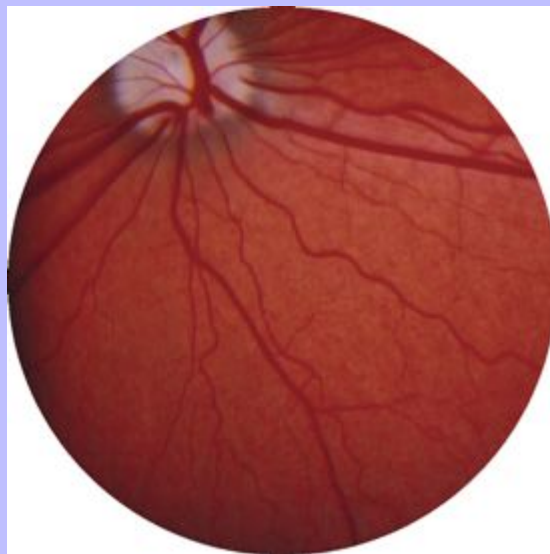

Figure 11-68 Nontapetum in a normal Australian shepherd. Distinct choroidal vessels can be seen inferiorly in the far periphery.



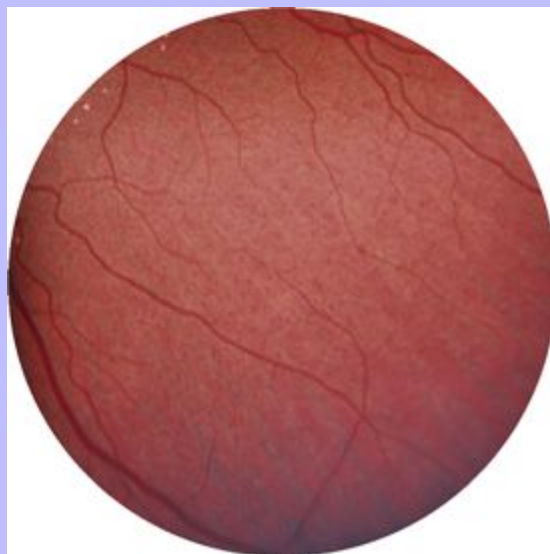

Color Atlas of Canine and Feline Ophthalmology

Figure 11-69 Tigroid nontapetal fundus, so called because of the tiger-striped appearance of the choroidal vessels and choroidal pigment. The pigment is reduced or absent in the RPE, which allows the viewer to see retinal vessels superimposed on a background of choroidal vessels and pigment. The sclera is not visible because the choroidal pigment absorbs any light incident on it.

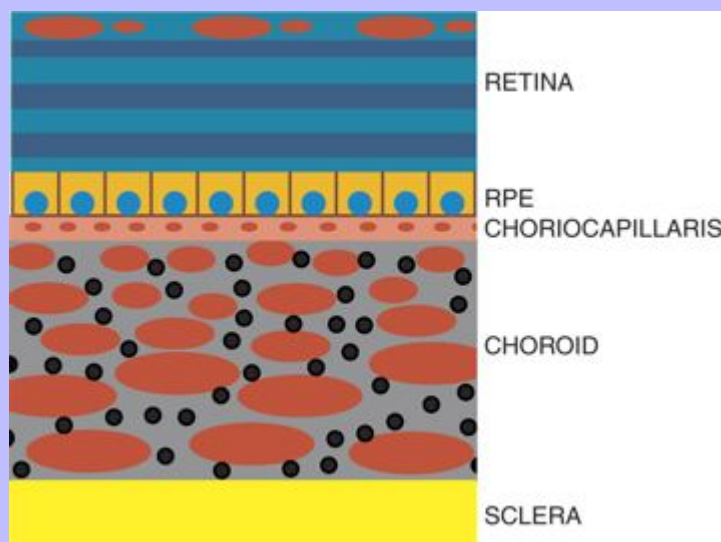

Figure 11-70 Normal dog. Tigroid fundus.



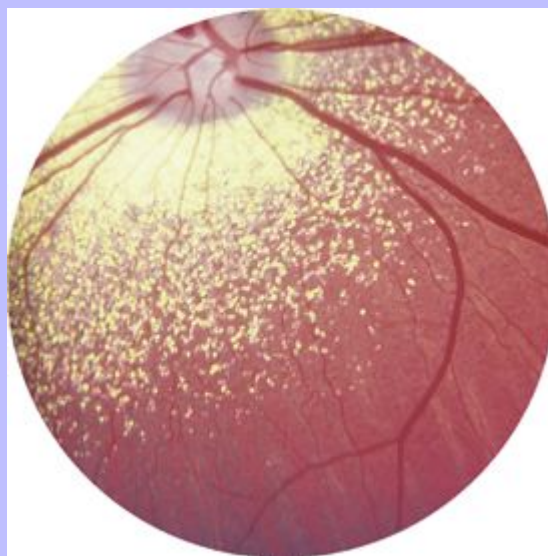

148

Figure 11-71 Normal Australian shepherd. Tigroid fundus.

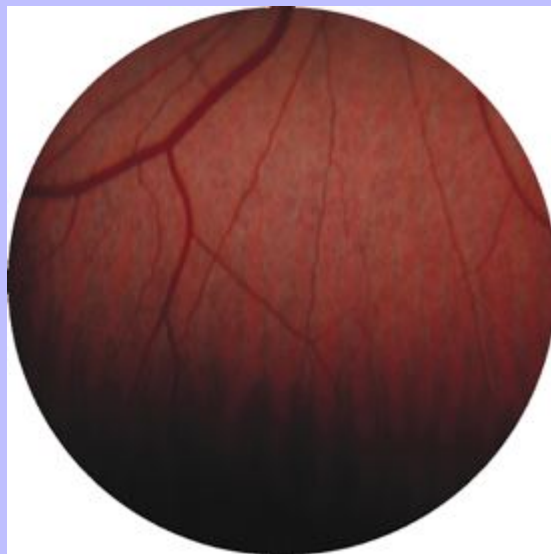

Figure 11-72 Normal retina with choroidal vessels visible in nontapetum.



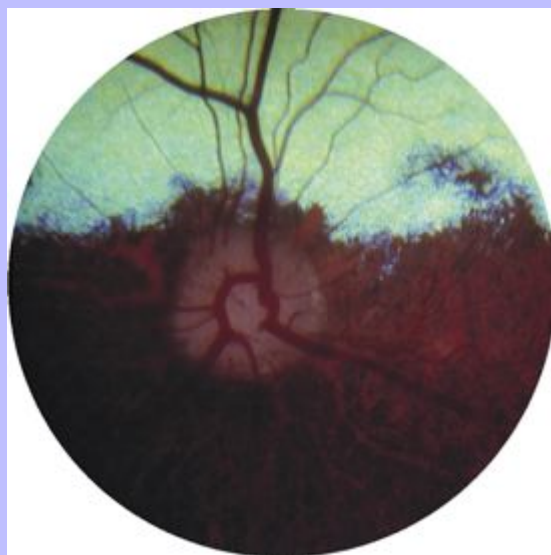

Color Atlas of Canine and Feline Ophthalmology

Figure 11-73 Normal merle collie. Choroidal vessels are visible on left side of photograph. (Courtesy Dr. E. Dan Wolf.)

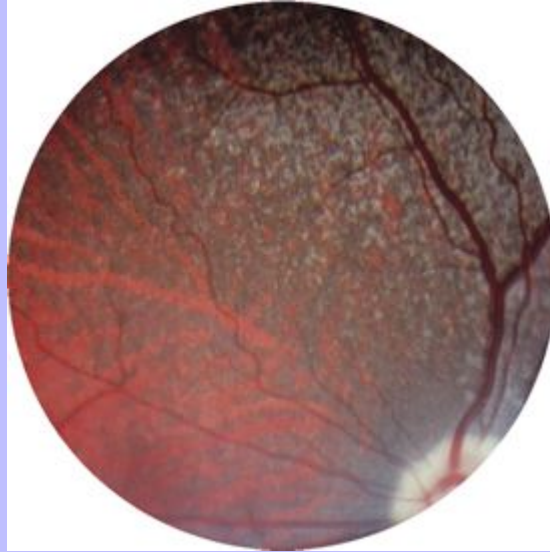

Figure 11-74 Subalbinotic fundus. Pigment is reduced or absent in the RPE and choroid. The resulting fundusoscopic appearance is of retinal vessels superimposed on choroidal vessels, all superimposed on the white background of the sclera.

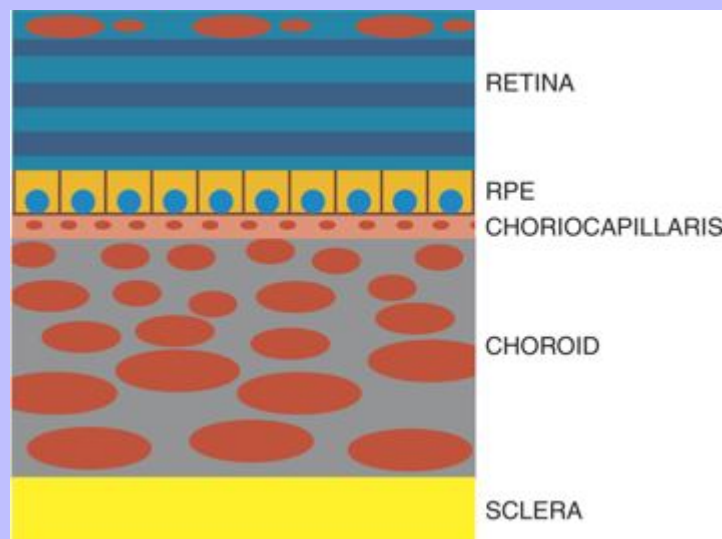

149

Figure 11-75 Subalbinotic iris in a Siberian husky.



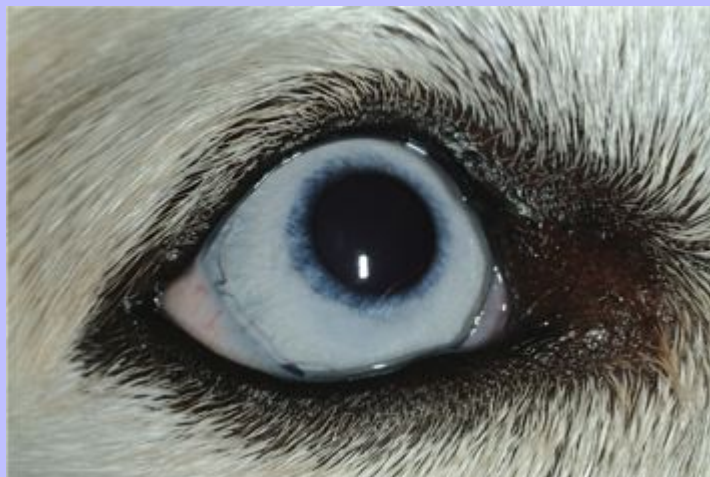

Figure 11-76 Normal Australian shepherd. No tapetum is visible in this photograph, and the tiger stripes of the choroidal vessels are visible on the right.



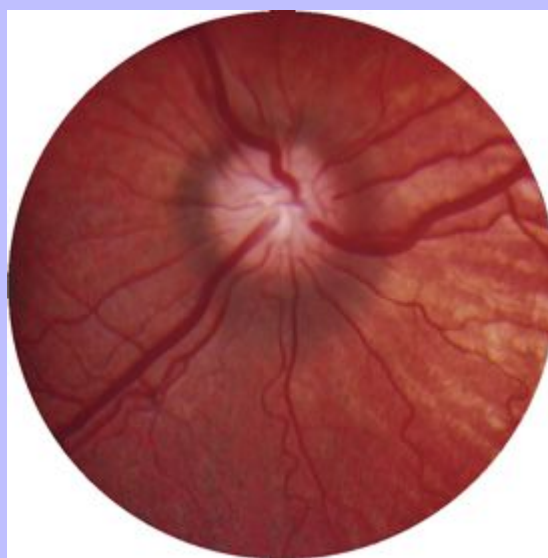

Color Atlas of Canine and Feline Ophthalmology

Figure 11-77 Normal dog. No tapetum is visible in this photograph, and the tiger stripes of the choroidal vessels are visible in the nontapetum.

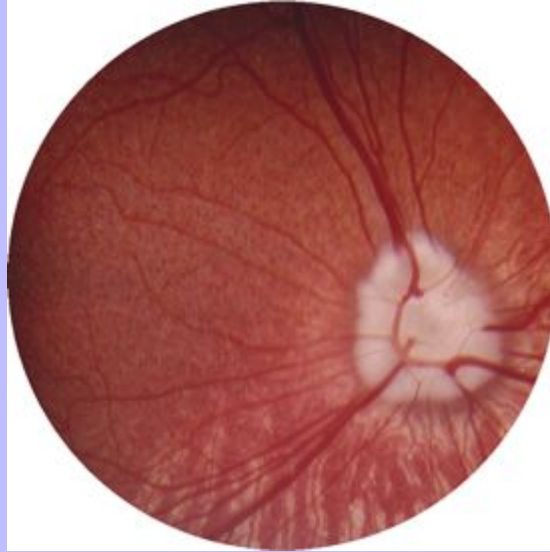

Figure 11-78 Normal dog. Choroidal vessels are visible throughout the fundus.



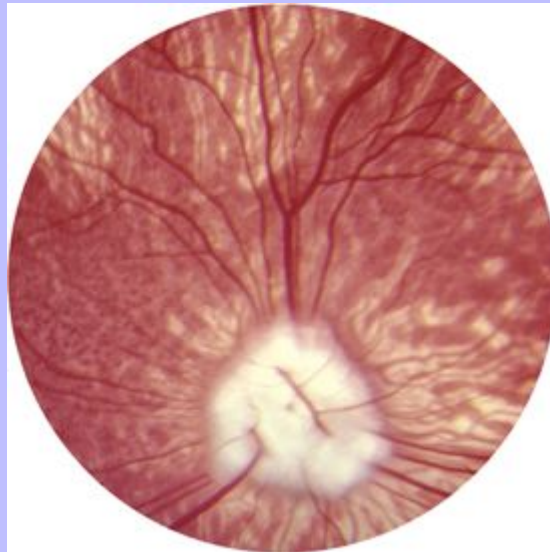

150

Figure 11-79 Normal dog. Choroidal vessels are visible throughout the fundus.
More peripheral area of the same fundus as shown in [Figure 11-78](#).

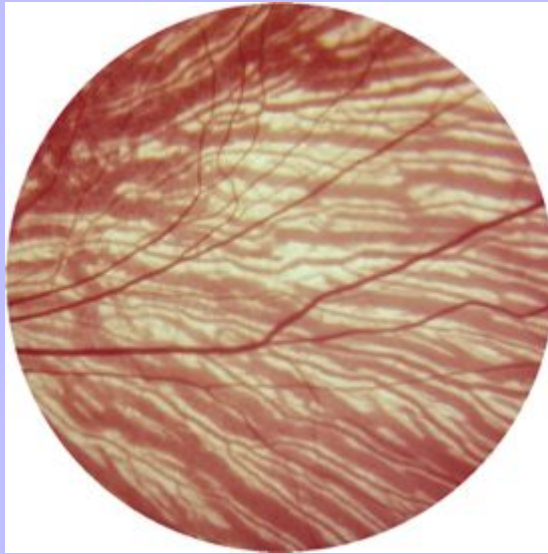

Figure 11-80 Normal Siberian husky. Choroidal vessels are visible throughout the fundus.



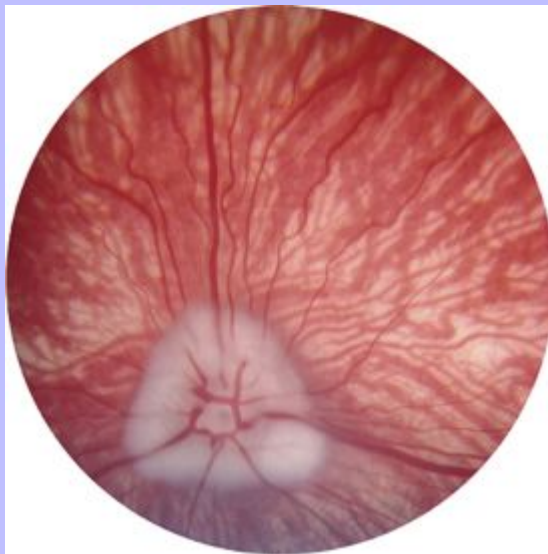

Color Atlas of Canine and Feline Ophthalmology

Figure 11-81 Normal dog. Islets of tapetal cells are visible superiorly; choroidal vessels are visible throughout the rest of the fundus.

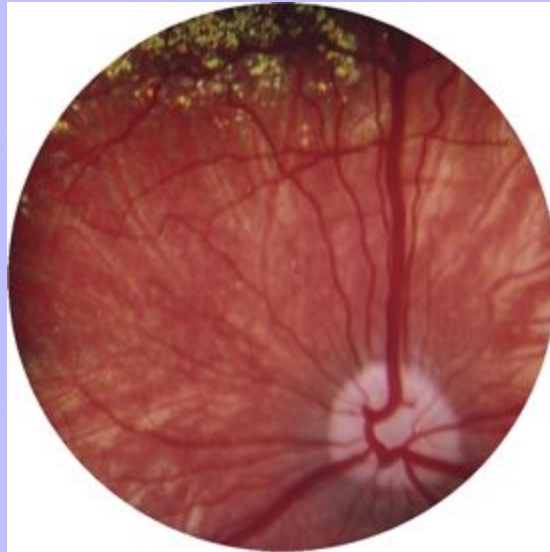

Figure 11-82 Normal Australian shepherd. Choroidal vessels are visible throughout the fundus.

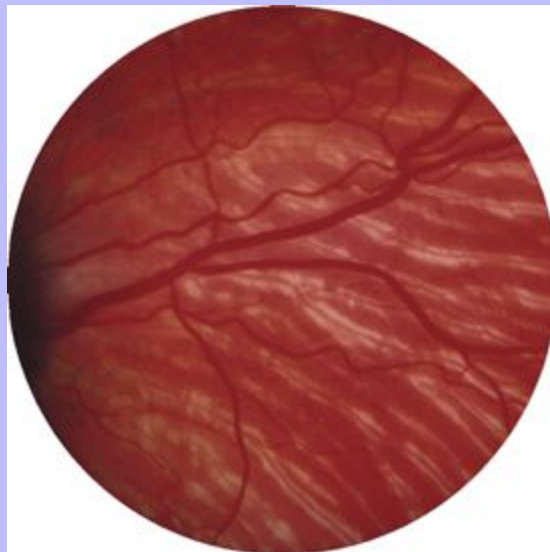

151

Figure 11-83 Heterochromia in an Australian shepherd.



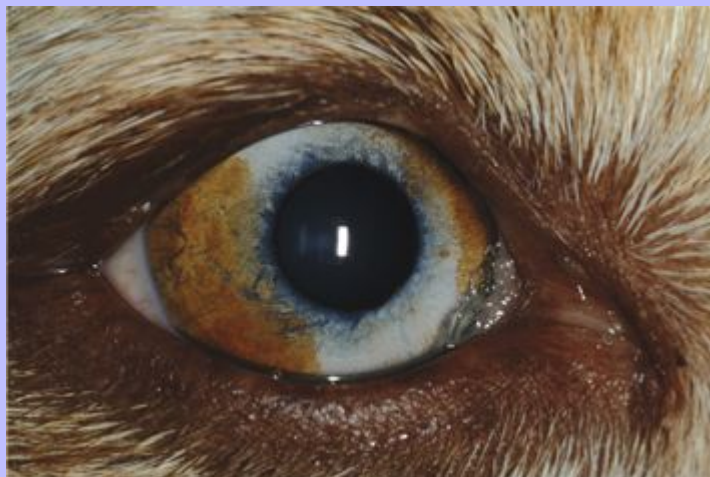

Figure 11-84 Australian shepherd from [Figure 11-83](#). Some areas of RPE are normally pigmented; other areas are nonpigmented, and choroidal vessels can be seen.

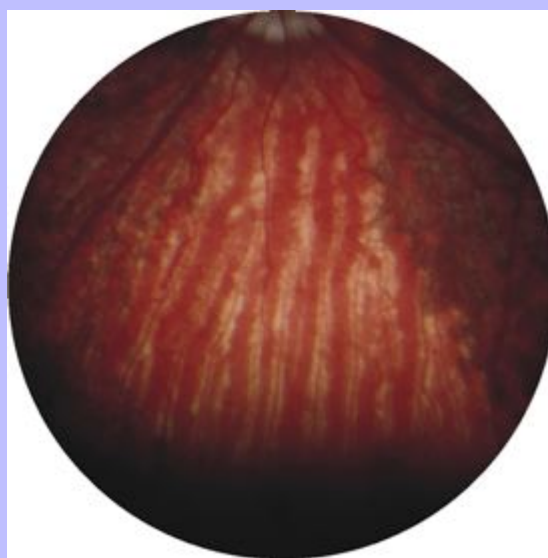

Color Atlas of Canine and Feline Ophthalmology

Figure 11-85 Normal dog. Heterochromia with a fundus similar to [Figure 11-86](#).



Figure 11-86 Normal dog. Tapetum is sparse superiorly. Some areas of RPE are normally pigmented; other areas are unpigmented, and choroidal vessels can be seen.



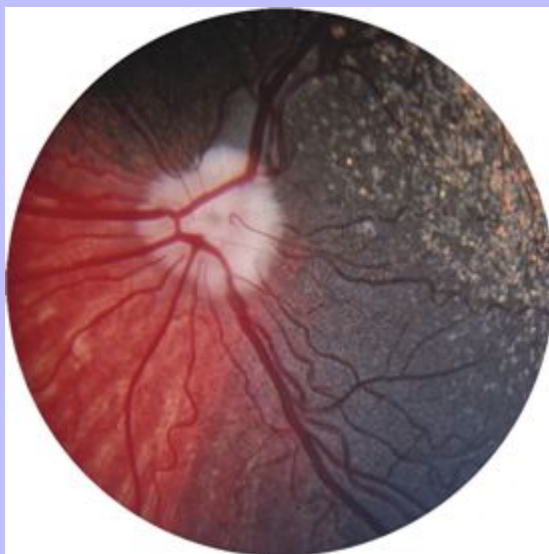

152

Color Atlas of Canine and Feline Ophthalmology

11.3 NORMAL FUNDUS IN CATS

153

As in the dog, the ophthalmoscopic view of the tapetal fundus of the cat shows retinal vessels superimposed on the highly colored tapetum. The only visible components of the retina are the blood vessels. The RPE in this region is nonpigmented to allow light to reach and be reflected by the tapetum. Therefore the RPE layer is not visible either. Compared with dogs, cats have fewer variations in the tapetum. Usually the tapetal color is yellowish, and the optic nerve is usually in the tapetum. The nontapetum in cats is usually dark brown, with retinal vessels superimposed. Blue-eyed white cats usually have no tapetum and have a subalbinotic fundus, similar to blue-eyed dogs. Blue-eyed cats with Siamese point coloring (e.g., Siamese, Himalayan) usually have a normal tapetum, but the nontapetum is subalbinotic.

Figure 11-87 Normal cat. The tapetal color is typical, and the optic nerve is surrounded by tapetum.

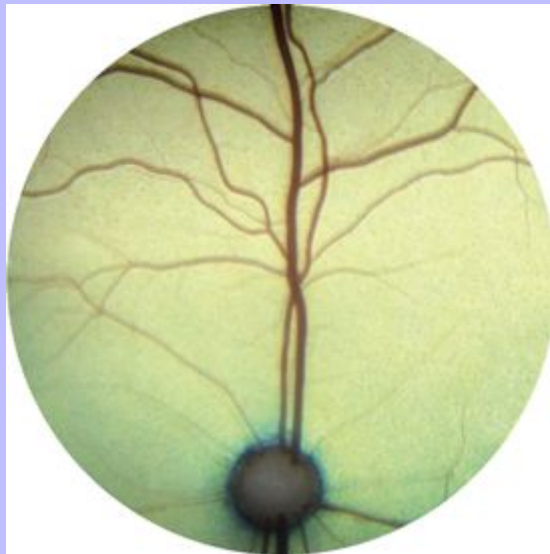

Figure 11-88 Normal cat.

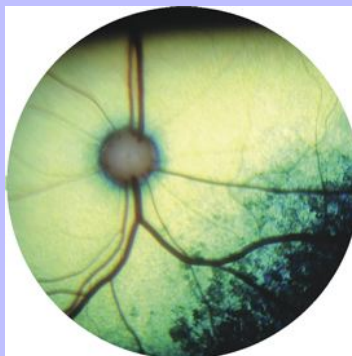

Figure 11-89 Normal cat.



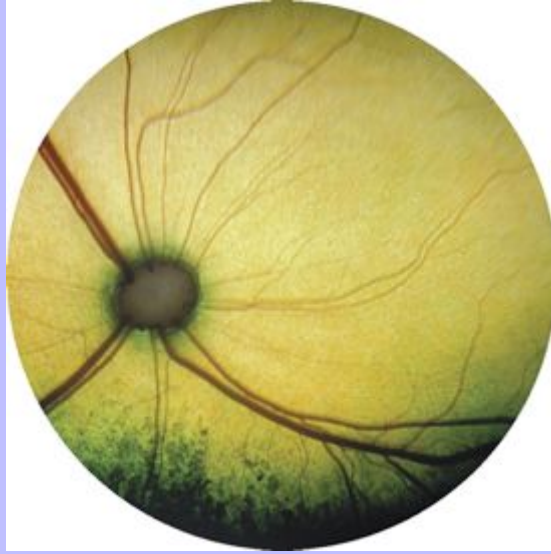

153

Figure 11-90 Normal cat with an odd variation on tapetal color.



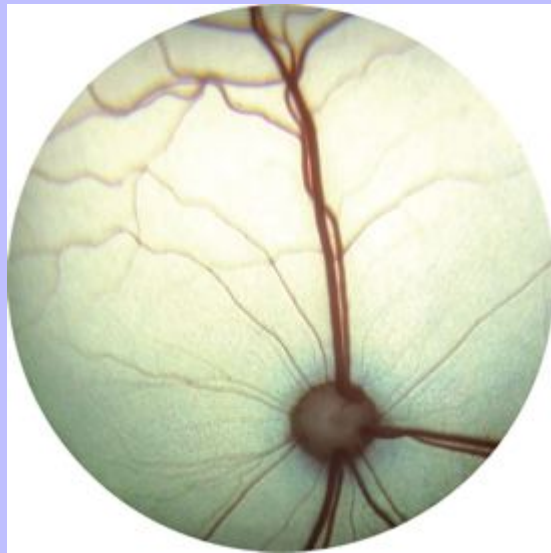

154

Figure 11-91 Normal cat.

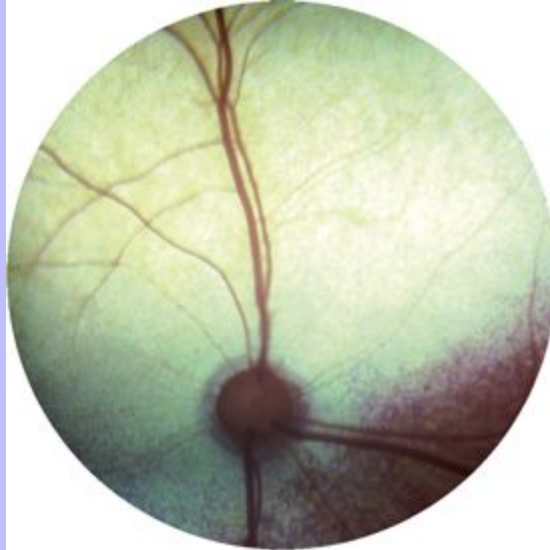

Figure 11-92 Two views of a normal fundus in a cat.





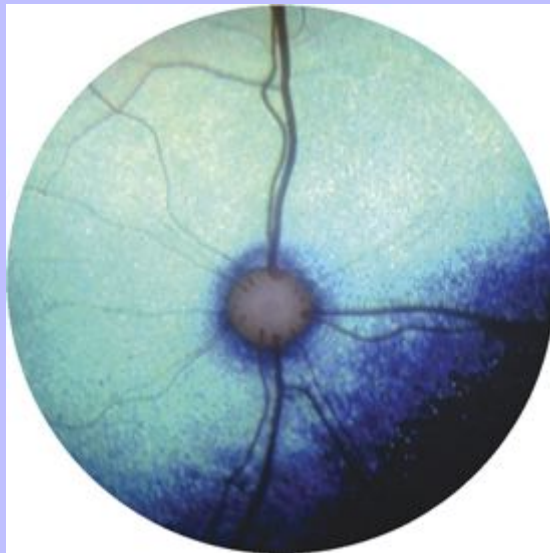

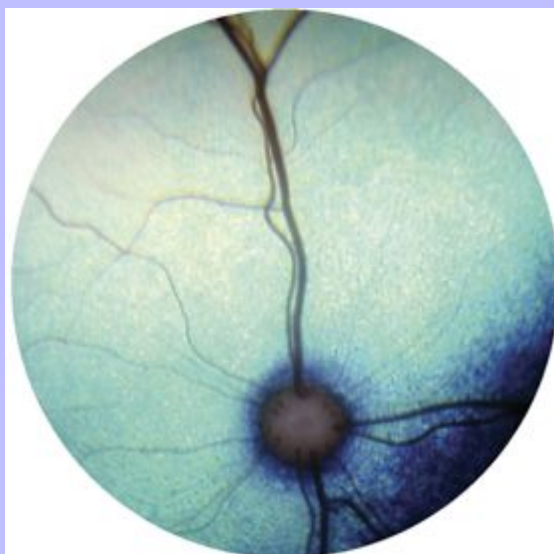

154

Figure 11-93 Normal Siamese-type fundus. Note the area of missing tapetal cells at the 11 o'clock position, with choroid showing through. The nontapetum is subalbinotic with choroidal vessels seen.

155

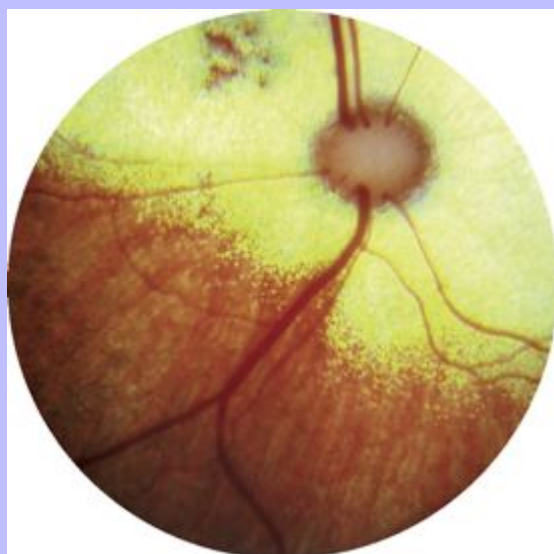

Figure 11-94 Normal Siamese-type fundus.

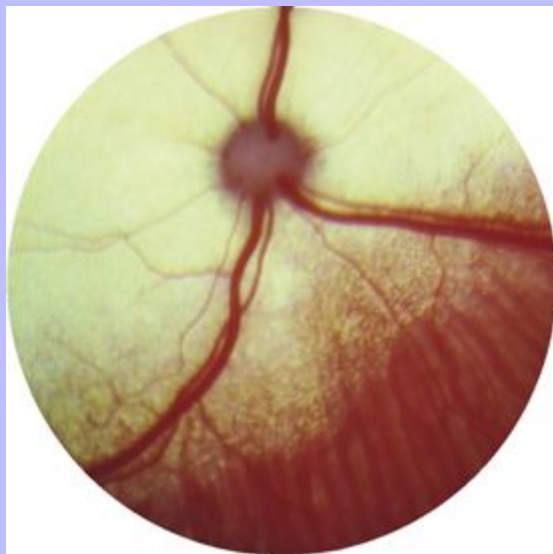

Figure 11-95 Normal cat. Choroidal vessels are showing through the tapetum of a Siamese cat.



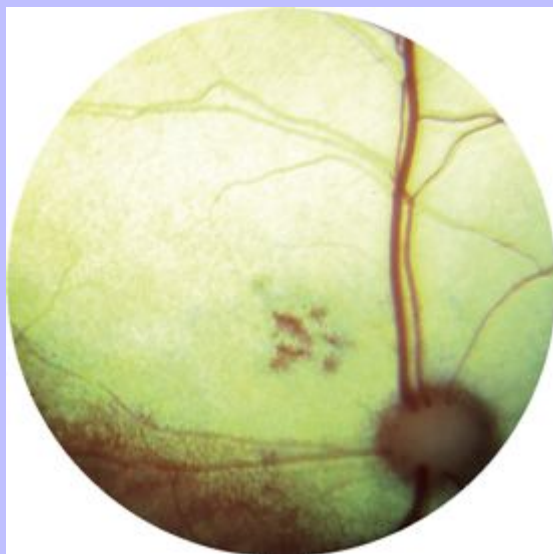

155

11.4 CANINE PROGRESSIVE RETINAL ATROPHY

Progressive retinal atrophy (PRA) is a catch-all term used to describe retinal degenerations that are bilateral, progressive, inherited (and therefore breed associated), and eventually blinding. Because PRA usually begins as a rod abnormality, the first clinical sign noticed is night blindness. Because cones are also involved in the disease, day blindness follows. Ophthalmoscopically the first signs of PRA are altered tapetal reflectivity in the peripheral tapetum and mild retinal vessel attenuation. With progression the tapetum becomes diffusely hyperreflective, retinal vessels are markedly attenuated, pigment alteration occurs in the nontapetum, and the optic nerve becomes atrophic. Cataracts are often present secondary to PRA. Age of onset can vary considerably depending on the particular breed involved.

Photoreceptor dysplasias are inherited forms of PRA characterized by an early onset of clinical signs. Histologically, affected dogs never develop normal photoreceptors. In photoreceptor degenerations, rods and cones develop normally but undergo degeneration later in life. Clinical signs depend on whether rods, cones, or both are affected.

11.4.1 Progressive Retinal Atrophy and the Tapetum

Figure 11-96 The schematic drawing on the left illustrates a normal retina; the one on the right illustrates a retina affected by PRA. The thinning of the retina in the tapetal fundus allows more reflection of light from the tapetum, visible as hyperreflectivity.



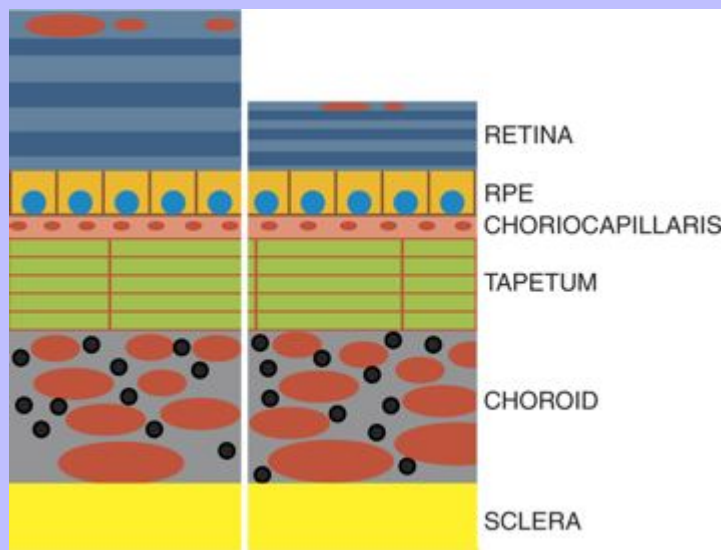

Color Atlas of Canine and Feline Ophthalmology

Figure 11-97 Rod-cone dysplasia type 1 in a 14-month-old Irish setter—the same dog as shown in [Figures 11-98](#) and [11-99](#). This photograph shows the peripheral tapetum and marked tapetal hyperreflectivity and vessel attenuation.



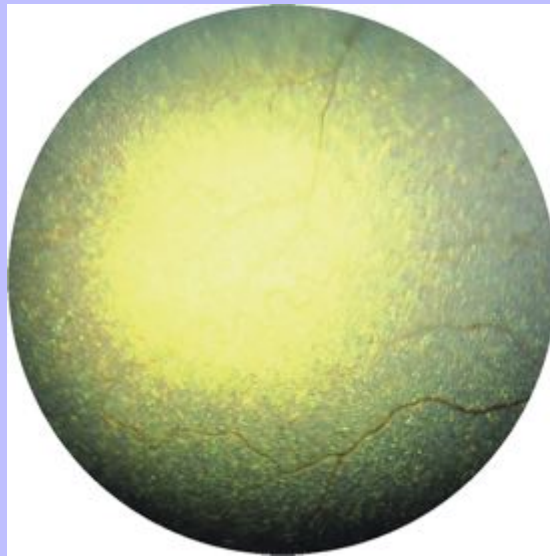

156

Figure 11-98 A-B **A**, Rod-cone dysplasia type 1 in an Irish setter at 4 months of age. Note the juvenile fundus, which ophthalmoscopically appears normal. **B**, Rod-cone dysplasia type 1 in the same dog at 10 months of age. This photograph is of the same dog as shown in [Figures 11-97](#) and [11-99](#). Tapetal hyperreflectivity, vessel thinning, and optic atrophy can be seen.



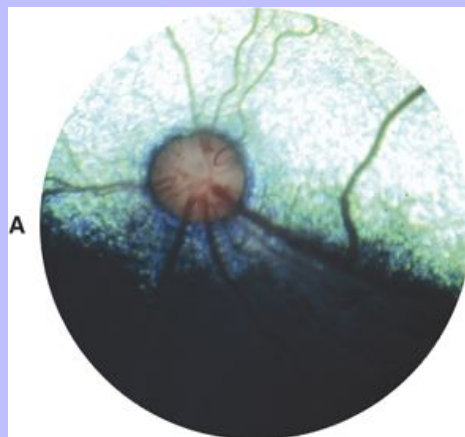

157

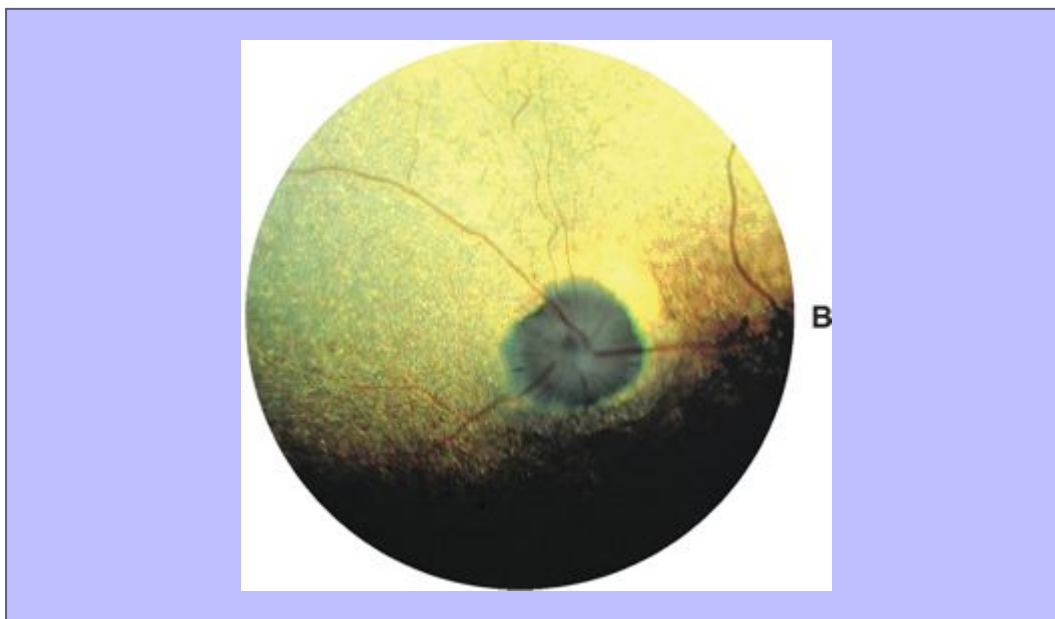

Figure 11-99 Rod-cone dysplasia type 1 in a 14-month-old Irish setter—the same dog as shown in [Figures 11-97](#) and [11-98](#). Tapetal hyperreflectivity, vessel thinning, optic atrophy, and glial proliferations at edge of the nerve (gliosis) can be seen.



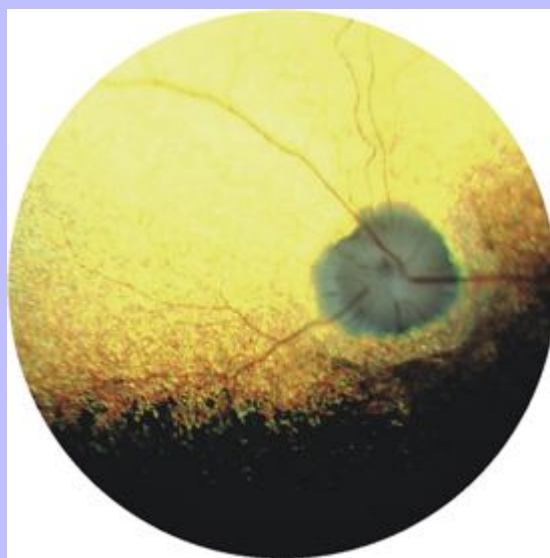

Color Atlas of Canine and Feline Ophthalmology

Figure 11-100 Progressive retinal atrophy in a Gordon setter. Retinal blood vessels are attenuated, and tapetal hyperreflectivity is present.



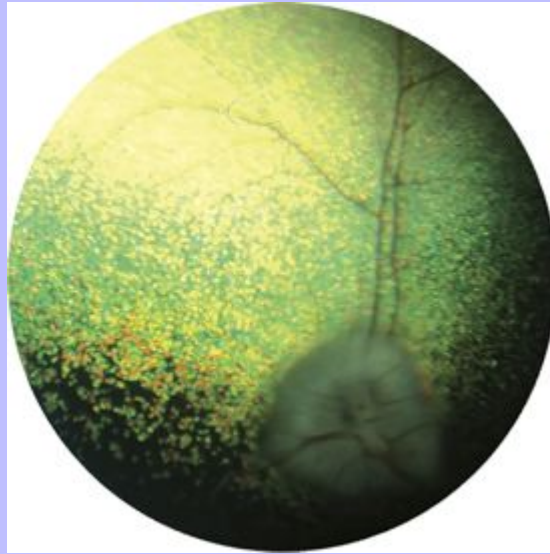

157

Figure 11-101 PRA in a 5-year-old Labrador retriever. Note the relatively bright tapetal reflection and the associated cataract.

158



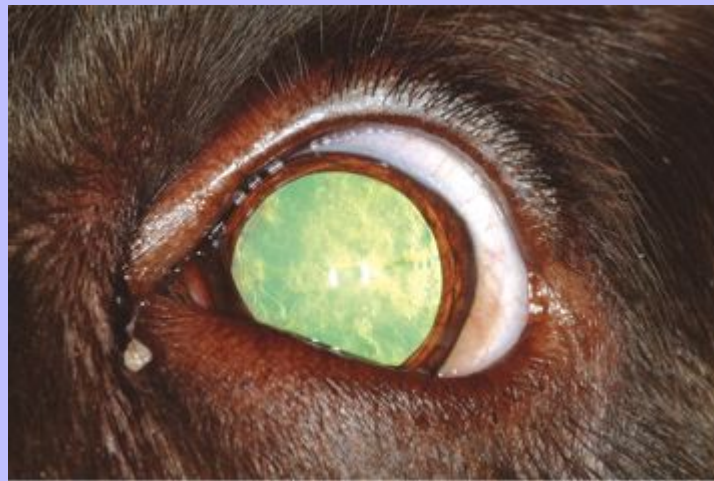

Color Atlas of Canine and Feline Ophthalmology

Figure 11-102 PRA in a 3-year-old Labrador retriever with hyperreflective tapetum, decreased blood vessels, and optic atrophy.

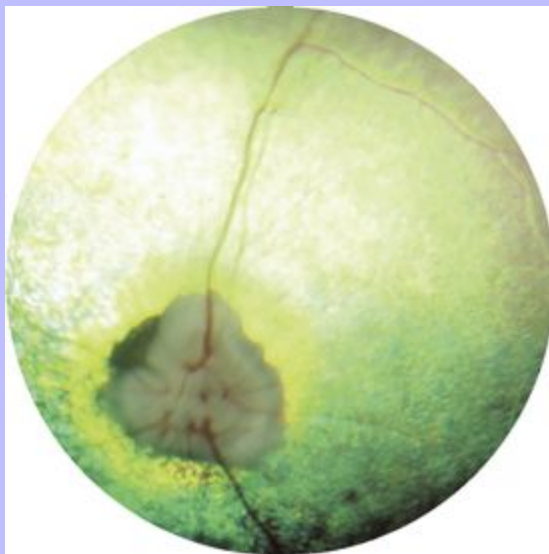

Figure 11-103 PRA in a 4-year-old Labrador retriever. Tapetal hyperreflectivity, notable color change around the optic nerve, and vessel attenuation are present.



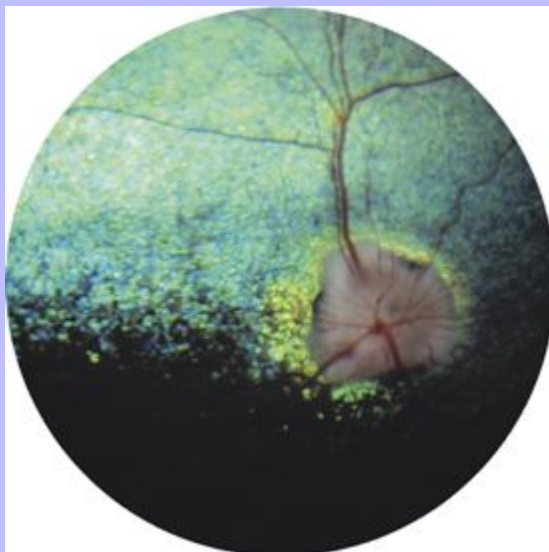

Color Atlas of Canine and Feline Ophthalmology

Figure 11-104 PRA in a 4-year-old Labrador retriever (same dog as shown in [Figure 11-103](#)). Peripheral tapetum with hyperreflectivity is shown, with altered reflectivity and vessel attenuation.



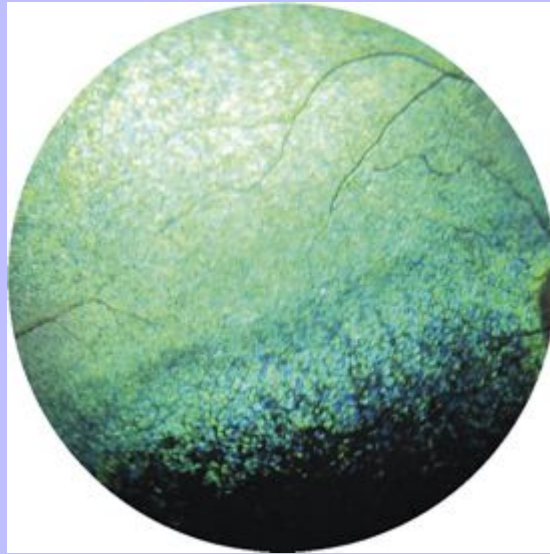

158

Figure 11-105 PRA in a 7-year-old golden retriever. Vessel attenuation, “boxcarring” of retinal vessels, and tapetal hyperreflectivity are visible.



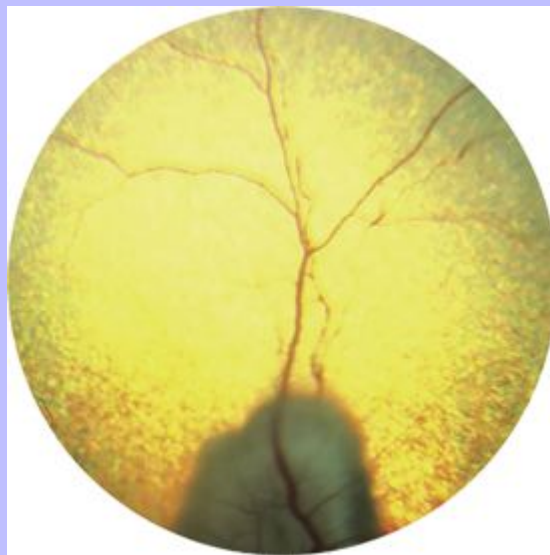

159

Figure 11-106 PRA in a pug. Tapetal hyperreflectivity and attenuated retinal vessels are visible.

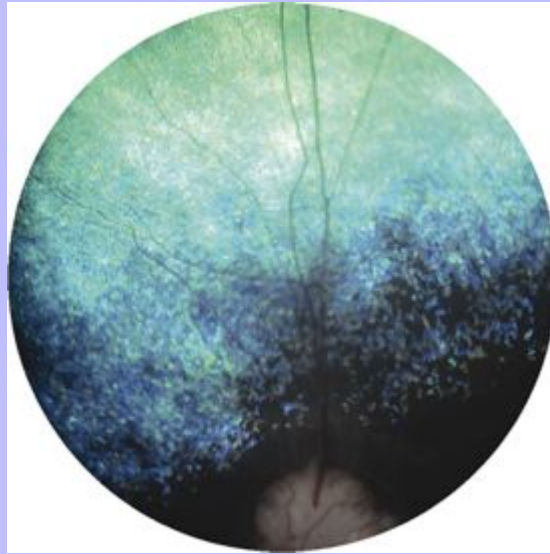

Figure 11-107 Early PRA in a cocker spaniel. Mild vascular attenuation and the beginning of peripheral tapetal hyperreflectivity are present.



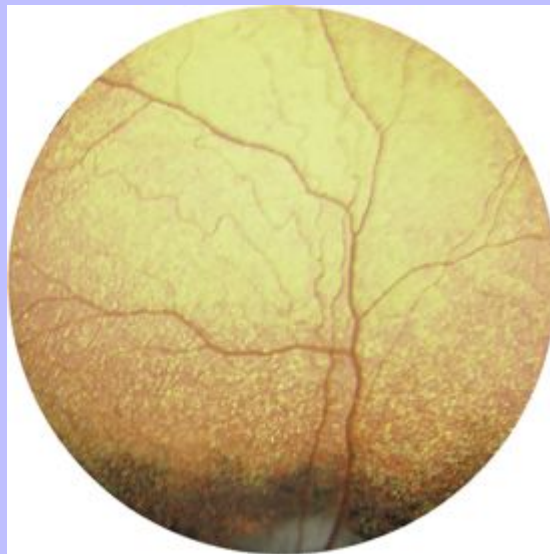

159

Figure 11-108 Advanced PRA in a springer spaniel. The photograph on the right was taken with less light exposure than the photograph on the left. Marked vessel attenuation, tapetal hyperreflectivity, and optic atrophy are present. Note how the appearance of the tapetum changes with the changes in the light intensity.

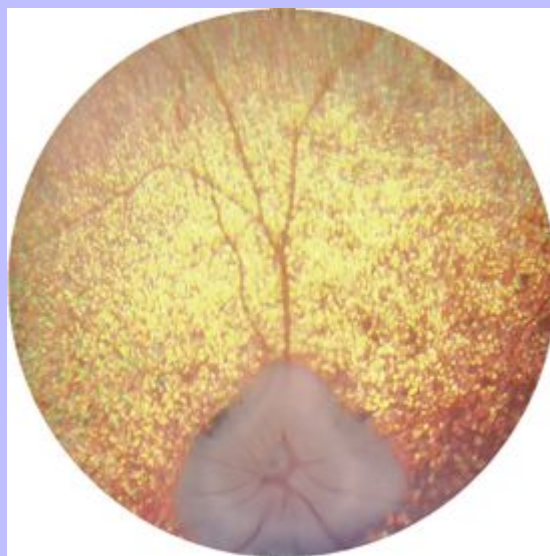

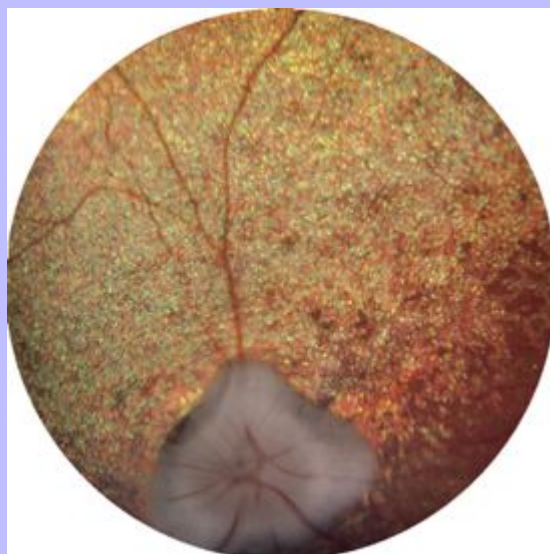

Color Atlas of Canine and Feline Ophthalmology

Figure 11-109 PRA in an American water spaniel. Note the tapetal hyperreflectivity superiorly and the color change in the band above the disc.



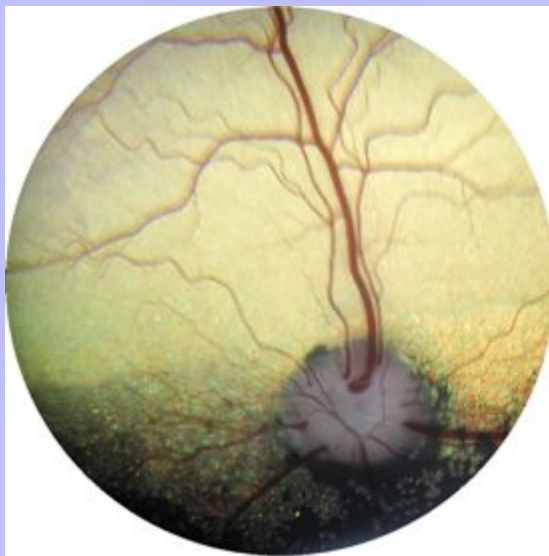

Figure 11-110 Advanced PRA in a 2-year-old miniature longhaired dachshund. Loss of myelin around disc, vessel attenuation, and tapetal hyperreflectivity are present.



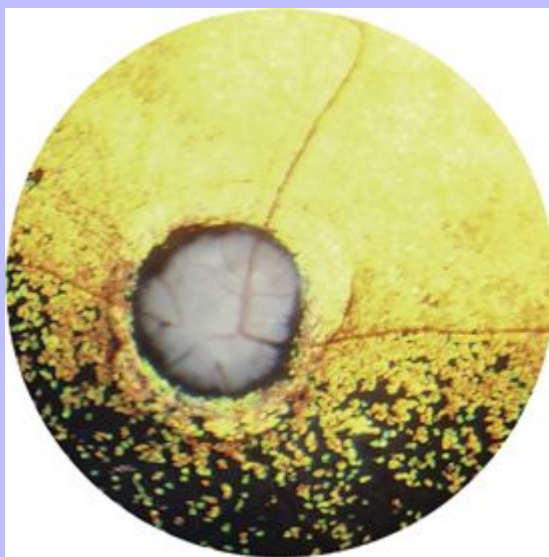

160

Figure 11-111 PRA in an 18-month-old miniature longhaired dachshund. Retinal vascular attenuation and hyperreflectivity in the periphery of the tapetum are present. This area actually looks darker in this photograph because of the angle of incident lighting. This effect is also visible with the indirect ophthalmoscope, depending on the angle of viewing.

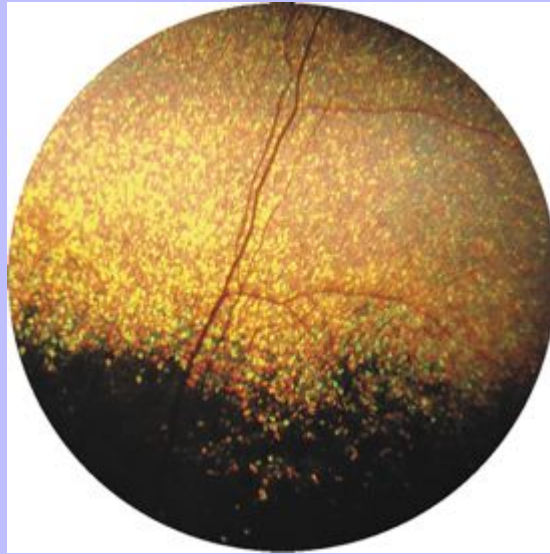

Figure 11-112 A-B **A**, PRA in a miniature schnauzer. Vascular attenuation is visible. **B**, PRA in the equatorial fundus of the same dog, but with more hyperreflectivity than at the posterior pole.

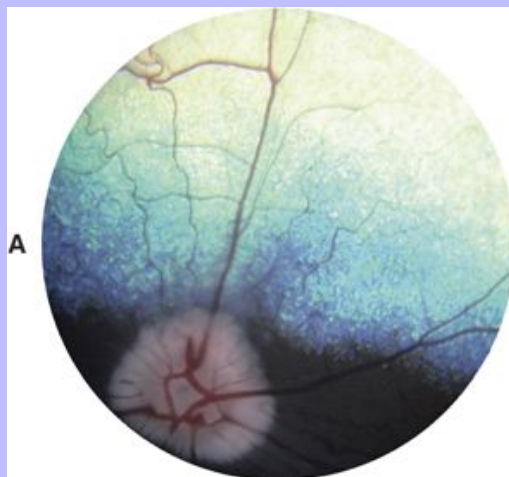

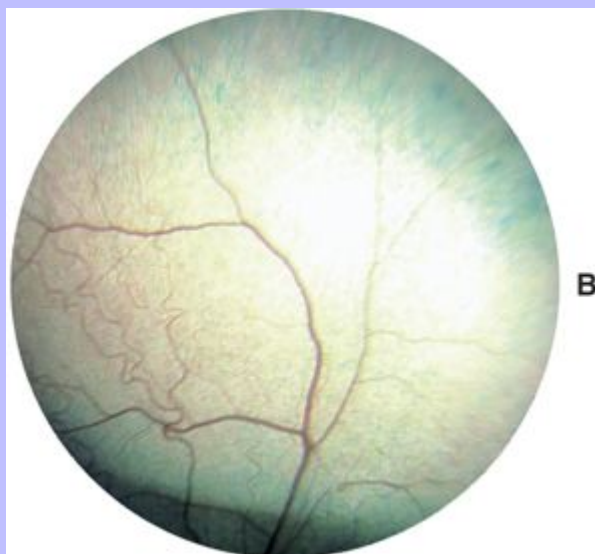

161

Figure 11-113 A-B PRA in a poodle. **A**, Right eye. Central and peripapillary hyperreflectivity are present in the tapetal fundus. **B**, Left eye. Note the hyperreflective tapetum, loss of retinal arterioles, and attenuation of retinal veins.

162



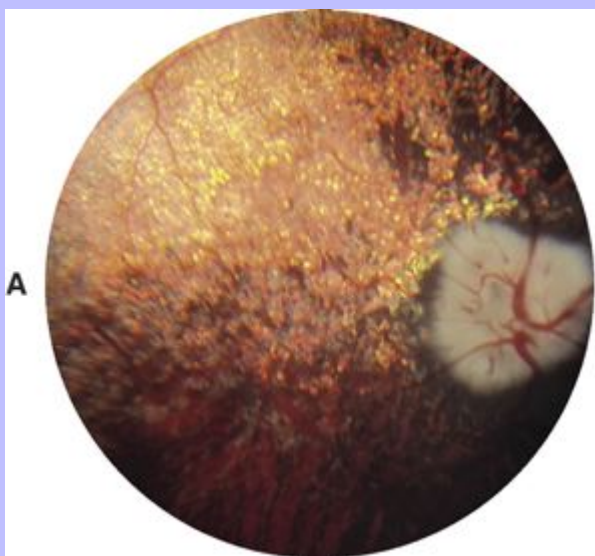

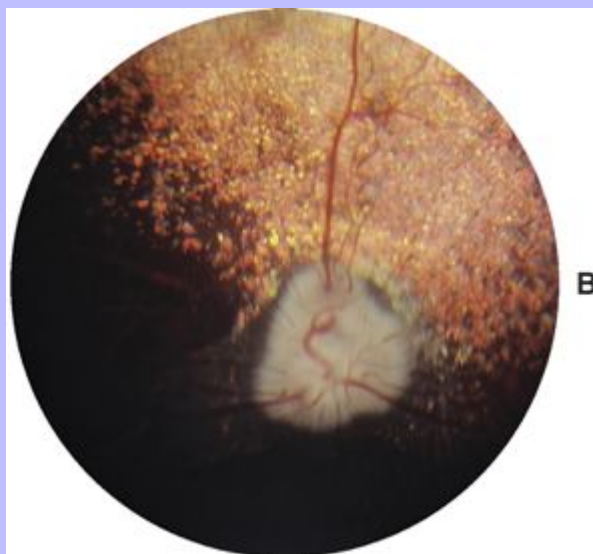

Figure 11-114 PRA in a poodle. Note the depigmentation and hyperpigmentation near the optic nerve. Vascular attenuation is present. The optic nerve is atrophic; myelin loss reveals the circular outline of the optic nerve head.



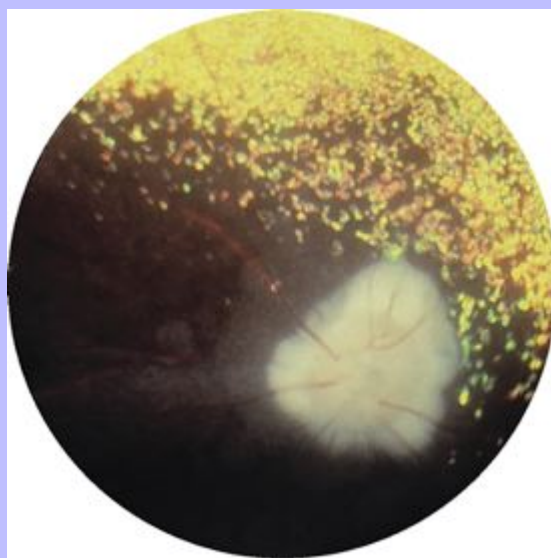

Color Atlas of Canine and Feline Ophthalmology

Figure 11-115 Early PRA in a 5-year-old poodle. Focal tapetal hyperreflectivity is visible in the periphery. This is the earliest ophthalmoscopic sign of progressive rod-cone degeneration-1 (PRCD-1) in a poodle.



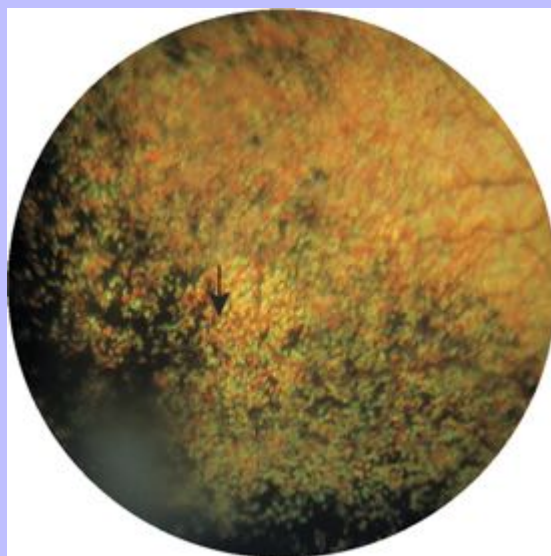

162

Figure 11-116 PRA in a poodle. Note the segmental hyperreflectivity in the peripheral tapetum.

163



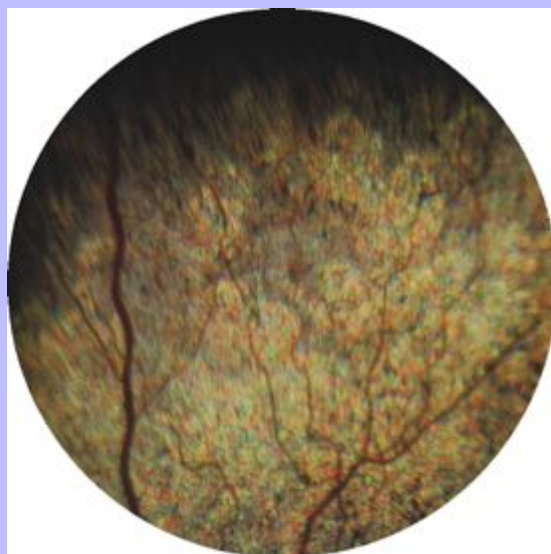

Color Atlas of Canine and Feline Ophthalmology

Figure 11-117 PRA in a poodle. The photograph is underexposed; despite this, note the marked tapetal reflectivity. The ridged (striped) effect represents the appearance of choroidal vessels through thinned retina. Vascular attenuation is also present.

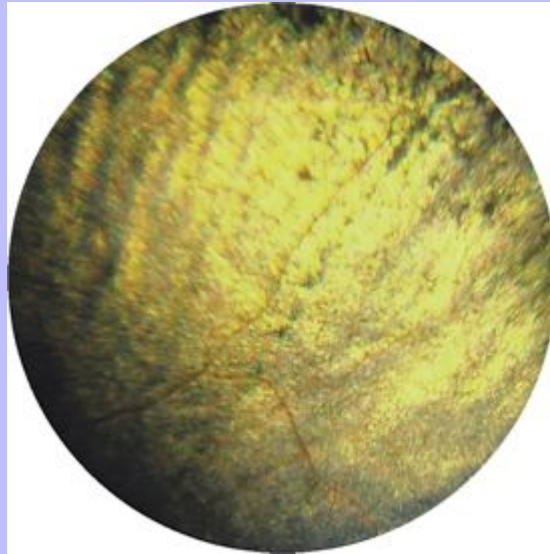

Figure 11-118 PRA in a Portuguese water spaniel. A hyperreflective horizontal band is present adjacent to the disc; diffuse hyperreflectivity is present in the rest of the tapetum.



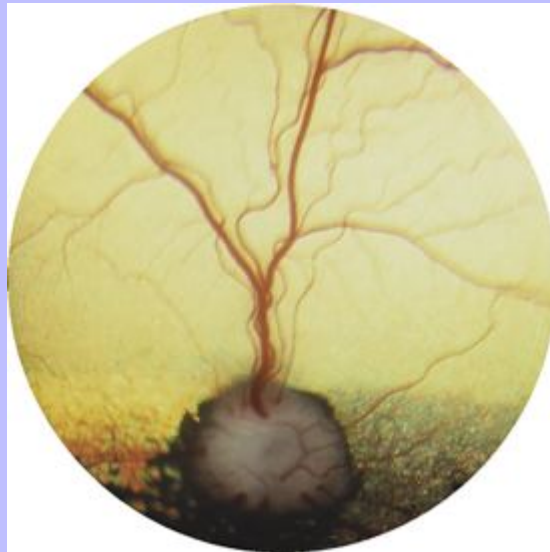

Color Atlas of Canine and Feline Ophthalmology

Figure 11-119 Retinal degeneration in a 5-year-old mixed-breed dog. Note the patchy variability in the yellow color of the tapetum and caliber variations in the retinal arterioles.



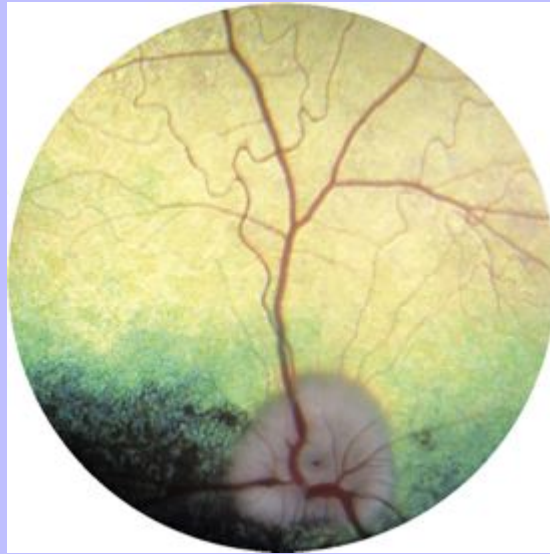

163

Figure 11-120 PRA in a Tibetan terrier. Tapetal hyperreflectivity and vascular attenuation are present.



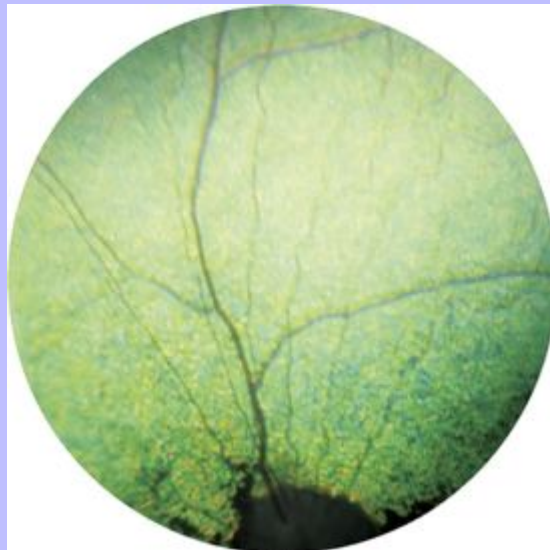

164

Color Atlas of Canine and Feline Ophthalmology

Figure 11-121 Advanced PRA in a Tibetan terrier. Vessel attenuation, tapetal hyperreflectivity, and optic atrophy are present.

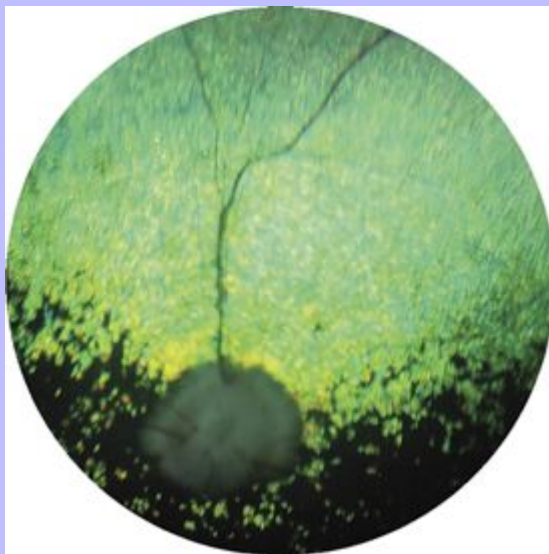

Figure 11-122 Advanced PRA in a Tibetan terrier. Note the tapetal hyperreflectivity and ridging (striping) caused by choroidal vessels showing through a thinned retina.



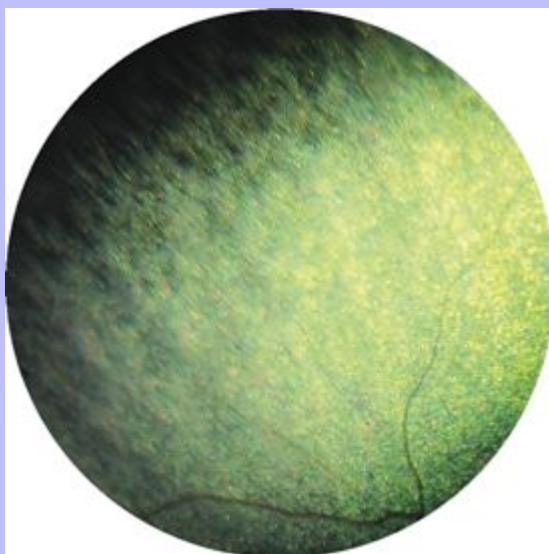

Color Atlas of Canine and Feline Ophthalmology

Figure 11-123 Central PRA (CPRA) in a briard. CPRA is an RPE dystrophy, and foci of lipofuscin can be seen in the RPE as golden brown spots. This disease is similar to retinopathies caused by vitamin E deficiency.

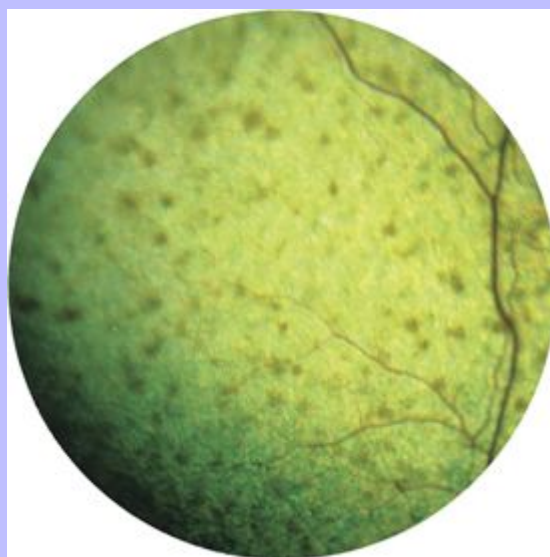

164

11.4.2 Progressive Retinal Atrophy and the Nontapetum

165

Figure 11-124 Schematic diagram of retinal degeneration (here shown as a focal lesion) in the nontapetal fundus. The RPE responds to overlying retinal degeneration by undergoing variable degrees of depigmentation and RPE cell hypertrophy and hyperplasia with nests of cells with increased pigmentation.



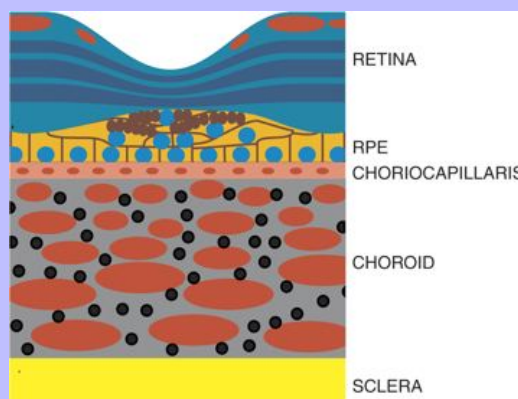

Color Atlas of Canine and Feline Ophthalmology

Figure 11-125 PRA in a cocker spaniel. RPE depigmentation and focal areas of pigment proliferation are present within the level of the RPE.

Figure 11-126 PRA in a Labrador retriever. Note the depigmentation and hyperpigmentation in the nontapetum.



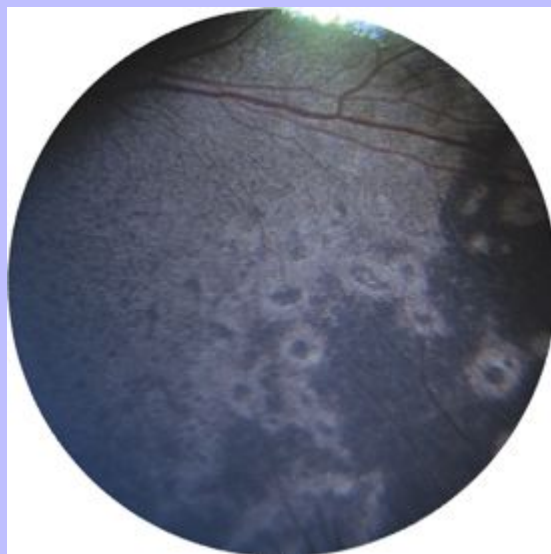

165

Figure 11-127 PRA in a 4-year-old Labrador retriever. Note the depigmentation and hyperpigmentation in nontapetum.

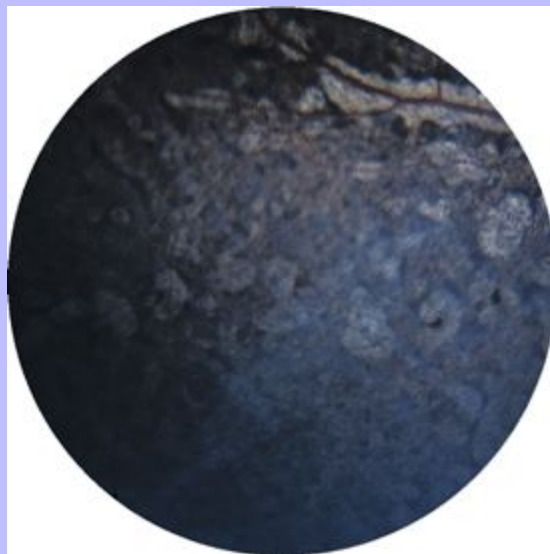

Figure 11-128 PRA in a pug. Depigmentation and hyperpigmentation in the nontapetum and “ghost” vessels (vessels through which blood no longer flows) are present.



Figure 11-129 Advanced PRA in a miniature longhaired dachshund. A ghost vessel, RPE depigmentation, and pigment clumping are visible.

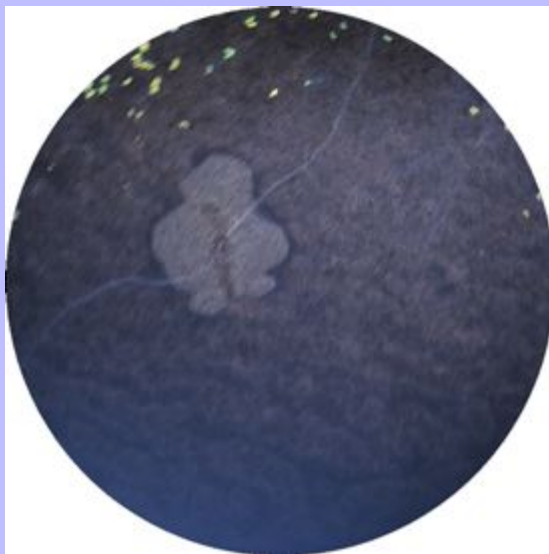

Figure 11-130 PRA in a 6-year-old rottweiler. Diffuse patches of RPE depigmentation (reduced pigment) and areas of increased pigmentation in the nontapetum are present.



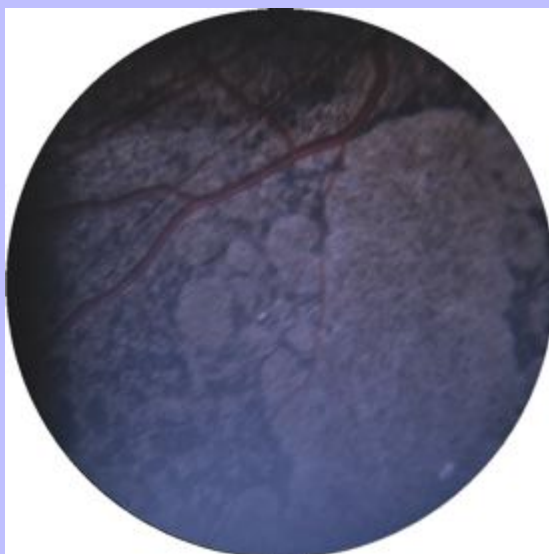

166

Figure 11-131 PRA in a poodle. Splotchy depigmentation and hyperpigmentation are present, with ghost vessels in the nontapetum; also present is multifocal retinal hemorrhage of unknown cause.

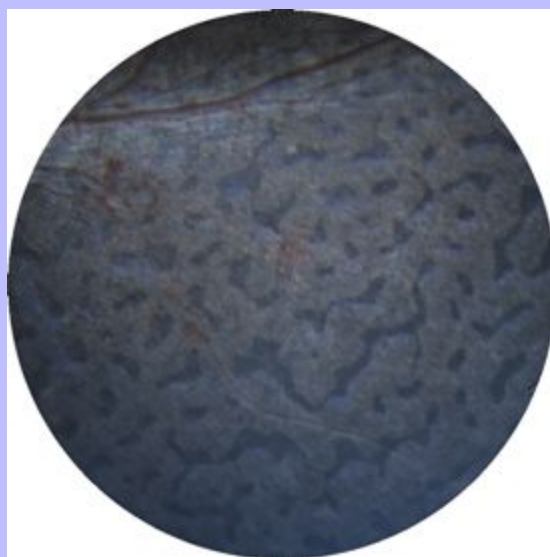

Figure 11-132 PRA in a mixed-breed dog. Depigmentation and hyperpigmentation are present in the nontapetum.

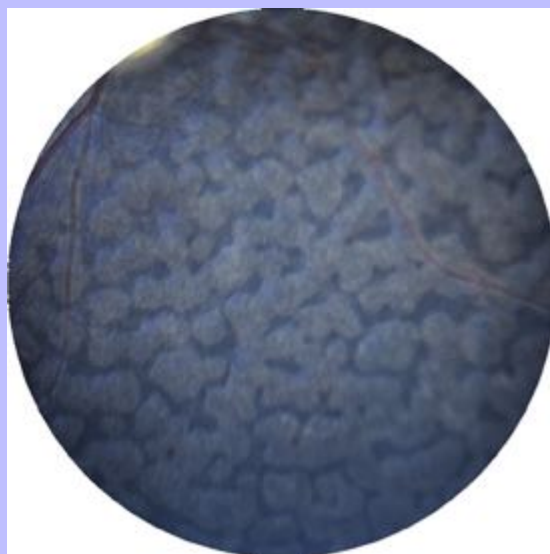

Figure 11-133 PRA in a poodle. Vascular loss and foci of depigmentation accentuated around the vessels are present.



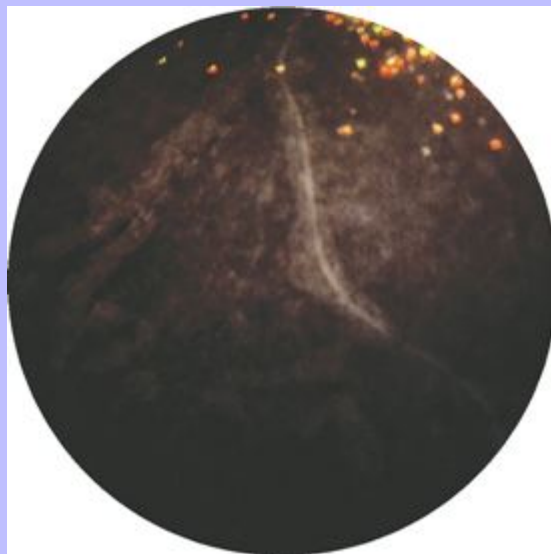

Figure 11-134 PRA in a poodle. Depigmentation of the RPE in the nontapetum reveals choroidal vessels.



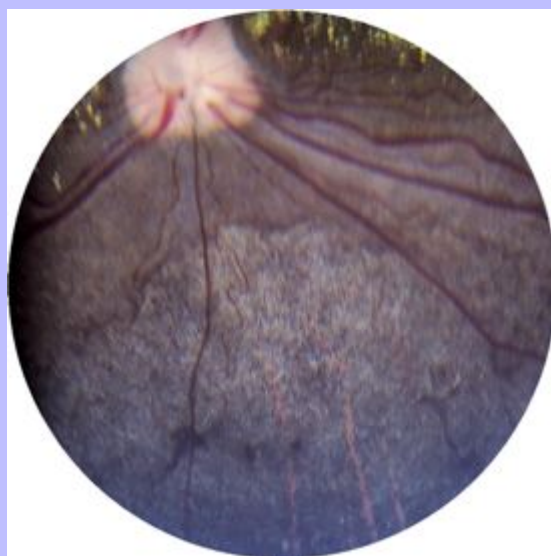

167

Figure 11-135 PRA in a poodle. Note the patchy depigmentation and white foci with focal hyperpigmentation.

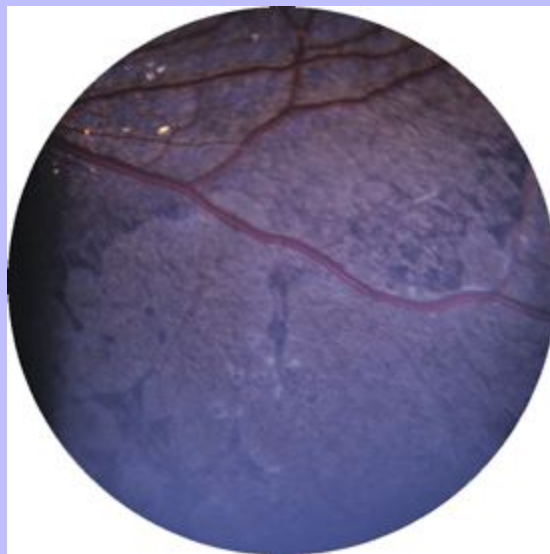

Figure 11-136 PRA in the same poodle as shown in [Figure 11-135](#). Focal depigmentation, hyperpigmentation, and white foci are present.



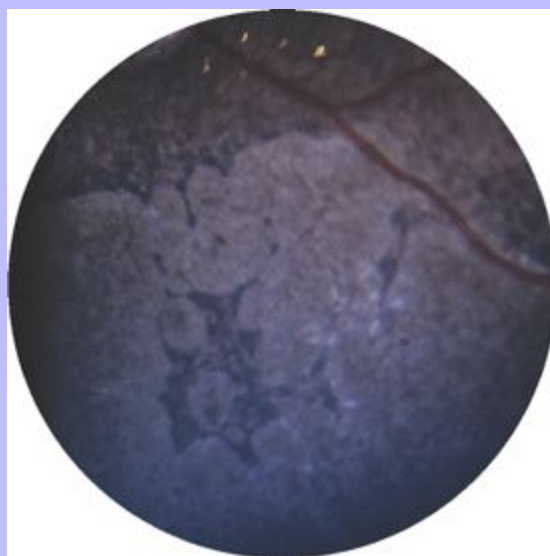

Color Atlas of Canine and Feline Ophthalmology

Figure 11-137 PRA in a Portuguese water spaniel. Depigmentation reveals choroidal vessels and small foci of hyperpigmentation.

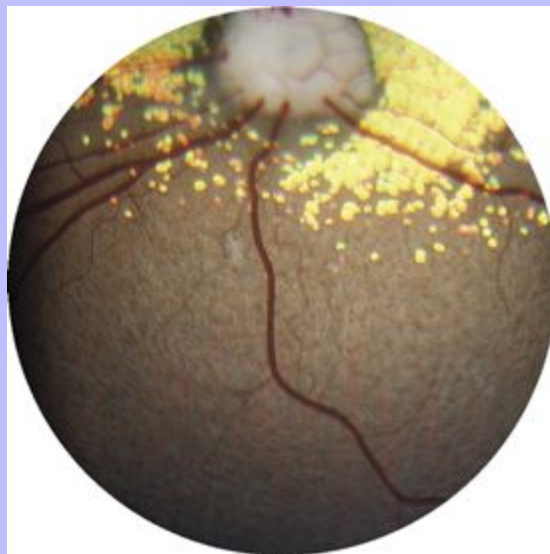

Figure 11-138 PRA in a Tibetan terrier. Arteriolar attenuation and depigmentation of the choroid are present.



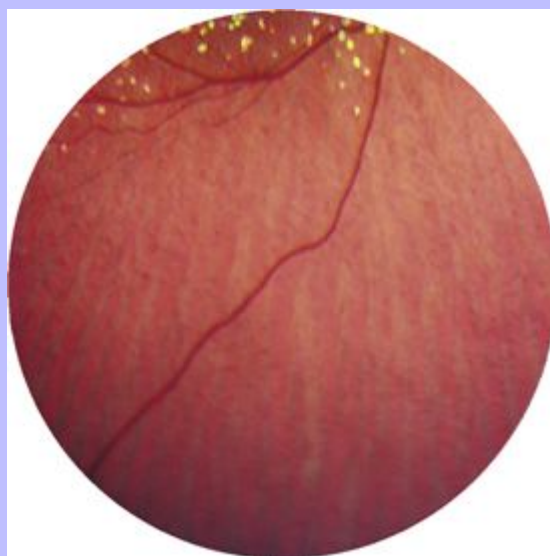

168

Figure 11-139 PRA in an English pointer. An atrophic disc and attenuated retinal vessels in a subalbinotic fundus are present.

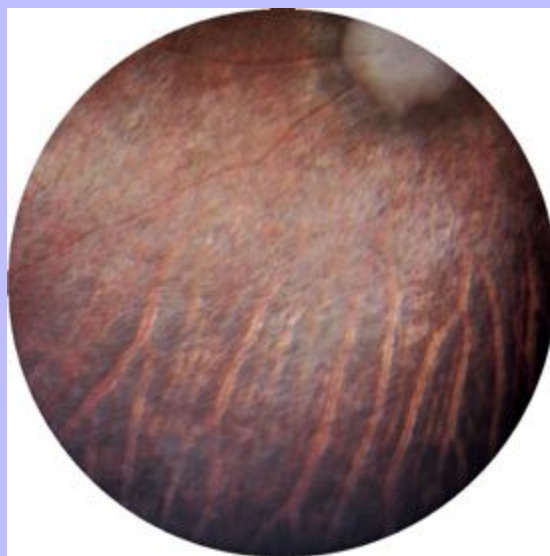

Figure 11-140 PRA in a 5-year-old mixed-breed dog. Note depigmentation in the nontapetum.

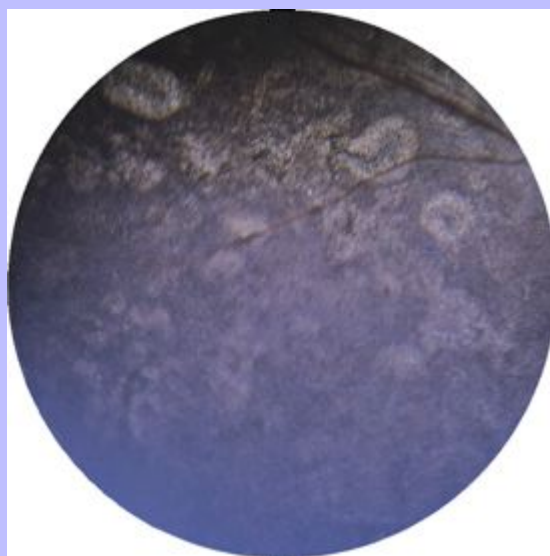

Figure 11-141 PRA in a mixed-breed dog. Note the depigmentation and hyperpigmentation in the nontapetum.



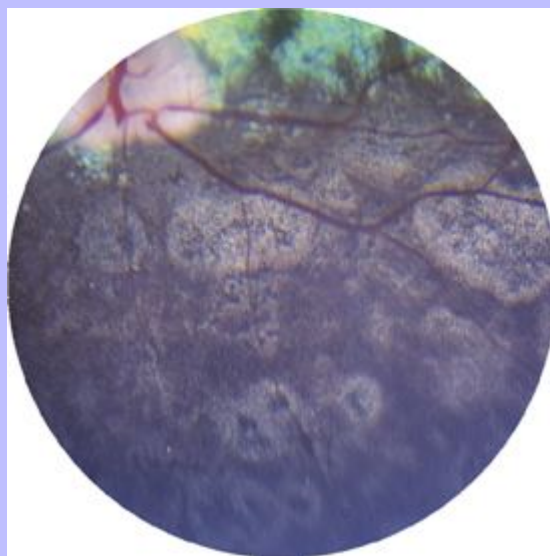

169

11.5 FELINE PROGRESSIVE RETINAL ATROPHY

170

In dogs diffuse retinal degeneration is usually diagnosed as PRA, implying a hereditary basis. PRA has been described in several breeds of cats, but ophthalmoscopically, end-stage taurine deficiency mimics end-stage PRA. If these two diseases cannot be separated, the catch-all term *retinal degeneration* is used. Another important cause of retinal degeneration in cats is associated toxicity from systemically administered enrofloxacin (and possibly other quinolones).

Figure 11-142 PRA in a cat. Attenuated retinal vessels and a hyperreflective tapetum are present.



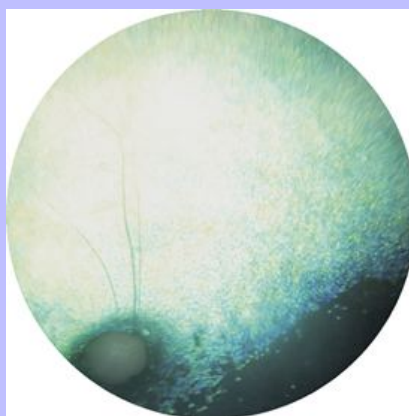

Color Atlas of Canine and Feline Ophthalmology

Figure 11-143 Retinal degeneration in a cat. Tapetal hyperreflectivity is present, and the blood vessels have all but disappeared.



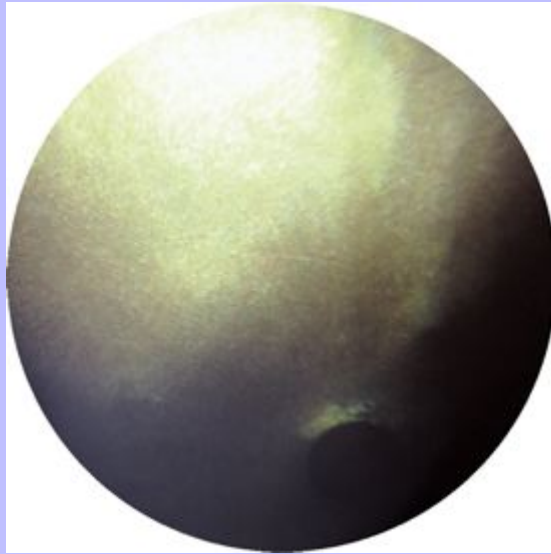

170

Figure 11-144 Retinal degeneration in a cat. Blood vessel diameter is decreased, and tapetal hyperreflectivity is present. An incidental finding is the presence of blood vessels running through the optic disc.

171



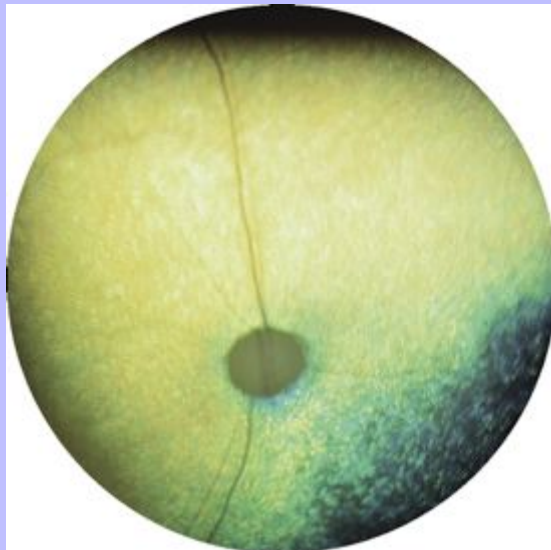

Color Atlas of Canine and Feline Ophthalmology

Figure 11-145 Retinal degeneration in a cat. Tapetal hyperreflectivity, almost complete disappearance of blood vessels, and optic atrophy are present.

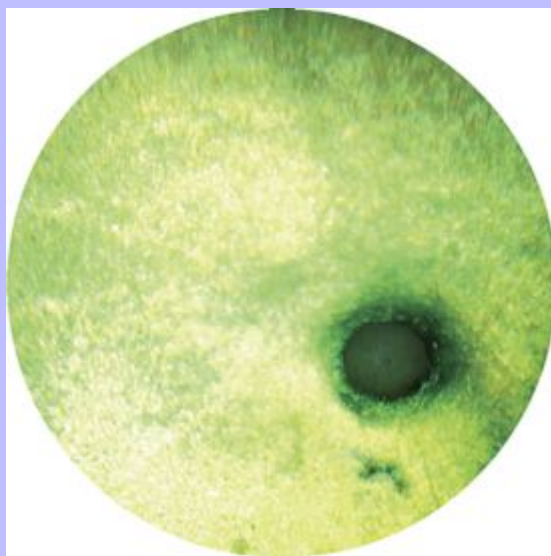

Figure 11-146 Retinal degeneration in a cat, with tapetal hyperreflectivity, vascular attenuation, and optic atrophy.



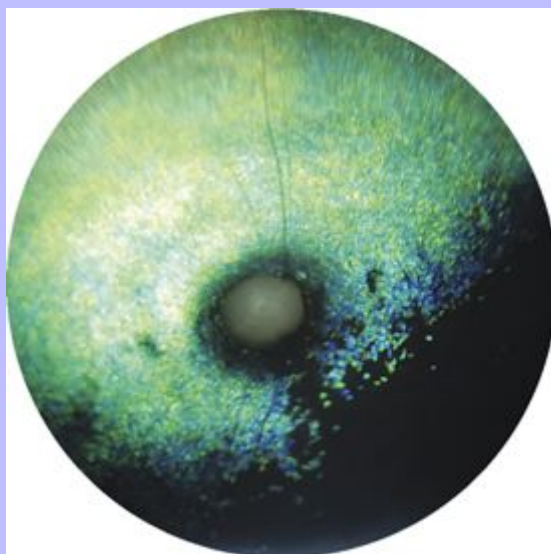

Color Atlas of Canine and Feline Ophthalmology

Figure 11-147 Abyssinian with late PRA, with advanced tapetal hyperreflectivity, vascular attenuation, and optic atrophy.



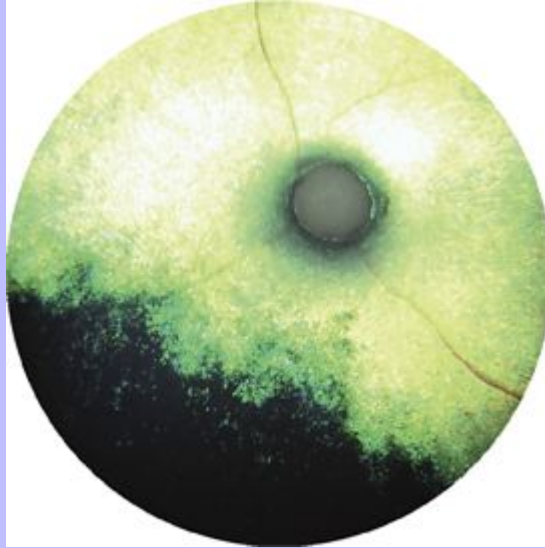

171

11.6 CANINE SUDDEN ACQUIRED RETINAL DEGENERATION

172

Sudden acquired retinal degeneration (SARD) is a condition involving acute widespread photoreceptor death in dogs. Vision is lost rapidly—over a few days to weeks—with little obvious evidence of reduced rod versus cone function. Dogs are usually middle aged, of any breed or mix, and often have a history of hyperadrenocorticism-like signs: polyuria-polydipsia and especially polyphagia. The retinal examination is usually normal, but electroretinographic tracings are flat. The condition has no known cause and no known treatment. With time, retinas of dogs with SARD resemble those of dogs with end-stage PRA.

Figure 11-148 Normal-appearing retina in a dog with SARD. The dog was acutely blind with an extinguished electroretinogram.



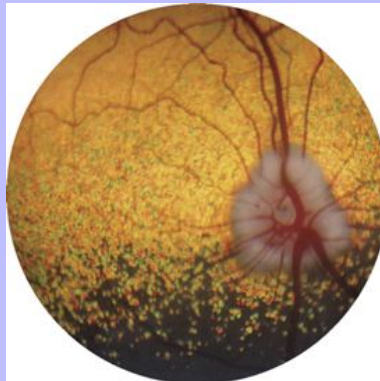

Color Atlas of Canine and Feline Ophthalmology

Figure 11-149 Normal looking retina in a dog with SARD. The dog was acutely blind with an extinguished electroretinogram.

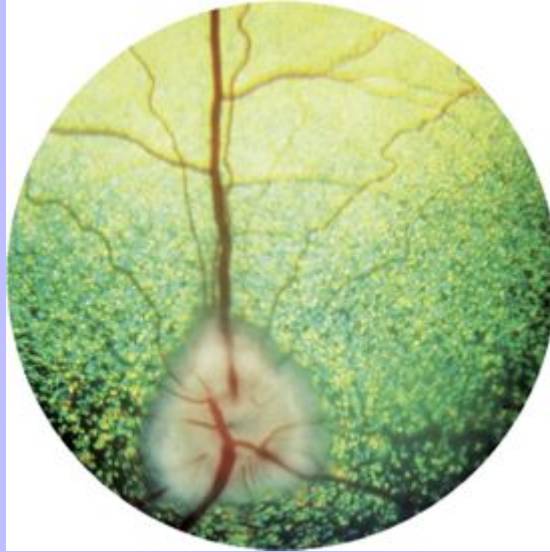

Figure 11-150 Golden retriever with SARD. A focal area of retinal edema and flat detachment (arrows), which is unusual in SARD cases, is shown. The dog went blind 4 days before photographs were taken and was acutely blind with an extinguished electroretinogram. Whether the edema is related to SARD is unclear.

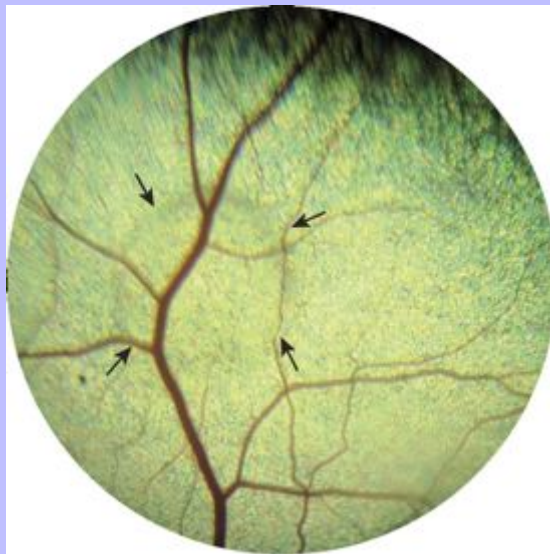

Figure 11-151 Foci of retinal edema in the nontapetum in the same golden retriever as shown in [Figure 11-150](#).

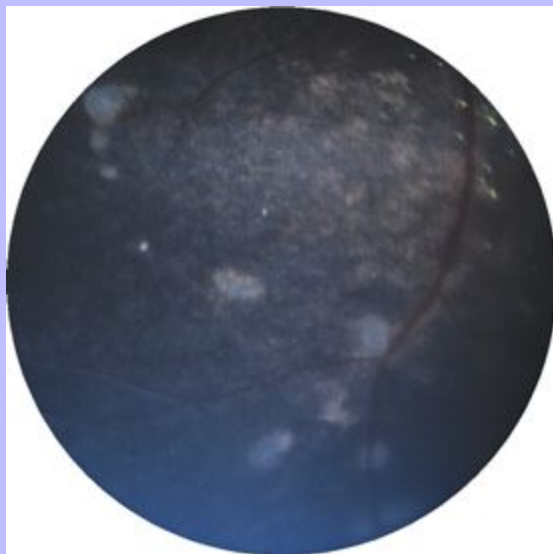

Figure 11-152 Fox terrier with a chronic history of SARD, with optic atrophy and attenuated vessels.



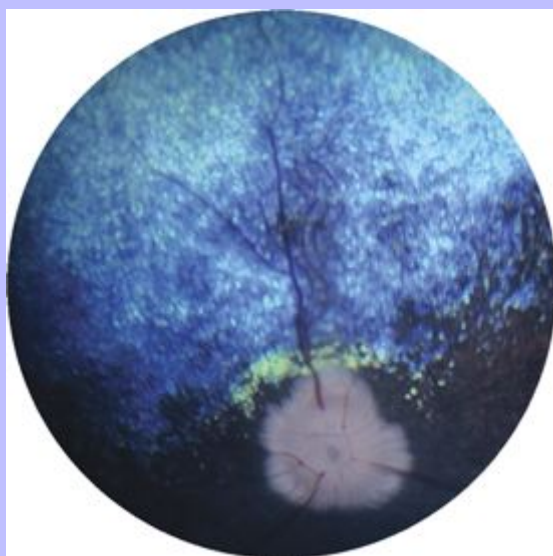

Color Atlas of Canine and Feline Ophthalmology

11.7 FELINE CENTRAL RETINAL DEGENERATION

Figure 11-153 Feline central retinal degeneration (FCRD). A hyperreflective zone is visible at this light intensity as a discoloration in the area centralis of a cat with an early FCRD lesion. FCRD is caused by taurine deficiency and involves the loss of cones first, then rods. Because the area centralis has the highest density of cones in the cat, ophthalmoscopic changes are first seen as retinal thinning (hyperreflective tapetum) in this area. With continued taurine deficiency, the entire retina becomes degenerative, resembling end-stage PRA.

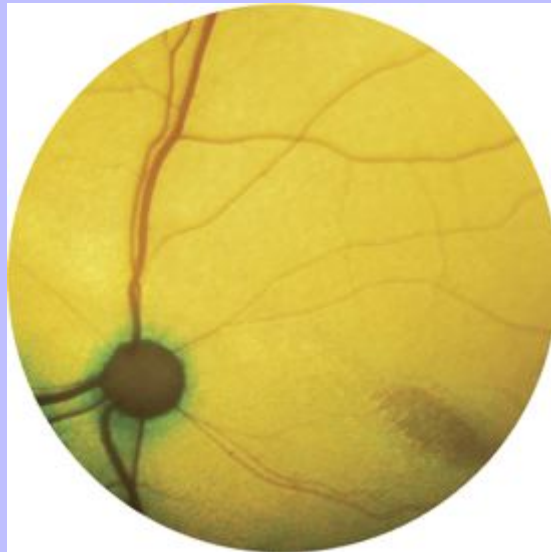

Figure 11-154 Area centralis hyperreflectivity in a cat with FCRD, photographed at low flash intensity to highlight contrast with the surrounding tapetum.



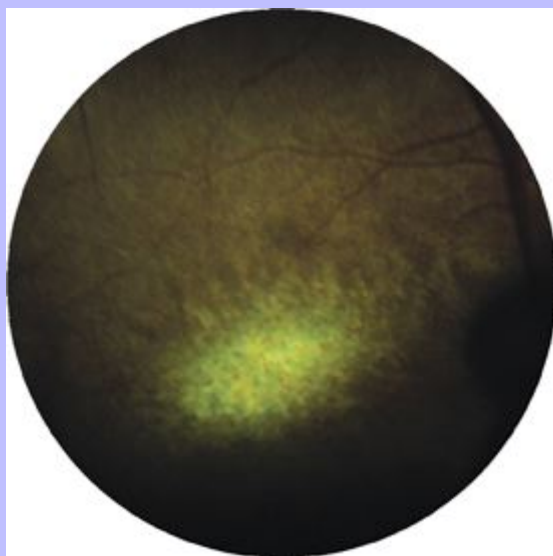

173

Figure 11-155 Hyperreflective zone in the area centralis of a cat with taurine deficiency.



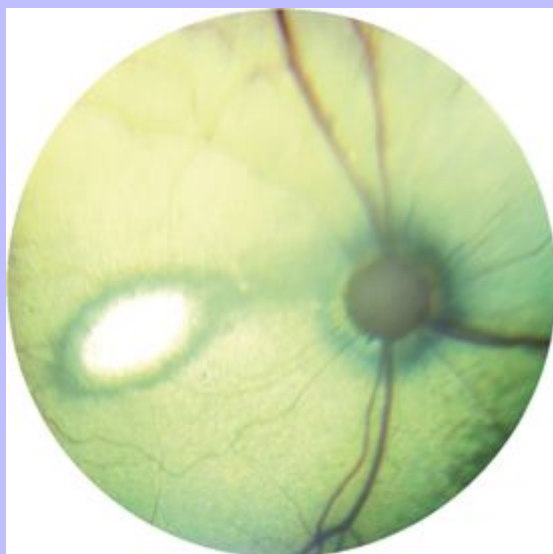

174

Color Atlas of Canine and Feline Ophthalmology

Figure 11-156 Bilateral FCRD in a Siamese cat. Note the nearly symmetric bands of hyperreflectivity that run above the optic disc. **A**, Right eye. **B**, Left eye.



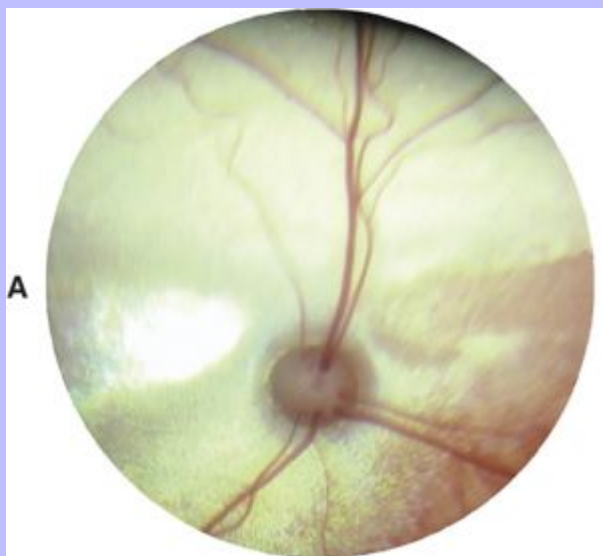

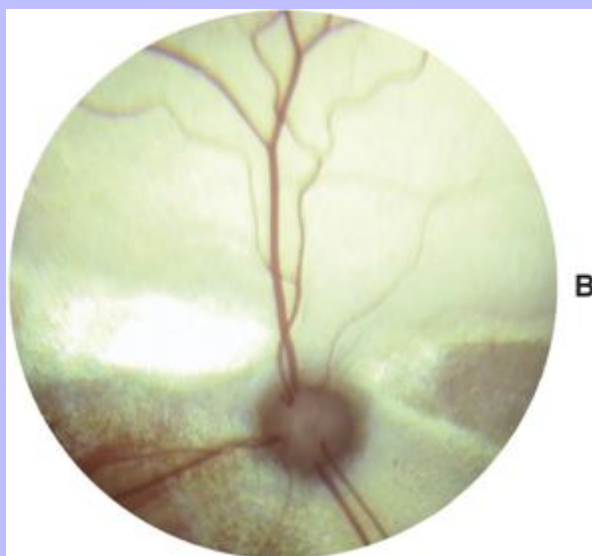

174

Figure 11-157 A-B Variation in appearance of central band of retinal degeneration in a cat with FCRD. Depending on the incident lighting from the camera or ophthalmoscope the degenerate central zone may appear light or dark. Photographs are from the **A**, right and **B**, left eyes.



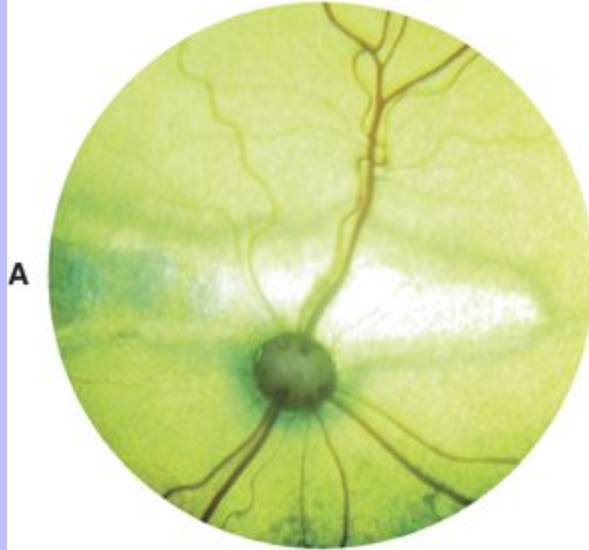

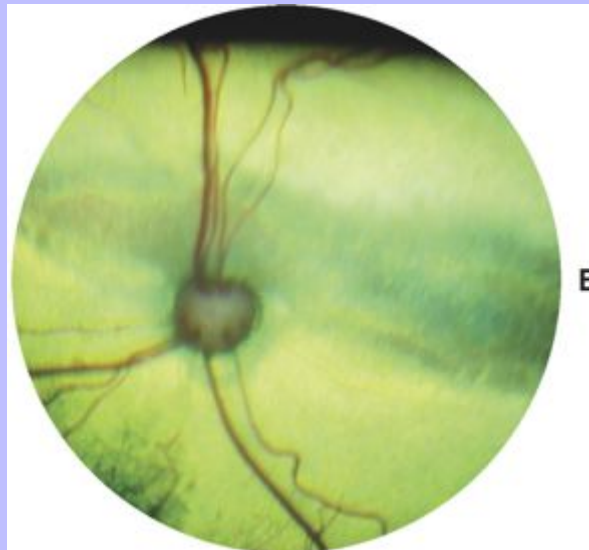

Color Atlas of Canine and Feline Ophthalmology

Figure 11-158 Advanced taurine deficiency in a cat. Retinal vessels are totally absent, and the entire tapetal fundus is hyperreflective (retina is degenerate). This cannot be distinguished ophthalmoscopically from any other advanced retinal degeneration.

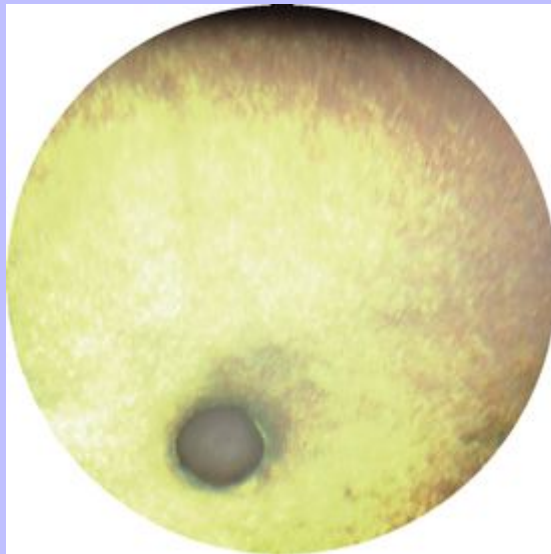

Figure 11-159 Oval hyperreflective chorioretinal scar above the optic nerve of a cat. This condition is not a result of taurine deficiency.



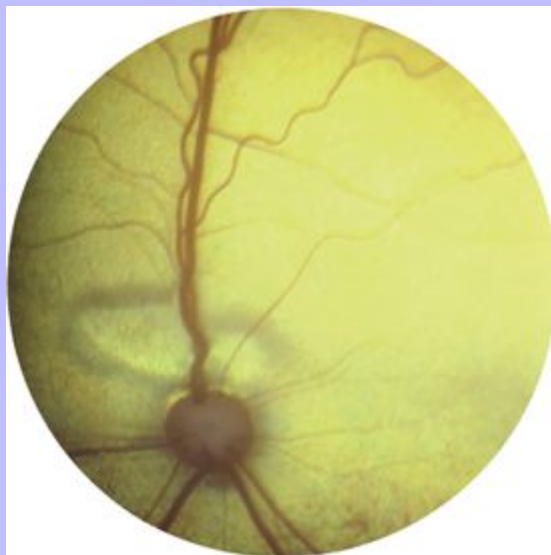

175

Figure 11-160 Retinal dysplasia. The most typical presentation is of folds in the outer part of the retina that appear as linear or dotlike areas of reduced reflectance in the tapetal fundus and white or gray foci in the nontapetal fundus.



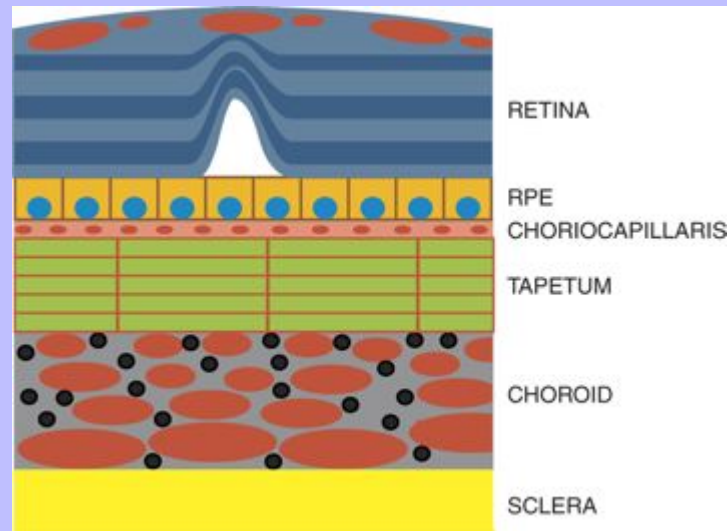

Color Atlas of Canine and Feline Ophthalmology

Figure 11-161 Histopathologic specimen of retinal dysplasia (hematoxylin-eosin [H & E] stain). A retinal fold or rosette thickens the retina. Retinal dysplasia is the maldevelopment of the retina in utero or early in life. Retinal dysplasia includes photoreceptor dysplasias, retinal folds, large geographic areas of maldeveloped retina, and retinal nonattachments or detachments. Many retinal dysplasias are inherited in dogs, and clinical signs range from none to blindness. Retinal dysplasia can also result from intrauterine retinal inflammation (canine herpesvirus, feline panleukopenia virus) and damage to the developing retina from radiation (x-rays).



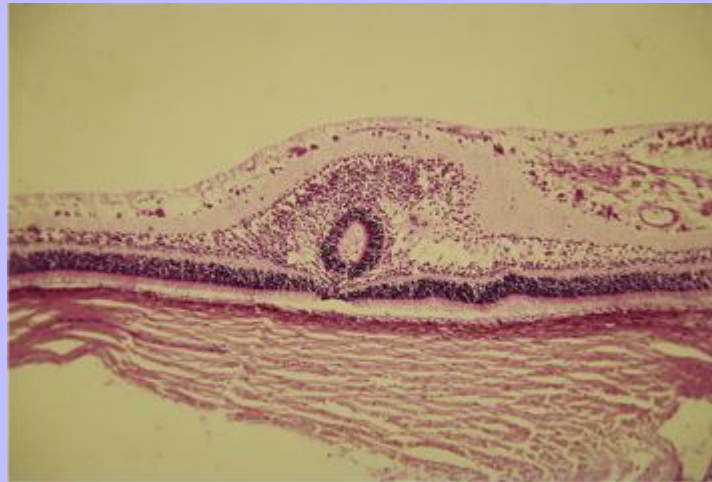

Figure 11-162 Australian shepherd with retinal folds or dysplasia (gray streaks in the tapetal fundus [arrows]).

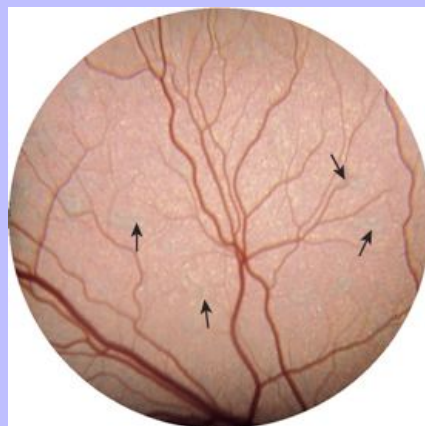

Figure 11-163 Focal retinal folds (retinal dysplasia) visible as linear and Y-shaped streaks.

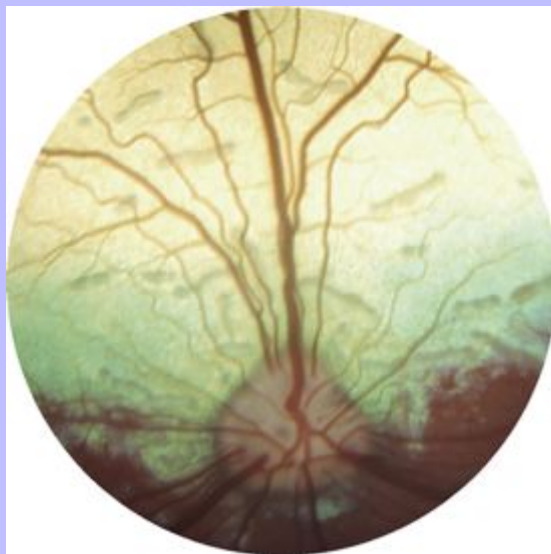

Figure 11-164 Retinal dysplasia. Note dotlike and linear retinal folds.



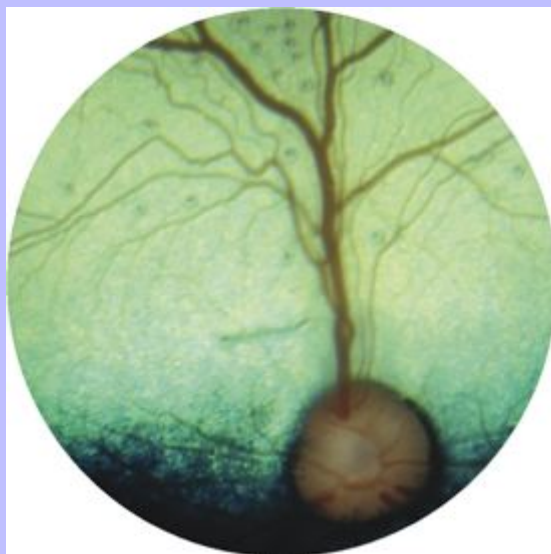

Color Atlas of Canine and Feline Ophthalmology

Figure 11-165 Retinal folds, visible as linear and Y-shaped streaks.

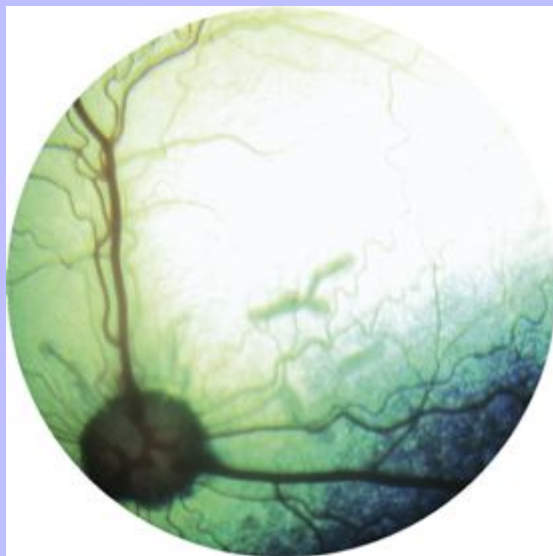

Figure 11-166 Retinal folds, visible as linear and Y-shaped streaks, in tapetal and nontapetal fundus in a springer spaniel.



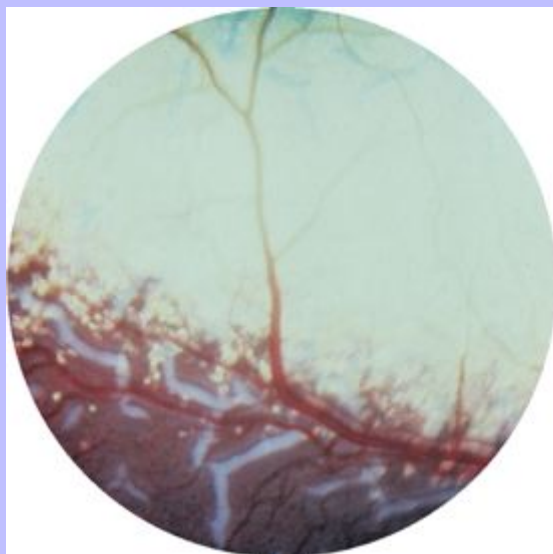

177

Figure 11-167 Retinal dysplasia in a golden retriever, visible as multifocal circular areas in the tapetum.

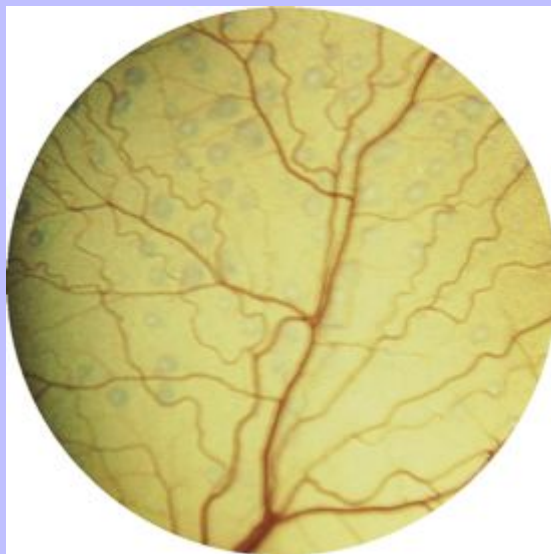

Figure 11-168 Retinal dysplasia, visible as multifocal circular areas in the tapetum.



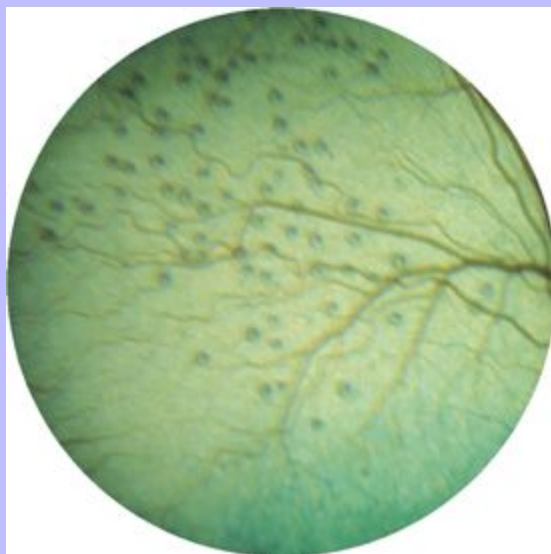

Color Atlas of Canine and Feline Ophthalmology

Figure 11-169 Retinal dysplasia in a fox terrier. Multiple circular retinal folds are evident. Vision was not detectably affected.

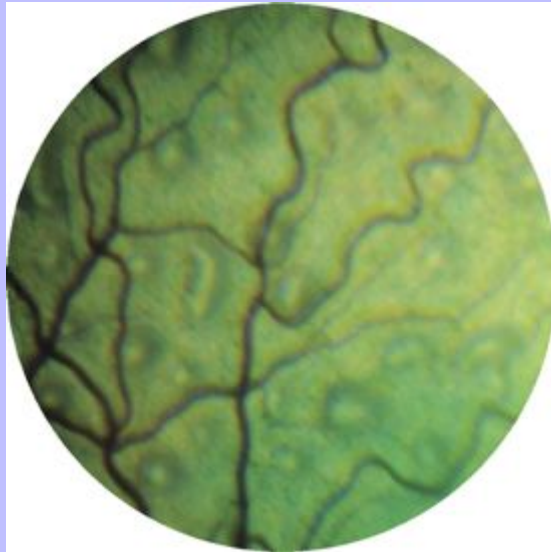

Figure 11-170 Retinal folds, visible as linear and Y-shaped streaks (*arrows*), in the tapetum of an American cocker spaniel.



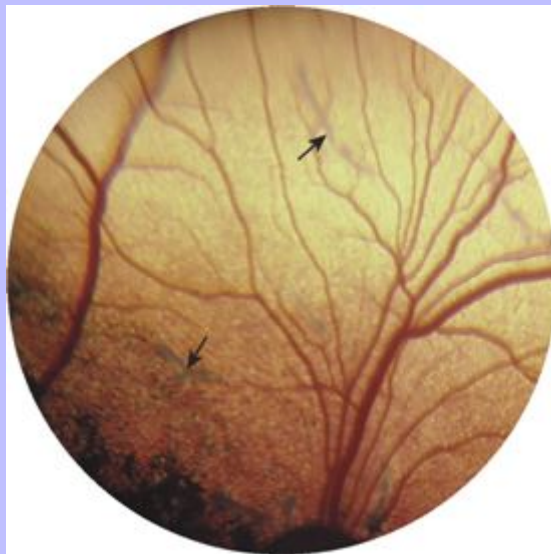

178

Figure 11-171 Retinal folds, visible as linear and Y-shaped streaks, in the nontapetal fundus of an American cocker spaniel. This is the same dog as shown in [Figure 11-170](#).

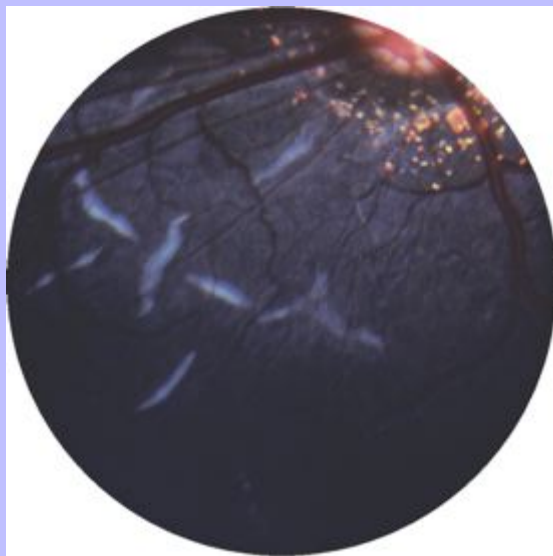

Figure 11-172 Tapetal retinal folds, visible as green dots and linear streaks, in an Akita.

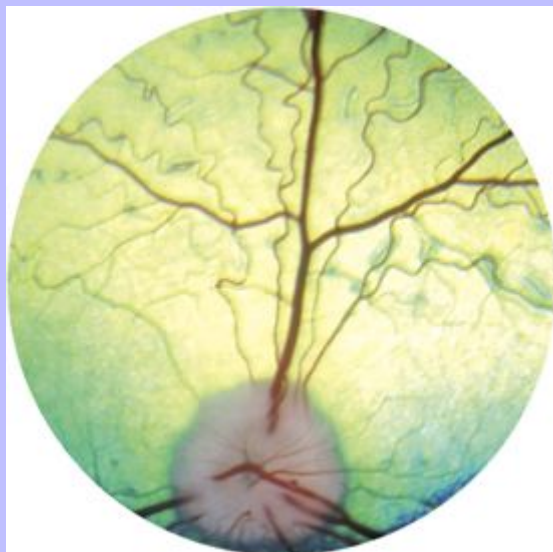

Figure 11-173 Retinal folds, visible as linear streaks, in the tapetum.

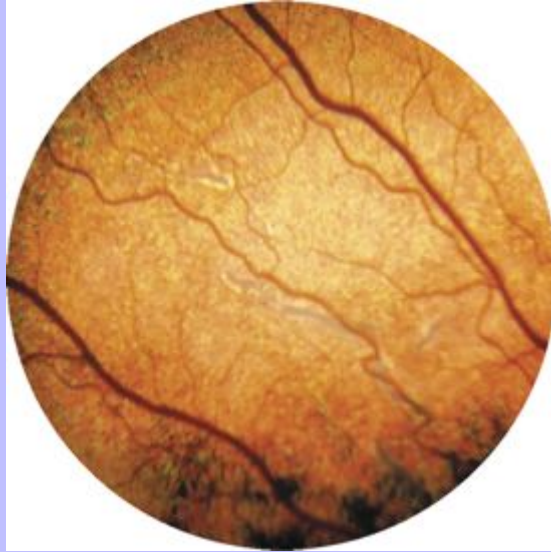

Figure 11-174 Retinal folds, visible as linear and Y-shaped streaks, in the peripheral tapetum.



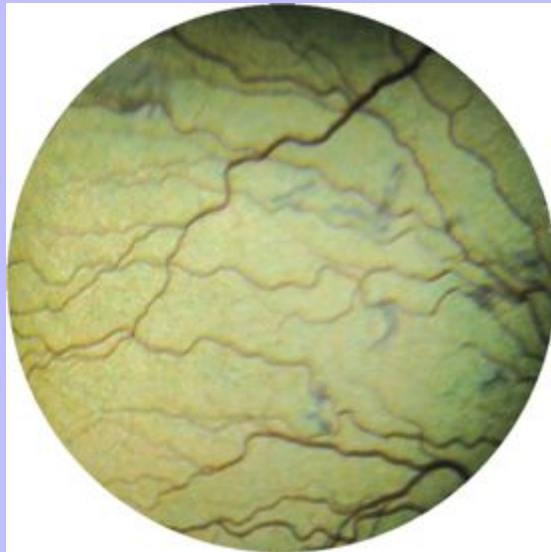

179

Figure 11-175 Labrador retriever puppy with inherited chondrodysplasia and multiple ocular anomalies. Labrador retrievers often have cataracts and retinal nonattachment or detachment. It is postulated that heterozygotes for this gene have geographic retinal dysplasia and no skeletal abnormalities.



Figure 11-176 Retinal dysplasia in a field-trial Labrador retriever. Lesions are more geographic and usually occur superior to the optic nerve. Retinal folds and foci of degeneration (increased reflectivity, yellow color change, and pigment proliferation in the RPE) are seen.

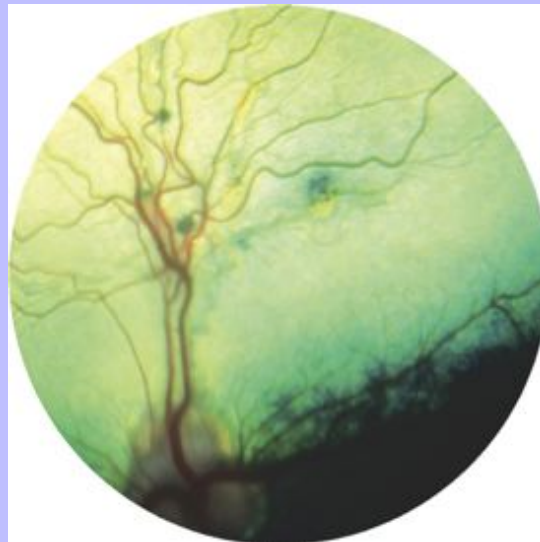

Figure 11-177 Retinal dysplasia superior to disc in a field-trial Labrador retriever.

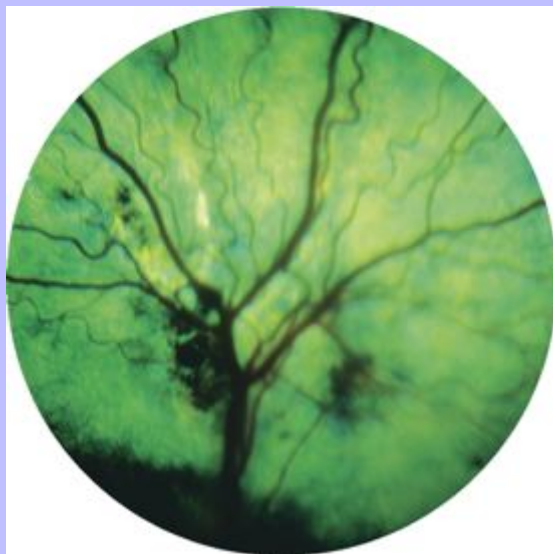

Figure 11-178 Geographic retinal dysplasia in a Labrador retriever. This large circular area was elevated.



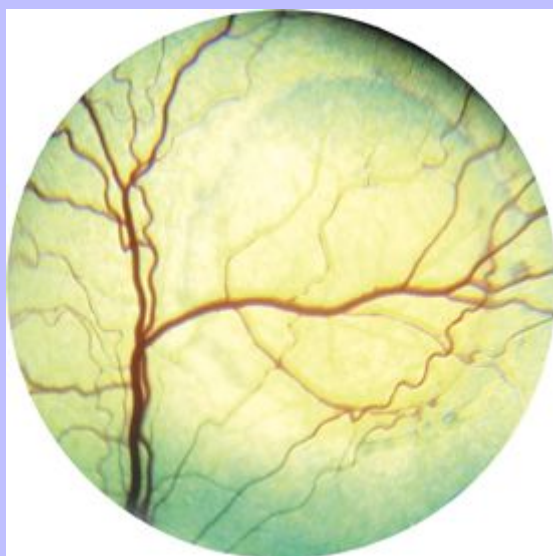

180

Figure 11-179 Large circular area of retinal dysplasia in a Labrador retriever.

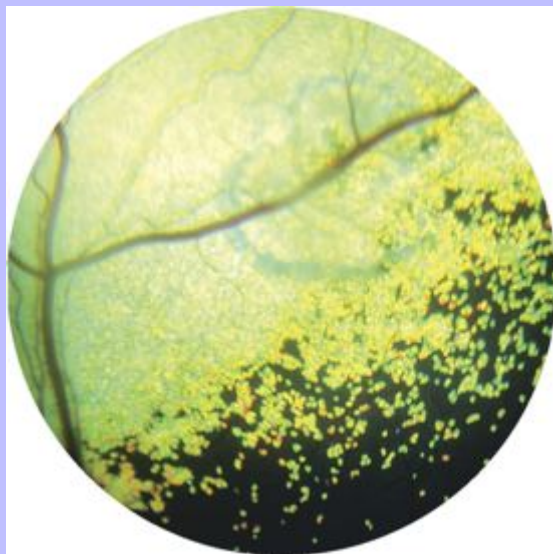

Figure 11-180 Geographic retinal dysplasia with preretinal vascular loops (*arrows*) in a Labrador retriever.



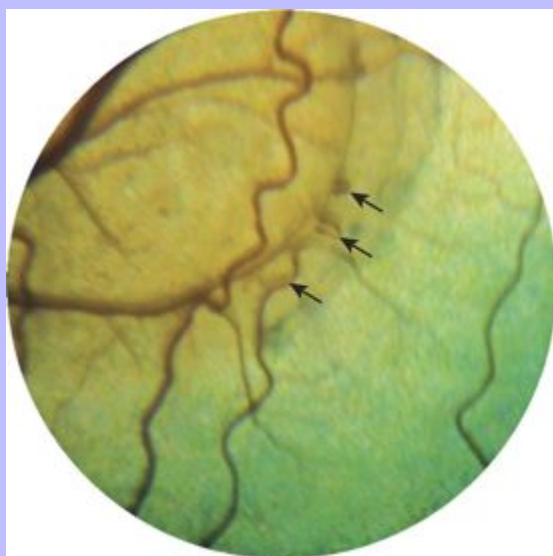

Figure 11-181 Geographic retinal dysplasia in a Labrador retriever.

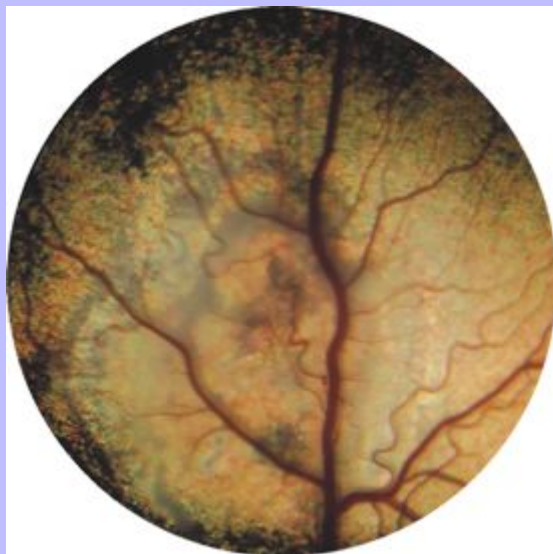

Figure 11-182 Circular area of retinal dysplasia in nontapetum of a 7-week-old Labrador retriever.



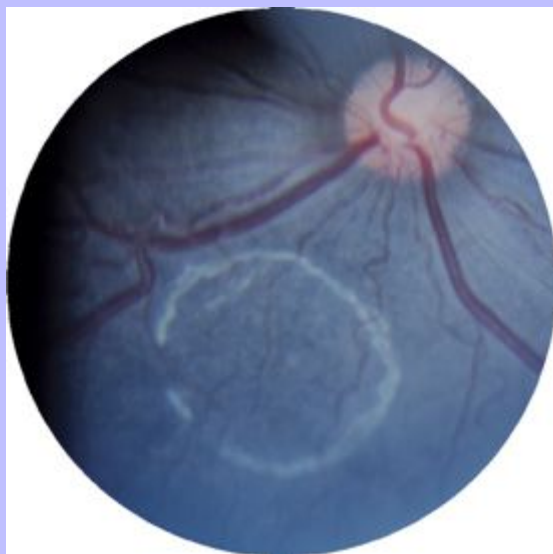

181

Figure 11-183 Springer spaniel with normal lack of tapetum and choroidal depigmentation secondary to retinal dysplasia.

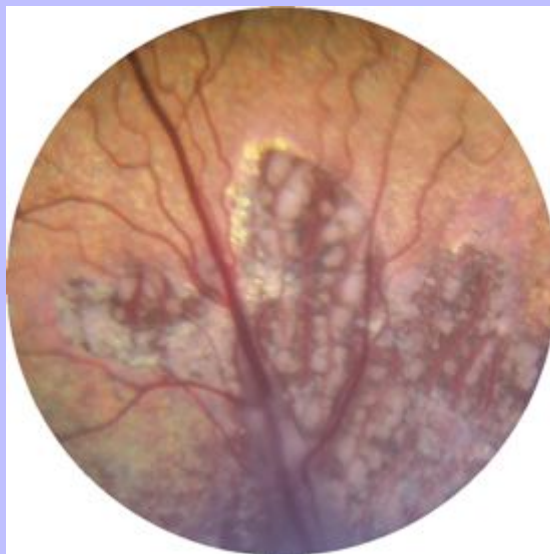

Figure 11-184 Mastiff (2 years old) with retinal dysplasia. Clinically this resembles multifocal retinal detachments with hemorrhage, although the red material settling out in the detached areas is slightly more orange or brown than blood would appear. Similar-looking dysplasias have been described in other giant breeds.



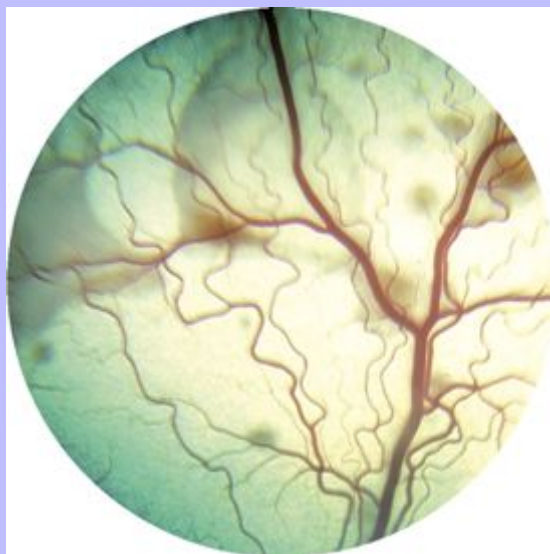

Color Atlas of Canine and Feline Ophthalmology

Figure 11-185 Mastiff (2 years old) with retinal dysplasia, with bullous retinal detachments and ventral gravitation of red-colored material. Same dog as shown in [Figures 11-184](#) and [11-186](#).

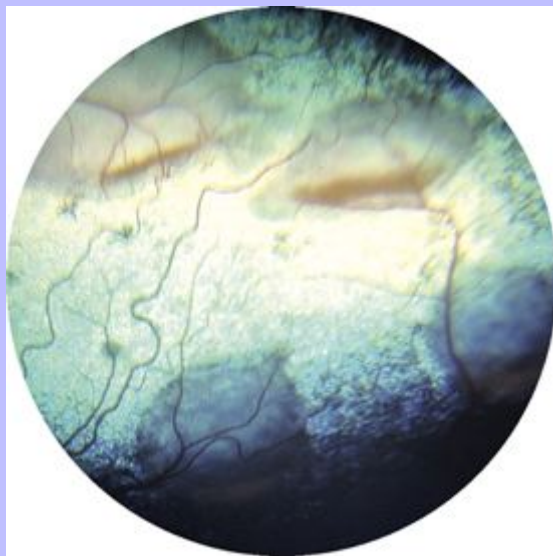

Figure 11-186 Mastiff (2 years old) with retinal dysplasia in the nontapetum. Same dog as shown in [Figures 11-184](#) and [11-185](#).



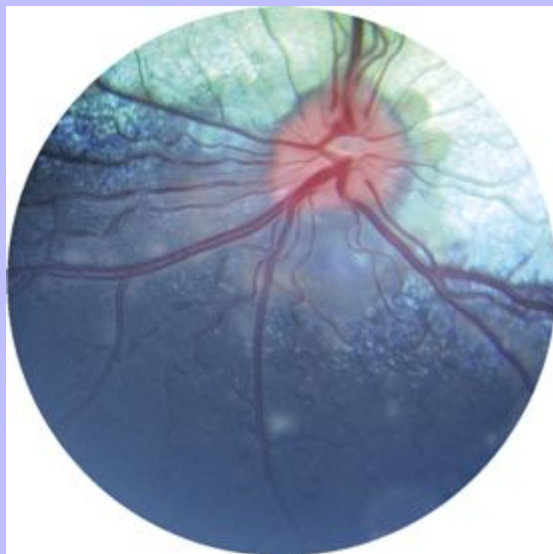

182

Figure 11-187 Belgian shepherd, 10 weeks old, with degenerative retinopathy. The dog was blind. Note the circular dysplastic foci in the tapetal fundus.

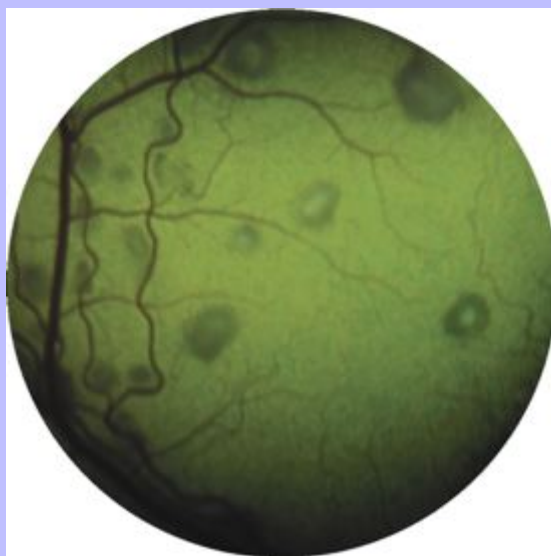

Figure 11-188 Adult Belgian shepherd with areas of tapetal hyperreflectivity, color change, and hyperpigmentation in areas of previous dysplasia. The dog was blind as a result of inherited degenerative retinopathy.



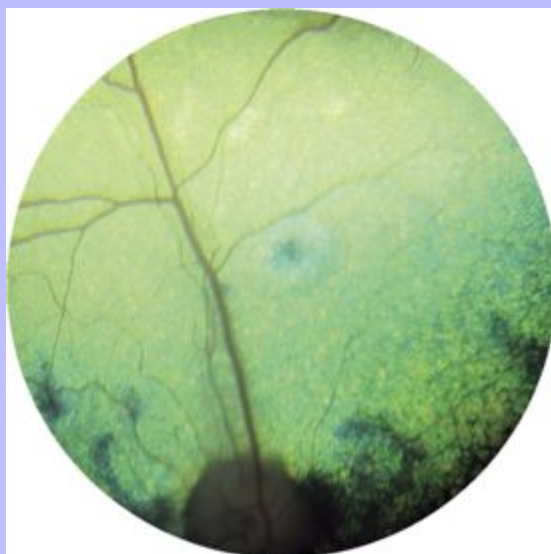

Color Atlas of Canine and Feline Ophthalmology

11.9 COLLIE EYE ANOMALY

Figure 11-189 Collie eye anomaly (CEA) in a rough collie. CEA is an inherited disease that occurs in collies and related dogs such as Shetland sheepdogs. Affected dogs are homozygotes. Lesions include choroidal hypoplasia, colobomas of the optic disc or other parts of the fundus, and retinal nonattachments or detachments. Clinical signs range from none to blindness. This dog has choroidal hypoplasia visible as a pale area temporal to the optic disc in the left eye.



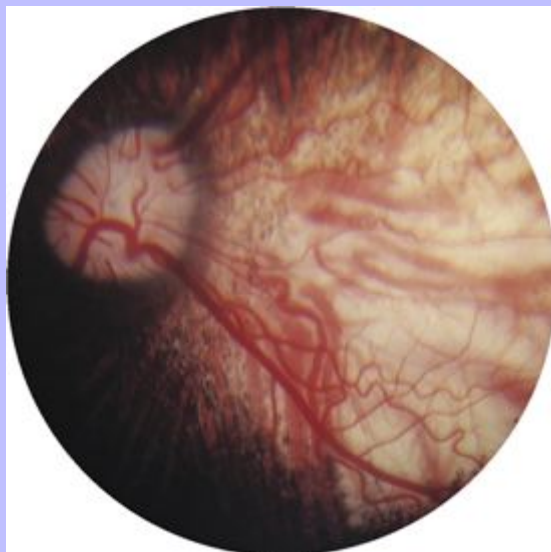

183

Figure 11-190 Choroidal hypoplasia is present temporal to the optic nerve in the right eye.



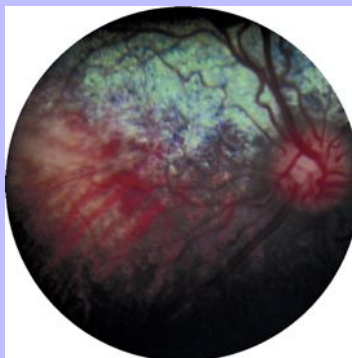

184

Color Atlas of Canine and Feline Ophthalmology

Figure 11-191 CEA with choroidal hypoplasia in the left eye of a 7-week-old puppy. With lesions this small, it is possible for the dog to pigment the affected area as it ages; a genetically affected dog may therefore appear phenotypically normal as an adult.

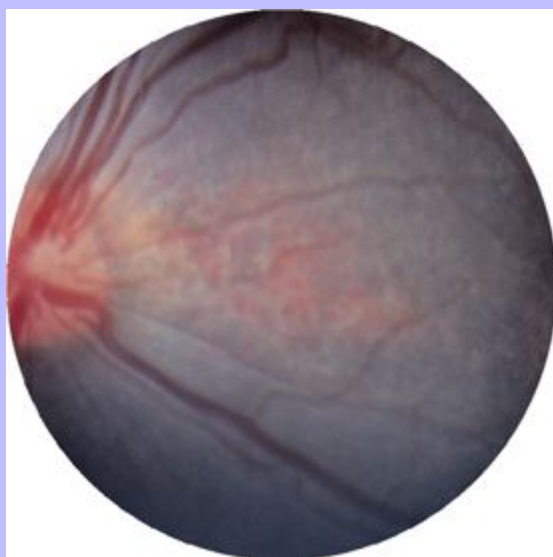

Figure 11-192 CEA with choroidal hypoplasia in a 6-week-old puppy.

Figure 11-193 Choroidal hypoplasia in a Shetland sheepdog.



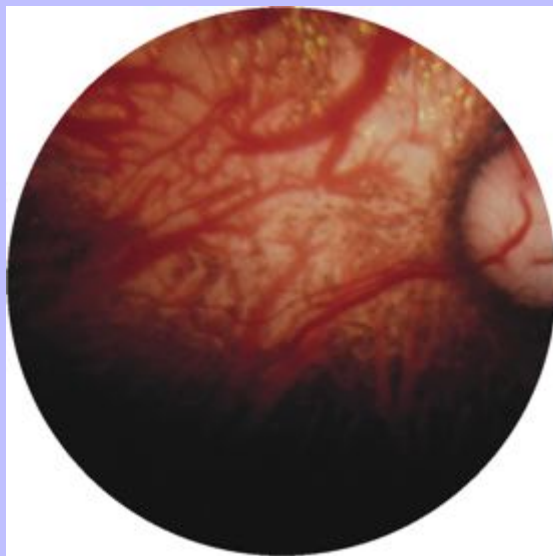

184

Figure 11-194 CEA with choroidal hypoplasia in a collie.



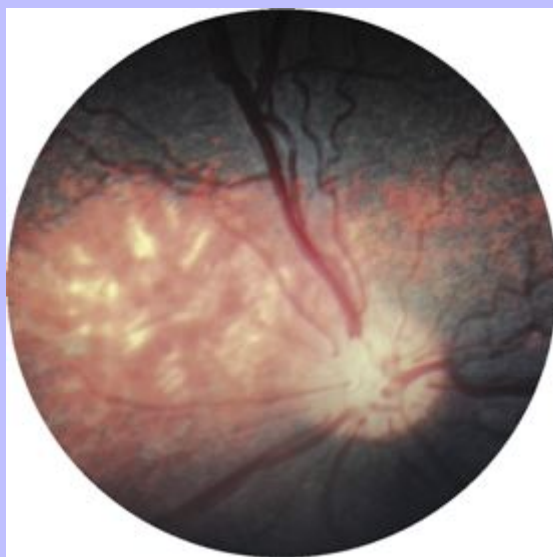

185

Color Atlas of Canine and Feline Ophthalmology

Figure 11-195 A bichon frise with bilateral depigmentation over the temporal area of the fundus next to the optic nerve, which resembles choroidal hypoplasia in CEA (also, a suspicious, small, circular, gray area at the 6 o'clock position in the optic nerve resembles a coloboma).

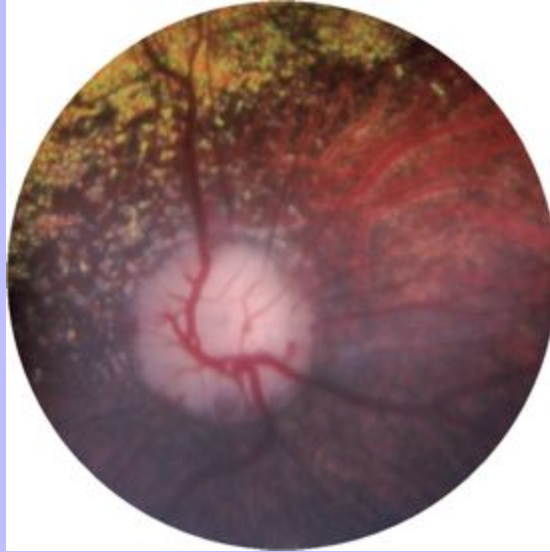

Figure 11-196 CEA with retinal folds in the nontapetum of a collie puppy.



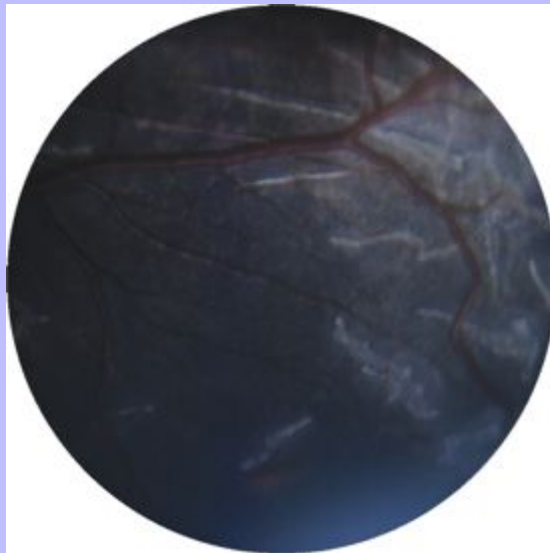

Color Atlas of Canine and Feline Ophthalmology

Figure 11-197 CEA with severe retinal folds in a 6-week-old collie puppy.



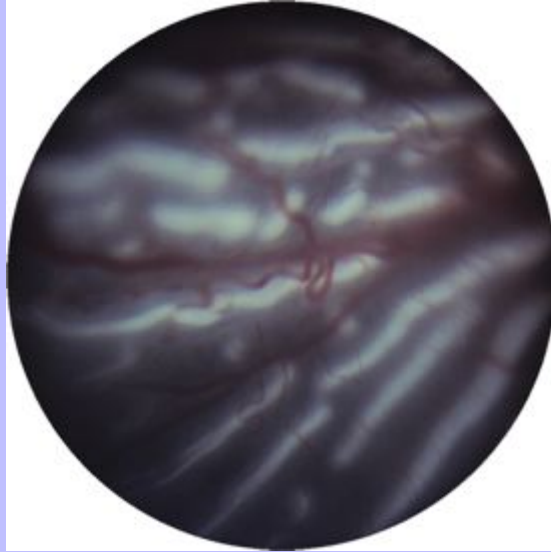

185

Figure 11-198 CEA with choroidal hypoplasia and coloboma (gray, unfocused area) at the inferotemporal area (at the 5 o'clock position) of the optic nerve in the left eye.



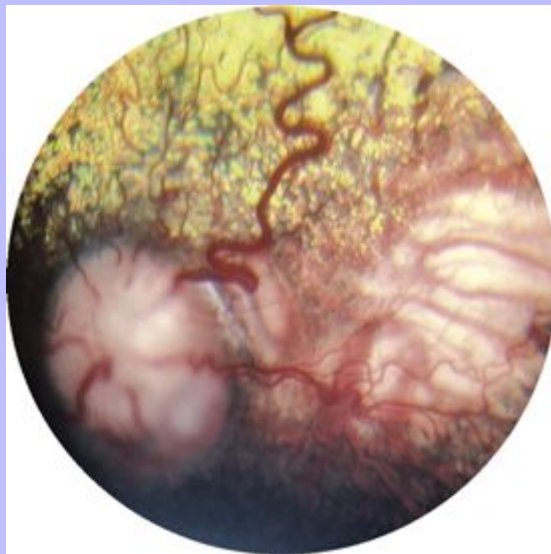

186

Figure 11-199 CEA with choroidal hypoplasia and large coloboma of the optic nerve with peripapillary depigmentation.

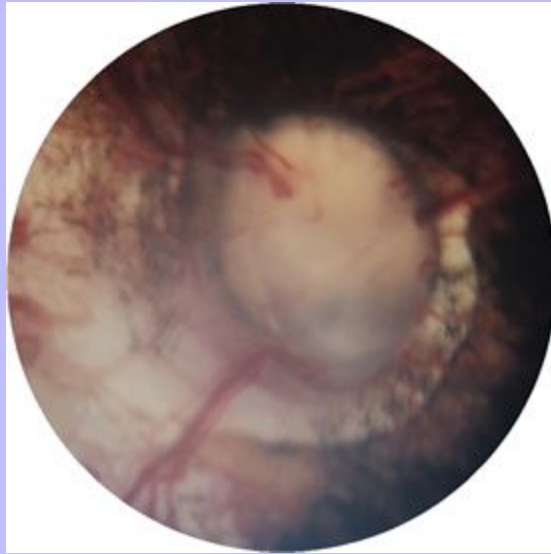

Figure 11-200 CEA with optic nerve coloboma, abnormally tortuous retinal vessels, and retinal folds.



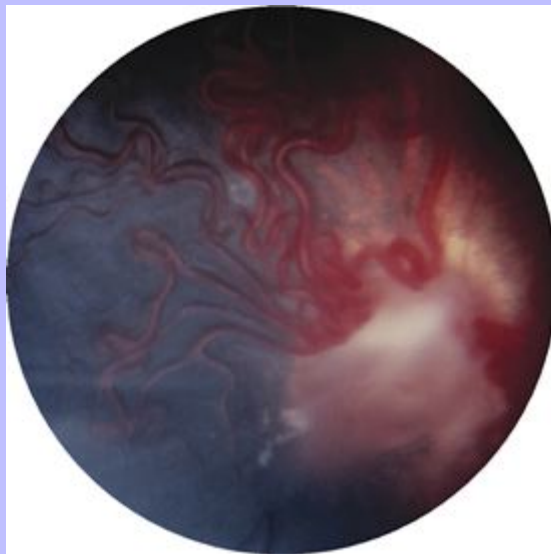

Color Atlas of Canine and Feline Ophthalmology

Figure 11-201 CEA with large coloboma of the optic nerve and choroidal hypoplasia.



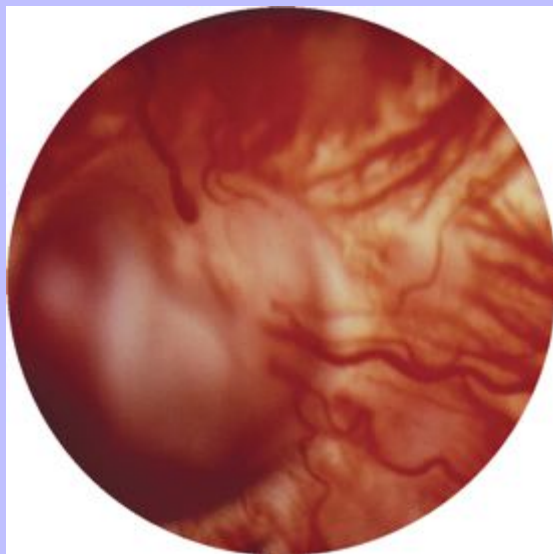

186

Figure 11-202 Collie with CEA with optic nerve coloboma and choroidal hypoplasia. The dog had reduced vision in this eye but, surprisingly, was not totally blind.



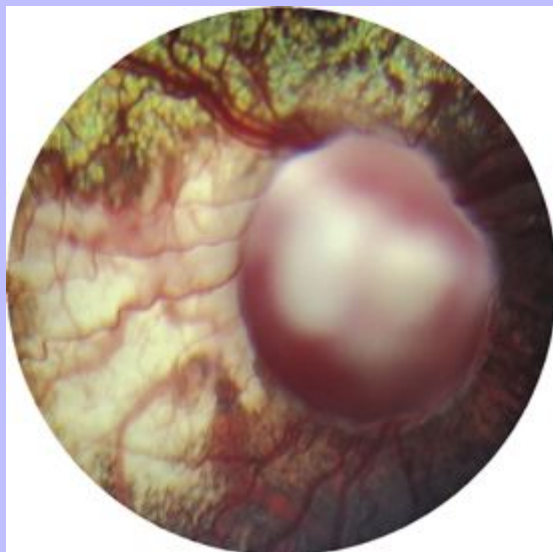

187

Color Atlas of Canine and Feline Ophthalmology

Figure 11-203 CEA with retinal nonattachment. (Courtesy Dr. E. Dan Wolf.)



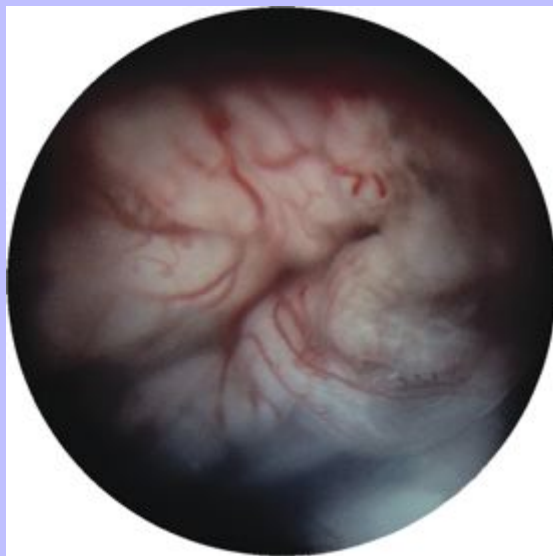

11.10 ACTIVE CHORIORETINITIS

Figure 11-204 Inflammation in the retina can cause exudate (tan oval) that obscures the view of the tapetum, because more light is absorbed by the thickened area of retina and less light is reflected back from the tapetum to an observer. This results in tapetal hyporeflexivity.



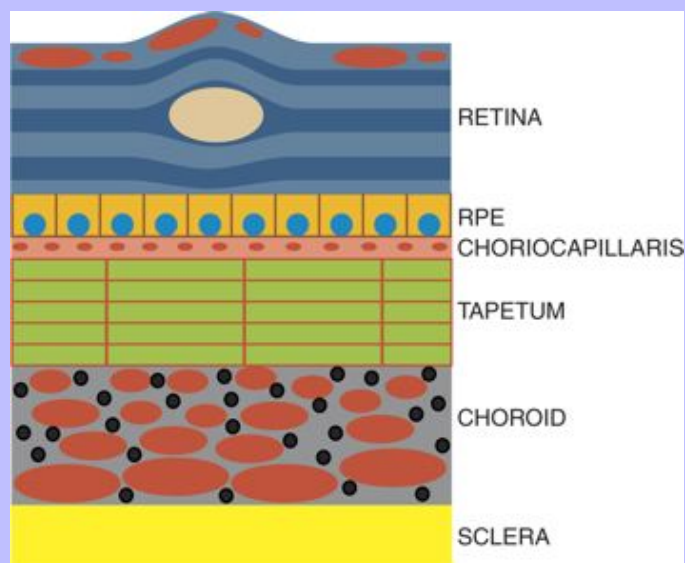

Color Atlas of Canine and Feline Ophthalmology

Figure 11-205 Focal areas of active chorioretinitis in the superior tapetum. The focal areas are duller or grayer (hyporeflective) than the surrounding normal tapetum.



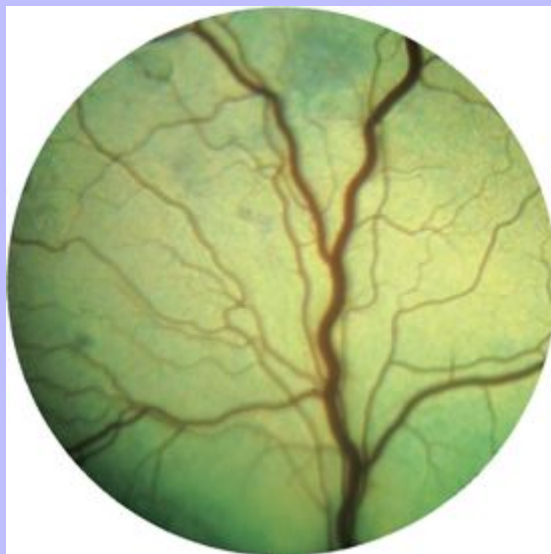

187

Figure 11-206 German shepherd dog with active chorioretinitis resulting from aspergillosis. Chorioretinitis is visible as multifocal dark areas in the tapetum.

188



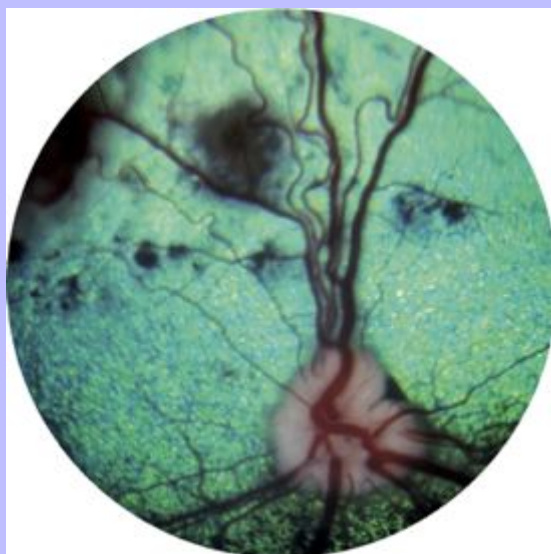

Color Atlas of Canine and Feline Ophthalmology

Figure 11-207 German shepherd dog with active chorioretinitis resulting from aspergillosis after treatment with itraconazole. This is the same dog as shown in [Figure 11-206](#). Note the change in color of the lesions after treatment.

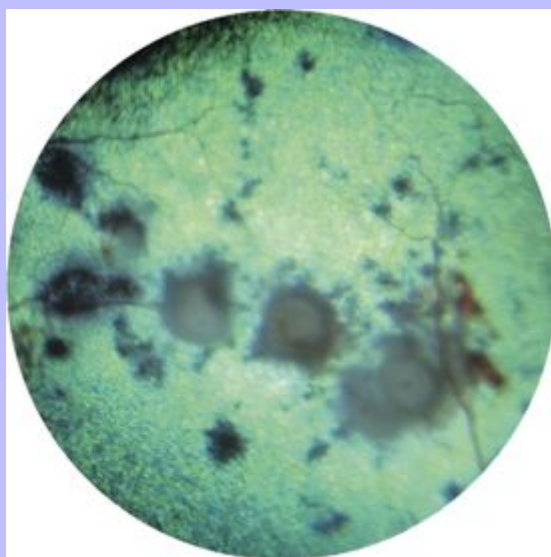

Figure 11-208 Dog with chorioretinitis, optic neuritis, and areas of retinal hemorrhage resulting from coccidioidomycosis.



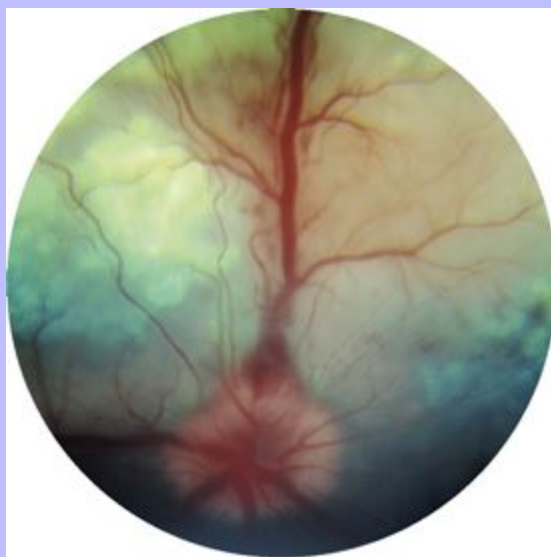

Color Atlas of Canine and Feline Ophthalmology

Figure 11-209 Sulfonamide-induced retinitis in a Doberman.



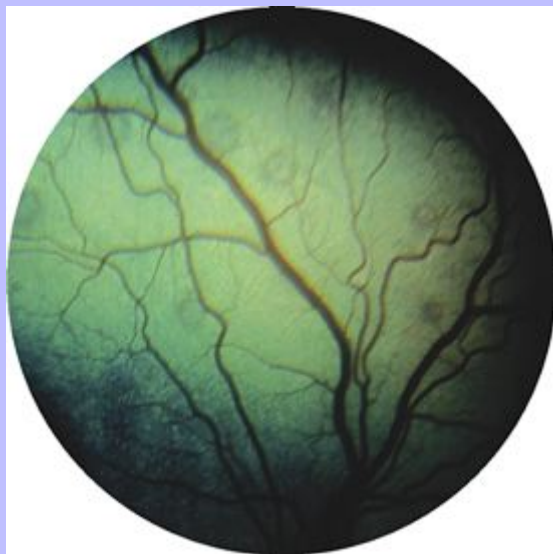

188

Figure 11-210 Dog with multifocal areas of retinal edema resulting from acute retinitis caused by distemper.



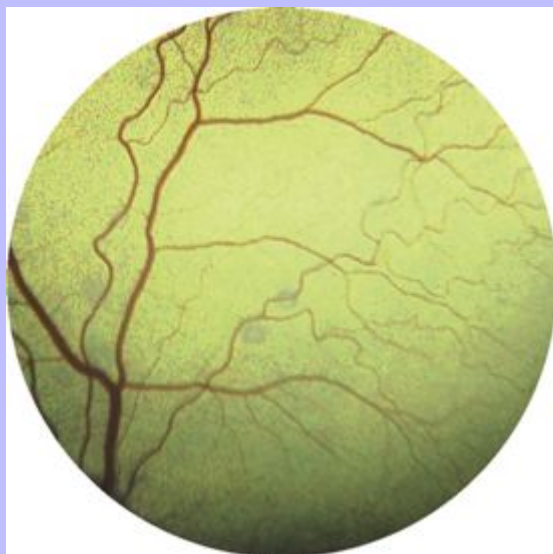

189

Color Atlas of Canine and Feline Ophthalmology

Figure 11-211 Dog with multifocal areas of retinal edema resulting from distemper. Photograph on right was taken with low flash light intensity, which highlights the lesions, compared with the brighter left-hand photograph. Indirect ophthalmoscopy at low light intensity improves contrast for both hyperreflective and hyporeflective tapetal lesions.

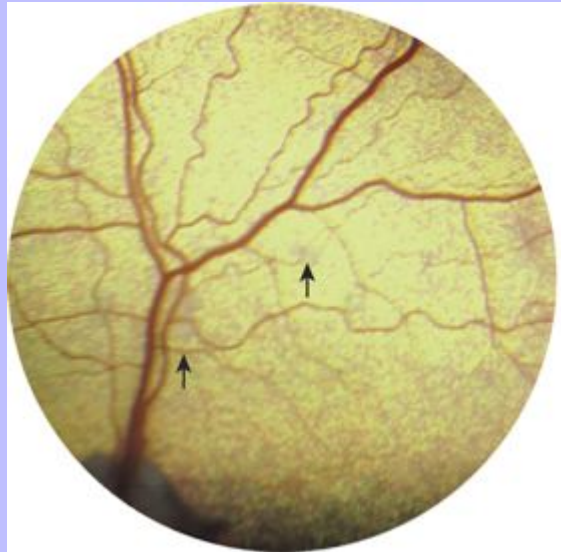

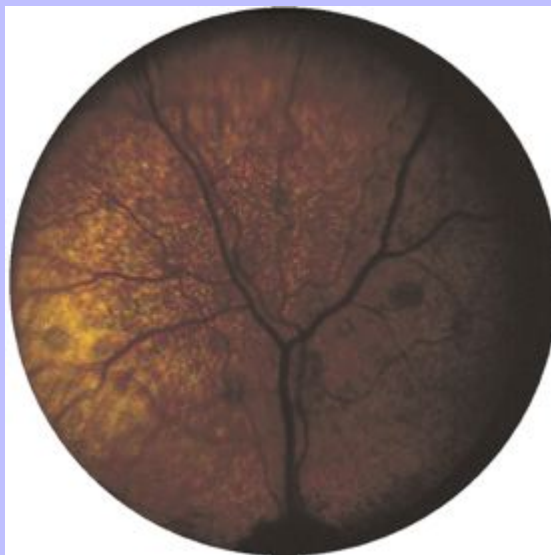

189

Figure 11-212 Dog with distemper and focal areas of retinal edema (*arrows*).



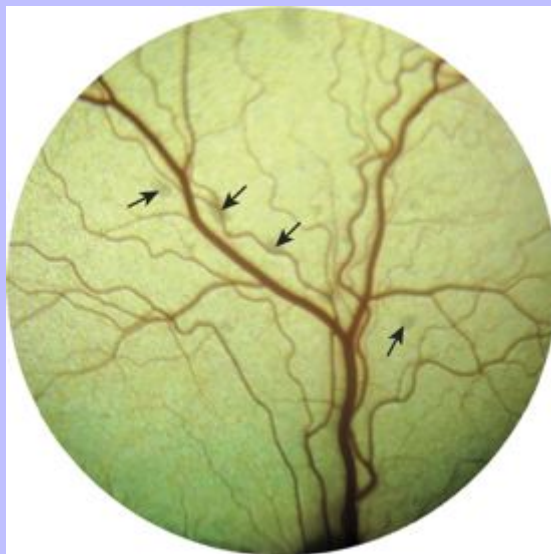

Figure 11-213 Fold of retinal edema superior to the optic nerve and retinal hemorrhage secondary to a retrobulbar abscess.



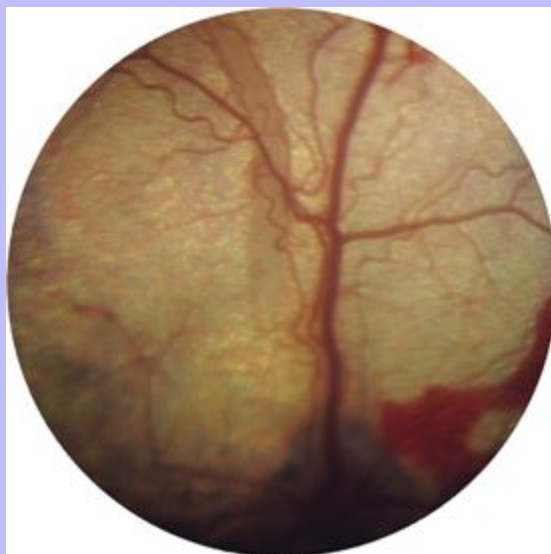

Color Atlas of Canine and Feline Ophthalmology

Figure 11-214 Doberman with granulomatous meningoencephalitis (GME). Retinal and tapetal edema is present throughout most of the fundus. The dark area results from chorioretinal exudate.

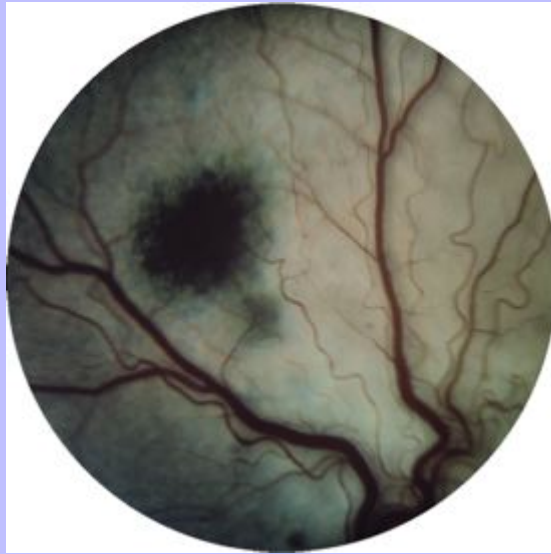

Figure 11-215 Active choroiditis and retinal effusion in a rottweiler with episcleritis and chorioretinitis. All of this part of the fundus is abnormal.



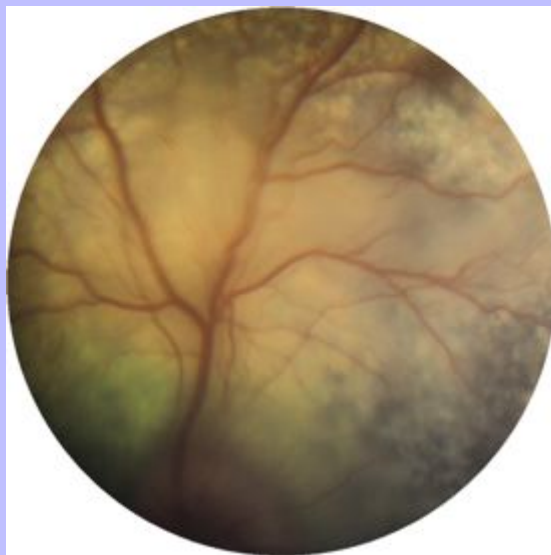

190

Figure 11-216 Dog with retinal edema, choroiditis (dark areas in the tapetum), and retinal hemorrhage.

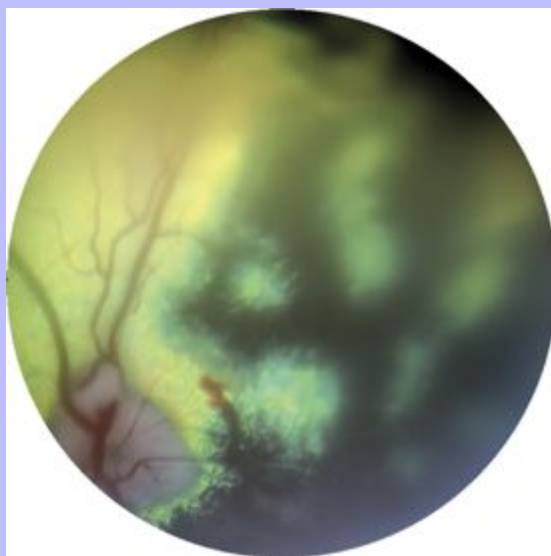

Figure 11-217 Miniature poodle with focal area of retinal edema of undetermined cause at the 10 o'clock position in the tapetum.

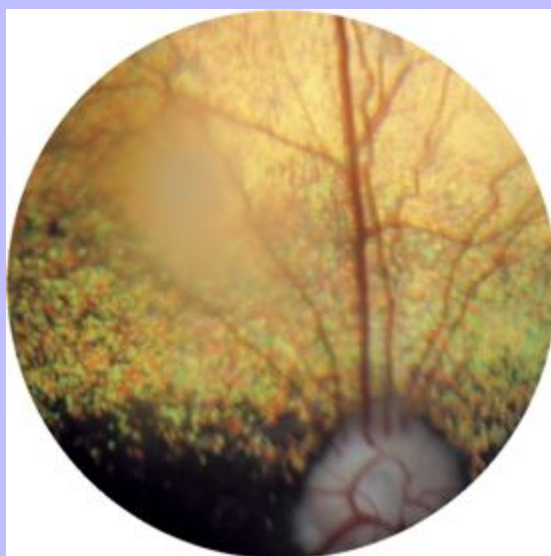

Figure 11-218 Acute perivascular cuffing (vasculitis) caused by *Ehrlichia canis* in the nontapetum of a dog.

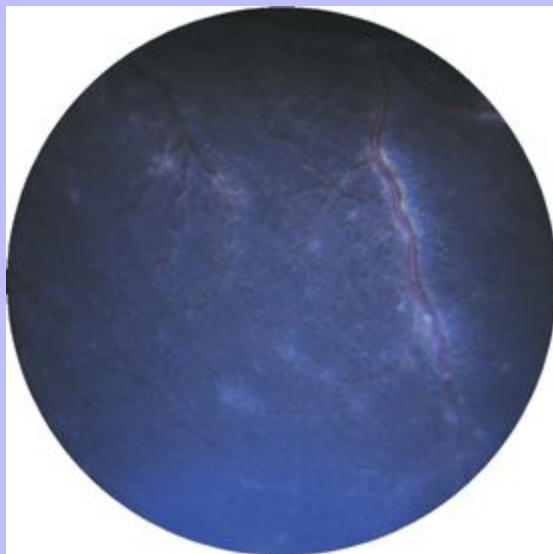

Figure 11-219 Infiltrates in the nontapetal retina of dog with distemper virus infection.



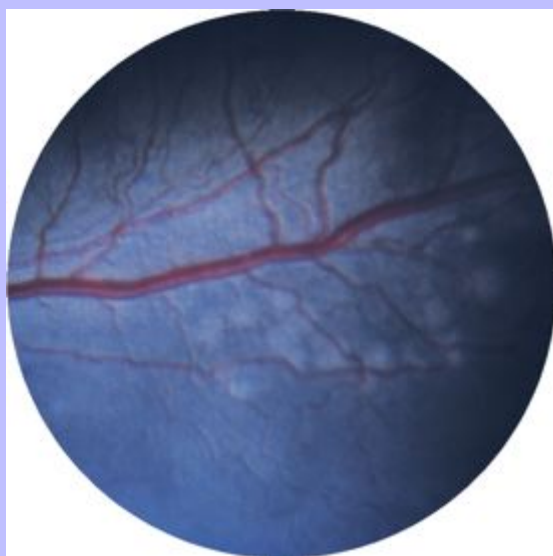

191

Figure 11-220 Chronic and active chorioretinitis. Active lesions are gray and fuzzy; inactive, scarred lesions are bright white.

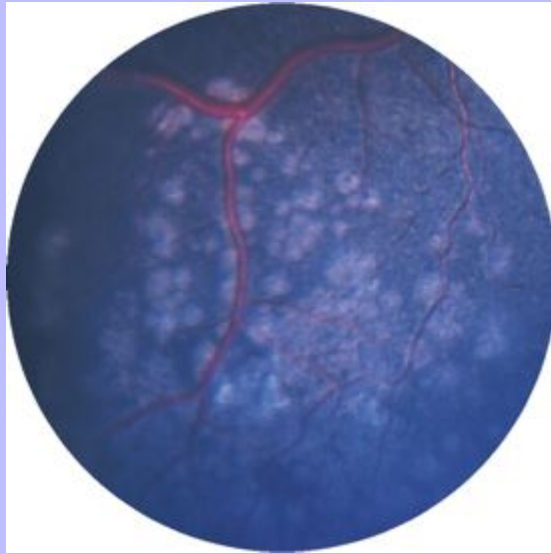

Figure 11-221 Puppy with focal areas of retinal edema associated with distemper infection.



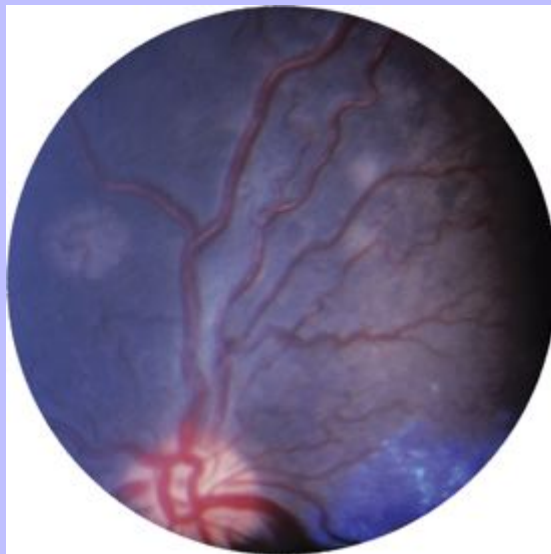

Color Atlas of Canine and Feline Ophthalmology

Figure 11-222 Striate retinopathy secondary to trauma. The linear gray opacities in the nontapetal fundus are the result of retinal edema.

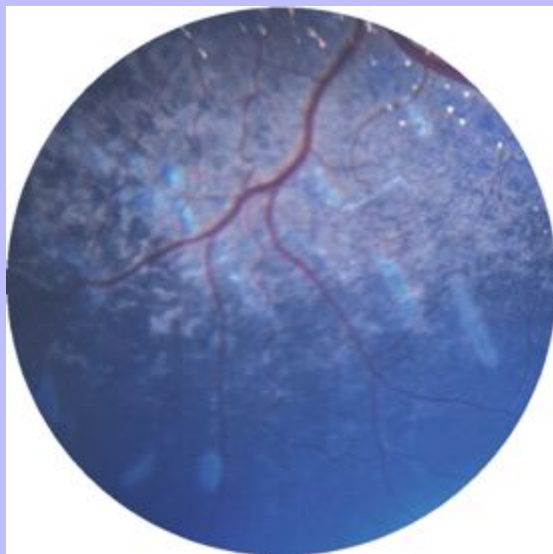

Figure 11-223 Dog with chronic and active chorioretinitis. Areas of retinal edema and areas of depigmentation and hyperpigmentation are present.



192

Figure 11-224 Active chorioretinal lesions resulting from *Ehrlichia* infection. Multifocal areas of retinal edema with or without cellular infiltrate. Some retinal vessels are elevated by the retinal edema.

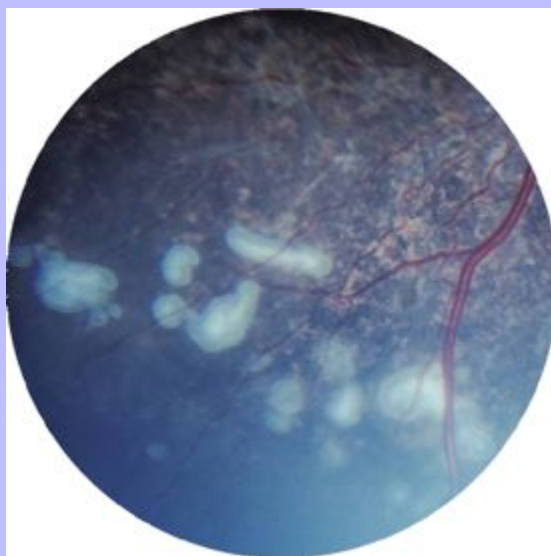

Figure 11-225 Retinal folds and edema resulting from ehrlichiosis.



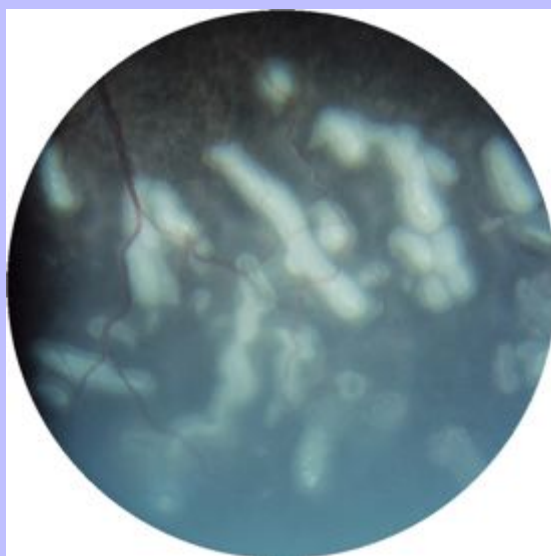

Color Atlas of Canine and Feline Ophthalmology

Figure 11-226 Dog with preretinal hemorrhage resulting from *E. canis* infection.

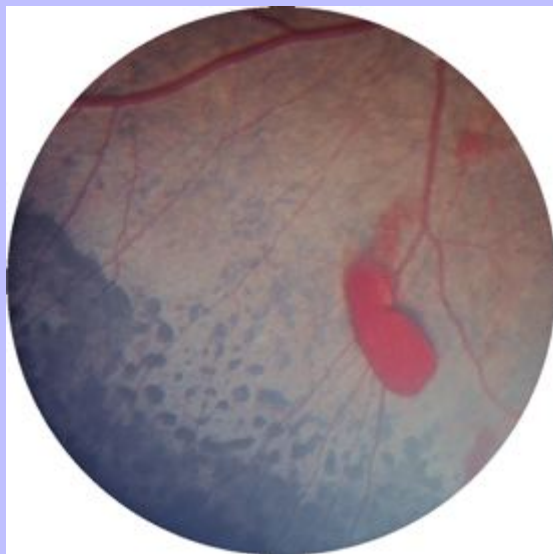

Figure 11-227 Dog with *E. canis* infection with retinal, preretinal, and vitreal hemorrhage in the nontapetal fundus.



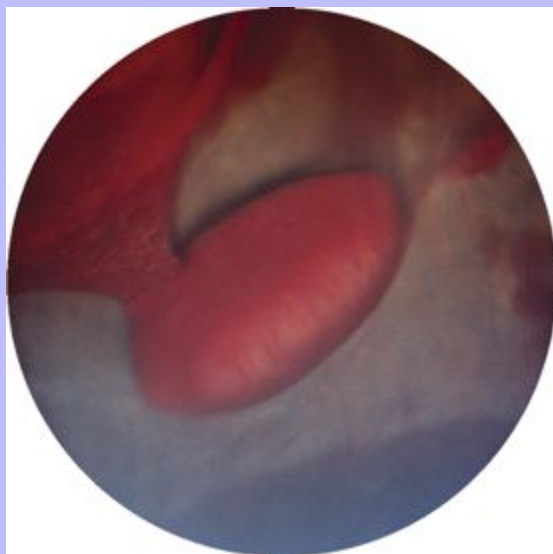

193

Figure 11-228 Dog with focal areas of retinal infiltrate and hemorrhage in the nontapetal fundus resulting from coccidioidomycosis.

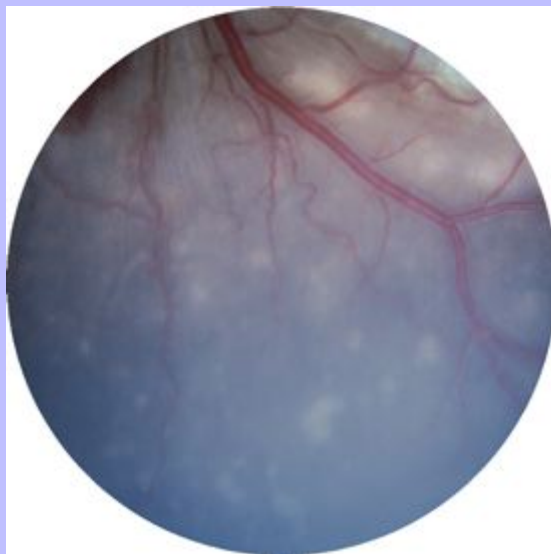

Figure 11-229 Dog with focal areas of retinal infiltrates and hemorrhage resulting from coccidioidomycosis after 4 weeks of itraconazole treatment.



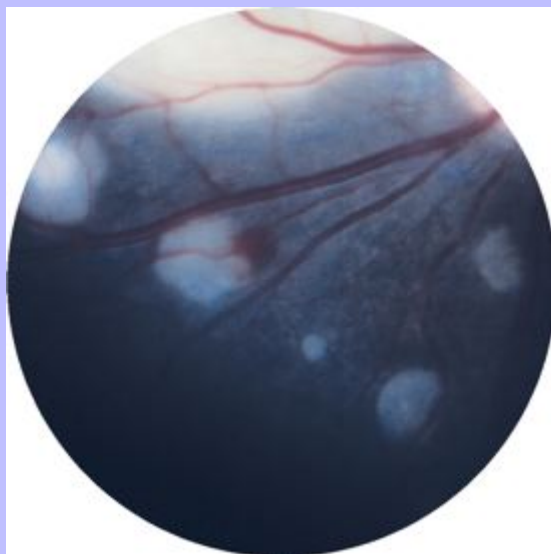

Color Atlas of Canine and Feline Ophthalmology

Figure 11-230 Large area of active chorioretinitis adjacent to the optic nerve in a cat that also had anterior uveitis of undiagnosed cause. The tapetum in these areas is dark; the red-pink area is retinal infiltrate.

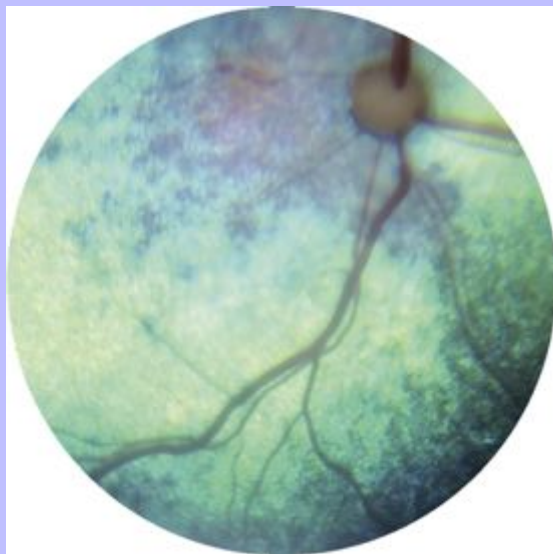

Figure 11-231 Active chorioretinitis adjacent to the disc and in the superior tapetum, visible as a color change in these areas.



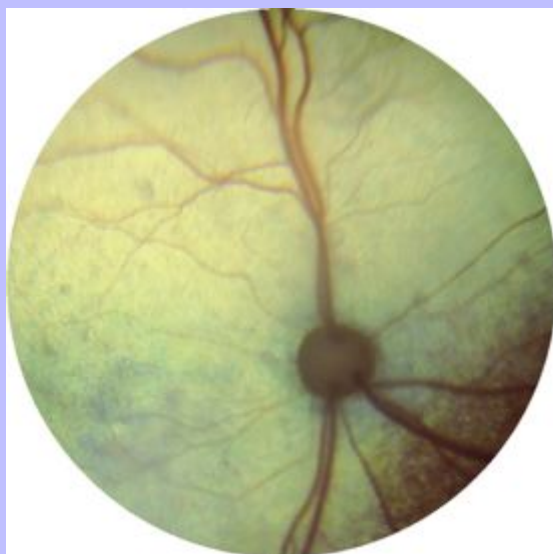

194

Figure 11-232 Cat with multifocal granulomatous lesions resulting from cryptococcosis. (Courtesy Dr. E. Dan Wolf.)

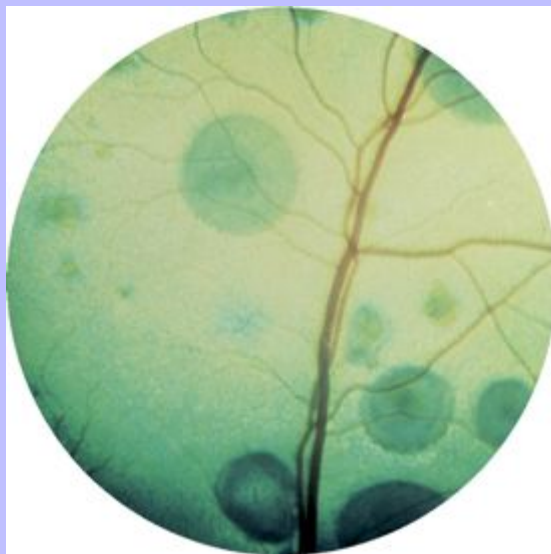

Figure 11-233 Chorioretinitis in a cat. The entire retina is edematous and detached with subretinal cellular infiltrates.



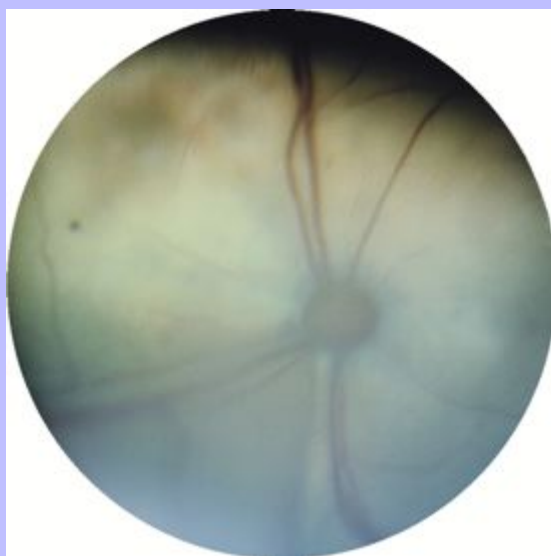

Color Atlas of Canine and Feline Ophthalmology

Figure 11-234 Cat with chorioretinitis and optic neuritis resulting from lymphosarcoma. The entire fundus is abnormal.

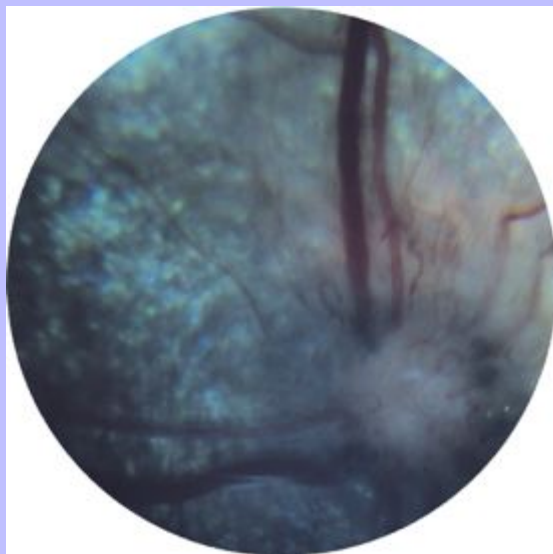

Figure 11-235 Retinal infiltrates with retinal edema and folding resulting from histoplasmosis in a cat.



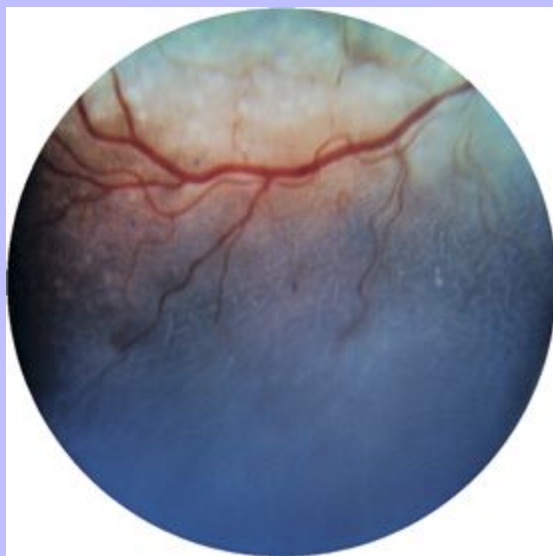

195

Figure 11-236 An area of flat retinal detachment (*arrows*) with folds and a choroidal granuloma occurring centrally in a cat with histoplasmosis. Small focal areas of chorioretinitis are present inferiorly.

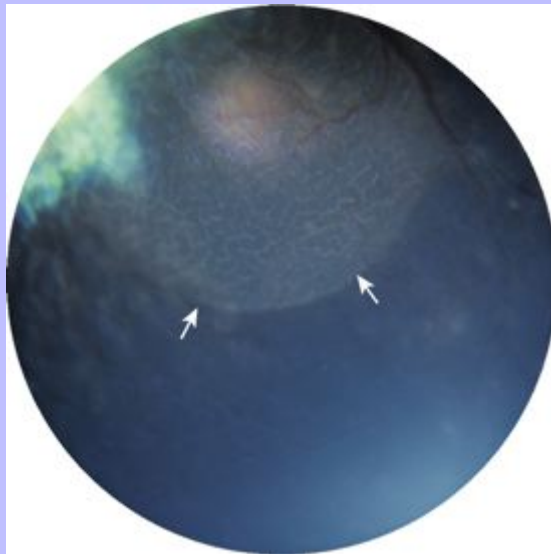

Figure 11-237 Cat with chorioretinitis and destruction of tapetum resulting from feline infectious peritonitis.



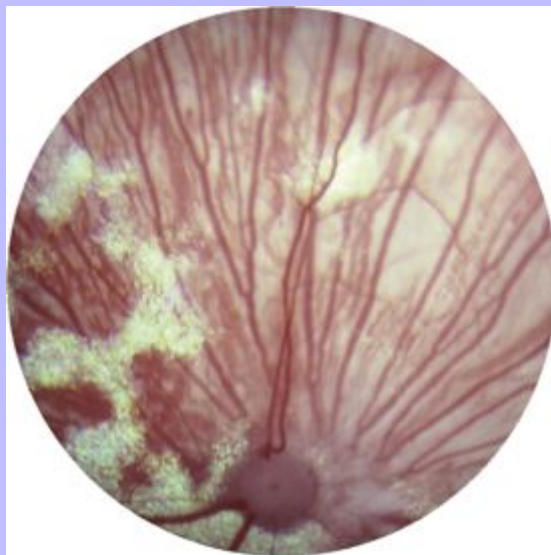

Color Atlas of Canine and Feline Ophthalmology

Figure 11-238 Cat with chorioretinitis involving the entire tapetum and optic neuritis.

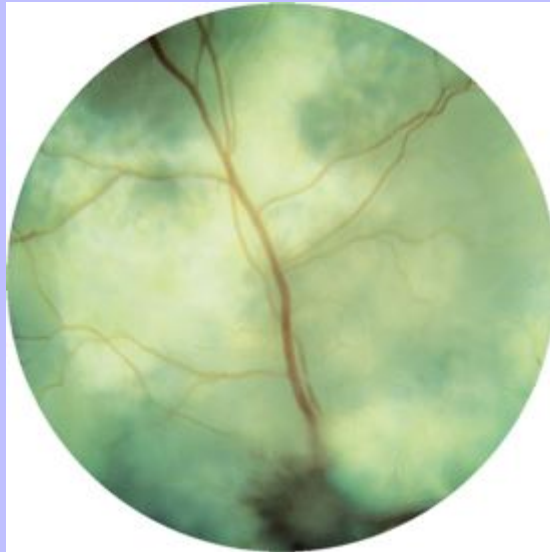

Figure 11-239 Cat with chronic and active chorioretinitis associated with toxoplasmosis. The tapetum looks discolored and mottled, indicating active inflammation; the multifocal circular lesions are hyperreflective in their centers, indicating inactive scars.



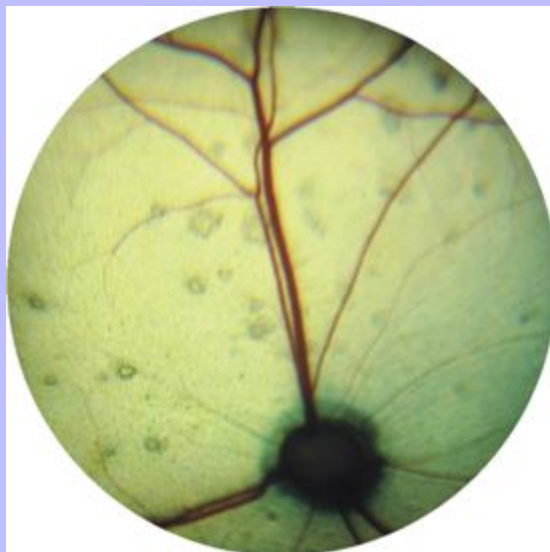

196

Figure 11-240 Cat with active chorioretinitis and optic neuritis resulting from toxoplasmosis.

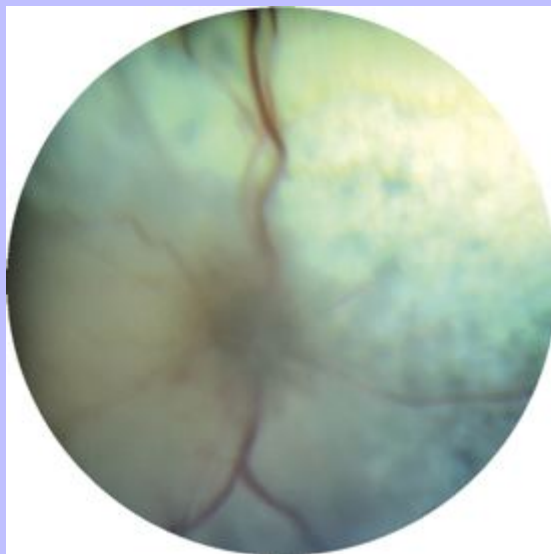

Figure 11-241 Cat with retinal hemorrhage, optic nerve hemorrhage, and linear areas of retinal edema.



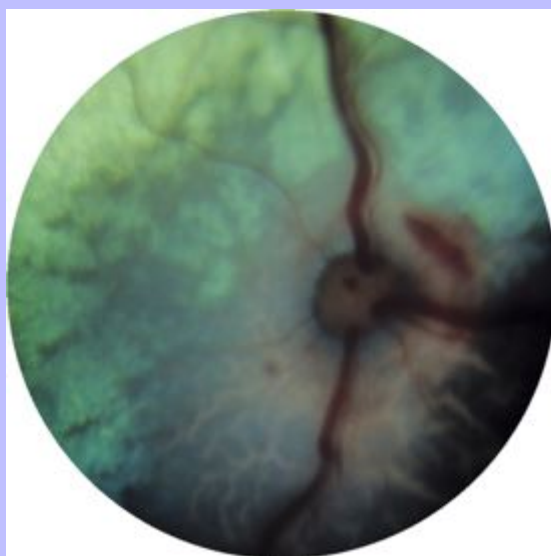

Color Atlas of Canine and Feline Ophthalmology

Figure 11-242 Cat with active chorioretinitis resulting from cryptococcosis.
(Courtesy Dr. Robert Playter.)

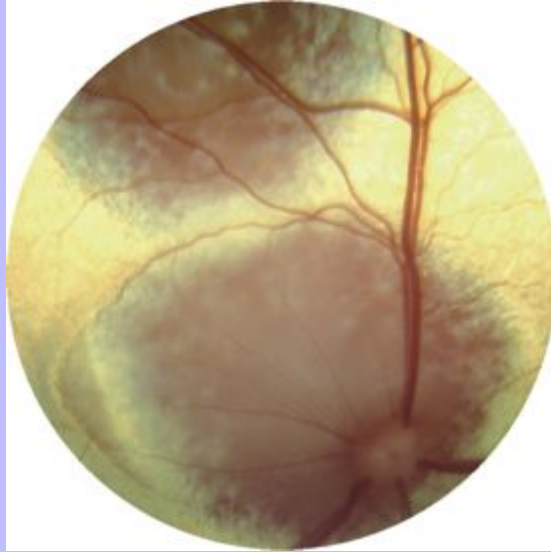

Figure 11-243 Cat with ophthalmomyiasis (parasitic invasion of the eye) with retinal hemorrhage and linear tracks in tapetum.

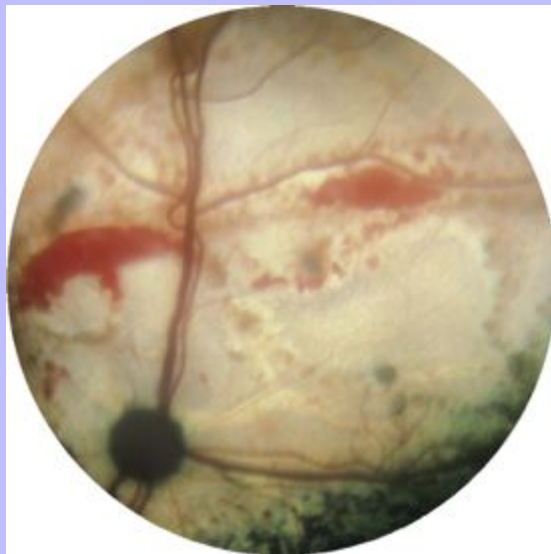

197

Figure 11-244 Multifocal small foci of inflammation and pigmentary abnormalities in the tapetal fundus of a cat, visible as small dark dots.



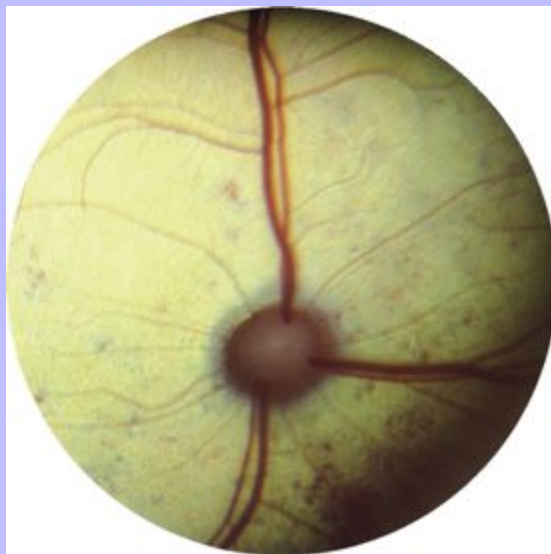

Figure 11-245 Cat with severe chorioretinitis and optic neuritis. The appearance of the disc is very abnormal.



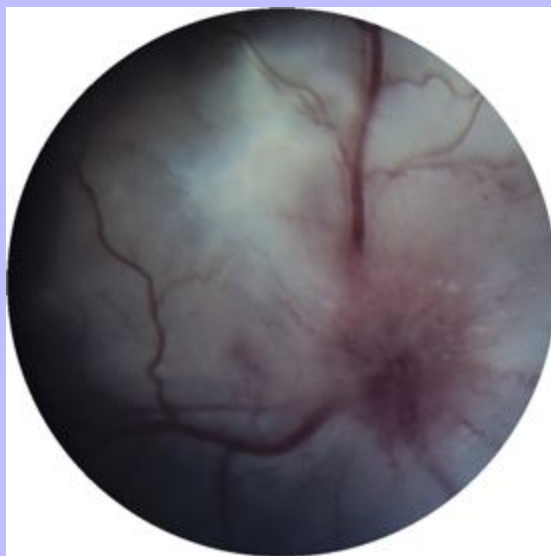

Color Atlas of Canine and Feline Ophthalmology

11.11 RETINAL DETACHMENT

Figure 11-246 In retinal detachment the neural layers of the retina become separated from the underlying RPE. The retina is usually detached by exudate from the choroid or by the penetration of vitreous between the retina and RPE.

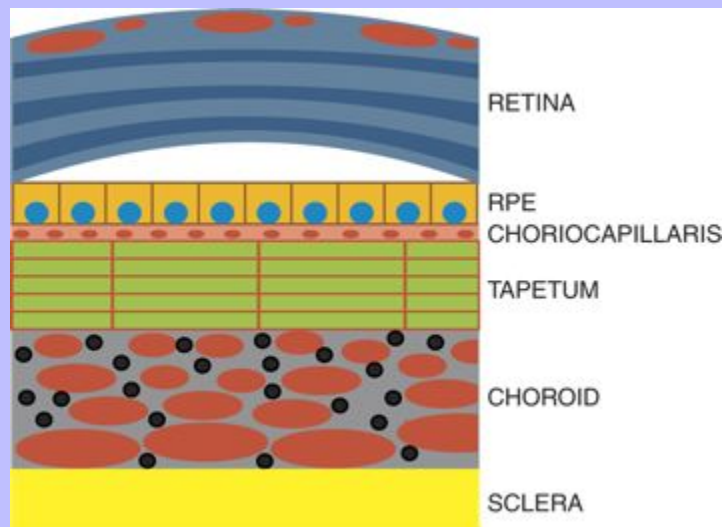

Figure 11-247 Dog with retinal dialysis (giant tear of the retina at the ora ciliaris retinae) and retinal detachment. The retina usually stays attached at the optic nerve but folds over the nerve, hiding it. Note the presence of retinal vessels in the detached retina, but no retinal vessels superiorly. (Courtesy Dr. Robert Playter.)

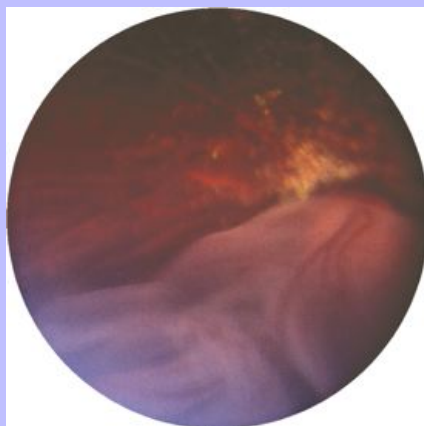

Figure 11-248 Giant retinal dialysis. The retina is folded over, obscuring the optic nerve.

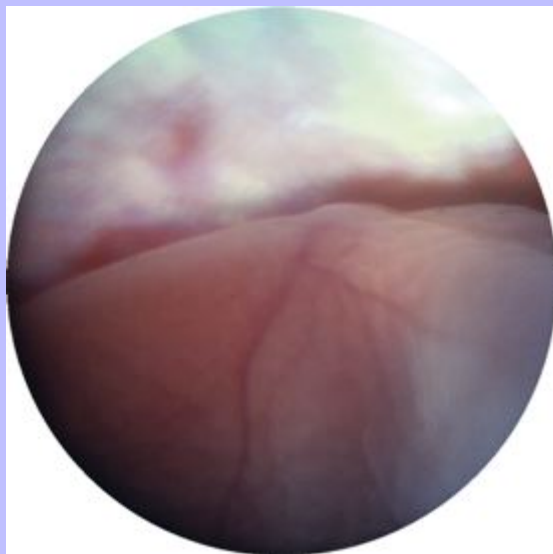

Figure 11-249 A complete retinal detachment with dialysis in a dog. The tapetum is hyperreflective because no overlying retina is present to absorb light.

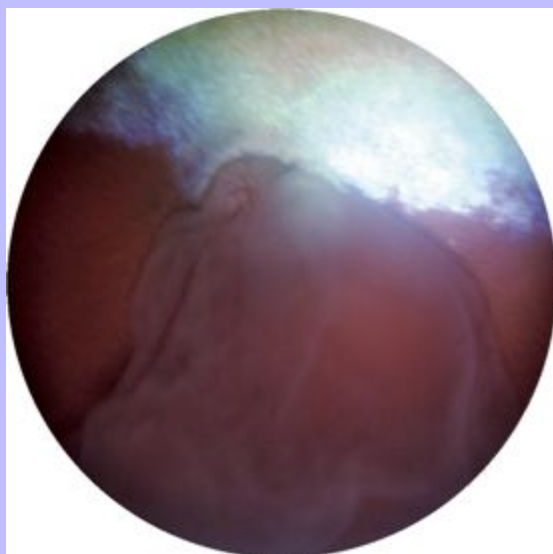

Figure 11-250 Giant retinal dialysis. The retina is folded over, obscuring the optic nerve.

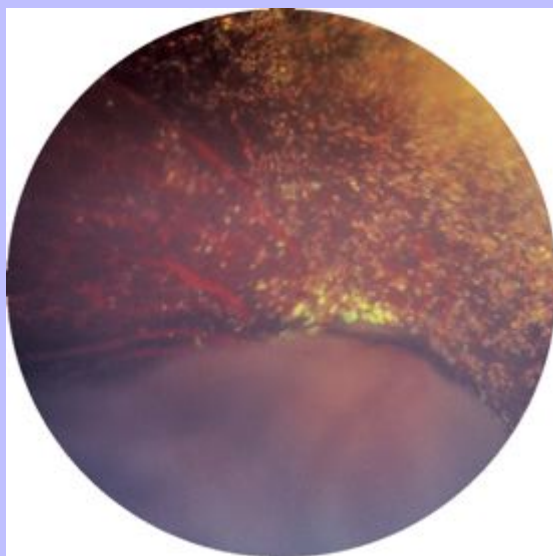

Figure 11-251 Retinal detachment with retinal tear and retinal holes.



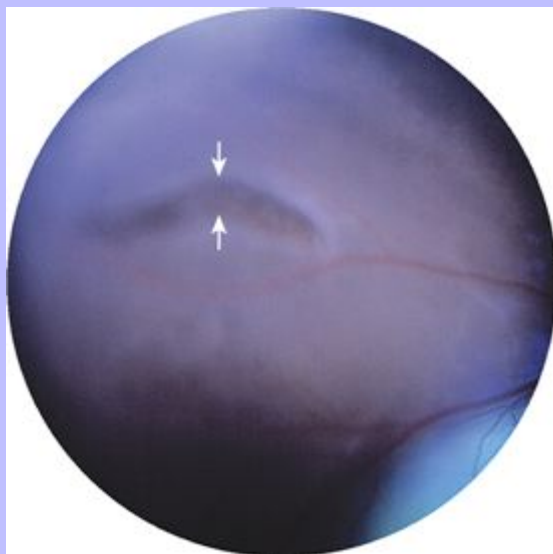

199

Figure 11-252 Labrador retriever with peripheral retinal tear (*arrows*) after intracapsular lens removal.

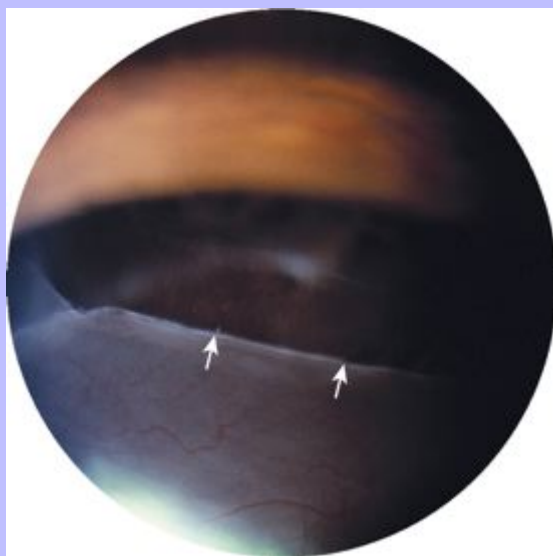

Figure 11-253 Dog with focal retinal detachment in the upper left of this photograph. A retinal vessel runs through the detachment and is casting a shadow on the tapetum.



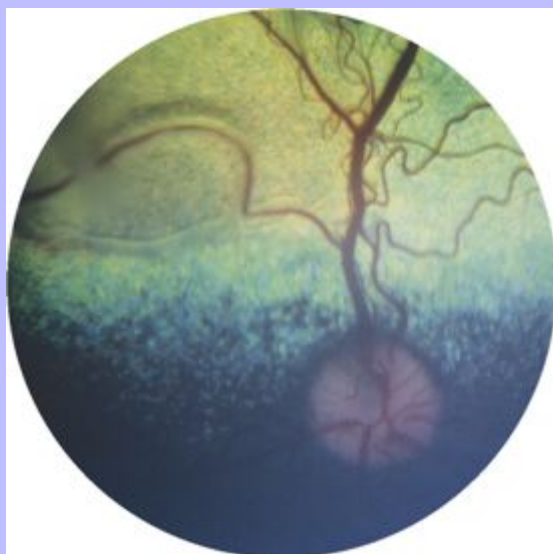

Color Atlas of Canine and Feline Ophthalmology

Figure 11-254 Flat retinal detachment in a dog with *E. canis* infection. Note the shadowing of retinal vessels. Also note the absence of retinal hemorrhage, which often accompanies the thrombocytopenia that occurs with this disease.

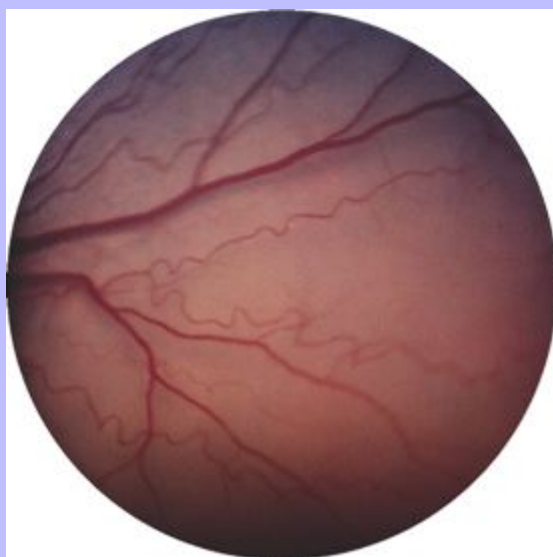

Figure 11-255 Retinoschisis (a splitting of the retina [arrows] that usually occurs in one of the nuclear layers) in a cat.



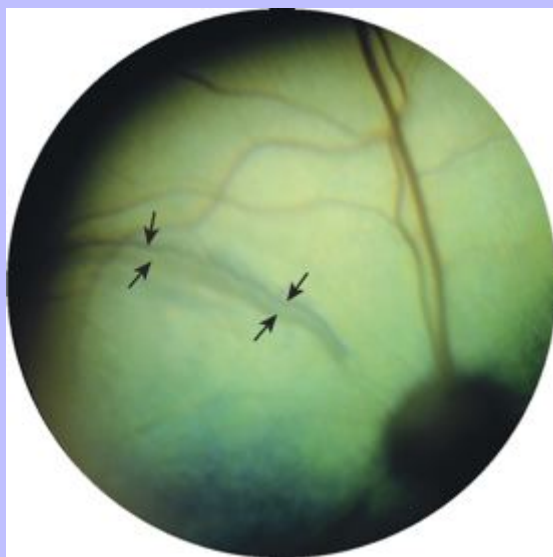

200

Figure 11-256 Superior bullous retinal detachment in a cat.

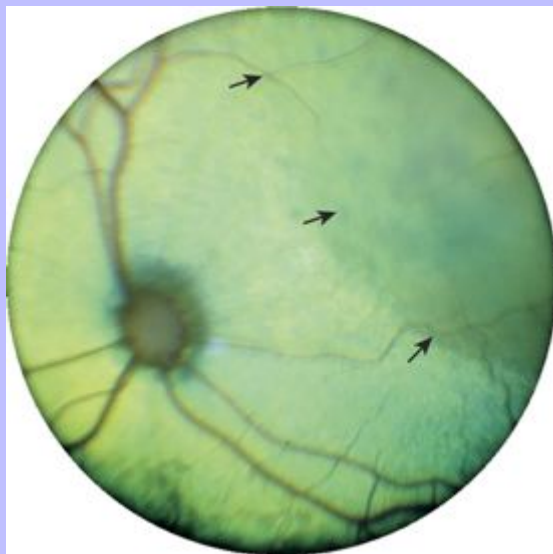

Figure 11-257 Leukocoria (a white pupil) resulting from a total retinal detachment in a cat. The gray retina abuts the posterior lens capsule.



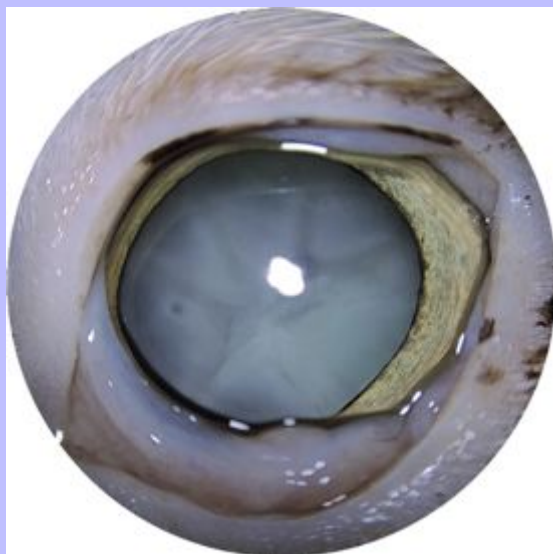

Color Atlas of Canine and Feline Ophthalmology

Figure 11-258 Retinal photograph of an exophthalmic cat. The exophthalmia was the result of a melanoma in the medial orbit and caused focal retinal detachment, visible as retinal folds.



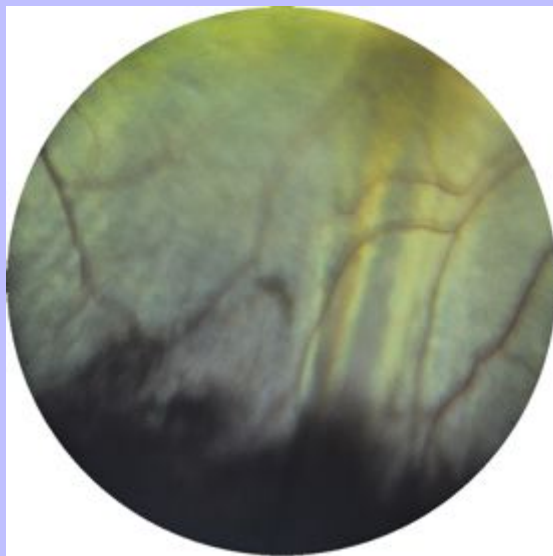

201

11.12 VASCULAR DISEASE

202

Figure 11-259 Congenital tortuous venules. The rest of the fundus is normal.



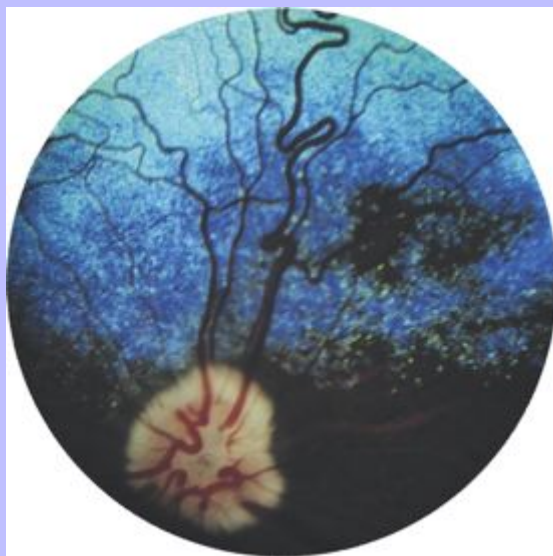

Color Atlas of Canine and Feline Ophthalmology

Figure 11-260 Preretinal arteriolar loop with shadow (*arrows*) in a giant schnauzer.

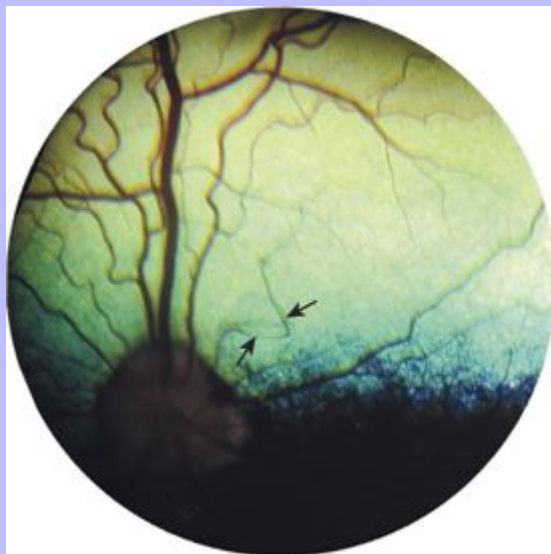

Figure 11-261 Vascular anomalies: preretinal venous loops (*arrow*), possible hyaloid remnants at the optic disk.

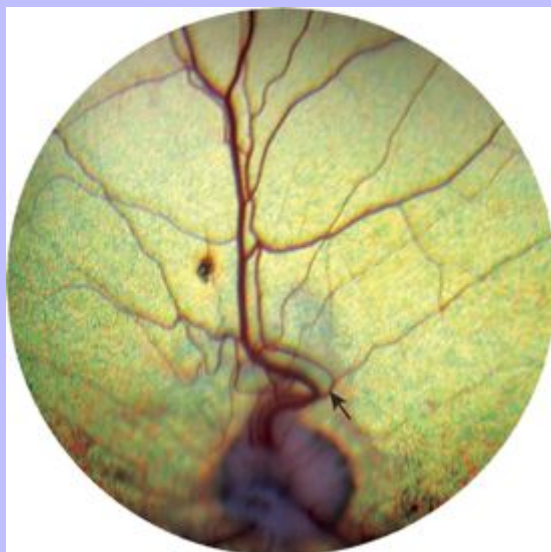

Figure 11-262 Lipemia retinalis in a dachshund with toxoplasmosis. Lipemia retinalis makes blood vessels look pink (red blood with white lipid added). There are multifocal gray opacities indicative of active chorioretinitis.



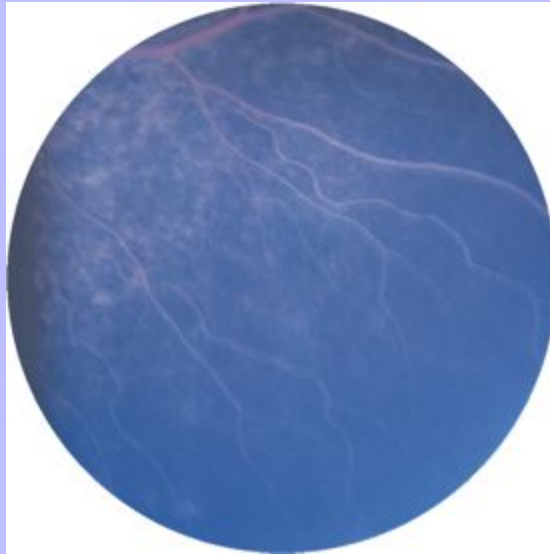

202

Figure 11-263 Lipemia retinalis.



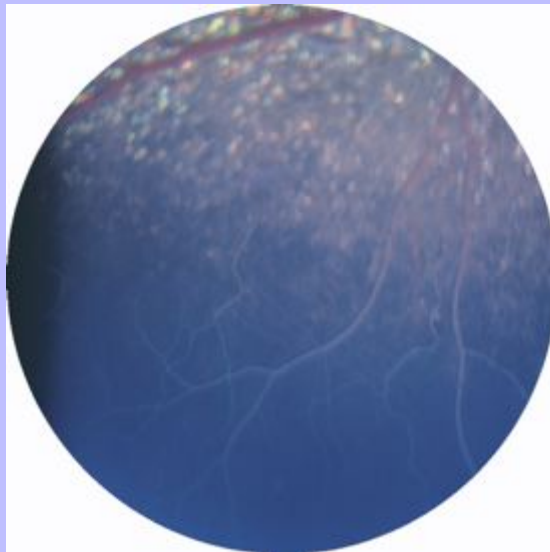

203

Color Atlas of Canine and Feline Ophthalmology

Figure 11-264 Engorged vessels in a dog with cardiac anomaly.

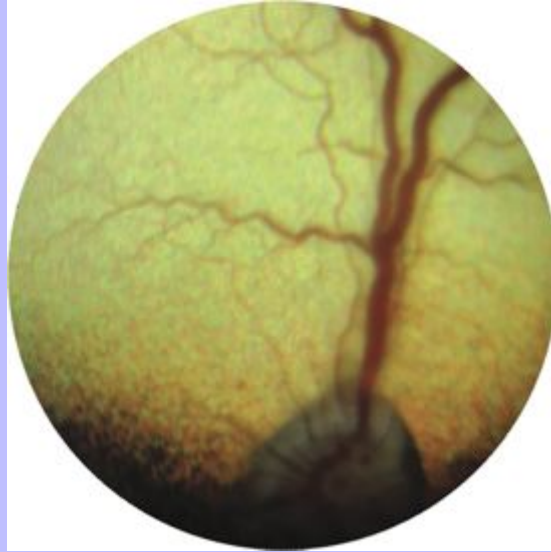

Figure 11-265 In cases of hypertensive retinopathy or bleeding from trauma or coagulopathies, hemorrhage may be seen at various levels in the retina or in front of the retina in the vitreous. The level of the hemorrhage may be determined by its appearance relative to retinal vessels (which are obscured if the hemorrhage is in the nerve fiber layer or the vitreous). The shape of small hemorrhages can also indicate depth; flame-shaped hemorrhages tend to lie in the nerve fiber or plexiform layers, whereas “dot and blot”-shaped focal hemorrhages may be located in the nuclear layers.

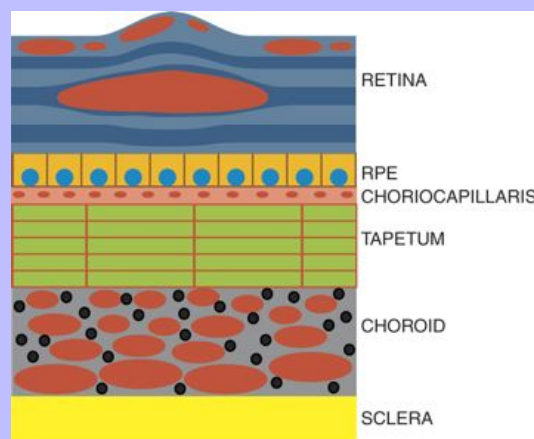

Figure 11-266 Retinal hemorrhage.



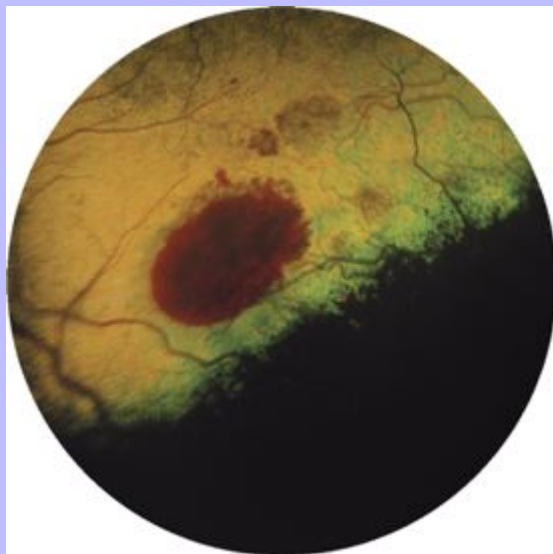

203

Figure 11-267 Hyperviscosity syndrome in a dog, with engorged venules, retinal petechiae, and hemorrhage.

204

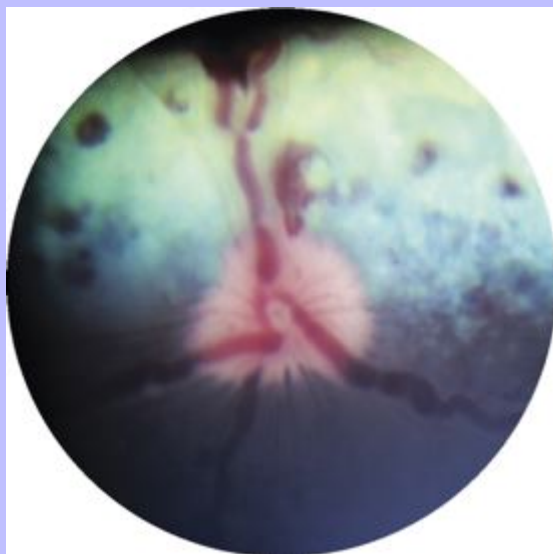

Figure 11-268 Retinal hemorrhage associated with a compressive injury to the chest in a dog.

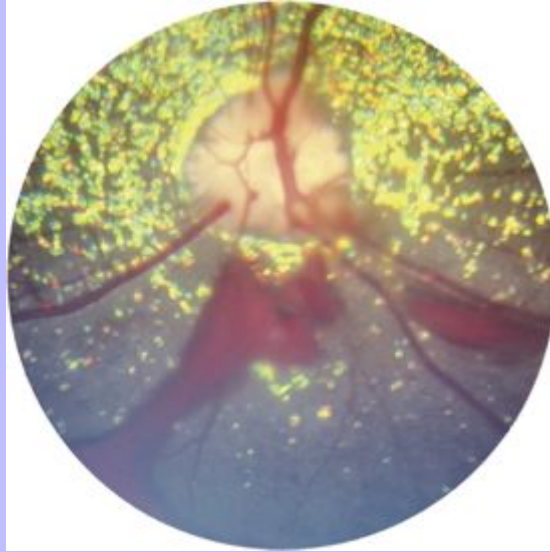

Figure 11-269 Retinal hemorrhage in a dog.

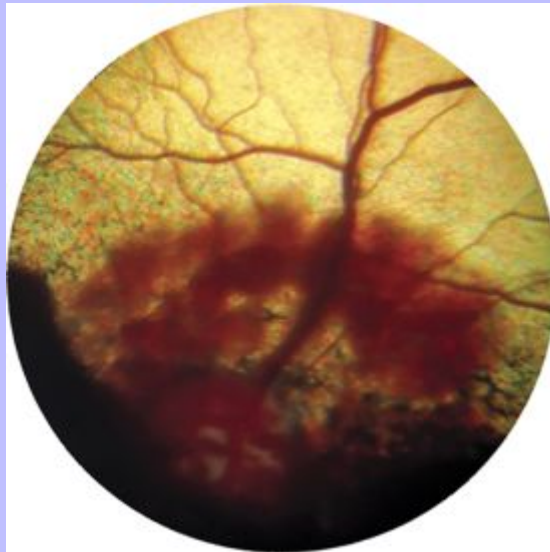

Figure 11-270 Preretinal hemorrhage in a sheltie.



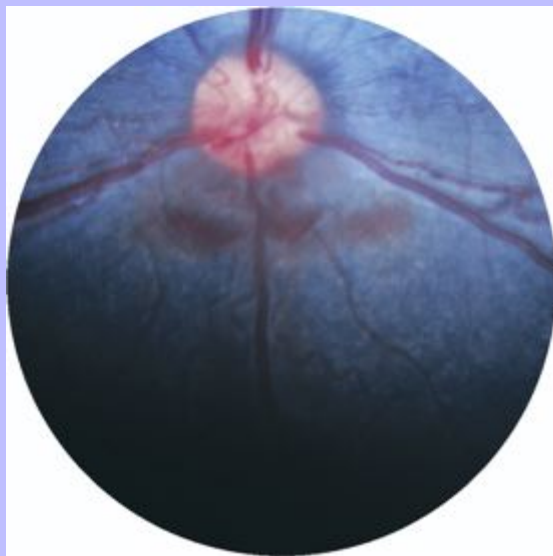

204

Figure 11-271 External photograph of retinal detachment resulting from Waldstrom's macroglobulinemia.



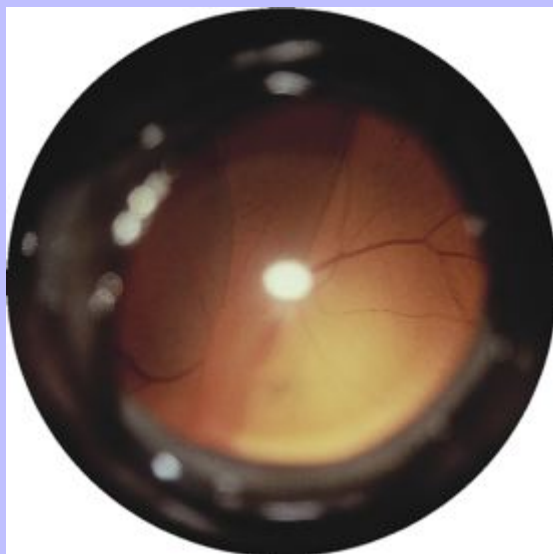

205

Color Atlas of Canine and Feline Ophthalmology

Figure 11-272 Preretinal hemorrhage in a cat in feline leukemia virus–associated anterior uveitis and anemia.

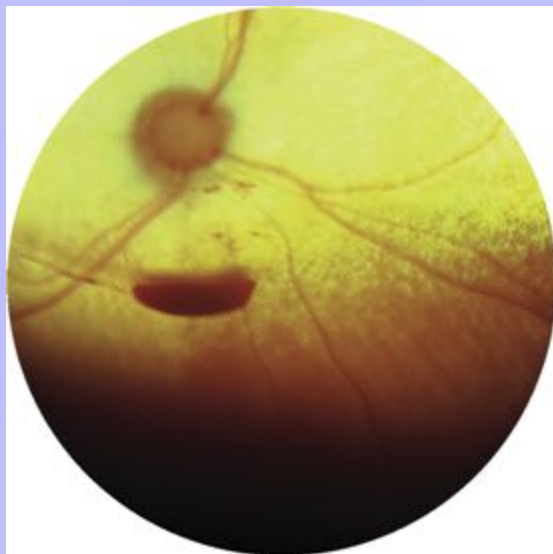

Figure 11-273 Cat with retinal folds and retinal hemorrhage resulting from hypertension.



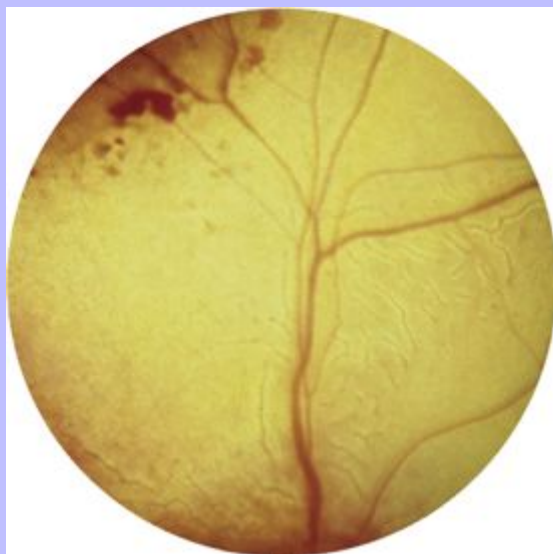

Color Atlas of Canine and Feline Ophthalmology

Figure 11-274 Cat with retinal edema and retinal and subretinal hemorrhage.



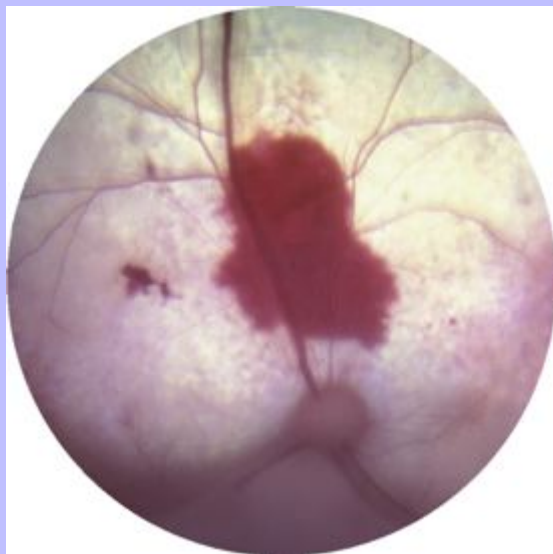

205

Figure 11-275 Hypertensive cat with retinal folds caused by subretinal serous exudate.



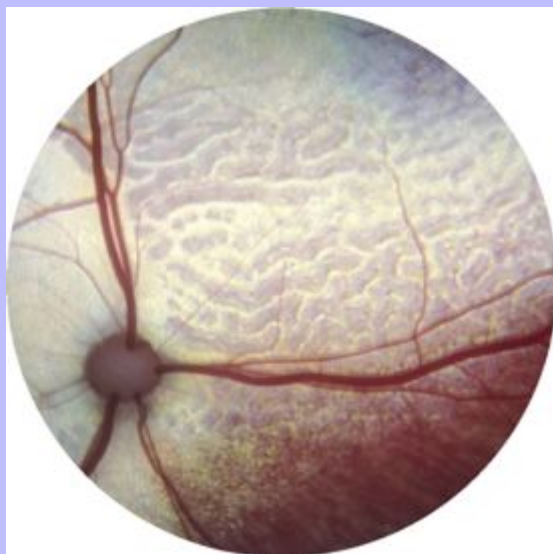

206

Color Atlas of Canine and Feline Ophthalmology

Figure 11-276 “Boxcar” lesions in the vessel of a cat with diffuse tapetal hyperreflectivity (retinal degeneration) secondary to systemic hypertension.

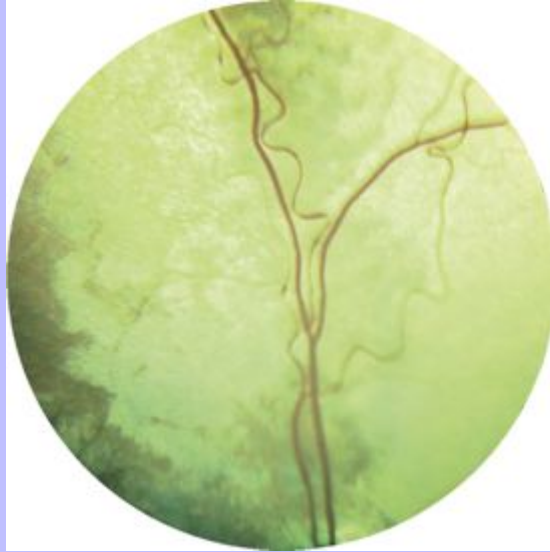

Figure 11-277 Hypertensive cat with aneurysms (*arrows*), small petechiae, retinal degeneration, and optic atrophy.



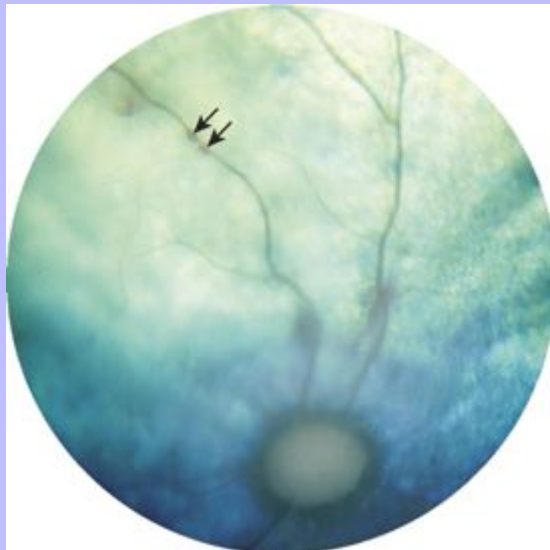

Color Atlas of Canine and Feline Ophthalmology

Figure 11-278 Hypertensive cat with bullous retinal detachment and retinal hemorrhage.



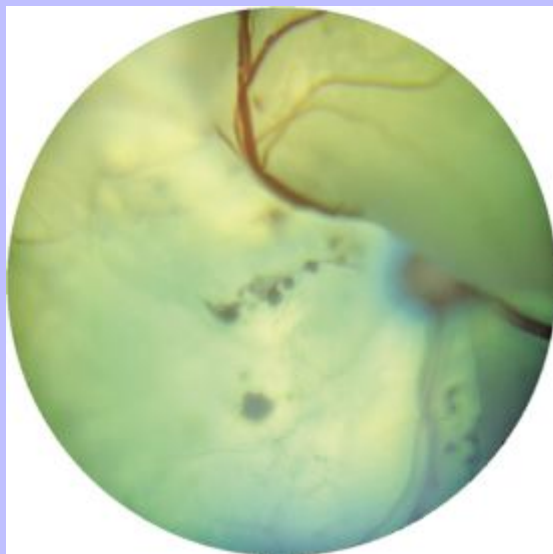

206

Figure 11-279 Hypertension in a cat. Total retinal detachment and retinal and preretinal hemorrhage are present.



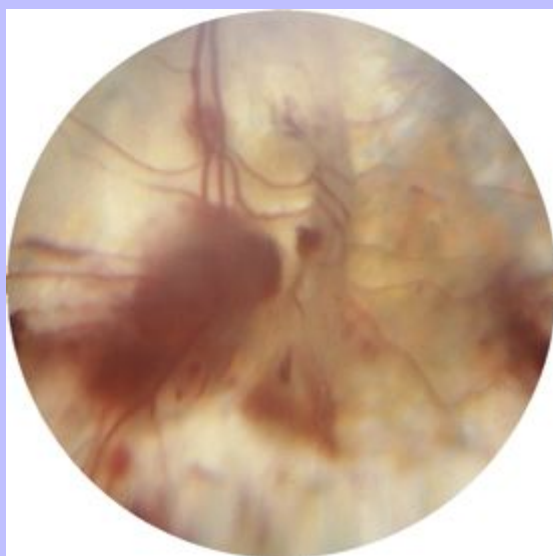

207

Color Atlas of Canine and Feline Ophthalmology

Figure 11-280 External photograph of hypertensive cat with retinal detachment. Retinal blood vessels usually cannot be seen clearly without an ophthalmoscope.

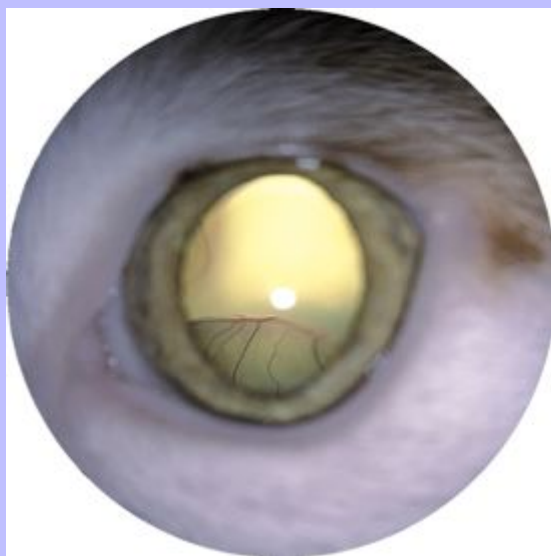

Figure 11-281 External photograph of hypertensive cat with retinal detachment and retinal hemorrhage.



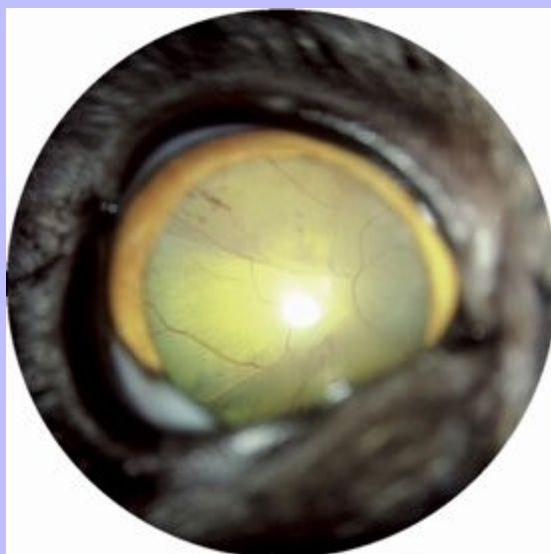

Color Atlas of Canine and Feline Ophthalmology

Figure 11-282 External photograph of hypertensive cat with bullous retinal detachment and retinal hemorrhage.



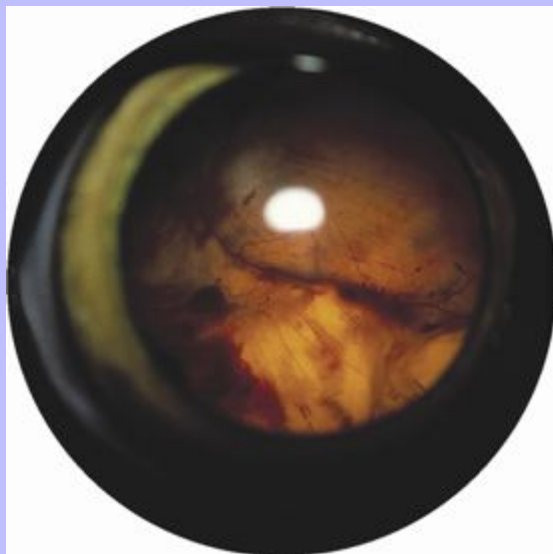

207

Figure 11-283 Cat with hypertension. Retinal detachment and hemorrhage are present.



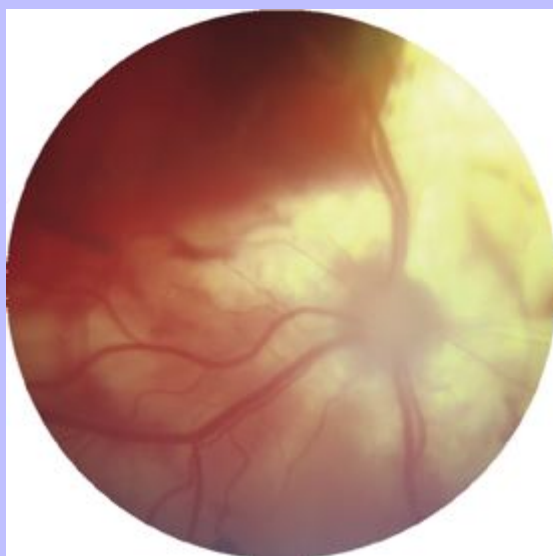

208

Color Atlas of Canine and Feline Ophthalmology

Figure 11-284 Hypertensive cat with total bullous detachment and retinal hemorrhage.



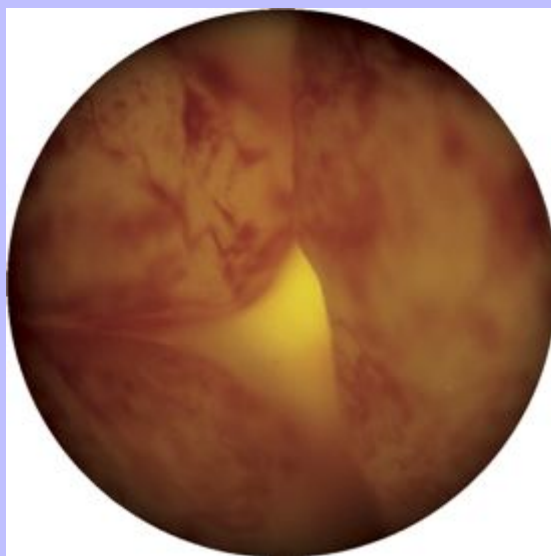

11.13 INACTIVE CHORIORETINITIS

Figure 11-285 Retinal degeneration and atrophy. This figure shows a focal lesion with localized thinning of the retina. The normal retina absorbs some light, but when its thickness is reduced less light is absorbed, and in the tapetal fundus more light entering the eye from an ophthalmoscope is reflected back to the observer. This results in the characteristic tapetal hyperreflectivity visible when a retinal degeneration in the tapetal fundus is viewed.



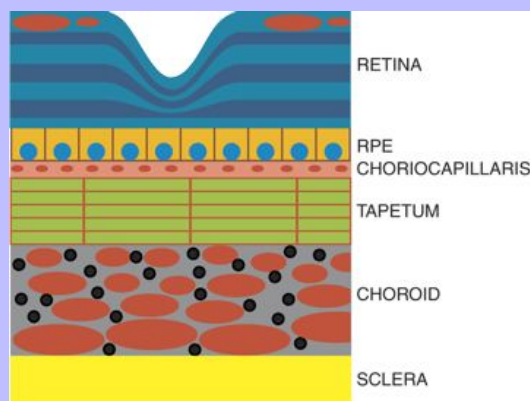

Color Atlas of Canine and Feline Ophthalmology

Figure 11-286 Multifocal hyperreflective areas above the disc in a dog recovering from inflammatory disease.



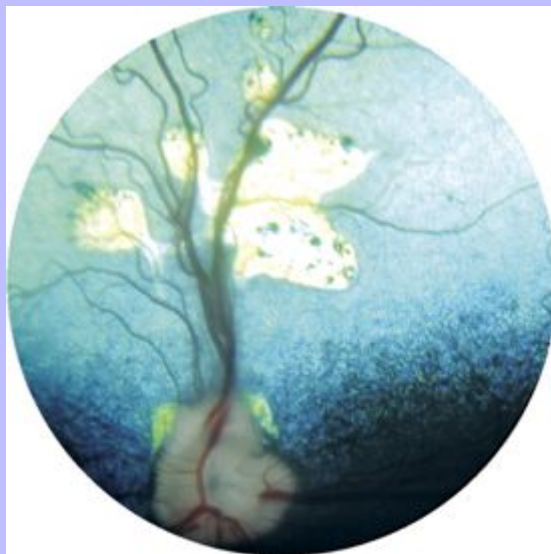

208

Figure 11-287 Retinal atrophy. In the nontapetal fundus the RPE reacts to degeneration of the overlying retina by undergoing depigmentation, migration, and hyperplasia and hypertrophy of cells, with focal areas becoming more pigmented than the surroundings. Similar pigmentary changes are visible in the tapetal and nontapetal fundus.

209



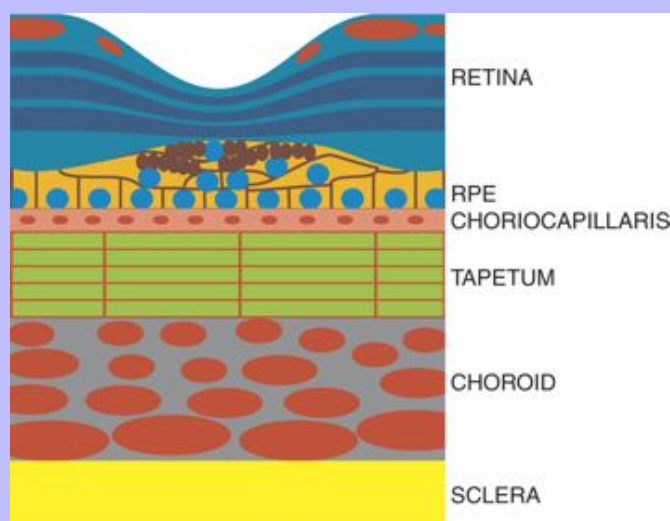

Color Atlas of Canine and Feline Ophthalmology

Figure 11-288 Massive chorioretinal scarring (hyperpigmented areas surrounded by hyperreflective areas in the tapetum) and optic atrophy (disc is gray and demyelinated) in a dog recovered from ehrlichiosis.

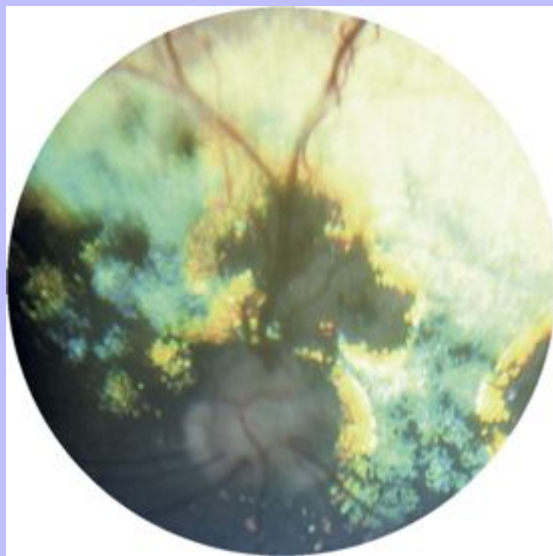

Figure 11-289 Focal chorioretinal scar of unknown cause in a dog.



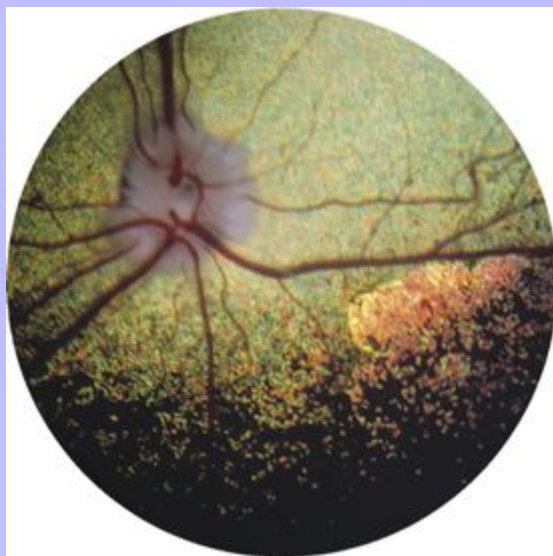

Color Atlas of Canine and Feline Ophthalmology

Figure 11-290 Multifocal chorioretinal scars in the tapetum secondary to distemper virus in a dog.



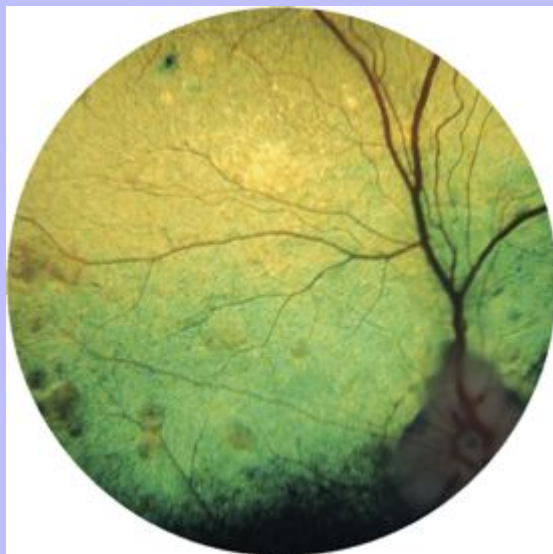

209

Figure 11-291 Ophthalmomyiasis in a dog, with focal areas of tapetum hyperreflectivity, color change, and secondary pigmentation.



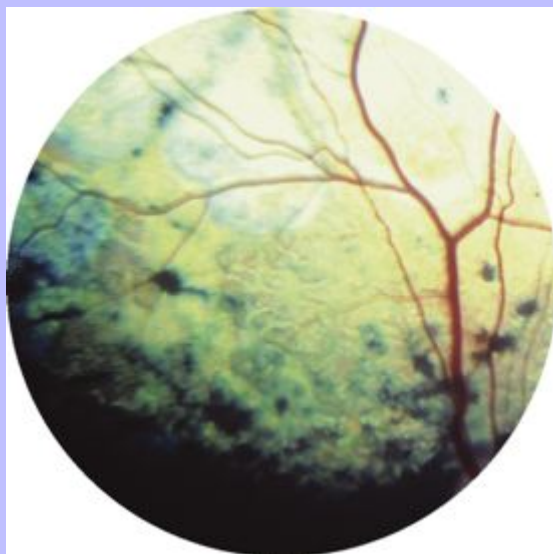

210

Color Atlas of Canine and Feline Ophthalmology

Figure 11-292 Ophthalmomyiasis in the tapetum of the same dog as shown in [Figure 11-291](#). Note the hyperreflective tracks and pigment spots.

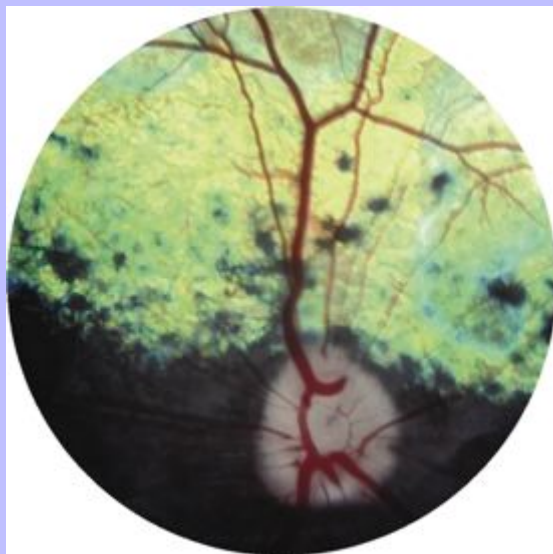

Figure 11-293 Chronic chorioretinitis in a dachshund, with multifocal gray-white areas (retinal edema and exudate) in the nontapetum. Choroidal vessels are visible in some areas in which inflammation has been succeeded by focal retinal atrophy.



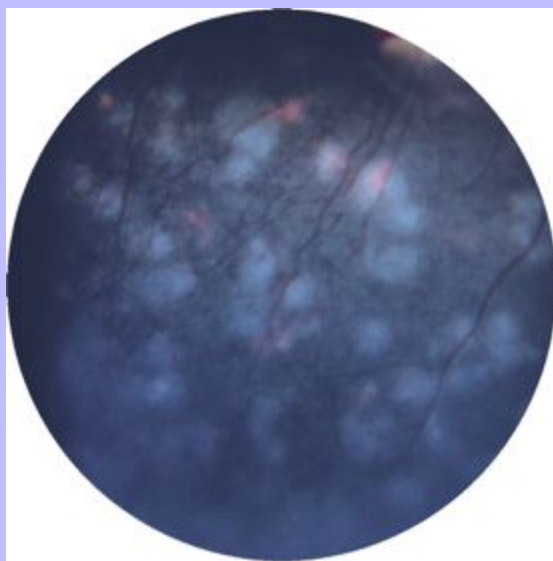

Color Atlas of Canine and Feline Ophthalmology

Figure 11-294 Depigmented lesions in the nontapetum of the same dog as in [Figure 11-293](#).



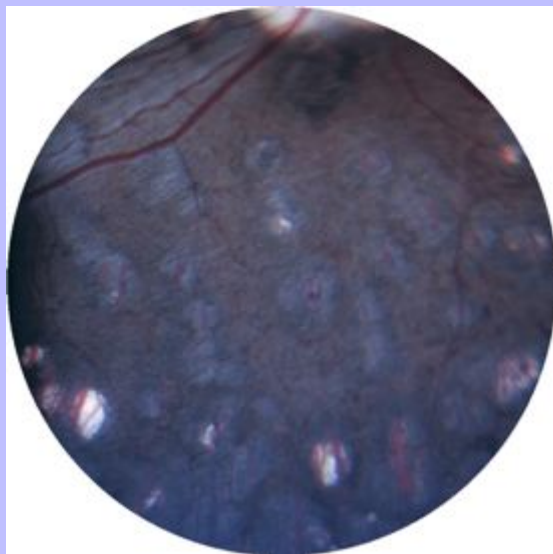

210

Figure 11-295 Multifocal white opacities in the nontapetum of a dog. The dog had active chorioretinitis and retinal detachment, which resolved with corticosteroid treatment. Normal choroidal vasculature (pink horizontal streaks) can just be seen through the pigment epithelium.

211

Figure 11-296 Multifocal white opacities in the nontapetum of an American cocker spaniel. The dog had active chorioretinitis and retinal detachment, which resolved with corticosteroid treatment.

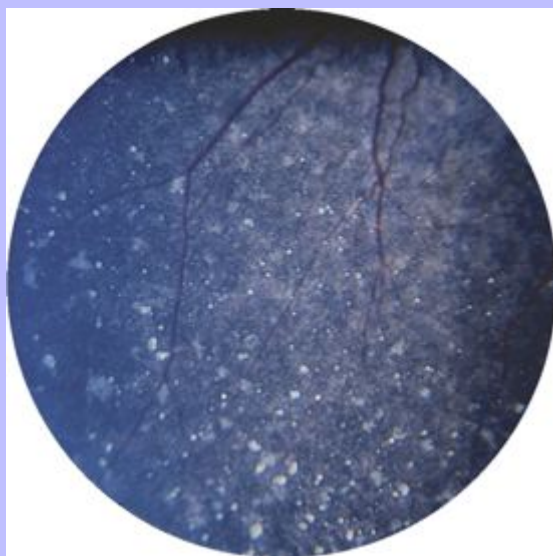

Figure 11-297 Multifocal pigmentary abnormalities and hard exudates in canine eye with resolving chorioretinitis.



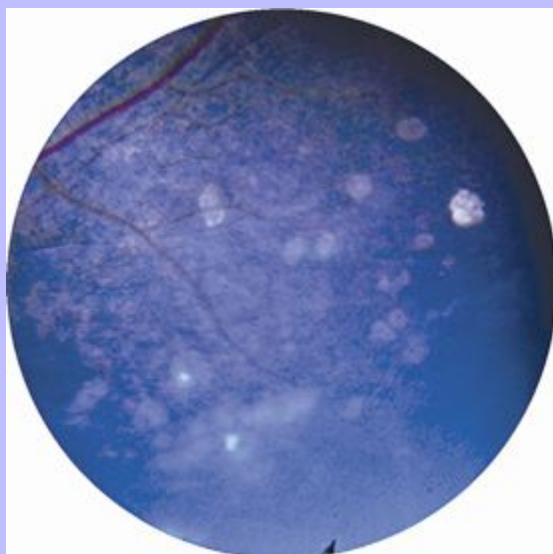

Color Atlas of Canine and Feline Ophthalmology

Figure 11-298 Internal ophthalmomyiasis in a dog. Note the pale tracks in the nontapetum and scarring below the optic disc.



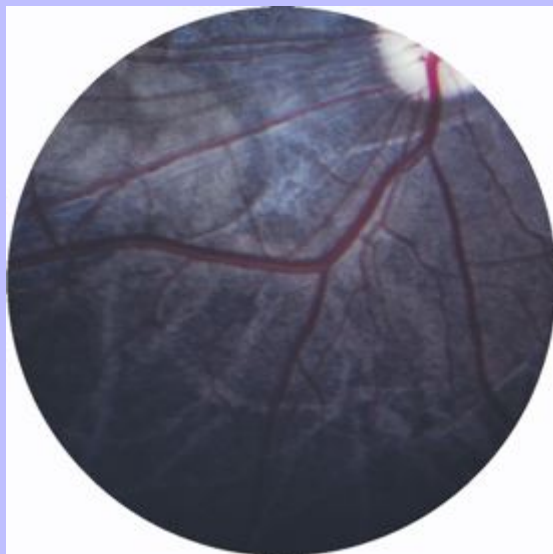

211

Figure 11-299 Internal ophthalmomyiasis in the same dog as in [Figure 11-298](#). This is a more peripheral view. Note the pale tracks in the nontapetum.



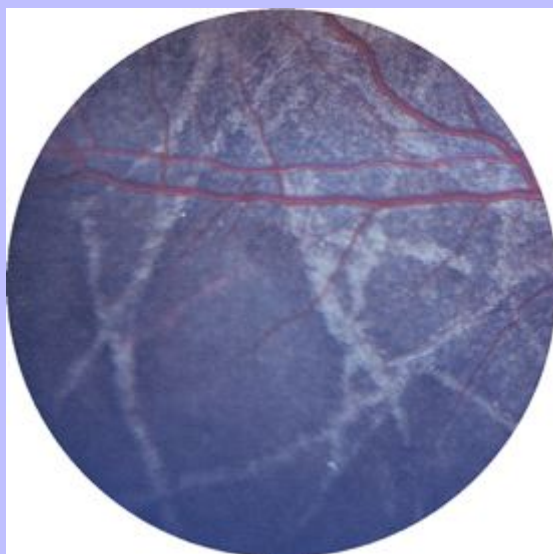

212

Figure 11-300 Vitreal fibrosis and retinal scarring in a dog.



Figure 11-301 Multifocal chorioretinal scars in the nontapetum, visible as depigmented areas resulting from distemper virus infection in a poodle.

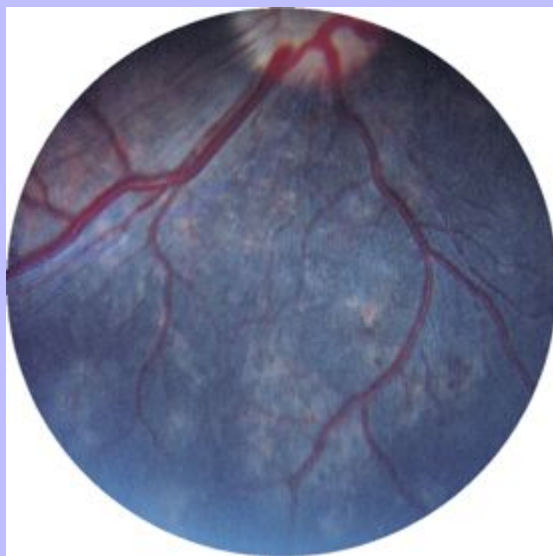

Figure 11-302 Multifocal retinal degeneration secondary to chorioretinitis that had been controlled with corticosteroids. Large areas of RPE depigmentation are present.



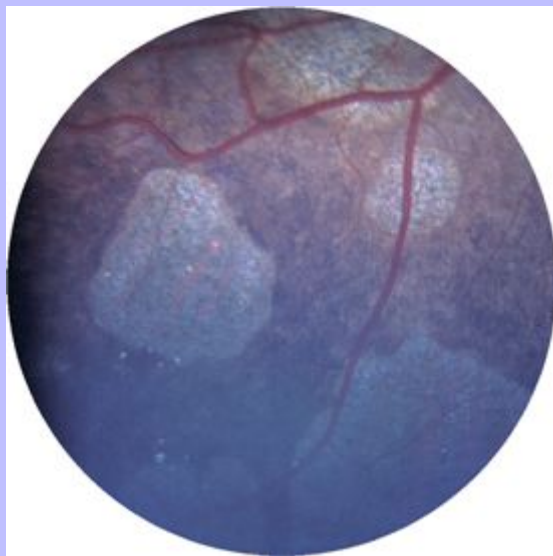

212

Figure 11-303 Depigmentation (degeneration) in the nontapetal retina of a dog with a pituitary tumor. A recordable electroretinogram was present in this eye.



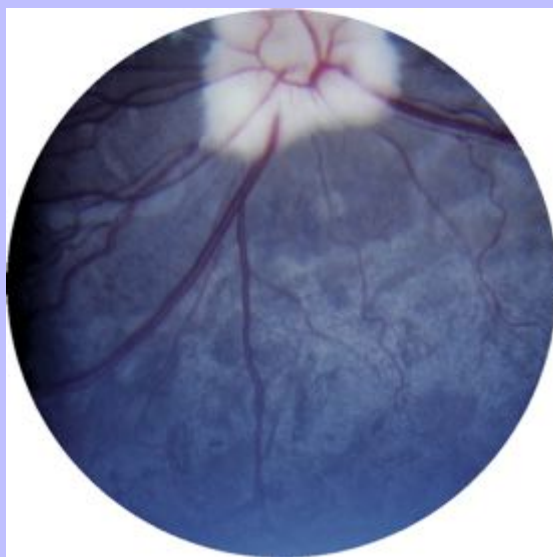

213

Color Atlas of Canine and Feline Ophthalmology

Figure 11-304 Chronic chorioretinitis of unknown cause in the nontapetum of a dachshund. The condition was responsive to corticosteroids. This is the same dog as in [Figures 11-293](#) and [11-294](#), but later in the disease process. Depigmentation focally reveals choroidal vessels, underlying sclera, and hyperpigmentation.

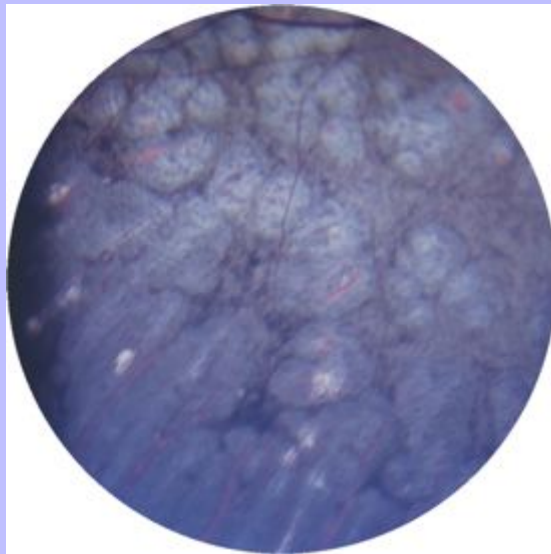

Figure 11-305 Cat with ophthalmomyiasis, with inactive lesions from previous migrating parasite. (Courtesy Dr. E. Dan Wolf.)

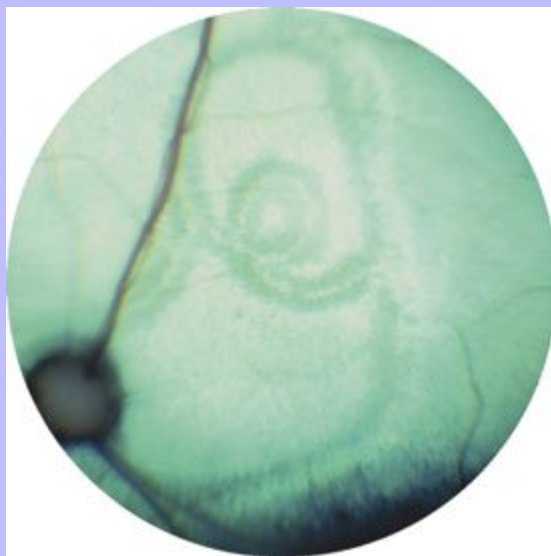

Figure 11-306 Cat with multifocal hyperreflective and hyperpigmented chorioretinal scars secondary to treated histoplasmosis.



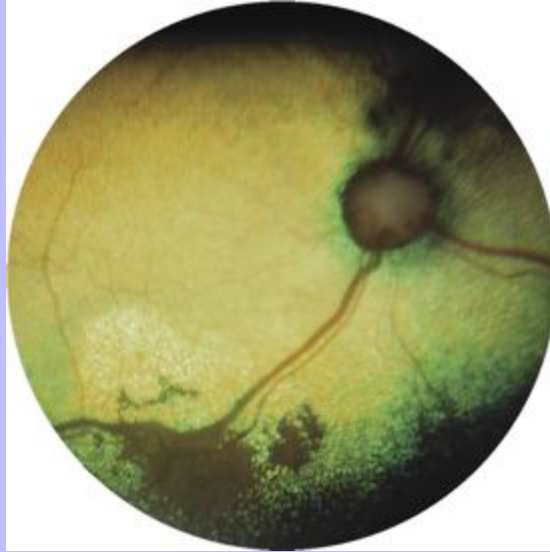

Color Atlas of Canine and Feline Ophthalmology

12 Chapter 12 Optic Nerve

214

12.1 INTRODUCTION

The optic nerve enters the eye through the lamina cribrosa of the sclera. In cats the normal optic nerve loses its myelination as it enters the eye. In dogs the nerve retains some degree of myelination as it passes through the sclera and loses the myelin as it radiates into the nerve fiber layer of the retina. The shape of the optic nerve in cats is normally fairly circular, whereas in dogs the extent of myelination determines the shape—which may be quite irregular, especially in some breeds.

Lesions of the nerve may be developmental or acquired. The most common developmental conditions are optic nerve hypoplasia (aplasia is rare), in which the nerve leaving the eye has reduced or absent nerve fibers and retinal ganglion cells (resulting most often in blindness), and coloboma, in which a defect of fusion of the developing optic cup results in a deep fissure or hole in the nerve head (which may be abnormally large) and occasionally adjacent sclera, choroid, and retina. The extent of visual impairment depends on the size of the defect. Colobomas are most frequently seen in dogs with collie eye anomaly.

Acquired lesions of the optic nerve include papilledema or optic disc edema, optic neuritis, and optic atrophy. These conditions can be divided by clinical appearance into those in which the disc appears swollen (papilledema, disc edema, and neuritis) and optic atrophy, in which the disc loses its myelination and vascularity and develops a dark gray color. The various entities in which the disc is swollen may be difficult to differentiate clinically.

Optic disc edema is swelling of the optic nerve head and may be associated with conditions such as acute glaucoma, uveitis, and very low intraocular pressure after surgery or optic nerve tumors. The disc appears fluffier and raised, with indistinct edges and with edema that radiates into the peripapillary retina. Vision may or may not be affected, depending on the cause.

Papilledema implies bilateral edema of the optic nerve head seen in the fundusoscopic view. It develops from stasis of axoplasmic flow, often resulting from elevated cerebrospinal fluid pressure associated with central nervous system (CNS) tumors. The eyes retain sight unless central blindness occurs because of the lesion in the brain.

214

215

Optic neuritis is inflammation of the optic nerve that may be associated with infectious diseases (e.g., distemper or cryptococcosis) or may be idiopathic and presumed to be an autoimmune disease. The optic nerve head and disc appear edematous and raised with irregular indistinct borders and edema that radiates into the retina. Hemorrhage may be present in the nerve and peripapillary retina or preretinal vitreous, and vitreal exudate may partially obscure the nerve. Optic neuritis results in loss of vision in the affected eye.

Optic atrophy most commonly develops secondarily to optic neuritis, glaucoma, and retinal degenerations.

Color Atlas of Canine and Feline Ophthalmology

Figure 12-1 Optic nerve hypoplasia in a Samoyed. The retina is severely degenerate. This extent of degeneration is not necessarily seen in association with optic nerve hypoplasia.

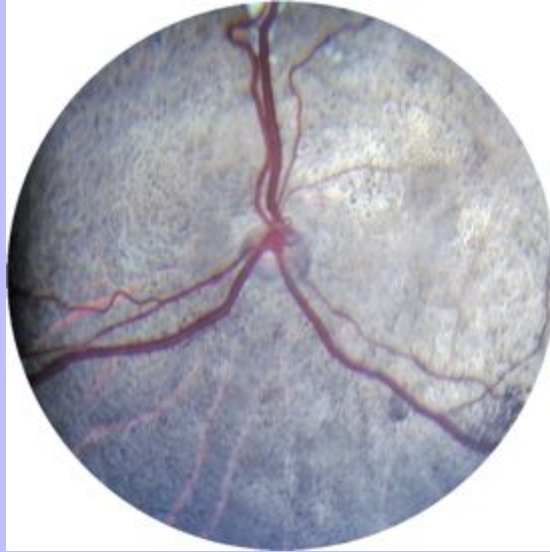

Figure 12-2 Optic nerve hypoplasia in a Labrador retriever cross-breed.



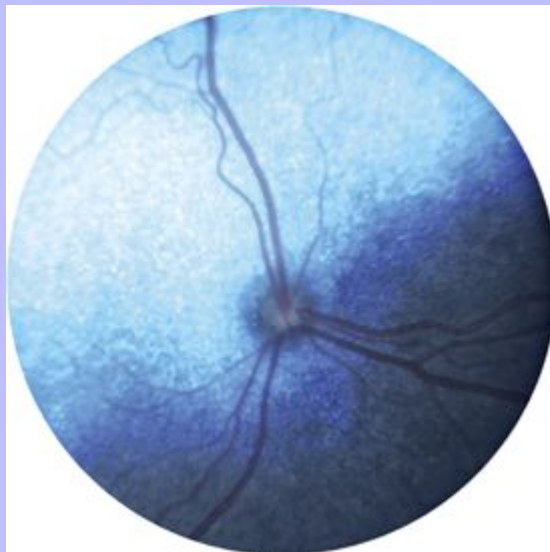

Color Atlas of Canine and Feline Ophthalmology

Figure 12-3 Optic nerve hypoplasia in a Russian wolfhound. (Courtesy Dr. Robert Playter.)



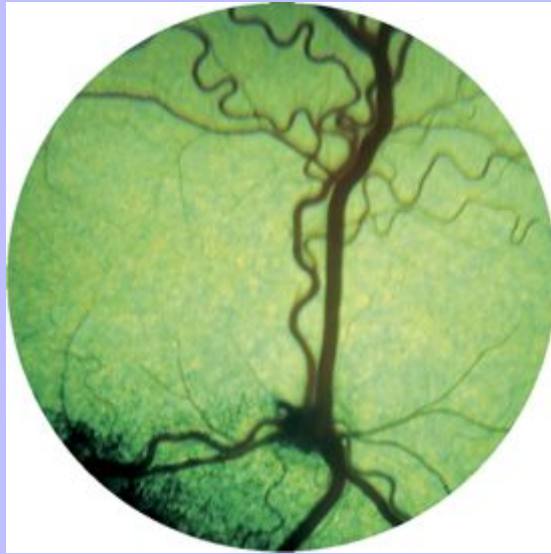

215

Figure 12-4 Optic nerve hypoplasia in a poodle.



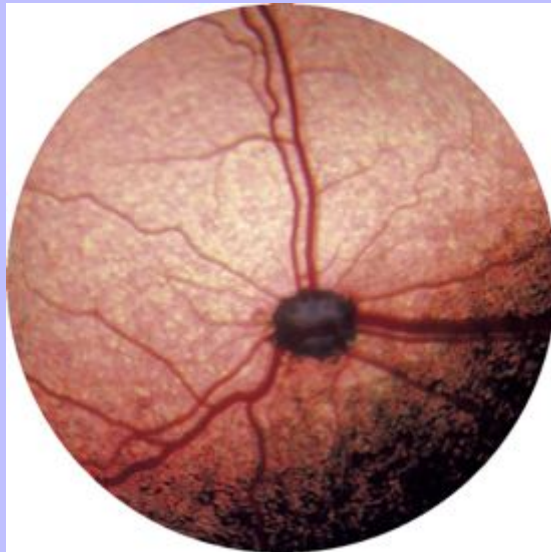

216

Color Atlas of Canine and Feline Ophthalmology

Figure 12-5 A focal coloboma at the 10 o'clock position in the optic nerve of an Australian shepherd.

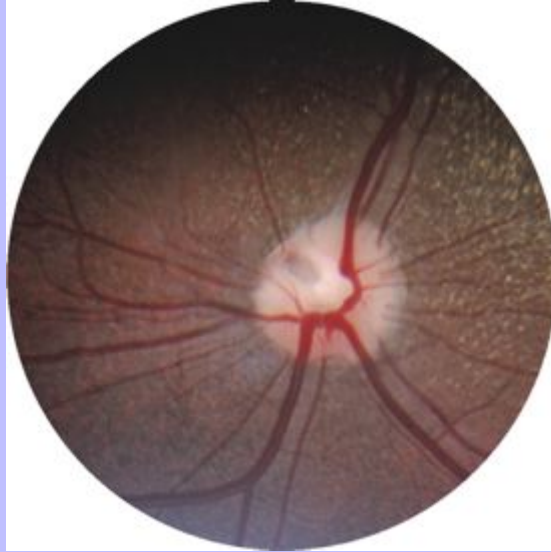

Figure 12-6 Papilledema secondary to CNS neoplasia that is affecting the cerebral cortex. Edema of the optic nerve can occur in association with mass lesions of the orbit or optic nerve (pressure on or in the nerve) or because of elevations in cerebrospinal fluid pressure associated with brain tumors.



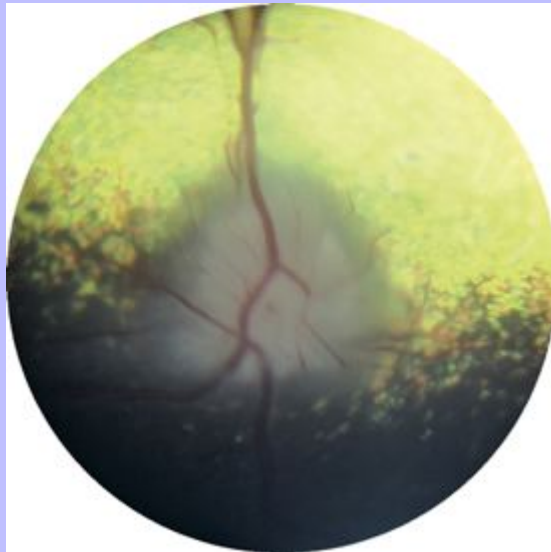

Color Atlas of Canine and Feline Ophthalmology

Figure 12-7 Papilledema in a poodle with a frontal lobe tumor.



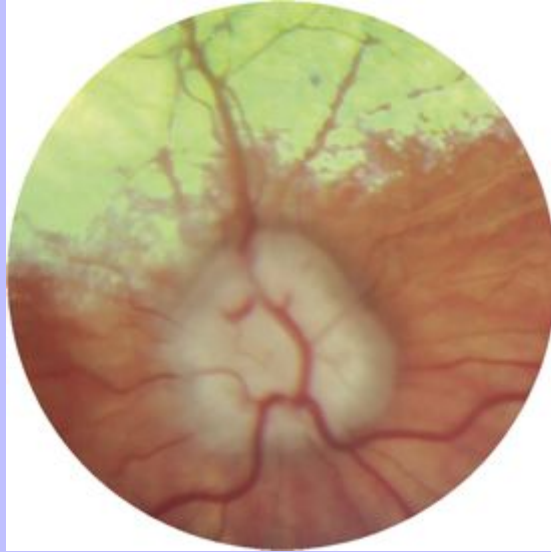

216

Figure 12-8 Papilledema, optic nerve, and retinal hemorrhages secondary to ehrlichiosis and coccidioidomycosis.



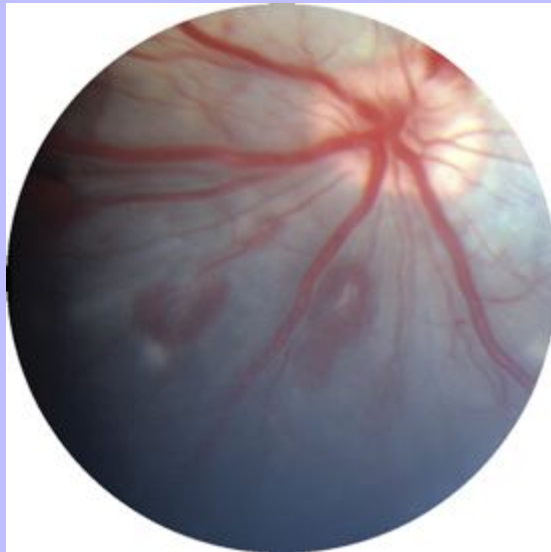

217

Color Atlas of Canine and Feline Ophthalmology

Figure 12-9 Lipemia retinalis and papilledema in a mixed-breed dog with a retrobulbar meningioma.

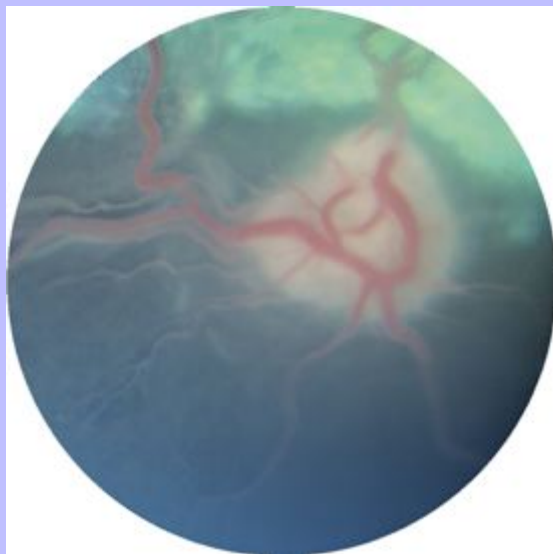

Figure 12-10 Doberman with granulomatous meningoencephalomyelitis (GME), with optic neuritis, chorioretinitis, and retinal hemorrhage.



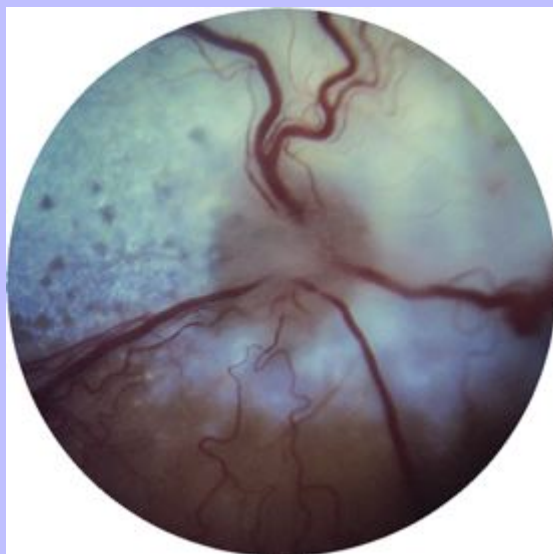

Color Atlas of Canine and Feline Ophthalmology

Figure 12-11 Optic neuritis with peripapillary edema and retinal hyperpigmentation in a cocker spaniel.



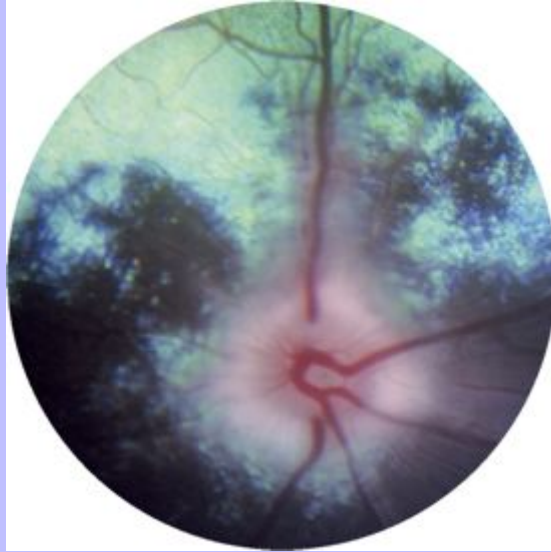

217

Figure 12-12 A-B **A** Normal optic nerve in the right eye in a Chihuahua with retrobulbar optic neuritis. **B**, Optic neuritis in the left eye of the same dog with retrobulbar optic neuritis. Note the pinker color (vascular hyperemia) and the indistinct margin of the nerve compared with the normal right eye.

218



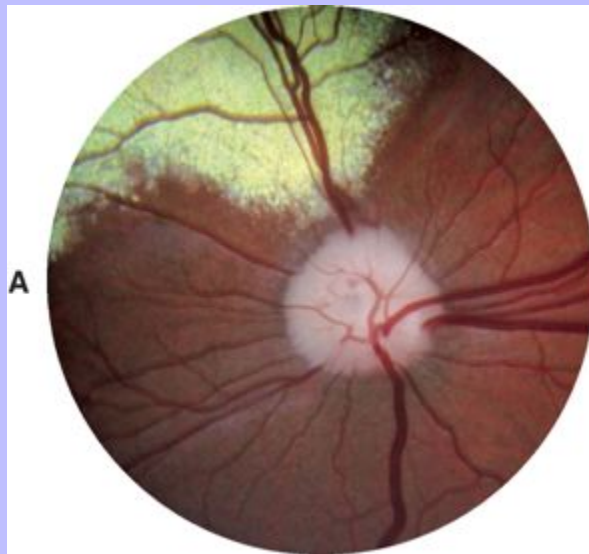

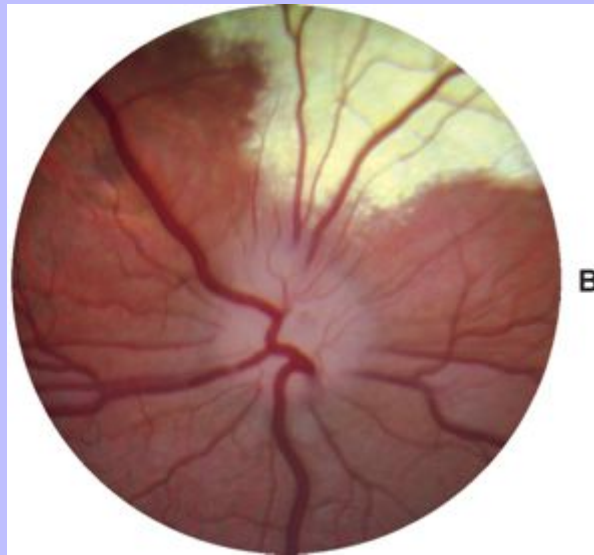

Figure 12-13 Optic neuritis with chorioretinitis and retinal detachment.

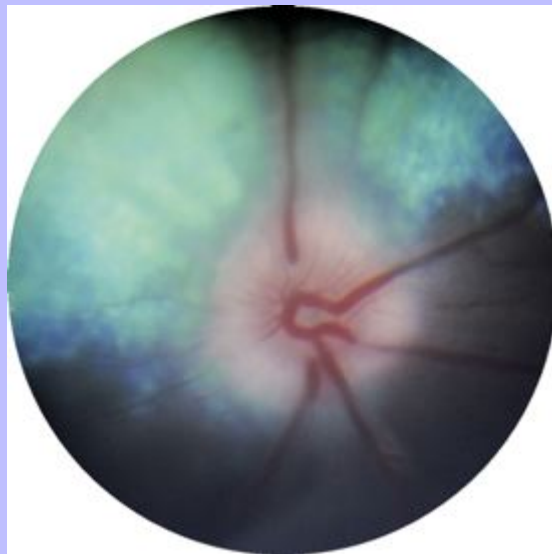

Figure 12-14 Optic neuritis, peripapillary edema.



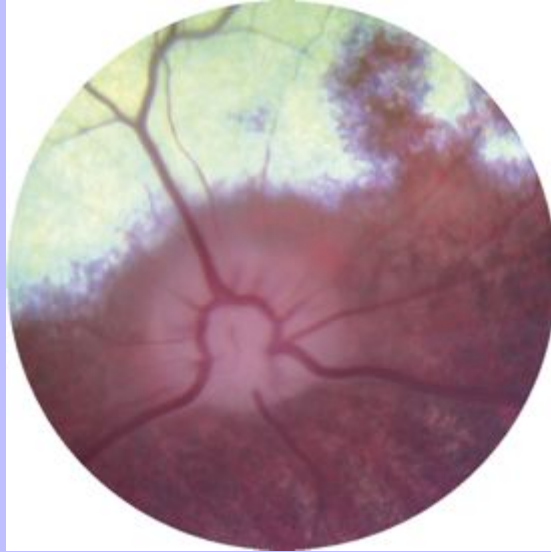

218

Figure 12-15 Optic atrophy and retinal atrophy after proptosis in a Lhasa apso.



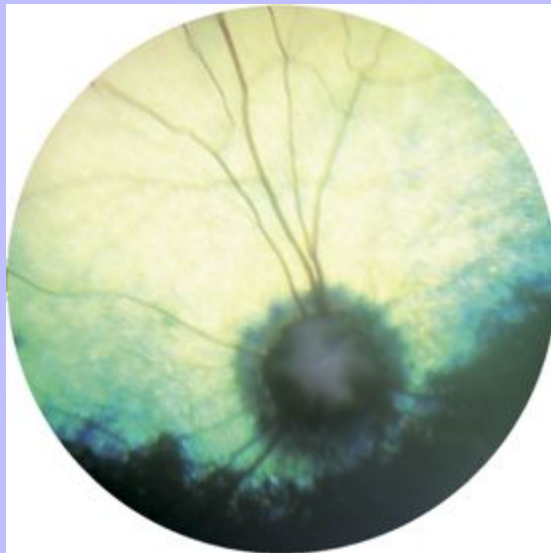

219

Color Atlas of Canine and Feline Ophthalmology

Figure 12-16 Advanced optic nerve cupping and atrophy in a basset hound with chronic glaucoma.

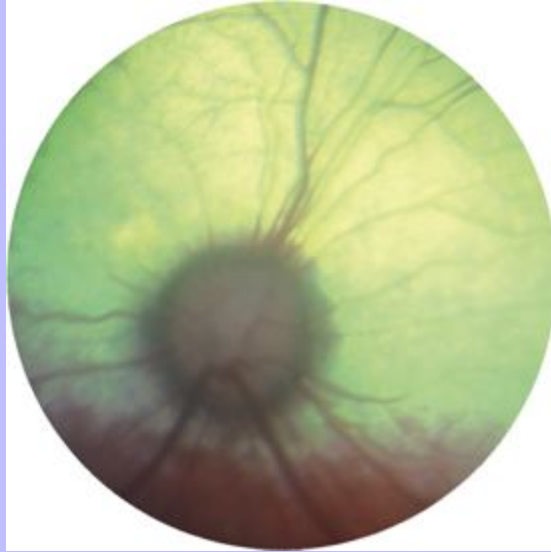

Figure 12-17 Retinal and optic nerve atrophy secondary to glaucoma and Vogt-Koyanagi-Harada-like syndrome in a golden retriever.



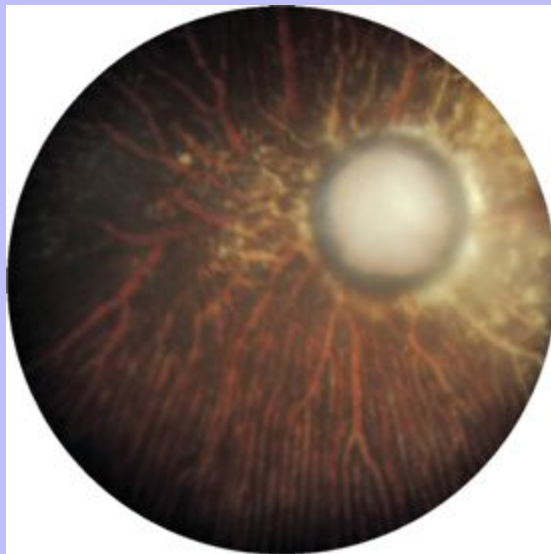

Color Atlas of Canine and Feline Ophthalmology

13 Chapter 13 Orbit

220

13.1 INTRODUCTION

The conditions involving the eye and orbit essentially can be divided into those in which the eye itself is abnormally sized (e.g., microphthalmos, phthisis bulbi, glaucoma) and those in which the position of the eye in the orbit is abnormal because of either an increase or decrease in other orbital contents or a traumatic displacement of the eye from the orbit (proptosis). Microphthalmos is a developmental condition often associated with other congenital ocular lesions that may be inherited or may result from some physical or inflammatory insult to the developing eye. The globe looks smaller and more recessed into the orbit. Phthisis bulbi is a shrinking of the globe resulting from reduced aqueous humor production secondary to chronic inflammation or glaucoma.

Enophthalmos is recession of the normally sized eye within the orbit. The condition may result from loss of other ocular contents (fat) or from scarring caused by inflammation. Enophthalmos is also seen as a component of Horner's syndrome, because of sympathetic denervation of the circumferentially arranged muscle fibers in the orbital cone that help maintain the normal position of the globe.

Exophthalmos is a protrusion of the globe resulting from the presence of a space-occupying lesion in the orbit (inflammation or infection, neoplasia, zygomatic salivary gland enlargement, vascular malformation, or myositis).

Proptosis is usually traumatic and results in forward displacement of the globe from the orbit. The proptosed globe may undergo varying degrees of injury—most notably, avulsion of extraocular muscles or the optic nerve.

220

Figure 13-1 Microphthalmia in a blind and deaf Australian shepherd.

221

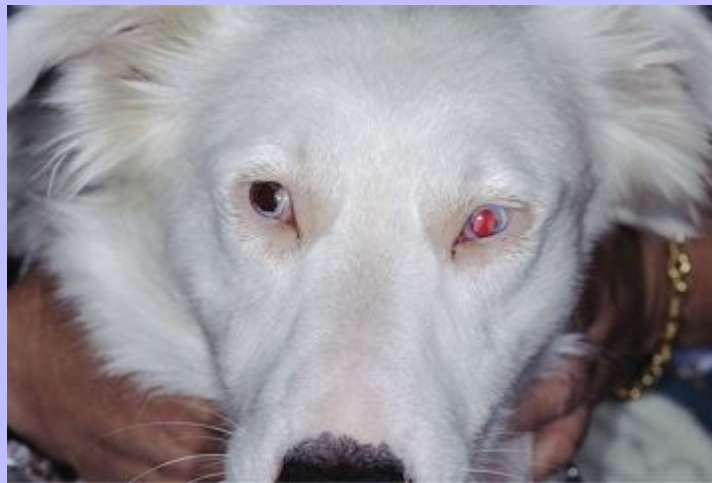

Color Atlas of Canine and Feline Ophthalmology

Figure 13-2 Coloboma of the iris associated with hereditary multiple ocular anomalies in an Australian shepherd.



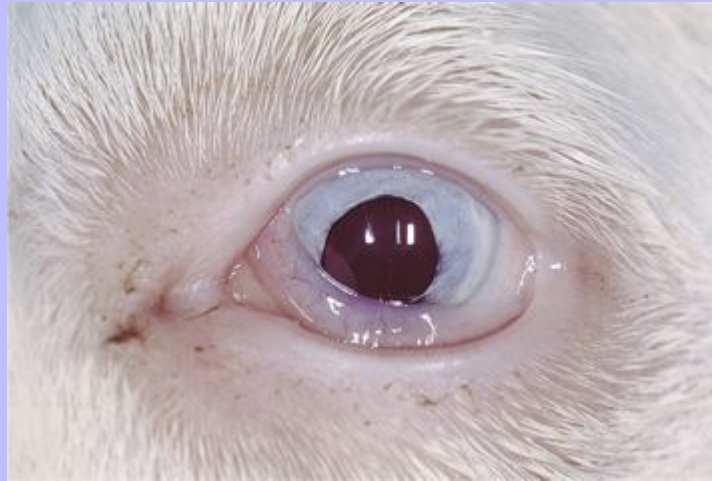

Figure 13-3 Two views of the same eye of the dog shown in [Figure 13-2](#). This Australian shepherd has hereditary multiple ocular anomalies. A large staphyloma (*arrows*) is present in the peripheral fundus, with choroidal dysplasia (choroidal vessels not formed). The purple streak is the long posterior ciliary artery.



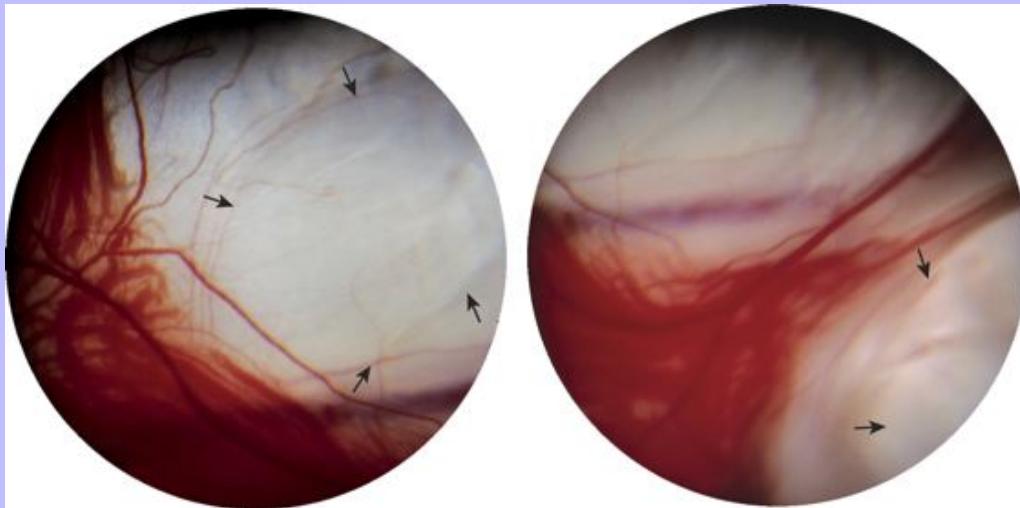

221

Figure 13-4 A German shepherd dog with phthisis bulbi, apparent enophthalmos, and corneal edema secondary to traumatic uveitis.



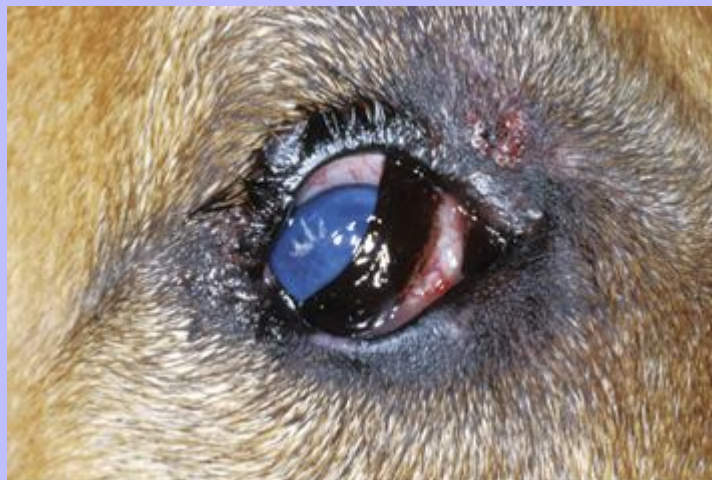

Figure 13-5 Enophthalmos in both eyes resulting from emaciation.



Color Atlas of Canine and Feline Ophthalmology

Figure 13-6 Enophthalmos of the right eye in a Great Dane.



Figure 13-7 Dog with multiple myeloma. Exophthalmos of the left eye causing exposure keratitis, “red eye,” and chemosis.



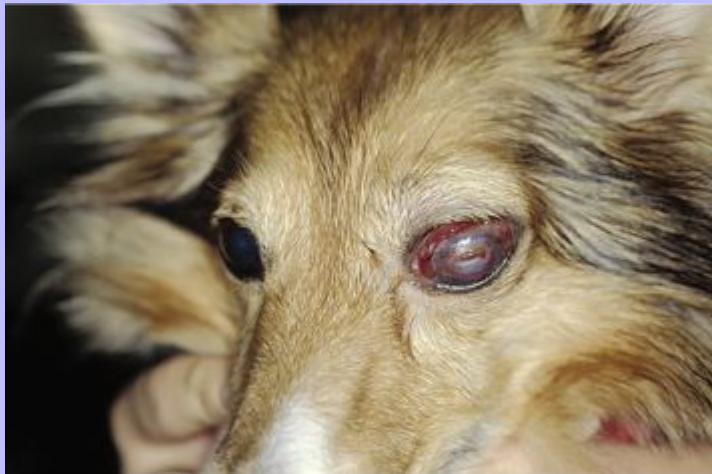

222

Figure 13-8 Exophthalmos in the right eye in a basset hound.

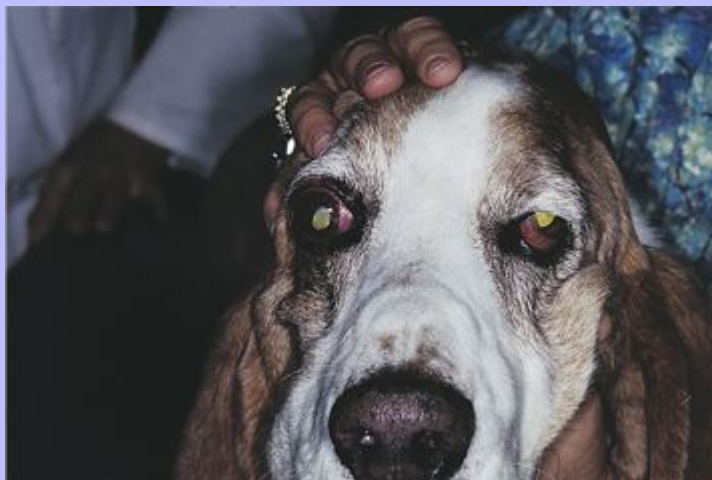

Figure 13-9 “Red eye”—corneal neovascularization and edema in an exophthalmic globe.



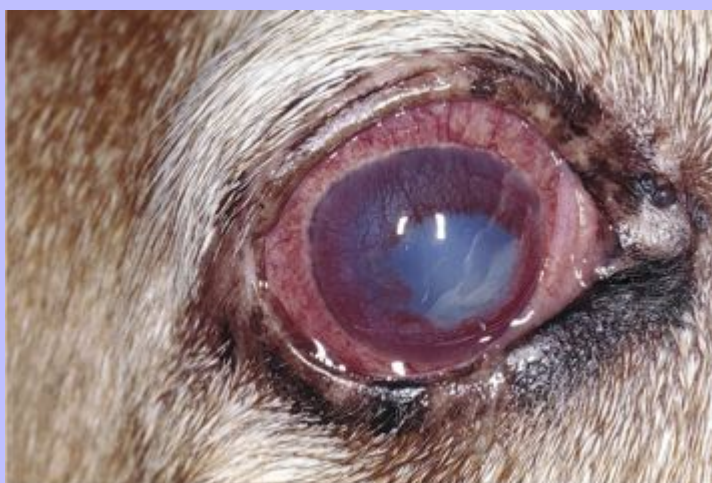

Color Atlas of Canine and Feline Ophthalmology

Figure 13-10 A-B **A**, Weimaraner with exophthalmos of the left eye resulting from zygomatic sialocele. **B**, Close-up of left eye showing nictitans protrusion and chemosis.



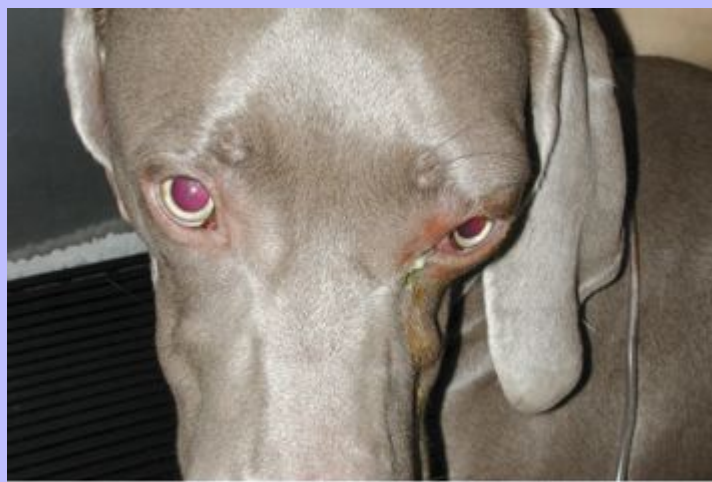

A



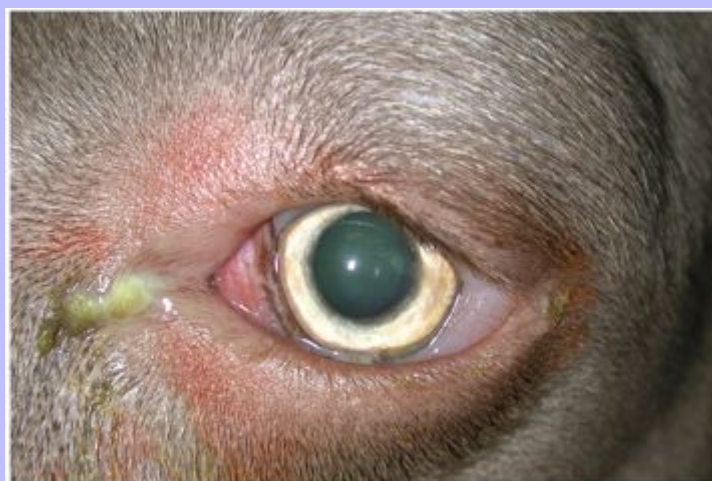

B

Color Atlas of Canine and Feline Ophthalmology

Figure 13-11 Exophthalmos of the left eye with protrusion of nictitans resulting from orbital squamous cell carcinoma.



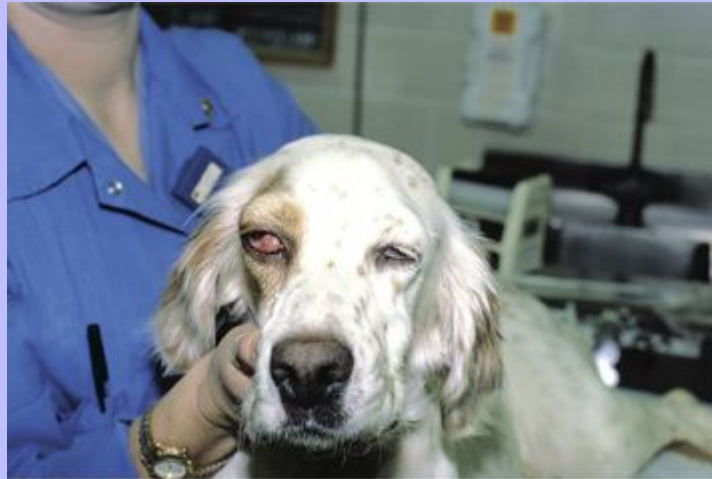

223

Figure 13-12 Exophthalmos in both eyes in a young golden retriever with extraocular myositis.



224

Color Atlas of Canine and Feline Ophthalmology

Figure 13-13 Exophthalmos in both eyes in a young golden retriever with extraocular myositis.



Figure 13-14 Muscle fibrosis secondary to retrobulbar extraocular myositis in a young golden retriever. Note the ventrolateral exotropia.



Color Atlas of Canine and Feline Ophthalmology

Figure 13-15 Exophthalmos of the right eye resulting from retrobulbar fibrosarcoma. Note the prolapsed nictitans. (Courtesy Dr. Nancy Bromberg.)



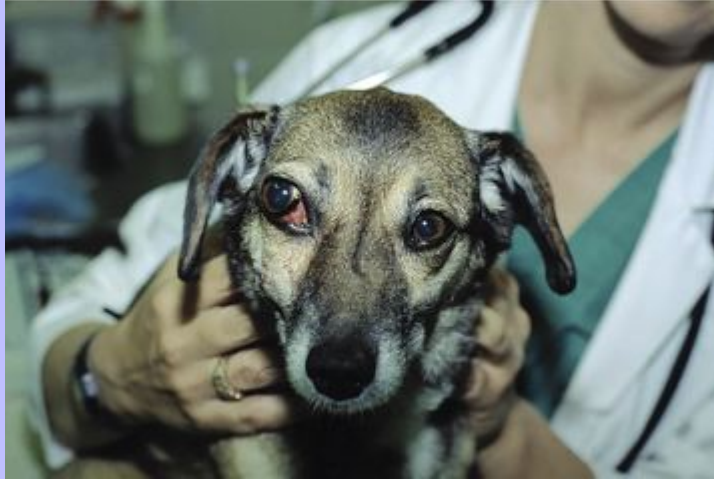

224

Figure 13-16 Exophthalmos of the right eye, lateral globe deviation, and mydriasis resulting from optic nerve meningioma.



225

Color Atlas of Canine and Feline Ophthalmology

Figure 13-17 Traumatic proptosis (corrected) resulted in subconjunctival hemorrhage, lateral strabismus, and torn medial rectus muscle.



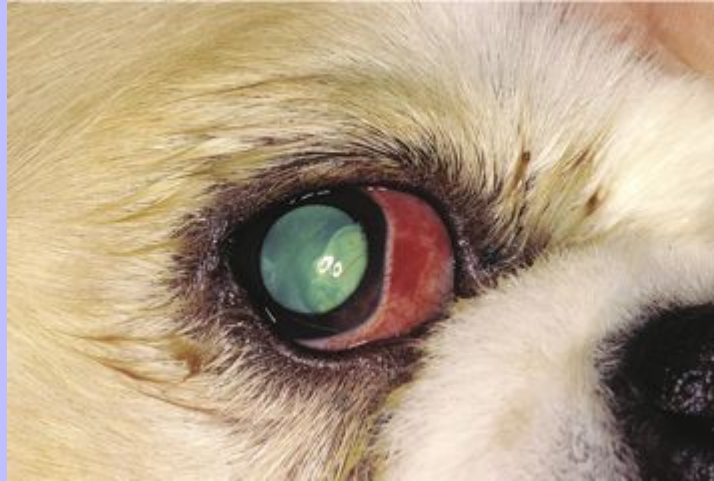

Figure 13-18 Traumatic proptosis with torn medial rectus muscle and subconjunctival hemorrhage.



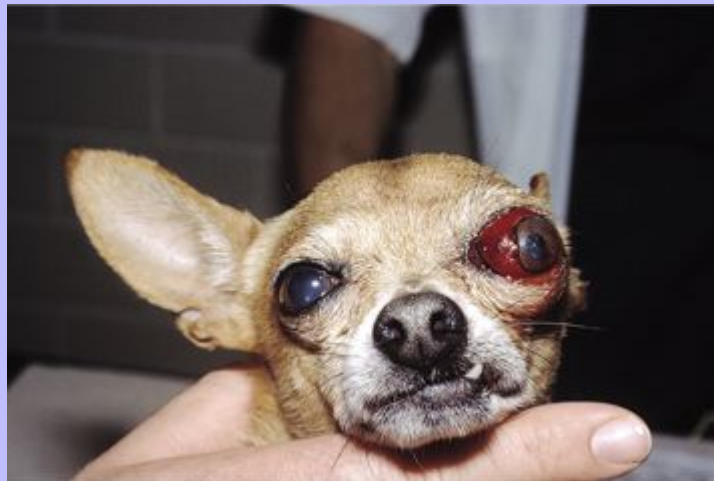

Color Atlas of Canine and Feline Ophthalmology

Figure 13-19 Proptosed globe in a Boston terrier, with avulsion of at least the medial rectus muscle.



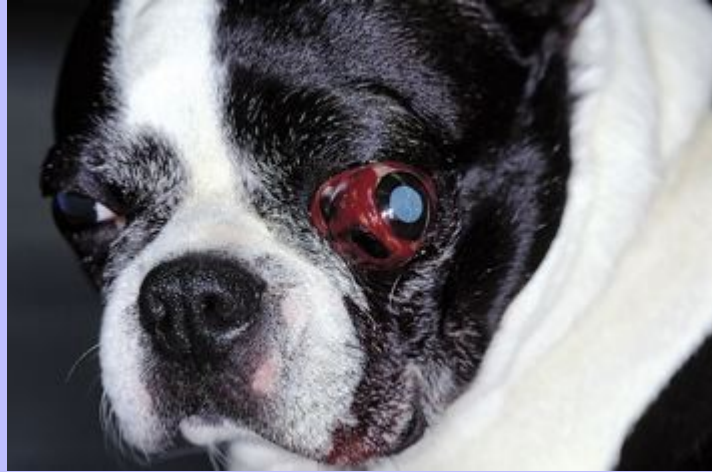

225

Figure 13-20 Traumatic proptosis. The animal was hit by a car door. Chemosis, subconjunctival hemorrhage, and miotic pupil are present.



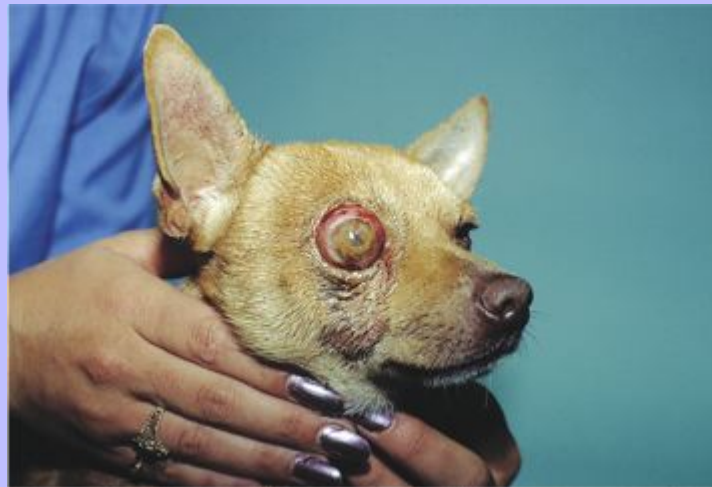

226

Color Atlas of Canine and Feline Ophthalmology

Figure 13-21 Severe and neglected ocular proptosis.



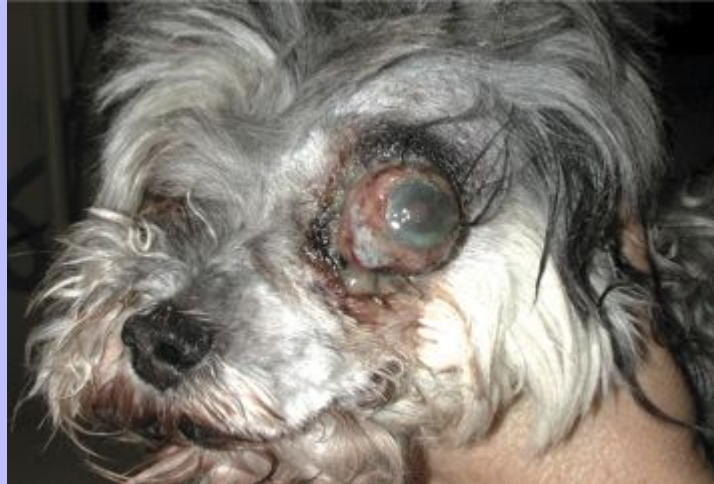

Figure 13-22 Neglected ocular proptosis in a kitten.



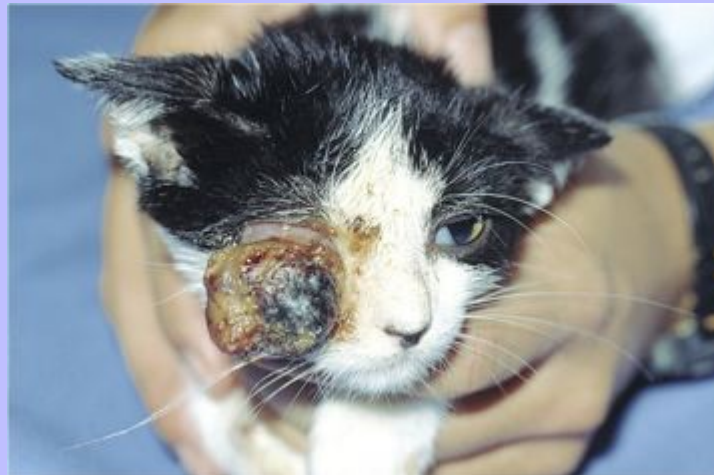

Color Atlas of Canine and Feline Ophthalmology

Figure 13-23 Accidental shotgun wounds of the face. The eye was enucleated because of uncorrectable damage to the eye.



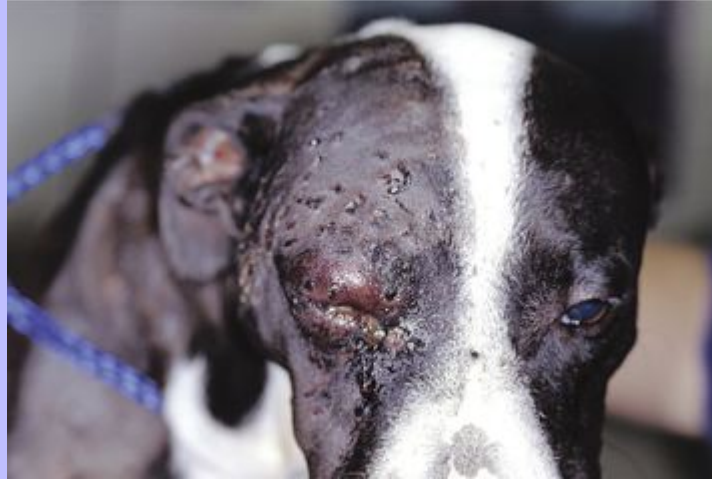

226

Figure 13-24 Presenting signs of Horner's syndrome (autonomic denervation) include a quadrad of ocular signs in small animals. In this cat with Horner's syndrome of the right eye the classic signs (MEPP) of miosis, enophthalmos, protrusion of the third eyelid, and ptosis are present.



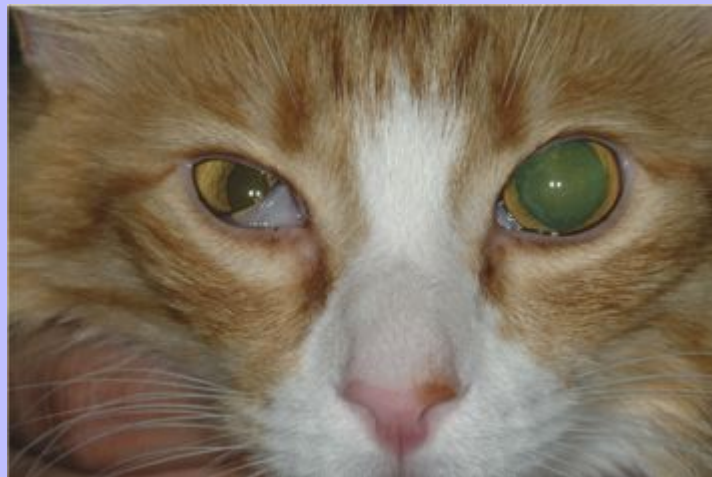

227

Color Atlas of Canine and Feline Ophthalmology

Figure 13-25 Spaniel with Horner's syndrome affecting the right eye. Ptosis, enophthalmos, miosis, and protrusion of the third eyelid are evident.



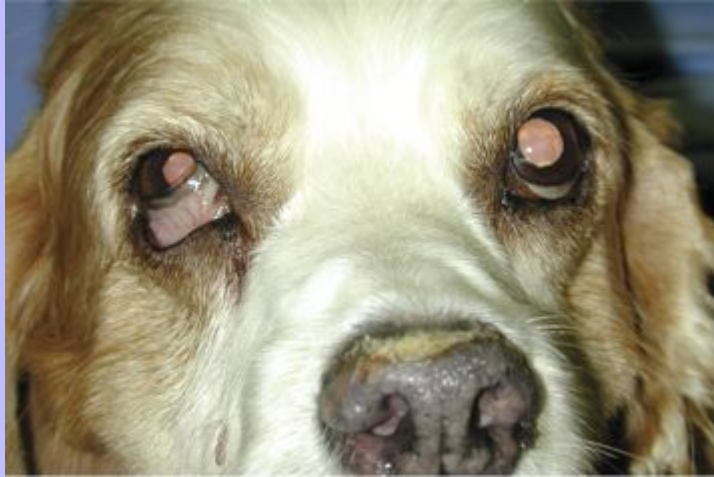

Figure 13-26 Horner's syndrome (idiopathic) in an elderly golden retriever. Miosis, enophthalmos, ptosis, and protrusion of the third eyelid (MEPP) of the right eye are present.

